



King's Research Portal

DOI:

[10.1016/j.jcmg.2018.01.022](https://doi.org/10.1016/j.jcmg.2018.01.022)

Document Version

Publisher's PDF, also known as Version of record

[Link to publication record in King's Research Portal](#)

Citation for published version (APA):

Warriner, D. R., Jackson, T., Zacur, E., Sammut, E., Sheridan, P., Hose, DR., Lawford, P. V., Razavi, R., Niederer, S. A., Rinaldi, C. A., & Lamata, P. (Accepted/In press). An asymmetric wall-thickening pattern predicts response to Cardiac Resynchronization Therapy. *JACC Cardiovascular Imaging*.
<https://doi.org/10.1016/j.jcmg.2018.01.022>

Citing this paper

Please note that where the full-text provided on King's Research Portal is the Author Accepted Manuscript or Post-Print version this may differ from the final Published version. If citing, it is advised that you check and use the publisher's definitive version for pagination, volume/issue, and date of publication details. And where the final published version is provided on the Research Portal, if citing you are again advised to check the publisher's website for any subsequent corrections.

General rights

Copyright and moral rights for the publications made accessible in the Research Portal are retained by the authors and/or other copyright owners and it is a condition of accessing publications that users recognize and abide by the legal requirements associated with these rights.

- Users may download and print one copy of any publication from the Research Portal for the purpose of private study or research.
- You may not further distribute the material or use it for any profit-making activity or commercial gain
- You may freely distribute the URL identifying the publication in the Research Portal

Take down policy

If you believe that this document breaches copyright please contact librarypure@kcl.ac.uk providing details, and we will remove access to the work immediately and investigate your claim.

Shazia Afzal, MD
Verena Veulemans, MD*
Laura Kleinebrecht, MD
Dominique Stuewe, MD
Jan Balzer, MD
Amin Polzin, MD
Niels Nijhof, MSc
Malte Kelm, MD
Tobias Zeus, MD
Katharina Hellhammer, MD

*Department of Medicine
Division of Cardiology, Pulmonology and Vascular
Medicine
University Hospital Düsseldorf
Moorenstrasse 5
40225 Düsseldorf
Germany

E-mail: verena.veulemans@med.uni-duesseldorf.de

<https://doi.org/10.1016/j.jcmg.2018.01.007>

© 2018 by the American College of Cardiology Foundation. Published by Elsevier.

Please note: Philips Healthcare (Philips Healthcare, Best, the Netherlands) and the University Hospital Düsseldorf have a master research agreement. The authors have reported that they have no relationships relevant to the contents of this paper to disclose. Drs. Afzal and Veulemans contributed equally to this work and are joint first authors.

REFERENCES

1. Balzer J, Zeus T, Hellhammer K, et al. Initial clinical experience using the EchoNavigator[®]-system during structural heart disease interventions. *World J Cardiol* 2015;9:562–70.
2. Carroll JD, Saver JL, Thaler DE, et al. Closure of patent foramen ovale versus medical therapy after cryptogenic stroke. *N Engl J Med* 2013;32:1092–100.
3. Afzal S, Veulemans V, Balzer J, et al. Safety and efficacy of transseptal puncture guided by real-time fusion of echocardiography and fluoroscopy. *Neth Heart J* 2017;2:131–6.
4. Jungen C, Zeus T, Balzer J, et al. Left atrial appendage closure guided by integrated echocardiography and fluoroscopy imaging reduces radiation exposure. *PLoS One* 2015;10:e0140386.

An Asymmetric Wall-Thickening Pattern Predicts Response to Cardiac Resynchronization Therapy



Cardiac morphology changes in heart failure and provides information on the state of the heart. We hypothesized that pre-implant left ventricular (LV) morphology differs significantly between responders and nonresponders to cardiac resynchronization therapy (CRT). To this end, the LV morphology of 50 subjects selected for CRT was studied from cardiac magnetic resonance by building a statistical 3-dimensional (3D) anatomic atlas.

Fifty consecutive subjects—39 men, 69.3 ± 11.2 years of age, 46% with ischemic etiology, and 92% with left bundle branch block (LBBB)—underwent a cardiac magnetic resonance anatomic study: electrocardiogram-gated free-breathing steady-state

free-precession 3D anatomic sequences with nearly isotropic spatial resolution (median of $0.89 \times 0.89 \times 1.00$ mm) before the CRT implantation procedure with a lead in a lateral or posterolateral vein as per standard clinical practice. They were all clinically assessed at baseline and followed up 6 months after implantation: LV end-systolic volume change on echocardiography defined CRT response, positive with a reduction in LV end-systolic volume of $>15\%$ (1). Two patients withdrew; 25 patients were identified as responders and 23 as nonresponders. This study was approved by the local National Health Service (NHS) health research authority (NRES number 10/H0802/71).

A statistical anatomic atlas was built from the 50 steady-state free-precession datasets involving: 1) a semiautomatic segmentation of the LV by 2 observers, reaching a Dice similarity metric with fully manual approach of 0.74 ± 0.05 ; 2) the automatic construction of 3D models (2), reporting an average fitting error of 0.45 mm; 3) generation of the consensus in each case (i.e., the average model) between the 2 observers; and 4) the generation of the statistical model by a principal component analysis of the 50 shapes after subtraction of the center of mass, requiring 19 modes to reconstruct shapes with a median error <0.5 mm (one-third of voxel size).

LV shape changes due to a variety of factors, and the goal was to identify the LV morphological pattern that is most associated with CRT response. We thus found the linear combination of principal component analysis modes that best differentiated response to CRT through a linear discriminant analysis. Linear discriminant analysis performance was evaluated by cross-validation (1,000 repetitions of a leave-4-out test), identifying the combination that maximized the area under the curve of the receiver-operating curve, finding an area under the curve of 0.7603 ± 0.0162 , and a sensitivity and specificity of 77% and 82%, respectively, at the optimal working point. The visual inspection of the remodeling signature that was predictive of CRT response (Figure 1) revealed an angulation of the basal plane in the septolateral direction (relative shorter septal wall and longer lateral wall in the nonresponder) and an irregular thickening pattern, whereas responders showed thicker walls in the lateral and basal regions compared with nonresponders. Results do not suggest to capture the extreme wall thinning of non-viable ischemic regions (see -3std thickness map in Figure 1).

The presence of a thicker lateral wall in the responder suggests a larger workload localized in this



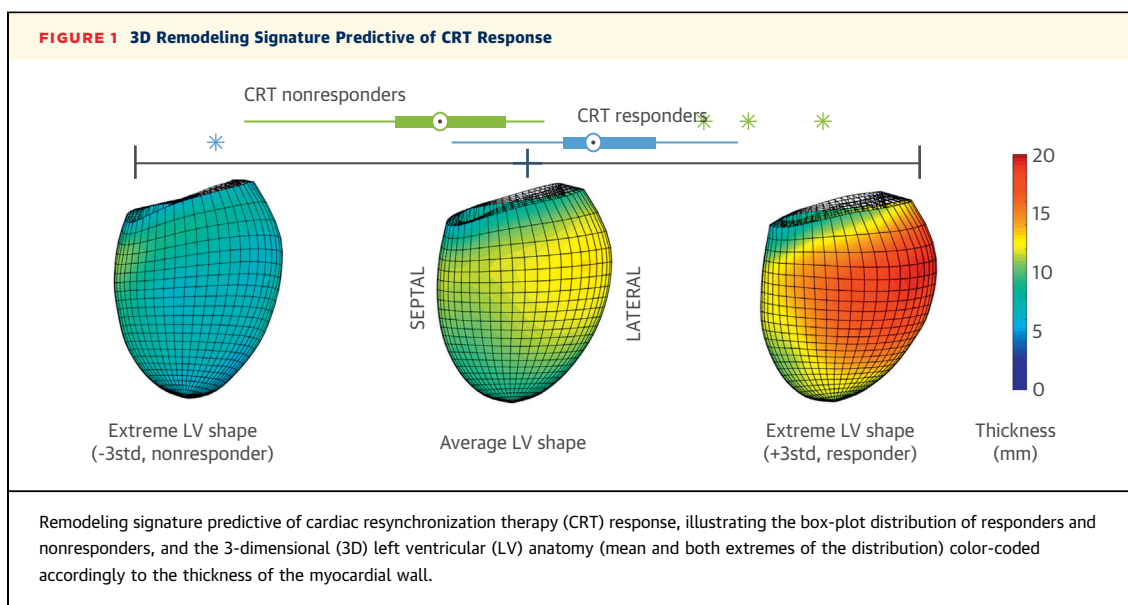

region causing the localized thickening. This is supported by earlier studies using positron emission tomography, which demonstrated metabolism was highest in the lateral wall and lowest in the septum at baseline in all patients (3). The specific localization in the lateral wall is also consistent with in silico results that showed the imbalance of work distribution in the presence of a LBBB, where the lateral wall is the one that produces the largest work rate (4). We then speculate that, in the presence of LBBB, the lack of this local remodeling response (i.e., the LV wall getting thinner and not thicker) reflects the lack of the myocardial tissue to cope with the extra work burden. And this impaired adaptation is a signature that predicts the impaired capability of the heart to positively respond to the resynchronization procedure.

In conclusion, a specific morphological signature, with asymmetric thickness in the pre-implant LV shape, was found to be an independent predictor of a favorable remodeling response to CRT. LV shape may represent a potential new criterion for CRT patient selection.

David R. Warriner, MD, PhD
Tom Jackson, MBBS
Ernesto Zacur, PhD
Eva Sammut, MD
Paul Sheridan, MD, PhD
David Rod Hose, PhD
Patricia Lawford, PhD
Reza Razavi, MD, PhD
Steve Alexander Niederer, PhD
Christopher Aldo Rinaldi, MD

Pablo Lamata, PhD*

*Department of Biomedical Engineering
St. Thomas Hospital
3rd Floor Lambeth Wing
Westminster Bridge Road
London SE1 7EH
United Kingdom
E-mail: pablo.lamata@kcl.ac.uk
<https://doi.org/10.1016/j.jcmg.2018.01.022>

2018 The Authors. Published by Elsevier on behalf of the American College of Cardiology Foundation. This is an open access article under the CC BY license (<http://creativecommons.org/licenses/by/4.0/>).

Please note: This work was supported by a grant from the Engineering and Physical Sciences Research Council (EPSRC): Translating biomedical modelling into the heart of the clinic (R/125661-11-1), the European Commission: VPH-Share and VP2HF (FP7) projects, Grant agreements n.269978 and 611823. Dr. Lamata holds a Sir Henry Dale Fellowship jointly funded by the Wellcome Trust and the Royal Society (grant n.099973/Z/12/Z). This work was additionally supported by the Wellcome/EPSRC Centre for Medical Engineering at King's College London (WT 203148/Z/16/Z). Dr. Rinaldi has received research funding from Abbott, Medtronic, Livanova, and Boston Scientific. All other authors have reported that they have no relationships relevant to the contents of this paper to disclose. The data supporting this research are openly available from FigShare at <https://doi.org/10.6084/m9.figshare.5853948>. Drs. Warriner and Jackson contributed equally to this work and are joint first authors.

REFERENCES

- Ypenburg C, van Bommel RJ, Borleffs CJ, et al. Long-term prognosis after cardiac resynchronization therapy is related to the extent of left ventricular reverse remodeling at midterm follow-up. *J Am Coll Cardiol* 2009;53:483-90.
- Lamata P, Sinclair M, Kerfoot E, et al. An automatic service for the personalization of ventricular cardiac meshes. *J R Soc Interface* 2013;11:20131023.
- Nowak B, Sinha AM, Schaefer WM, et al. Cardiac resynchronization therapy homogenizes myocardial glucose metabolism and perfusion in dilated cardiomyopathy and left bundle branch block. *J Am Coll Cardiol* 2003;41:1523-8.
- Niederer SA, Lamata P, Plank G, et al. Analyses of the redistribution of work following cardiac resynchronisation therapy in a patient specific model. *PLoS One* 2012;7:e43504.