

King's Research Portal

DOI:

[10.1101/332247](https://doi.org/10.1101/332247)

[10.1161/JAHA.118.009893](https://doi.org/10.1161/JAHA.118.009893)

Document Version

Publisher's PDF, also known as Version of record

[Link to publication record in King's Research Portal](#)

Citation for published version (APA):

Kelly, C. J., Christiaens, D. J. P., Batalle, D., Makropulos, A., Cordero Grande, L., Steinweg, J. K., O'Muircheartaigh, J., Khan, H., Lee, G., Victor, S., Daniel, A., Zhang, H., Simpson, J., Hajnal, J. V., Edwards, A. D., Rutherford, M. A., & Counsell, S. J. (2019). Abnormal microstructural development of the cerebral cortex in neonates with congenital heart disease is associated with impaired cerebral oxygen delivery. *Journal of the American Heart Association*, 8(5), [e009893]. <https://doi.org/10.1101/332247>, <https://doi.org/10.1161/JAHA.118.009893>

Citing this paper

Please note that where the full-text provided on King's Research Portal is the Author Accepted Manuscript or Post-Print version this may differ from the final Published version. If citing, it is advised that you check and use the publisher's definitive version for pagination, volume/issue, and date of publication details. And where the final published version is provided on the Research Portal, if citing you are again advised to check the publisher's website for any subsequent corrections.

General rights

Copyright and moral rights for the publications made accessible in the Research Portal are retained by the authors and/or other copyright owners and it is a condition of accessing publications that users recognize and abide by the legal requirements associated with these rights.

- Users may download and print one copy of any publication from the Research Portal for the purpose of private study or research.
- You may not further distribute the material or use it for any profit-making activity or commercial gain
- You may freely distribute the URL identifying the publication in the Research Portal

Take down policy

If you believe that this document breaches copyright please contact librarypure@kcl.ac.uk providing details, and we will remove access to the work immediately and investigate your claim.

Abnormal Microstructural Development of the Cerebral Cortex in Neonates With Congenital Heart Disease Is Associated With Impaired Cerebral Oxygen Delivery

Christopher J. Kelly, MRCPCH, PhD; Daan Christiaens, PhD; Dafnis Batalle, PhD; Antonios Makropoulos, PhD; Lucilio Cordero-Grande, PhD; Johannes K. Steinweg, MD; Jonathan O'Muircheartaigh, PhD; Hammad Khan, BClinSci, MBBS, FRCPCH; Geraint Lee, MB BCh, FRCPCH; Suresh Victor, FRCPCH, PhD; Daniel C. Alexander, PhD; Hui Zhang, PhD; John Simpson, MD, FRCP, FESC; Joseph V. Hajnal, PhD; A. David Edwards, FMedSci; Mary A. Rutherford, MD, FRCR, MRCPCH; Serena J. Counsell, PhD

Background—Abnormal macrostructural development of the cerebral cortex has been associated with hypoxia in infants with congenital heart disease (CHD). Animal studies have suggested that hypoxia results in cortical dysmaturation at the cellular level. New magnetic resonance imaging techniques offer the potential to investigate the relationship between cerebral oxygen delivery and cortical microstructural development in newborn infants with CHD.

Methods and Results—We measured cortical macrostructural and microstructural properties in 48 newborn infants with serious or critical CHD and 48 age-matched healthy controls. Cortical volume and gyrification index were calculated from high-resolution structural magnetic resonance imaging. Neurite density and orientation dispersion indices were modeled using high-angular-resolution diffusion magnetic resonance imaging. Cerebral oxygen delivery was estimated in infants with CHD using phase contrast magnetic resonance imaging and preductal pulse oximetry. We used gray matter-based spatial statistics to examine voxel-wise group differences in cortical microstructure. Microstructural development of the cortex was abnormal in 48 infants with CHD, with regions of increased fractional anisotropy and reduced orientation dispersion index compared with 48 healthy controls, correcting for gestational age at birth and scan (family-wise error corrected for multiple comparisons at $P < 0.05$). Regions of reduced cortical orientation dispersion index in infants with CHD were related to impaired cerebral oxygen delivery ($R^2 = 0.637$; $n = 39$). Cortical orientation dispersion index was associated with the gyrification index ($R^2 = 0.589$; $P < 0.001$; $n = 48$).

Conclusions—This study suggests that the primary component of cerebral cortex dysmaturation in CHD is impaired dendritic arborization, which may underlie abnormal macrostructural findings reported in this population, and that the degree of impairment is related to reduced cerebral oxygen delivery. (*J Am Heart Assoc.* 2019;8:e009893. DOI: 10.1161/JAHA.118.009893.)

Key Words: brain imaging • cerebral blood flow • congenital heart disease • development • magnetic resonance imaging

Congenital heart disease (CHD) is the most common congenital abnormality, affecting almost 1% of newborns.¹ Despite improvements in antenatal diagnosis, cardiac surgery, and perioperative care, infants with CHD often

experience neurological impairment across a range of developmental domains, both in early childhood and later in adult life,^{2,3} making improvement of neurodevelopmental outcomes a major remaining challenge in the management of CHD.

From the Centre for the Developing Brain, School of Biomedical Engineering and Imaging Sciences, King's College London (C.J.K., D.C., D.B., L.C.-G., J.K.S., J.O.M., S.V., J.V.H., A.D.E., M.A.R., S.J.C.), Neonatal Intensive Care Unit (H.K., G.L.), and Paediatric Cardiology Department, Evelina London Children's Hospital (J.S.), St Thomas' Hospital, London, United Kingdom; Biomedical Image Analysis Group, Department of Computing, Imperial College London, London, United Kingdom (A.M.); Departments of Forensic and Neurodevelopmental Sciences (J.O.M.) and Neuroimaging (J.O.M.), King's College London, Institute of Psychiatry, Psychology and Neuroscience, London, United Kingdom; MRC Centre for Neurodevelopmental Disorders, King's College London, London, United Kingdom (J.O.M., A.D.E.); Department of Computer Science and Centre for Medical Image Computing, University College London, London, United Kingdom (D.C.A., H.Z.).

Accompanying Tables S1, S2 and Figures S1, S2 are available at <https://www.ahajournals.org/doi/suppl/10.1161/JAHA.118.009893>

Correspondence to: Serena J. Counsell, PhD, Centre for the Developing Brain, School of Biomedical Engineering & Imaging Sciences, King's College London, 1st Floor South Wing, St Thomas' Hospital, London SE1 7EH, United Kingdom. E-mail: serena.counsell@kcl.ac.uk

Received August 21, 2018; accepted February 1, 2019.

© 2019 The Authors. Published on behalf of the American Heart Association, Inc., by Wiley. This is an open access article under the terms of the Creative Commons Attribution License, which permits use, distribution and reproduction in any medium, provided the original work is properly cited.

Clinical Perspective

What Is New?

- Newborn infants with serious or critical congenital heart disease demonstrate abnormal development of the cerebral cortex at the microstructural level, assessed using diffusion magnetic resonance imaging.
- This study suggests that the primary component of cerebral cortex dysmaturation in congenital heart disease is impaired dendritic arborization.
- Impairment of cortical microstructural development was associated with reduced cerebral oxygen delivery measured in the newborn period.

What Are the Clinical Implications?

- Identification of abnormal development of the cerebral cortex in this population provides insight into the mechanisms that may underlie poorer neurodevelopmental outcomes in congenital heart disease.
- The relationship between impaired cerebral oxygen delivery and abnormal cortical microstructure corroborates recent animal models investigating the role of oxygen tension in cortical development.
- Methods to quantitatively assess impairment of cortical development may enable more rapid assessment and iteration of novel interventions to improve the trajectory of brain development in congenital heart disease during pregnancy.

While early research focused on suspected surgical and perioperative factors, it now appears that a more complex set of biological factors may be responsible.

The detrimental effect of CHD on early brain development can be observed via a faltering trajectory of brain growth in the third trimester of pregnancy^{4–7} and a higher incidence of acquired brain lesions in newborn infants before cardiac surgery.⁸ The developmental morphology of the cortex has become of increasing interest in CHD, with an “immature cortical mantle” first observed in autopsies of infants with hypoplastic left heart syndrome.⁹ Reduced cortical folding has since been quantified in vivo using magnetic resonance imaging in both fetal⁶ and presurgical neonatal populations.^{10–12} Hypothesized contributory factors include reduced fetal cerebral oxygen delivery⁵ and cerebral metabolic substrate,¹³ although precise cellular mechanisms remain unclear.

Linking physiological changes in CHD to brain development is assisted by 4 recent findings. First, oxygen tension has been shown to regulate development of human cortical radial glial cells, with hypoxia exerting negative effects on gliogenesis by reducing the number of preoligodendrocytes while increasing the number of reactive astrocytes.¹⁴ Second, hypoxia has been

shown to reduce proliferation and neurogenesis in the subventricular zone of the piglet brain, accompanied by reduced cortical growth, with preliminary similarities found in the subventricular zone cytoarchitecture in human fetal autopsy specimens.¹⁵ Third, ascending aorta oxygen saturations have been found to be 10% lower in human fetuses with mixed CHD compared with healthy controls, with saturation measurements that correlated with fetal brain size.⁵ Finally, microstructural maturation of the cortex, measured using both histology and diffusion anisotropy, has been demonstrated to occur in parallel with macrostructural development.¹⁶ Taken together, these studies raise the hypothesis that macrostructural changes observed in CHD are the result of altered cortical microstructural development, which is in turn hindered by suboptimal oxygen tension during fetal life in CHD. Diffusion magnetic resonance imaging, with newer multicompartiment models such as neurite orientation dispersion and density imaging (NODDI), provides measures that enable this hypothesis to be tested. Diffusion tensor imaging metrics such as fractional anisotropy (FA) are nonspecific and reflect many underlying parameters of brain tissue including neuronal density, fiber orientation dispersion, degree of myelination, free-water content, and axonal diameter.¹⁷ The NODDI model aims to disentangle these different factors by separating the influence of neurite density and orientation dispersion from each other, and from partial volume with cerebrospinal fluid, to provide distinct indices: orientation dispersion index (ODI), which captures the degree of dispersion of axonal fiber orientations (eg, through fanning, bending, crossing) or dendrite orientations, and neurite density index (NDI), represented by the intracellular volume fraction.¹⁸

In this study, we aimed to use high-angular-resolution diffusion imaging and NODDI to test the hypothesis that reduced cerebral oxygen delivery in CHD is associated with impaired cortical microstructural development. We predicted that infants with CHD would exhibit higher cortical FA and lower ODI when compared with a group of healthy matched controls, and that infants with the lowest cerebral oxygen delivery would exhibit the most severe impairment of cortical microstructural development.

Methods

The project was approved by the National Research Ethics Service West London committee (CHD: 07/H0707/105; Controls: 14/LO/1169) and informed written parental consent was obtained before imaging. All methods and experiments were performed in accordance with relevant guidelines and regulations. The data, analytic methods, and study materials will be available to other researchers for purposes of reproducing the results or replicating the procedure on reasonable request.

Participants

A prospective cohort of 54 infants with serious or critical CHD¹⁹ expected to require surgery within 1 year was recruited after birth from the neonatal intensive care unit at St Thomas' Hospital, London. Infants were excluded if they appeared phenotypically abnormal other than the congenital heart defect, had a suspected or confirmed chromosomal abnormality, any previous neonatal surgery, or who had a suspected congenital infection. Six infants were excluded from the analysis: 2 infants with suspected coarctation were later assessed to have a normal circulation following postnatal ductus arteriosus closure; 2 infants were found to have focal arterial ischemic stroke on magnetic resonance imaging involving the cortex (both left middle cerebral artery stroke); 1 infant had uncertain gestation attributable to unknown date of last menstrual period and lack of ultrasound dating scan; 1 infant had incomplete diffusion data attributable to waking during the scan.

We therefore studied 48 infants with CHD, born at a median gestational age (GA) of 38.8 weeks (interquartile range, 38.0–39.1). A control group of 48 healthy infants was retrospectively matched to the CHD group by GA at birth and scan, born at a median GA of 38.5 weeks (38.1–38.9). Healthy infants were recruited contemporaneously from the postnatal ward at St Thomas' Hospital as part of the Developing Human Connectome Project.²⁰ The median GA at scan was 39.1 weeks (interquartile range, 38.6–39.7) for both the CHD group and control group. Twenty-six infants with CHD were on a prostaglandin infusion to maintain ductal patency at the time of scan (54%).

Magnetic Resonance Imaging

T1-weighted (T1w), T2-weighted (T2w), diffusion-weighted imaging (DWI), and phase contrast angiography magnetic resonance imaging was performed on a Philips Achieva 3 Tesla system (Best, The Netherlands) with a 32-channel neonatal head coil and neonatal positioning device,²⁰ situated in the neonatal intensive care unit at St Thomas' Hospital, London. All examinations were supervised by a pediatrician experienced in magnetic resonance imaging procedures. All infants were scanned in natural sleep without sedation. Pulse oximetry, respiratory rate, temperature, and electrocardiography were monitored throughout. Ear protection comprised earplugs molded from a silicone-based putty (President Putty, Coltene Whaledent, Mahwah, NJ) placed in the external auditory meatus, neonatal earmuffs (MiniMuffs, Natus Medical Inc, San Carlos, CA) and an acoustic hood positioned over the infant. All sequences included a 5-second initial slow ramp-up in acoustic noise to avoid eliciting a startle response.

T2w images were acquired using a multislice turbo spin echo sequence, acquired in 2 stacks of 2-dimensional slices

(in sagittal and axial planes), using parameters: repetition time: 12 seconds; echo time: 156 milliseconds, flip angle: 90°, slice thickness: 1.6 mm acquired with an overlap of 0.8 mm; in-plane resolution: 0.8×0.8 mm, scan time: 3:12 minutes per stack. The T1w volumetric magnetization prepared rapid acquisition gradient echo acquisition parameters were as follows: repetition time: 11 milliseconds, echo time: 4.6 milliseconds, TI: 714 milliseconds, flip angle: 9°, acquired voxel size: 0.8×0.8×0.8 mm, field of view: 145×145×108 mm, sensitivity encoding factor: 1.2, scan time: 4:35 minutes. DWI with 300 directions was acquired using parameters: repetition time: 3.8 seconds, echo time: 90 milliseconds, multiband: 4; sensitivity encoding E: 1.2; resolution: 1.5×1.5×3 mm with 1.5 mm slice overlap, diffusion gradient encoding: b=0 s/mm (n=20), b=400 s/mm (n=64), b=1000 s/mm (n=88), b=2600 s/mm (n=128) with interleaved phase encoding.²¹ Quantitative flow imaging was performed using velocity-sensitized phase contrast imaging, with a single-slice T1w fast field echo sequence. Scan parameters were: field of view: 100×100 mm, acquisition resolution: 0.6×0.6×4.0 mm, repetition time: 6.4 milliseconds, echo time: 4.3 milliseconds, flip angle: 10°, 20 repetitions, maximal encoding velocity: 140 cm/s, scan time: 71 seconds.²²

Structural and Diffusion-Weighted Image Reconstruction

T2w images were reconstructed using a dedicated neonatal motion correction algorithm. Retrospective motion-corrected reconstruction^{23,24} and integration of the information from both acquired orientations²⁵ were used to obtain 0.8 mm isotropic T2w volumes with significantly reduced motion artifacts. Diffusion images were reconstructed following the scan using a dedicated multiband reconstruction method described previously.²¹

Structural Image Processing

Motion-corrected T2w images were segmented into tissue type using an automated, neonatal-specific pipeline,^{26–28} which was optimized for our acquisition parameters. Each tissue segmentation was manually inspected for accuracy using ITK-SNAP software,²⁹ and minor corrections performed if necessary. The gyrification index (GI) was calculated as described previously.¹²

Diffusion-Weighted Image Processing

High-angular-resolution diffusion-weighted imaging data were reconstructed using a slice-to-volume motion correction

technique that uses a bespoke spherical harmonics and radial decomposition of multishell diffusion data, together with outlier rejection, distortion, and slice profile correction.^{30,31} Data were first processed with image denoising³² and Gibbs ringing suppression.³³ A field map was estimated from $b=0$ images using Topup from the FMRIB Software Library (FSL).³⁴ Reconstruction was run for 10 iterations with Laplacian regularization, using a spherical harmonics and radial decomposition decomposition of rank=89 (allowing for spherical harmonics order $\ell_{\max}=0, 4, 6, 8$ for respective shells), with registration operating at a reduced rank=15.

Nonbrain tissue was removed using FSL BET (Brain Extraction Tool).³⁵ Diffusion tensor imaging metrics FA and MD were calculated from $b=0$ and $b=1000$ DWI data using MRtrix3.³⁶ NODDI parameter maps were estimated using NODDI toolbox version 0.9.¹⁸ We performed a Bayesian information criterion comparison to compare the quality of the NODDI model fit for different intrinsic diffusivity values, which was found to be optimal at $2.0 \times 10^{-3} \text{ mm}^2 \text{ s}^{-1}$. This is consistent with previous NODDI studies in neonates,^{37–39} with the higher value compared with adults (usually $1.7 \times 10^{-3} \text{ mm}^2 \text{ s}^{-1}$) likely reflecting the higher water content of the neonatal brain.

Group Template Generation and Image Registration

A multivariate group template was generated from both T1w and T2w images, using symmetric diffeomorphic normalization for multivariate neuroanatomy and a cross-correlation similarity metric.⁴⁰ Each subject's diffusion data were rigidly registered to each subject's T2w image using the MD map.⁴¹ Diffusion tensor imaging and NODDI maps were then transformed into template space in a single step using concatenated linear and diffeomorphic transformations. Tissue segmentations from T2w images were also transformed into template space using nearest neighbor interpolation.

Cortical Analysis of Microstructure

We used an approach for aligning cortical data from multiple subjects into a common space to provide voxel-wise spatial characterization of FA, MD, NDI, and ODI, as previously described.^{42,43} A mean cortical map was produced by merging cortical gray matter segmentations that had been transformed previously into template space. This was then skeletonized to retain only a core of highly probable cortical voxels, represented as a thin curved surface at the center of the cortex. FA, MD, NDI, and ODI measurements from each individual were projected onto the cortical skeleton by

searching in a direction perpendicular to the cortical skeleton to identify voxels with the highest probability of being cortical.

Calculation of Cerebral Oxygen Delivery

For infants with CHD, we calculated their cerebral blood flow using a previously described method.¹² Phase contrast angiography was acquired in a plane perpendicular to both internal carotids and basilar arteries at the level of the sphenoid bone.²² Hemoglobin measurements were performed as part of routine clinical care, at a median of 3 days (interquartile range, 0–5) before the scan. SaO_2 was measured at the time of scan using a Masimo Radical-7 monitor (Masimo Corp, Irvine, CA) applied to the right hand.

Cerebral oxygen delivery (CDO_2) was calculated using the following formula:⁴⁴

$$\text{CDO}_2 (\text{mL O}_2/\text{min}) = \text{SaO}_2 \times [\text{Hb}] (\text{g/dL}) \times 1.36 \times [\text{CBF}] (\text{mL/min})$$

where 1.36 is the amount of oxygen bound per gram of hemoglobin at 1 atmosphere (Hüfner's constant).⁴⁵

Statistical Analysis

The control group was retrospectively matched to the CHD group by GA at birth and at scan using an R implementation⁴⁶ of the daisy algorithm⁴⁷ to minimize group differences in age. Statistical tests to perform group comparisons were undertaken using standard unconditional analyses. To investigate the relationship between DWI metrics in the cortical gray matter and clinical factors, cross-subject voxel-wise statistical analysis was performed using FSL Randomise v2.9,⁴³ using 10 000 iterations of a random permutation method that employed threshold-free cluster enhancement⁴⁸ based on a general linear model (GLM) design matrix. GA at birth and scan were included as covariates in each model when comparing group differences in brain volume and diffusion measures between infants with CHD and healthy controls. The effect of CDO_2 on cortical diffusion metrics was assessed using a GLM that selected only infants with CHD who had a successful CDO_2 measurement ($n=39$). All analyses were subject to family-wise error correction for multiple comparisons, and thresholding for all analyses was at $P<0.05$. Linear regression was used to investigate the association between GI and diffusion metrics. To assess the relationship of GI and ODI independently of advancing brain maturity, GA at scan was included as a variable in the multiple linear regression model.

Categorical clinical variables were compared using Fisher's exact tests. For continuous clinical variables, we determined medians and interquartile ranges, and compared groups using

the Mann–Whitney *U* test. All analyses of clinical variables were performed using SPSS V24 (IBM, New York).

Results

The analysis included 96 newborn infants: 48 infants with confirmed serious or critical CHD scanned before surgery without evidence of arterial ischemic stroke, and 48 age-matched healthy infants. Clinical characteristics of both groups are shown in Table 1. The 2 most common diagnoses were transposition of the great arteries ($n=21$; 44%), and coarctation of the aorta ($n=9$, 19%; 7/9 on a prostaglandin infusion at time of scan; 2/9 being monitored off prostaglandin with a patent duct; all required surgical repair in the neonatal period). A summary of preductal saturations and cerebral blood flow and oxygen delivery measurements is displayed in Table 2. There were no significant differences in

Table 1. Clinical Characteristics of the CHD and Control Cohorts

Variable	Control Newborns (n=48)	Newborns With CHD (n=48)	P Value
Gestational age at birth, wks	38.8 (38.0–39.1)	38.5 (38.1–38.9)	0.543
Gestational age at scan, wks	39.1 (38.6–39.7)	39.1 (38.6–39.7)	0.595
Male sex, n (%)	26 (54)	27 (56)	1.000
Birth weight, kg	3.17 (2.83–3.41)	3.10 (2.81–3.47)	0.809
Birth head circumference, cm	34.0 (33.0–35.0)	34.0 (33.0–35.0)	0.500
Heart lesion, n (%)			
TGA	...	21 (44)	
TGA requiring septostomy (% TGA)	...	9 (43)	
Coarctation of the aorta	...	9 (19)	
Tetralogy of Fallot	...	7 (15)	
Severe pulmonary stenosis	...	3 (6)	
Hypoplastic left heart syndrome	...	3 (6)	
Pulmonary atresia	...	3 (6)	
Truncus arteriosus	...	1 (2)	
Tricuspid atresia	...	1 (2)	

Values presented as median (interquartile range) unless otherwise stated. *P*-values calculated using Mann–Whitney *U* test for continuous data and Fisher's exact test for categorical variables (sex). Septostomy in TGA was performed before imaging in all cases. CHD indicates congenital heart disease; TGA, transposition of the great arteries.

GA at birth, GA at scan, and sex between groups. T1w, T2w, and DWI were acquired in all infants. An antenatal diagnosis had been made in 47 infants (98%), and no infants experienced cardiorespiratory collapse before the scan. Phase contrast angiography was acquired with acceptable quality in 81% of infants with CHD ($n=39$). Punctate white matter lesions were present in 15 infants, all of whom had CHD (31%; $n=15/48$; Table S1).

Cortical ODI Is Reduced in Infants With CHD

Infants with CHD demonstrated widespread changes in cortical ODI, with the most significant reductions observed posteriorly in the posterior parietal cortex, insula cortex, cingulate cortex, primary motor cortex, supplementary motor area, and occipital regions (Figure 1A, GLM including GA at birth and scan as covariates). Mean cortical ODI values from regions of difference are illustrated in Figure S1A and Table S2. There were no regions where ODI was significantly higher in infants with CHD. There were no differences in NDI between groups. GA at scan demonstrated a widespread positive association with cortical ODI (GLM including GA at birth and scan as covariates). Subgroup analysis of those operated in the first 30 days after birth ($n=37$) demonstrated a similar distribution of impaired cortical ODI in those with CHD (Figure S2).

Cortical FA Is Higher in Infants With CHD

Cortical FA was higher in infants with CHD, with effects seen in predominantly midline cortical structures (Figure 1B, GLM including GA at birth and scan as covariates). Mean cortical FA values from regions of difference are illustrated in Figure S1B and Table S2. There were no regions where FA was significantly lower in infants with CHD. There were no differences in mean diffusivity between groups. Cortical FA demonstrated a widespread negative association with GA at scan (GLM including GA at birth and scan as covariates).

Reduced Cerebral Oxygen Delivery Is Associated With Impaired Cortical Dispersion

Cerebral oxygen delivery (CDO_2) at time of scan was positively associated with cortical ODI across many regions of the cortex (Figure 2, family-wise error corrected for multiple comparisons, $P<0.05$), with the most significant associations found in the bilateral temporal lobes, occipital lobes, cingulate cortex, and right insula cortex. To demonstrate this linear relationship, mean ODI data were extracted for each subject from significant voxels in the gray matter skeleton and plotted against CDO_2 at the time of scan ($R^2=0.637$, Figure 3). There

Table 2. Preductal SpO₂ (Measured Using the Right Hand) on Initial Admission to the Neonatal Intensive Care Unit After Birth and at the Time of Scan, and Cerebral Blood Flow and Cerebral Oxygen Delivery at Time of Scan

Diagnosis	n	Admission Preductal SpO ₂	Preductal SpO ₂ at Scan	On Prostaglandin Infusion at Time of Scan, n (%)	Cerebral Blood Flow Measurement (n)	Cerebral Blood Flow (mL/min)	Cerebral Oxygen Delivery (mL O ₂ /min)
TGA	21	85 (75–89)	87 (84–94)	11 (52)	18	77.6 (71.0–109.8)	1615 (1346–1928)
Coarctation of aorta	9	97 (96–98)	99 (98–99)	7 (78)	7	101.1 (89.0–116.3)	2200 (1627–2322)
Tetralogy of Fallot	7	93 (92–97)	94 (90–98)	2 (29)	6	93.8 (84.6–109.3)	2345 (2006–2565)
Hypoplastic left heart syndrome	3	91 (88–98)	95 (90–98)	3 (100)	1	65.4	1285
Pulmonary atresia	3	90 (90–91)	86 (75–91)	3 (100)	3	109.4 (100.3–118.8)	1757 (1471–2680)
Severe pulmonary stenosis	3	94 (91–97)	86 (84–88)	0 (0)	2	90.6 (82.3–98.9)	1519 (1413–1625)
Tricuspid atresia	1	94	96	0 (0)	1	57.0	1168
Truncus arteriosus	1	93	100	0 (0)	1	58.8	1120
Total	48	91 (85.5–96)	98 (92–98)	26 (54)	39	89.0 (71.1–109.4)	1657 (1418–2226)

All values unless otherwise stated are median (interquartile range). TGA indicates transposition of the great arteries.

were no voxels with a negative association between the 2 variables. To assess the relative contribution of each component of CDO₂, we repeated the analysis substituting CDO₂ for either cerebral blood flow or preductal arterial saturation at time of scan. Considered alone, neither component demonstrated voxels that reached significance for either a positive or negative relationship with ODI. Repeating these voxel-wise analyses to investigate associations between CDO₂ and FA, MD or NDI revealed no significant regions. Summary measures of cerebral blood flow and CDO₂ are presented in Table 2.

Relationship Between Cortical Microstructure and Macrostructure in CHD

We have previously reported reduced brain volumes and GI in our cohort of infants with CHD.¹² However, the relationship between cortical microstructure and macrostructure has not been assessed in this group. We found that GI was significantly positively associated with mean cortical ODI (linear regression model; $R^2=0.589$; $P<0.001$) and negatively with FA ($R^2=0.175$; $P=0.003$) (Figure 4). The linear relationship between GI and cortical ODI persisted following inclusion of GA at scan in the linear regression model ($\beta=0.642$; $P<0.001$) but not for cortical FA ($\beta=-0.304$; $P=0.090$). Cortical gray matter volume was significantly positively correlated with cortical ODI ($R^2=0.170$; $P=0.004$) but not with cortical FA ($R^2=0.060$; $P=0.094$). Results are summarized in Table 3. Total brain volume was significantly reduced in those with CHD compared with controls (general linear model including GA at scan as a covariate; 311 mL versus 330 mL; $P=0.005$), and regional brain volumes were significantly

smaller in those with CHD across all regions of the brain (GLM including GA at scan as a covariate; Table S2).

Discussion

Long-term neurodevelopmental impairment is a major remaining challenge for infants with congenital heart disease, yet our understanding of the underlying biological substrate remains limited. Our study suggests that the microstructural development of the cerebral cortex in infants with CHD is abnormal in the newborn period compared with healthy controls and, importantly, that the degree of impairment is related to reduced CDO₂. We speculate that hindered microstructural development underlies the abnormal macrostructural changes in brain development that have been observed through reduced birth head circumference,⁴⁹ smaller brain volumes,⁷ and immature cortical folding^{6,10–12,50} and that strategies to optimize cerebral oxygenation in utero may offer the potential to ameliorate brain development in this population.

We found that cortical ODI was widely reduced in the CHD group, with associated but more sparsely distributed areas of higher FA. These findings suggest a hindered trajectory of normal brain development, with increased sensitivity to tissue changes using the more advanced NODDI model. As the brain matures in utero, cortical neurons migrate outward toward the pial surface, populating the cortex⁵¹ and resulting in a highly directional, parallel, columnar microstructure. This can be observed with diffusion tensor imaging as tensors with high FA, oriented radially to the cortical surface.⁵² As the cortex matures, an increasingly dense and complex cytoarchitecture forms, with dendritic arborization, glial proliferation, differentiation of radial glia, and synapse formation^{51,53,54} associated

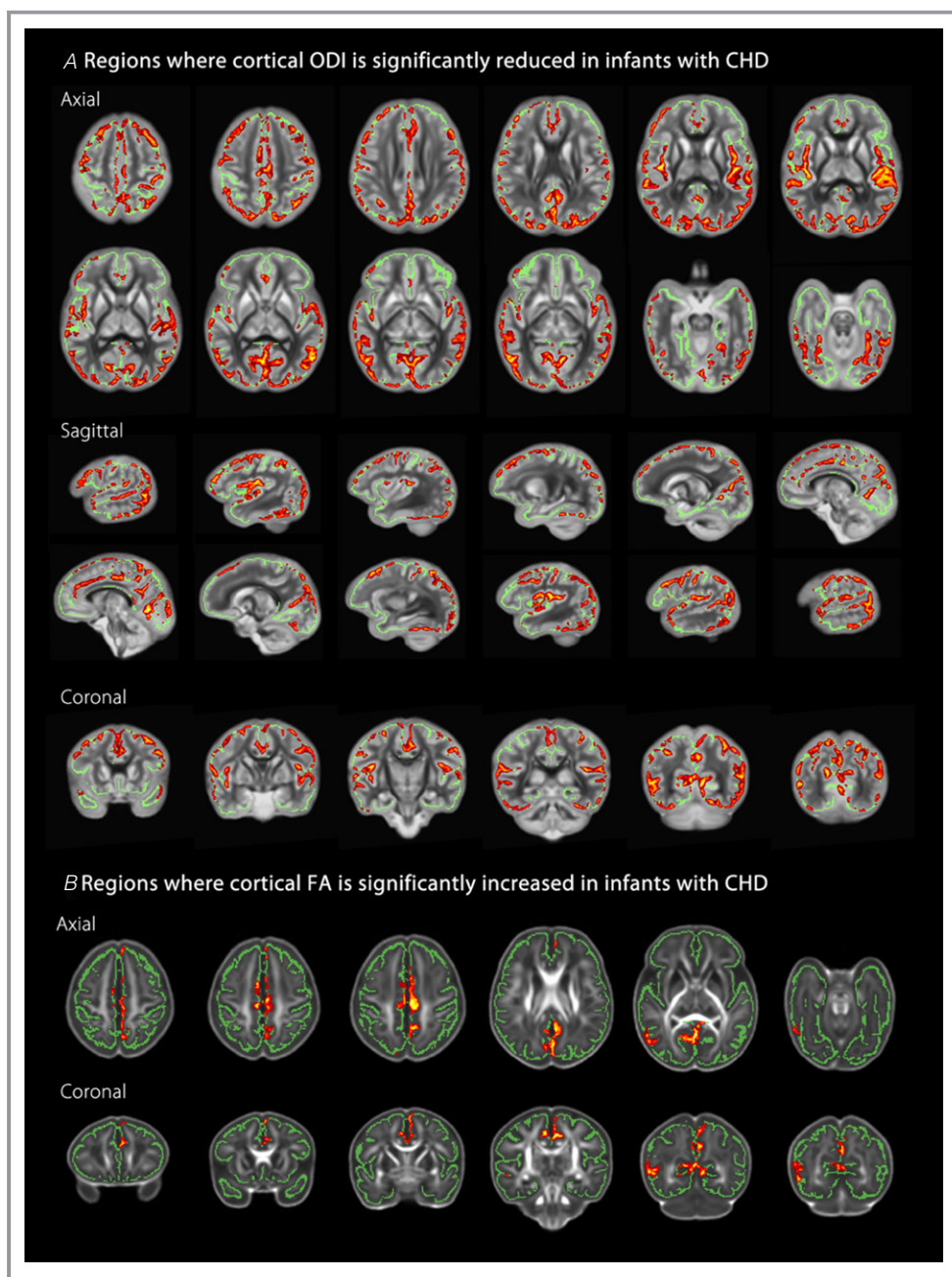

Figure 1. Infants with congenital heart disease (CHD) ($n=48$) exhibit impaired microstructural development compared with healthy age-matched controls ($n=48$). **A**, Regions where orientation dispersion index (ODI) is significantly reduced in infants with CHD, overlaid on the mean ODI template. **B**, Regions where cortical fractional anisotropy (FA) is significantly increased in infants with CHD, overlaid on the mean FA template. Red-Yellow indicates $P < 0.05$ after family-wise error correction for multiple comparisons following threshold-free cluster enhancement. Results are shown overlaid on the mean cortical skeleton (green). Cross-subject voxel-wise statistical analysis performed using FSL Randomise v2.943, with a general linear model (GLM) used to assess group differences between diffusion measures of infants with CHD and healthy controls. Both analyses included gestational age at birth and at scan as covariates. Number of permutations was 10 000. Left-right orientation is according to radiological convention.

with an observed increase in cortical ODI.³⁹ Increasing cytoarchitecture complexity also restricts water diffusion more evenly in all directions, with a consequent reduction in

FA.^{42,52} Cortical development between 25 and 38 weeks postmenstrual age shows a predominant increase in dendritic arborization and neurite growth (as represented by ODI), while

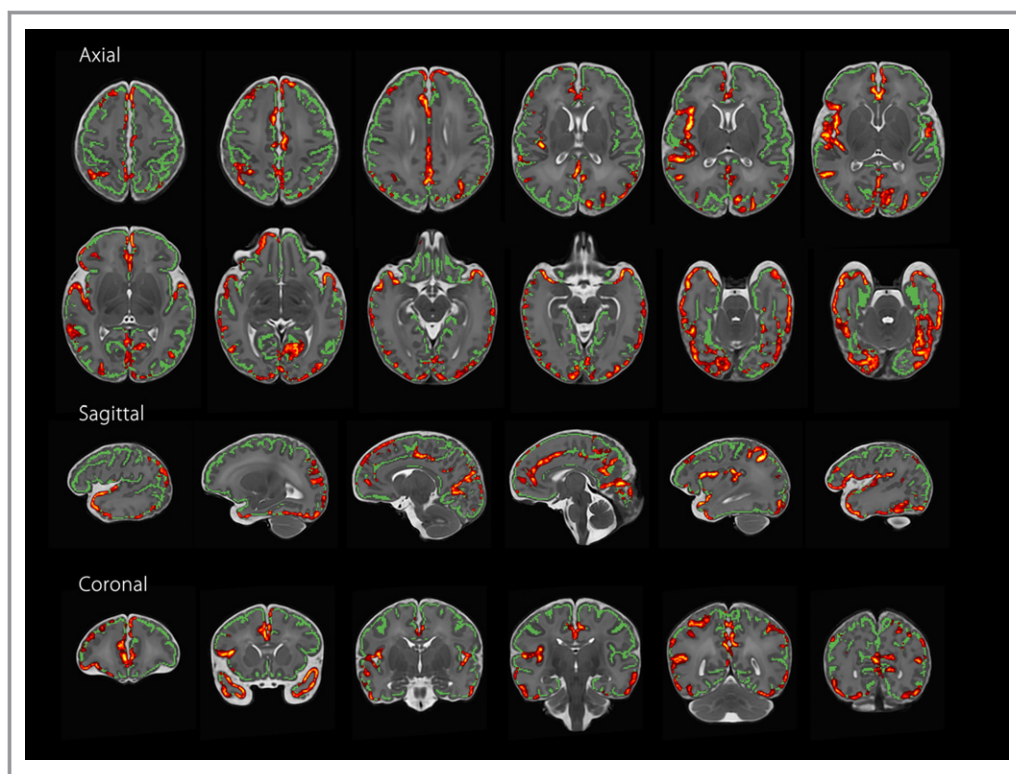

Figure 2. Regions where cerebral oxygen delivery is positively associated with cortical orientation dispersion index in infants with congenital heart disease ($n=39$). Red-Yellow indicates $P<0.05$ after family-wise error correction for multiple comparisons following threshold-free cluster enhancement. Results are shown overlaid on the group T2-weighted template and the mean cortical skeleton (green). Cross-subject voxel-wise statistical analysis performed using FSL Randomise v2.9.⁴³ Number of permutations was 10 000. Left-right orientation is according to radiological convention.

between 38 and 47 weeks postmenstrual age it is dominated by increasing cellular and organelle density (as represented by NDI).⁵⁵ This supports our finding that ODI was the most discriminating microstructural measure in this population, where developmental impairment of the brain is thought to originate in the third trimester.^{4–7} The link between diffusion imaging studies and underlying tissue biology is supported by prior evidence that NODDI-derived dispersion measures match their histological counterparts in adult postmortem specimens,⁵⁶ and by correlations found between maturation of dendritic arbors at the cellular level and loss of diffusion anisotropy with cortical development in the rhesus macaque¹⁶ and fetal sheep.⁵⁷

While reduced cortical folding complexity in newborns with CHD has previously been reported in our cohort¹² and others,^{11,58,59} the link between cortical macrostructural and microstructural development in these infants has not been investigated previously. We found that the GI was positively associated with mean cortical ODI, independent of its association with increasing maturity. GI was also negatively but more weakly associated with mean cortical FA. Of interest, total brain volume was not associated with either FA or ODI. Taken

together, these results suggest that macrostructural abnormalities observed in infants with CHD may be related to underlying impairments in dendritic arborization.

Changes in cortical orientation dispersion were more pronounced posteriorly than frontally, which is consistent with a previously described sequence of cortical development maturing earlier in the occipital cortex and completing later in frontal regions.^{60–62} Differences were also seen prominently in the region of the operculum, a region that has been repeatedly highlighted in infants with CHD. Findings of an “open operculum” with exposed insular cortex have been reported in CHD^{50,63–66} and have been associated with a poor outcome.⁶⁷

Having established group differences between infants with CHD and healthy controls, we investigated the effect of CDO₂ on development of cortical ODI. There was a widespread positive relationship between ODI and CDO₂, supporting the hypothesis that impaired oxygen delivery to the developing brain may be associated with delayed cortical microstructural development. There was no relationship between ODI and either cerebral blood flow or preductal arterial saturation when considered individually, suggesting that both

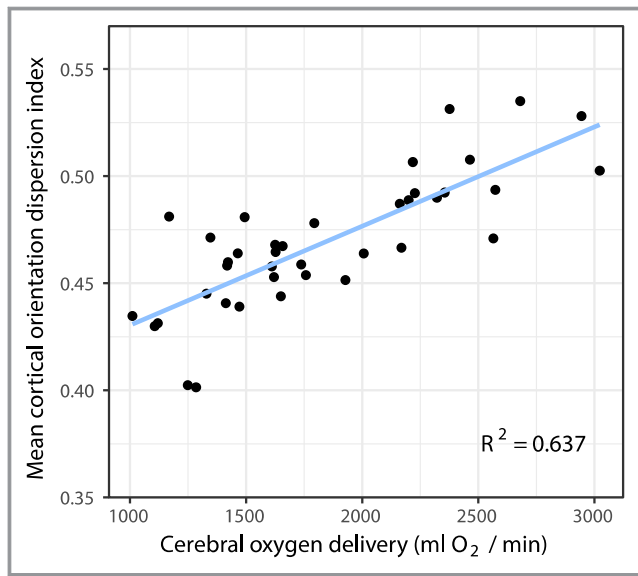

Figure 3. Visualization of the linear relationship between cerebral oxygen delivery (CDO_2) and cortical orientation dispersion index (ODI) within significant voxels from analysis displayed in Figure 2 ($n=39$). Mean ODI data were extracted for each subject from significant voxels in the statistic image after family-wise error correction for multiple comparisons at $P<0.05$.

components of CDO_2 are required to estimate oxygen delivery to the brain, and that when considered alone, neither component explains enough variance of ODI to achieve statistical significance. In the case of cerebral blood flow, this

may additionally suggest that alternative proposed metabolic substrates¹³ may be less influential. These results support recent laboratory studies, with oxygen tension shown to regulate the development of human cortical radial glia cells. Moderate and severe levels of hypoxia exert negative effects on gliogenesis, mediated via reduced numbers of preoligodendrocytes and increased numbers of reactive astrocytes derived from cortical radial glia cells.¹⁴ Equally, diminished subventricular zone neurogenesis as a result of chronic hypoxia may represent a cellular mechanism that underlies immature cortical development in the CHD population.¹⁵ Taken together, these studies support the view that oxygenation of the developing brain is a crucial factor to optimize to restore the derailing trajectory of cortical development in this population. Future serial imaging to assess cortical development in CHD through infancy and early childhood would allow us to understand if microstructural differences observed in the newborn period are simply delayed with potential for catch-up in later childhood, or if such abnormalities are permanent and persist into childhood. Such work may offer insights into whether early surgical repair may help prevent further divergence, resulting in better long-term neurodevelopmental outcomes.

There were limitations to our study. First, quantitative estimates obtained from microstructural studies are invariably model dependent, exhibiting biases and limitations that are related to model assumptions. Despite this, NODDI indices have been shown to correlate with histological changes in

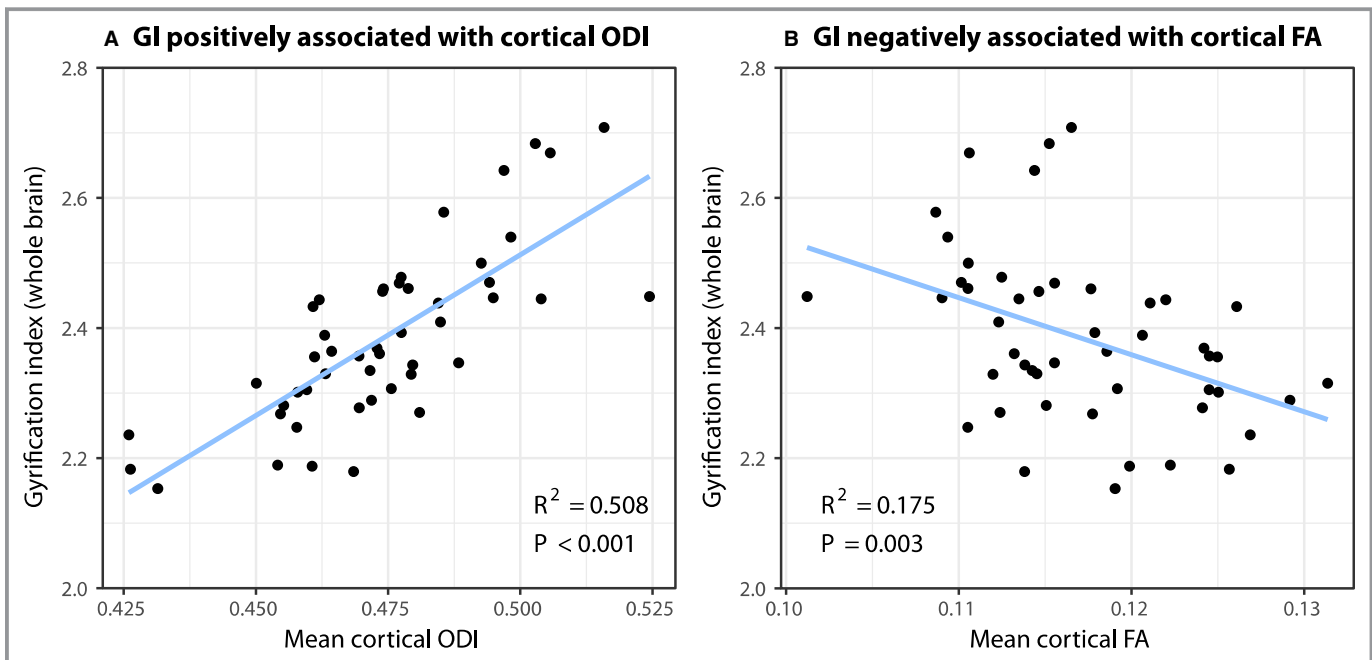

Figure 4. The linear relationship between the gyrification index (GI) and cortical diffusion measures of the orientation dispersion index (ODI) and fractional anisotropy (FA) in newborn infants with congenital heart disease ($n=48$). GI is (A) positively associated with cortical ODI and (B) negatively associated with cortical FA.

Table 3. Summary of Linear Regression Analysis of Cortical Microstructural and Macrostructural Measures in Those With Congenital Heart Disease (n=48)

	FA	ODI	Description
Gyrification index	$R^2=0.175$, $P=0.003^*$	$R^2=0.589$, $P<0.001^*$	Linear regression model
Gyrification index	$\beta=-0.304$, $P=0.090$	$\beta=0.642$, $P<0.001^*$	Linear regression model including GA at scan
Cortical gray matter volume	$R^2=0.060$, $P=0.094$	$R^2=0.170$, $P=0.004^*$	Linear regression model

Model type used is illustrated for each analysis. FA indicates fractional anisotropy; GA, gestational age; ODI, orientation dispersion index.

*A significant result using $P=0.0083$ as threshold following Bonferroni correction.

neurite geometric configuration⁵⁶ and offer a valuable proxy to underlying biological changes in microstructure. Second, CDO₂ was also measured in the postnatal period, while the most influential period on brain growth would have been in utero, and particularly during the third trimester. Despite this, we feel that postnatal CDO₂ remains a useful surrogate for severity of cardiac circulatory compromise to date, taking into account both measures of cerebral blood flow and degree of hypoxia as a result of structural changes in congenital heart disease. Third, the underlying genetic basis of CHD is becoming increasingly better understood⁶⁸ and may represent a key contributor not only to structural heart disease and associated impaired CDO₂ but also to intrinsic abnormalities in microstructural development of the brain. Future work in larger, more homogenous cohorts to characterize in utero flows, oxygen saturations, and CDO₂ will allow further correlation of CDO₂ or lesion type with measures of fetal brain development.

There are currently no validated neuroprotective therapies available for infants with CHD. Our demonstration that reduced CDO₂ is associated with impaired cortical maturation in this population supports the development of strategies to optimize fetal CDO₂. The provision of supplemental oxygen to mothers during pregnancy may enable restoration of fetal cerebral oxygen tension to levels required to prevent or reverse abnormal corticogenesis.⁶⁹ This may be most valuable in cases of critical cyanotic CHD, where a severe reduction in CDO₂ is most likely. In addition, the use of newer microstructural measures such as ODI may provide a crucial leading indicator in the postnatal period to assess the impact of novel interventions on cortical development before child neurodevelopmental outcomes can be assessed at a later age.

Acknowledgments

We are indebted to the families who supported this study. We thank the staff from the St Thomas' Neonatal Intensive Care Unit; the Evelina London Children's Hospital Fetal and Paediatric Cardiology Departments; the Evelina London Paediatric Intensive Care Unit; the Centre for the Developing Brain at King's College London; our research radiologists, including Sophie Arulkumaran, Kelly Pegoretti, and Olivia Carney; our research radiographers, including Emer Hughes, Joanna Allsop, Ana Dos Santos Gomes, and Elaine Green;

Jiaying Zhang for assistance with diffusion modeling; and our neonatal scanning team including Katy Vecchiato, Julia Wurie, José Bueno Conde, Maryann Sharma, Beatriz Santamaria, Camilla O'Keeffe, and Jacqueline Brandon, whose energy and expertise made this study possible.

Sources of Funding

This research was funded by the British Heart Foundation (FS/15/55/31649) and Medical Research Council UK (MR/L011530/1). This work received funding from the European Research Council under the European Union's Seventh Framework Programme (FP7/20072013)/ERC grant agreement no. 319456 (dHCP project), and was supported by the Wellcome Engineering and Physical Sciences Research Council Centre for Medical Engineering at Kings College London (WT 203148/Z/16/Z), MRC strategic grant MR/K006355/1, Medical Research Council Centre grant MR/N026063/1, and by the National Institute for Health Research Biomedical Research Centre based at Guy's and St Thomas' NHS Foundation Trust and Kings College London. Dr O'Muircheartaigh is supported by a Sir Henry Dale Fellowship jointly funded by the Wellcome Trust and the Royal Society (206675/Z/17/Z). The views expressed are those of the authors and not necessarily those of the NHS, the National Institute for Health Research, or the Department of Health.

Disclosures

None.

References

- van der Bom T, Zomer AC, Zwinderman AH, Meijboom FJ, Bouma BJ, Mulder BJM. The changing epidemiology of congenital heart disease. *Nat Rev Cardiol*. 2011;8:50–60.
- Marino BS, Lipkin PH, Newburger JW, Peacock G, Gerdes M, Gaynor JW, Mussatto KA, Uzark K, Goldberg CS, Johnson WH, Li J, Smith SE, Bellinger DC, Mahle WT. Neurodevelopmental outcomes in children with congenital heart disease: evaluation and management: a scientific statement from the American Heart Association. *Circulation*. 2012;126:1143–1172.
- Bellinger DC, Wypij D, Rivkin MJ, Demaso DR, Robertson RL, Dunbar-Masterson C, Rappaport LA, Wernovsky G, Jonas RA, Newburger JW. Adolescents with d-transposition of the great arteries corrected with the arterial switch procedure: neuropsychological assessment and structural brain imaging. *Circulation*. 2011;124:1361–1369.

4. Zeng S, Zhou QC, Zhou JW, Li M, Long C, Peng QH. Volume of intracranial structures on three-dimensional ultrasound in fetuses with congenital heart disease. *Ultrasound Obstet Gynecol*. 2015;46:174–181.
5. Sun L, Macgowan CK, Sled JG, Yoo S-J, Manlihot C, Porayette P, Grosse-Wortmann L, Jaeggi E, McCrindle BW, Kingdom J, Hickey E, Miller S, Seed M. Reduced fetal cerebral oxygen consumption is associated with smaller brain size in fetuses with congenital heart disease. *Circulation*. 2015;131:1313–1323. DOI: 10.1161/CIRCULATIONAHA.114.013051.
6. Clouchoux C, du Plessis AJ, Bouyssi-Kobar M, Tworetzky W, McElhinney DB, Brown DW, Gholipour A, Kudelski D, Warfield SK, McCarter RJ, Robertson RL, Evans AC, Newburger JW, Limperopoulos C. Delayed cortical development in fetuses with complex congenital heart disease. *Cereb Cortex*. 2013;23:2932–2943.
7. Limperopoulos C, Tworetzky W, McElhinney DB, Newburger JW, Brown DW, Robertson RL, Guizard N, McGrath E, Geva J, Annese D, Dunbar-Masterson C, Trainor B, Laussen PC, Du Plessis AJ. Brain volume and metabolism in fetuses with congenital heart disease: evaluation with quantitative magnetic resonance imaging and spectroscopy. *Circulation*. 2010;121:26–33.
8. Mebius MJ, Kooi EMW, Bilardo CM, Bos AF. Brain injury and neurodevelopmental outcome in congenital heart disease: a systematic review. *Pediatrics*. 2017;140:e20164055. DOI: 10.1542/peds.2016-4055.
9. Glauser TA, Rorke LB, Weinberg PM, Clancy RR. Acquired neuropathologic lesions associated with the hypoplastic left heart syndrome. *Pediatrics*. 1990;85:991–1000.
10. Ortinau C, Alexopoulos D, Dierker D, Van Essen D, Beca J, Inder T. Cortical folding is altered before surgery in infants with congenital heart disease. *J Pediatr*. 2013;163:1507–1510.
11. Claessens NHPP, Moeskops P, Buchmann A, Latal B, Knirsch W, Scheer I, Isgum I, de Vries LS, Benders MJNL, von Rhein M. Delayed cortical gray matter development in neonates with severe congenital heart disease. *Pediatr Res*. 2016;80:668–674.
12. Kelly CJ, Makropoulos A, Cordero-Grande L, Hutter J, Price A, Hughes E, Murgasova M, Teixeira RPAG, Steinweg JK, Kulkarni S, Rahman L, Zhang H, Alexander DC, Pushparajah K, Rueckert D, Hajnal JV, Simpson J, Edwards AD, Rutherford MA, Counsell SJ. Impaired development of the cerebral cortex in infants with congenital heart disease is correlated to reduced cerebral oxygen delivery. *Sci Rep*. 2017;7:15088.
13. Rudolph AM. Impaired cerebral development in fetuses with congenital cardiovascular malformations: is it the result of inadequate glucose supply? *Pediatr Res*. 2016;80:172–177.
14. Ortega JA, Sirois CL, Memi F, Glidden N, Zecevic N. Oxygen levels regulate the development of human cortical radial glia cells. *Cereb Cortex*. 2017;27:3736–3751.
15. Morton PD, Korotcova L, Lewis BK, Bhuvanendran S, Ramachandra SD, Zurakowski D, Zhang J, Mori S, Frank JA, Jonas RA, Gallo V, Ishibashi N. Abnormal neurogenesis and cortical growth in congenital heart disease. *Sci Transl Med*. 2017;9:eaah7029.
16. Wang X, Studholme C, Grigsby PL, Frias AE, Cuzon Carlson VC, Kroenke CD. Folding, but not surface area expansion, is associated with cellular morphological maturation in the fetal cerebral cortex. *J Neurosci*. 2017;37:1971–1983.
17. Winston GP, Micallef C, Symms MR, Alexander DC, Duncan JS, Zhang H. Advanced diffusion imaging sequences could aid assessing patients with focal cortical dysplasia and epilepsy. *Epilepsy Res*. 2014;108:336–339.
18. Zhang H, Schneider T, Wheeler-Kingshott CA, Alexander DC. NODDI: practical in vivo neurite orientation dispersion and density imaging of the human brain. *Neuroimage*. 2012;61:1000–1016.
19. Ewer AK, Middleton LJ, Furmston AT, Bhoyar A, Daniels JP, Thangaratinam S, Deeks JJ, Khan KS. Pulse oximetry screening for congenital heart defects in newborn infants (PulseOx): a test accuracy study. *Lancet*. 2011;378:785–794.
20. Hughes E, Winchman T, Padormo F, Teixeira R, Wurie J, Sharma M, Fox M, Hutter J, Cordero-Grande L, Price AN, Allsop J, Bueno-Conde J, Tumor N, Arichi T, Edwards AD, Rutherford MA, Counsell SJ, Hajnal JV. A dedicated neonatal brain imaging system. *Magn Reson Med*. 2017;78:794–804.
21. Hutter J, Tournier JD, Price AN, Cordero-Grande L, Hughes EJ, Malik S, Steinweg J, Bastiani M, Sotiropoulos SN, Jbabdi S, Andersson J, Edwards AD, Hajnal JV. Time-efficient and flexible design of optimized multishell HARDI diffusion. *Magn Reson Med*. 2018;79:1276–1292.
22. Varela M, Groves AM, Arichi T, Hajnal JV. Mean cerebral blood flow measurements using phase contrast MRI in the first year of life. *NMR Biomed*. 2012;25:1063–1072.
23. Cordero-Grande L, Teixeira RPAG, Hughes EJ, Hutter J, Price AN, Hajnal JV. Sensitivity encoding for aligned multishot magnetic resonance reconstruction. *IEEE Trans Comput Imaging*. 2016;2:266–280.
24. Cordero-Grande L, Hughes EJ, Hutter J, Price AN, Hajnal JV. Three-dimensional motion corrected sensitivity encoding reconstruction for multi-shot multi-slice MRI: application to neonatal brain imaging. *Magn Reson Med*. 2018;79:1365–1376.
25. Kuklisova-Murgasova M, Quaghebeur G, Rutherford MA, Hajnal JV, Schnabel JA. Reconstruction of fetal brain MRI with intensity matching and complete outlier removal. *Med Image Anal*. 2012;16:1550–1564.
26. Makropoulos A, Gousias I, Ledig C, Aljabar P, Serag A, Hajnal J, Edwards AD, Counsell S, Rueckert D. Automatic whole brain MRI segmentation of the developing neonatal brain. *IEEE Trans Med Imaging*. 2014;33:1818–1831.
27. Makropoulos A, Aljabar P, Wright R, Hüning B, Merchant N, Arichi T, Tumor N, Hajnal J V., Edwards AD, Counsell SJ, Rueckert D. Regional growth and atlas of the developing human brain. *Neuroimage*. 2016;125:456–478.
28. Makropoulos A, Robinson EC, Schuh A, Wright R, Fitzgibbon S, Bozek J, Counsell SJ, Steinweg J, Vecchiato K, Passerat-Palmbach J, Lenz G, Mortari F, Tenev T, Duff EP, Bastiani M, Cordero-Grande L, Hughes E, Tumor N, Tournier J-D, Hutter J, Price AN, Teixeira RPAG, Murgasova M, Victor S, Kelly C, Rutherford MA, Smith SM, Edwards AD, Hajnal JV, Jenkinson M, Rueckert D. The developing human connectome project: a minimal processing pipeline for neonatal cortical surface reconstruction. *Neuroimage*. 2018;173:88–112.
29. Yushkevich PA, Piven J, Hazlett HC, Smith RG, Ho S, Gee JC, Gerig G. User-guided 3D active contour segmentation of anatomical structures: significantly improved efficiency and reliability. *Neuroimage*. 2006;31:1116–1128.
30. Christiaens D, Grande LC, Hutter J, Price AN, Deprez M, Hajnal JV, Tournier J-D. Learning compact q-space representations for multi-shell diffusion-weighted MRI. *arXiv*. 2018;1806.06456v2:1–15. Available at: <https://arxiv.org/abs/1806.06456v2>
31. Christiaens D, Cordero-Grande L, Pietsch M, Hutter J, Edwards AD, Deprez M, Hajnal V, Tournier J. Multi-shell SHARD reconstruction from scattered slice diffusion MRI data in the neonatal brain. *ISMRM (Paris)*. 2018;Accepted.
32. Veraart J, Novikov DS, Christiaens D, Ades-aron B, Sijbers J, Fieremans E. Denoising of diffusion MRI using random matrix theory. *Neuroimage*. 2016;142:394–406.
33. Kellner E, Dhital B, Kiselev VG, Reiser M. Gibbs-ringing artifact removal based on local subvoxel-shifts. *Magn Reson Med*. 2016;76:1574–1581.
34. Andersson JLR, Skare S, Ashburner J. How to correct susceptibility distortions in spin-echo echo-planar images: application to diffusion tensor imaging. *Neuroimage*. 2003;20:870–888.
35. Smith SM. Fast robust automated brain extraction. *Hum Brain Mapp*. 2002;17:143–155.
36. Tournier JD, Calamante F, Connelly A. MRtrix: diffusion tractography in crossing fiber regions. *Int J Imaging Syst Technol*. 2012;22:53–66.
37. Kunz N, Zhang H, Vasung L, O'Brien KR, Assaf Y, Lazeyras F, Alexander DC, Hüppi PS. Assessing white matter microstructure of the newborn with multi-shell diffusion MRI and biophysical compartment models. *Neuroimage*. 2014;96:288–299.
38. Jelescu IO, Veraart J, Adisetiyo V, Milla SS, Novikov DS, Fieremans E. One diffusion acquisition and different white matter models: how does microstructure change in human early development based on WMTI and NODDI? *Neuroimage*. 2015;107:242–256.
39. Eaton-Rosen Z, Melbourne A, Orasanu E, Cardoso MJ, Modat M, Bainbridge A, Kendall GS, Robertson NJ, Marlow N, Ourselin S. Longitudinal measurement of the developing grey matter in preterm subjects using multi-modal MRI. *Neuroimage*. 2015;111:580–589.
40. Avants B, Duda JT, Kim J, Zhang H, Pluta J, Gee JC, Whyte J. Multivariate analysis of structural and diffusion imaging in traumatic brain injury. *Acad Radiol*. 2008;15:1360–1375.
41. Jenkinson M, Smith S. A global optimisation method for robust affine registration of brain images. *Med Image Anal*. 2001;5:143–156.
42. Ball G, Srinivasan L, Aljabar P, Counsell SJ, Durighel G, Hajnal JV, Rutherford MA, Edwards AD. Development of cortical microstructure in the preterm human brain. *Proc Natl Acad Sci U S A*. 2013;110:9541–9546.
43. Smith SM, Jenkinson M, Johansen-Berg H, Rueckert D, Nichols TE, Mackay CE, Watkins KE, Ciccarelli O, Cader MZ, Matthews PM, Behrens TEJ. Tract-based spatial statistics: voxelwise analysis of multi-subject diffusion data. *Neuroimage*. 2006;31:1487–1505.
44. McLellan SA, Walsh TS. Oxygen delivery and haemoglobin. *Contin Educ Anaesth Crit Care Pain*. 2004;4:123–126.
45. Lim JM, Kingdom T, Saini B, Chau V, Post M, Blaser S, Macgowan C, Miller SP, Seed M. Cerebral oxygen delivery is reduced in newborns with congenital heart disease. *J Thorac Cardiovasc Surg*. 2016;152:1095–1103.

46. Leisch F. e1071 probability theory R package. 2017. Available at: <https://cran.r-project.org/package=e1071>. Accessed December 21, 2017.
47. Kaufman L, Rousseeuw PJ. *Finding Groups in Data*. Hoboken, NJ: John Wiley & Sons, Inc.; 1990. DOI: 10.1002/9780470316801.
48. Smith SM, Nichols TE. Threshold-free cluster enhancement: addressing problems of smoothing, threshold dependence and localisation in cluster inference. *Neuroimage*. 2009;44:83–98.
49. Matthiesen NB, Henriksen TB, Gaynor JW, Agergaard P, Bach CC, Hjortdal VE, Østergaard JR. Congenital heart defects and indices of fetal cerebral growth in a nationwide cohort of 924 422 liveborn infants. *Circulation*. 2016;133:566–575.
50. Glauser TA, Rorke LB, Weinberg PM, Clancy RR. Congenital brain anomalies associated with the hypoplastic left heart syndrome. *Pediatrics*. 1990;85:984–990.
51. Bystron I, Blakemore C, Rakic P. Development of the human cerebral cortex: Boulder Committee revisited. *Nat Rev Neurosci*. 2008;9:110–122.
52. McKinstry RC, Mathur A, Miller JH, Ozcan A, Snyder AZ, Scheffé GL, Almlí CR, Shiran SI, Conturo TE, Neil JJ. Radial organization of developing preterm human cerebral cortex revealed by non-invasive water diffusion anisotropy MRI. *Cereb Cortex*. 2002;12:1237–1243.
53. Mrzljak L, Uylings HB, Kostovic I, Van Eden CG. Prenatal development of neurons in the human prefrontal cortex: I. A qualitative Golgi study. *J Comp Neurol*. 1988;271:355–386.
54. Rakic P. Developmental and evolutionary adaptations of cortical radial glia. *Cereb Cortex*. 2003;13:541–549.
55. Bataille D, O'Muircheartaigh J, Makropoulos A, Kelly CJ, Dimitrova R, Hughes EJ, Hajnal JV, Zhang H, Alexander DC, Edwards AD, Counsell SJ. Different patterns of cortical maturation before and after 38 weeks gestational age demonstrated by diffusion MRI in vivo. *Neuroimage*. 2019;185:764–775.
56. Grussu F, Schneider T, Tur C, Yates RL, Tachrount M, İlanuş A, Yiannakas MC, Newcombe J, Zhang H, Alexander DC, DeLuca GC, Gandini Wheeler-Kingshott CAM. Neurite dispersion: a new marker of multiple sclerosis spinal cord pathology? *Ann Clin Transl Neurol*. 2017;4:663–679.
57. Dean JM, McClendon E, Hansen K, Azimi-Zonooz A, Chen K, Riddle A, Gong X, Sharifnia E, Hagen M, Ahmad T, Leigland LA, Hohimer AR, Kroenke CD, Back SA. Prenatal cerebral ischemia disrupts MRI-defined cortical microstructure through disturbances in neuronal arborization. *Sci Transl Med*. 2013;5:168ra7.
58. Ortinau C, Beca J, Lambeth J, Ferdman B, Alexopoulos D, Shimony JS, Wallendorf M, Neil J, Inder T. Regional alterations in cerebral growth exist preoperatively in infants with congenital heart disease. *J Thorac Cardiovasc Surg*. 2012;143:1264–1270.
59. Licht DJ, Shera DM, Clancy RR, Wernovsky G, Montenegro LM, Nicolson SC, Zimmerman RA, Spray TL, Gaynor JW, Vossough A. Brain maturation is delayed in infants with complex congenital heart defects. *J Thorac Cardiovasc Surg*. 2009;137:529–536; discussion 536–7.
60. van der Knaap MS, van Wezel-Meijler G, Barth PG, Barkhof F, Adèr HJ, Valk J. Normal gyration and sulcation in preterm and term neonates: appearance on MR images. *Radiology*. 1996;200:389–396.
61. Delpolyi AR, Mukherjee P, Gill K, Henry RG, Partridge SC, Veeraraghavan S, Jin H, Lu Y, Miller SP, Ferriero DM, Vigneron DB, Barkovich AJ. Comparing microstructural and macrostructural development of the cerebral cortex in premature newborns: diffusion tensor imaging versus cortical gyration. *Neuroimage*. 2005;27:579–586.
62. Armstrong E, Schleicher A, Omran H, Curtis M, Zilles K. The ontogeny of human gyrification. *Cereb Cortex*. 1995;5:56–63.
63. Tatum WO, Coker SB, Ghobrial M, Abd-Allah S. The open opercular sign: diagnosis and significance. *Ann Neurol*. 1989;25:196–199.
64. Mahle WT, Tavani F, Zimmerman RA, Nicolson SC, Galli KK, Gaynor JW, Clancy RR, Montenegro LM, Spray TL, Rosetta M, Wernovsky G, Kurth CD, Chiavacci RM, Wernovsky G, Kurth CD. An MRI study of neurological injury before and after congenital heart surgery. *Circulation*. 2002;106:1109–1114.
65. Awate SP, Yushkevich PA, Song Z, Licht DJ, Gee JC. Cerebral cortical folding analysis with multivariate modeling and testing: studies on gender differences and neonatal development. *Neuroimage*. 2010;53:450–459.
66. Licht DJ, Wang J, Silvestre DW, Nicolson SC, Montenegro LM, Wernovsky G, Tabbutt S, Durning SM, Shera DM, Gaynor JW, Spray TL, Clancy RR, Zimmerman RA, Detre JA. Preoperative cerebral blood flow is diminished in neonates with severe congenital heart defects. *J Thorac Cardiovasc Surg*. 2004;128:841–849.
67. Chen CY, Zimmerman RA, Faro S, Parrish B, Wang Z, Bilaniuk LT, Chou TY. MR of the cerebral operculum: abnormal opercular formation in infants and children. *AJNR Am J Neuroradiol*. 1996;17:1303–1311.
68. Zaidi S, Brueckner M. Genetics and genomics of congenital heart disease. *Circ Res*. 2017;120:923–940.
69. Seed M. Maternal hyperoxygenation in congenital heart Disease (MATCH). ClinicalTrials.gov. Available at: <https://clinicaltrials.gov/ct2/show/NCT03136835>. Accessed January 26, 2018.

SUPPLEMENTAL MATERIAL

Table S1. Differences in mean cortical microstructure and cerebral oxygen delivery between those with and without punctate white matter lesions.

	No punctates (n=33)	Punctate lesions (n=15)	P-value
Mean cortical FA	0.12	0.12	0.342
Mean cortical MD ($10^{-3}\text{mm}^2.\text{s}^{-1}$)	1.16	1.18	0.355
Mean cortical NDI	0.27	0.26	0.317
Mean cortical ODI	0.48	0.47	0.062
Cerebral oxygen delivery (ml/min)	1876	1716	0.654

Groups compared using a general linear model using post-menstrual age as a covariate. FA indicates fractional anisotropy; MD, mean diffusivity; NDI, neurite density index; ODI, orientation dispersion index.

Table S2. Differences in mean brain volume, regional brain volumes, and mean diffusion measures, between those with congenital heart disease (CHD) and age-matched controls.

	CHD (n=48)	Controls (n=48)	P-value
Total brain volume (ml)	311.3	330.0	0.001
Cortical grey matter volume (ml)	122.3	130.5	0.001
Frontal grey matter volume (ml)	41.3	43.4	0.008
Parietal grey matter volume (ml)	28.4	30.5	< 0.001
Temporal grey matter volume (ml)	25.6	27.5	< 0.001
Occipital grey matter volume (ml)	18.7	20.2	0.002
Whole cortex mean FA	0.1171	0.1160	0.311
Whole cortex mean MD ($10^{-3}\text{mm}^2.\text{s}^{-1}$)	0.0012	0.0012	0.212
Whole cortex mean NDI	0.2652	0.2666	0.496
Whole cortex mean ODI	0.4740	0.4840	0.002
Significant regions only mean FA	0.1266	0.1140	n/a
Significant regions only mean ODI	0.4605	0.4897	n/a

Groups compared using a general linear model using post-menstrual age as a covariate. Mean values of FA/ODI for regions of difference identified during voxel-wise analysis are presented for descriptive purposes. FA indicates fractional anisotropy; MD, mean diffusivity; NDI, neurite density index; ODI, orientation dispersion index.

Figure S1. (a) Mean orientation dispersion index (ODI) and (b) fractional anisotropy (FA) from significant cortical regions plotted against gestational age at scan, for both congenital heart disease (CHD, open blue marker, n=48) and control (closed orange marker, n=48) groups.



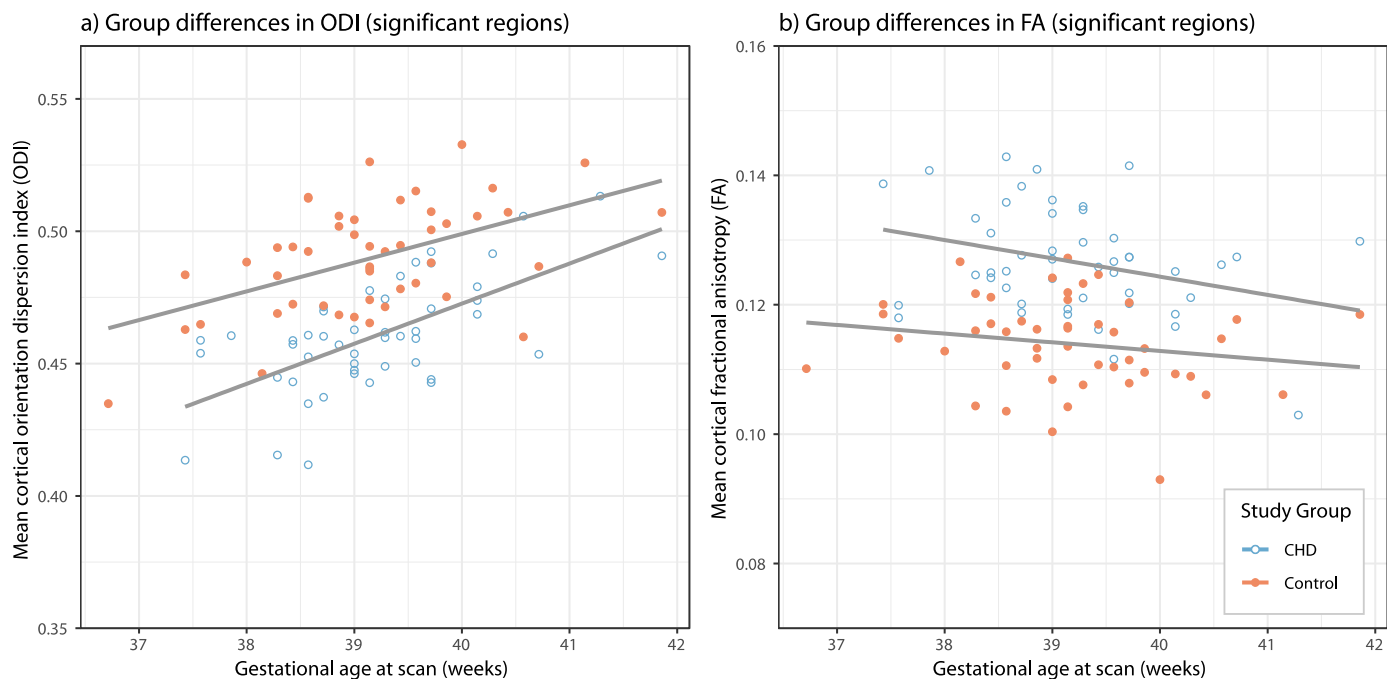

Significant cortical regions identified by cross-subject voxel-wise statistical analysis performed using FSL Randomise v2.9, with a general linear model (GLM) used to assess group differences (as demonstrated in Figure 1).

Figure S2. Infants with congenital heart disease (CHD, n=37) exhibit impaired orientation dispersion index compared to healthy age-matched controls (n=37), overlaid on the mean orientation dispersion index (ODI) template.



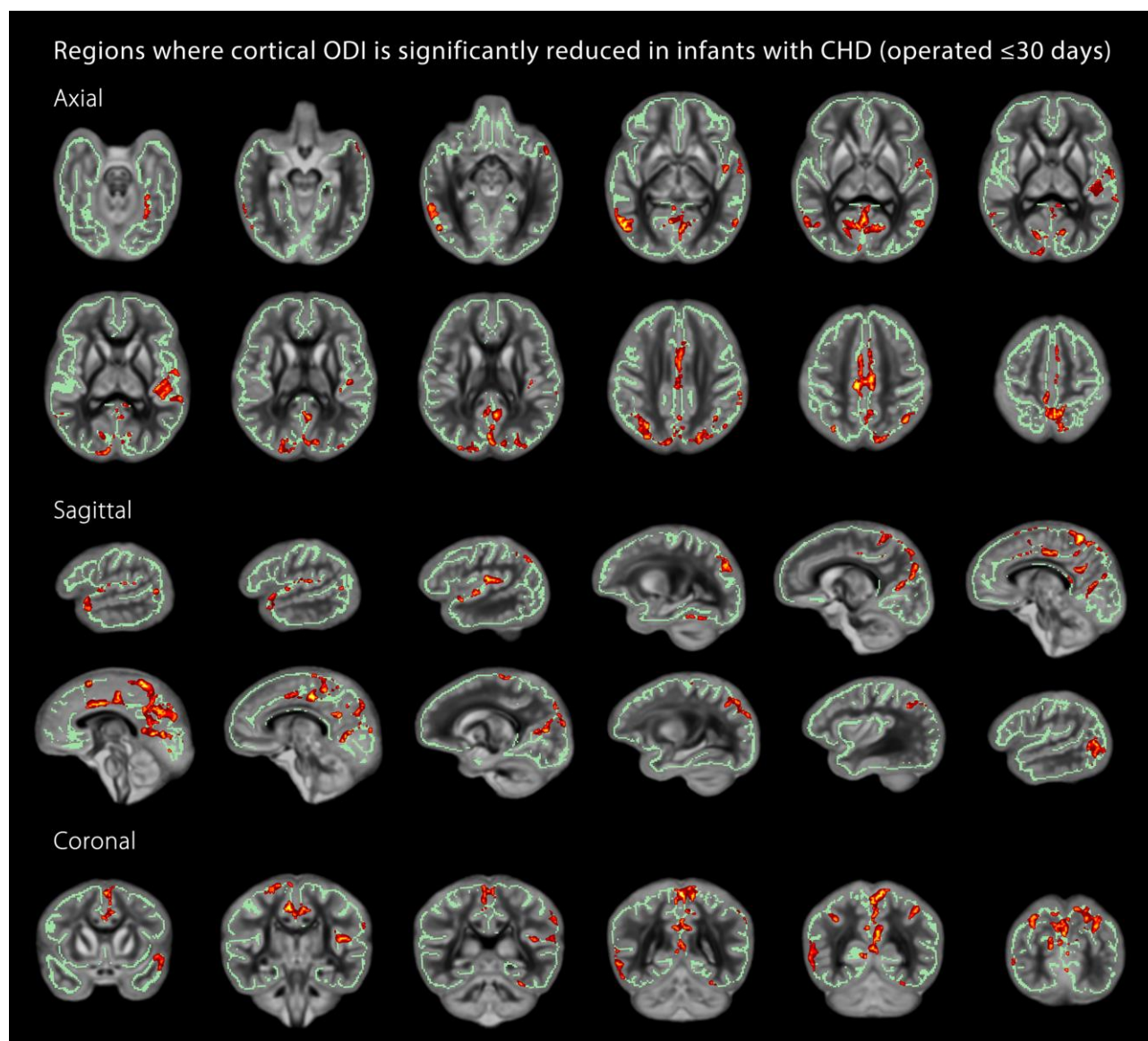

Red-Yellow indicates $P < 0.05$ after family-wise error correction for multiple comparisons following threshold-free cluster enhancement. Results are shown overlaid on the mean cortical skeleton (green). Cross-subject voxel-wise statistical analysis performed using FSL Randomise v2.9, with a general linear model (GLM) used to assess group differences between diffusion measures of infants with CHD and healthy controls. Both analyses included gestational age at birth and at scan as covariates. Number of permutations was 10,000. Left-right orientation is according to radiological convention.