

## King's Research Portal

DOI:

[10.1016/S0140-6736\(18\)32490-5](https://doi.org/10.1016/S0140-6736(18)32490-5)

*Document Version*

Publisher's PDF, also known as Version of record

[Link to publication record in King's Research Portal](#)

*Citation for published version (APA):*

Lloyd, D. F. A., Pushparajah, K., Simpson, J. M., Van Amerom, J. F. P., Van Poppel, M. P. M., Schulz, A., Kainz, B., Deprez, M., Lohezic, M., Allsop, J., Mathur, S., Bellsham-revell, H., Vigneswaran, T., Charakida, M., Miller, O., Zidere, V., Sharland, G., Rutherford, M., Hajnal, J. V., ... Lloyd, D. (2019). Three-dimensional visualisation of the fetal heart using prenatal MRI with motion-corrected slice-volume registration: a prospective, single-centre cohort study. *The Lancet*, 393(10181), 1619-1627. [https://doi.org/10.1016/S0140-6736\(18\)32490-5](https://doi.org/10.1016/S0140-6736(18)32490-5)

### Citing this paper

Please note that where the full-text provided on King's Research Portal is the Author Accepted Manuscript or Post-Print version this may differ from the final Published version. If citing, it is advised that you check and use the publisher's definitive version for pagination, volume/issue, and date of publication details. And where the final published version is provided on the Research Portal, if citing you are again advised to check the publisher's website for any subsequent corrections.

### General rights

Copyright and moral rights for the publications made accessible in the Research Portal are retained by the authors and/or other copyright owners and it is a condition of accessing publications that users recognize and abide by the legal requirements associated with these rights.

- Users may download and print one copy of any publication from the Research Portal for the purpose of private study or research.
- You may not further distribute the material or use it for any profit-making activity or commercial gain
- You may freely distribute the URL identifying the publication in the Research Portal

### Take down policy

If you believe that this document breaches copyright please contact [librarypure@kcl.ac.uk](mailto:librarypure@kcl.ac.uk) providing details, and we will remove access to the work immediately and investigate your claim.

# Three-dimensional visualisation of the fetal heart using prenatal MRI with motion-corrected slice-volume registration: a prospective, single-centre cohort study



David F A Lloyd, Kuberan Pushparajah, John M Simpson, Joshua F P van Amerom, Milou P M van Poppel, Alexander Schulz, Bernard Kainz, Maria Deprez, Maelene Lohezic, Joanna Allsop, Sujeev Mathur, Hannah Bellsham-Revell, Trisha Vigneswaran, Marietta Charakida, Owen Miller, Vita Zidere, Gurleen Sharland, Mary Rutherford, Joseph V Hajnal, Reza Razavi



## Summary

**Background** Two-dimensional (2D) ultrasound echocardiography is the primary technique used to diagnose congenital heart disease before birth. There is, however, a longstanding need for a reliable form of secondary imaging, particularly in cases when more detailed three-dimensional (3D) vascular imaging is required, or when ultrasound windows are of poor diagnostic quality. Fetal MRI, which is well established for other organ systems, is highly susceptible to fetal movement, particularly for 3D imaging. The objective of this study was to investigate the combination of prenatal MRI with novel, motion-corrected 3D image registration software, as an adjunct to fetal echocardiography in the diagnosis of congenital heart disease.

**Methods** Pregnant women carrying a fetus with known or suspected congenital heart disease were recruited via a tertiary fetal cardiology unit. After initial validation experiments to assess the general reliability of the approach, MRI data were acquired in 85 consecutive fetuses, as overlapping stacks of 2D images. These images were then processed with a bespoke open-source reconstruction algorithm to produce a super-resolution 3D volume of the fetal thorax. These datasets were assessed with measurement comparison with paired 2D ultrasound, structured anatomical assessment of the 2D and 3D data, and contemporaneous, archived clinical fetal MRI reports, which were compared with postnatal findings after delivery.

**Findings** Between Oct 8, 2015, and June 30, 2017, 101 patients were referred for MRI, of whom 85 were eligible and had fetal MRI. The mean gestational age at the time of MRI was 32 weeks (range 24–36). High-resolution (0.50–0.75 mm isotropic) 3D datasets of the fetal thorax were generated in all 85 cases. Vascular measurements showed good overall agreement with 2D echocardiography in 51 cases with paired data (intra-class correlation coefficient 0.78, 95% CI 0.68–0.84), with fetal vascular structures more effectively visualised with 3D MRI than with uncorrected 2D MRI (657 [97%] of 680 anatomical areas identified vs 358 [53%] of 680 areas;  $p < 0.0001$ ). When a structure of interest was visualised in both 2D and 3D data ( $n=358$ ), observers gave a higher diagnostic quality score for 3D data in 321 (90%) of cases, with 37 (10%) scores tied with 2D data, and no lower scores than for 2D data (Wilcoxon signed rank test  $p < 0.0001$ ). Additional anatomical features were described in ten cases, of which all were confirmed postnatally.

**Interpretation** Standard fetal MRI with open-source image processing software is a reliable method of generating high-resolution 3D imaging of the fetal vasculature. The 3D volumes produced show good spatial agreement with ultrasound, and significantly improved visualisation and diagnostic quality compared with source 2D MRI data. This freely available combination requires minimal infrastructure, and provides safe, powerful, and highly complementary imaging of the fetal cardiovascular system.

**Funding** Wellcome Trust/EPSRC Centre for Medical Engineering, National Institute for Health Research.

**Copyright** © 2019 The Author(s). Published by Elsevier Ltd. This is an Open Access article under the CC BY 4.0 license.

## Introduction

The normal physiological changes that accompany the transitional circulation after birth can have profound effects on newborns with congenital heart disease, the most prevalent group of birth defects worldwide. Detecting severe cardiovascular malformations before birth provides an opportunity for potentially life-saving care to be delivered immediately after delivery, improving postnatal outcomes,<sup>1–4</sup> and allowing time for parents to process the potential implications for the child and their family.

Throughout most of the past century, understanding of congenital heart disease before birth was limited to post-mortem and animal studies.<sup>5</sup> The introduction of fetal echocardiography in the 1980s brought about a revolution in in-vivo prenatal diagnosis. Indeed, in most scenarios, ultrasound remains the method of choice because of its ease of use, speed, and high diagnostic accuracy.<sup>4,6,7</sup> However, certain fetal and maternal factors can have a deleterious effect on the quality of ultrasound image generation, specifically oligohydramnios,

*Lancet* 2019; 393: 1619–27

Published Online  
March 22, 2019  
[http://dx.doi.org/10.1016/S0140-6736\(18\)32490-5](http://dx.doi.org/10.1016/S0140-6736(18)32490-5)

See [Comment](#) page 1574

School of Biomedical Engineering & Imaging Sciences, King's College London, King's Health Partners, St Thomas' Hospital, London, UK (D F A Lloyd MPhil, K Pushparajah MD, J F P van Amerom BSc, M P M van Poppel MD, A Schulz, B Kainz PhD, M Deprez PhD, M Lohezic PhD, J Allsop, Prof M Rutherford MD, Prof J V Hajnal PhD, Prof R Razavi MD); Department of Congenital Heart Disease, Evelina London Children's Hospital, Guy's and St Thomas' NHS Foundation Trust, London, UK (D F A Lloyd, K Pushparajah, Prof J M Simpson MD, S Mathur MD, H Bellsham-Revell MD, T Vigneswaran MRCPCH, M Charakida PhD, V Zidere MD, Prof G Sharland MD, Prof R Razavi, O Miller MD); and Department of Computing (BioMedIA), Imperial College London, London, UK (B Kainz)

Correspondence to:  
Prof Reza Razavi, Division of Imaging Sciences and Biomedical Engineering King's College London, St Thomas' Hospital, London SE1 7EH, UK  
[reza.razavi@kcl.ac.uk](mailto:reza.razavi@kcl.ac.uk)

### Research in context

#### Evidence before this study

The antenatal diagnosis of congenital heart disease has become routine in the UK and many other countries with the use of ultrasound, both at 20-week screening scans and at specialist fetal cardiac centres. However, some important aspects of congenital heart disease remain difficult to diagnose with ultrasound, even in the hands of experts, with no reliable alternative. Although several exploratory studies have investigated the potential of two-dimensional (2D) fetal MRI for cardiac imaging, uncontrolled fetal motion during acquisition is consistently cited as a cause of poor reliability, particularly when examining the small, complex three-dimensional (3D) structures of the fetal cardiovascular system. A reliable alternative to ultrasound has thus remained elusive. However, recent innovations in post-hoc image processing algorithms, enabled by advances in modern graphical processing units, have shown promising early results in a research setting, using multiple overlapping 2D MRI images to generate navigable, high-resolution 3D volumes of the brain and thorax in healthy fetuses. This combination has yet to be explored in clinical practice.

#### Added value of this study

By combining standard 2D fetal MRI images with novel motion-corrected slice-volume registration software, we were able to generate a high-resolution, 3D volume of the fetal heart in 85 fetuses with known congenital heart disease. Accuracy of the 3D dataset was validated by comparison with measurements made with paired ultrasound data, with structured clinical analysis showing a significantly better ability to visualise the fetal vascular anatomy compared with source 2D MRI images. In ten fetuses, new anatomical features were described that had previously been undetected, all of which were confirmed postnatally.

#### Implications of all the available evidence

The combination of standard fetal MRI sequences with novel, open-source image processing techniques is a reliable and accurate means of generating detailed 3D imaging of the fetal heart. These methods require minimal additional infrastructure and offer a safe, powerful, and highly complementary adjunct to ultrasound in the diagnosis of congenital heart disease before birth.

advanced gestational age, unfavourable fetal lie, maternal abdominal wall scar, or maternal obesity,<sup>8</sup> and some elements of diagnosis, such as pulmonary arterial and venous connections, aortic arch morphology, and branching patterns of the head and neck vessels, can be difficult to elucidate using two-dimensional (2D) imaging alone.<sup>4,9–11</sup> Despite major advances in postnatal cardiovascular imaging in the intervening decades, a safe, reliable adjunct to fetal echocardiography has remained elusive. Three-dimensional (3D) fetal echocardiographic techniques, such as spatiotemporal image correlation imaging (STIC), are prone to many of the same limitations as 2D echocardiography, and to fetal motion. Thus these techniques have poor reliability in clinical practice, and have seen limited uptake despite being available for more than 10 years.<sup>12</sup> MRI, a safe and established adjunct for imaging other fetal organs, such as the fetal brain,<sup>13</sup> can provide static and dynamic imaging of the fetal heart and vasculature; however, these images are limited to 2D interpretation only, with uncontrolled fetal motion being a major challenge for both acquisition and analysis.<sup>14,15</sup>

However, innovations in post-hoc image processing algorithms have shown promising results in a research setting, with 2D MRI images being used to generate static 3D volumes of the fetal brain,<sup>16,17</sup> lungs,<sup>18</sup> and placenta.<sup>19</sup> Here, we assess the first direct clinical application of these novel computational techniques in the prenatal diagnosis of congenital heart disease, exploring whether they could fulfil a longstanding need for a reliable and accurate form of complementary 3D imaging in this group.

## Methods

### Study design and participants

Pregnant women carrying a fetus with known or suspected congenital heart disease (diagnosed by fetal echocardiography), were recruited via a tertiary fetal cardiology unit, Evelina London Children's Hospital (London, UK). Referrals were encouraged in cases for which 3D visualisation could offer clinically useful complementary imaging, at the discretion of the attending fetal cardiologist (JMS, VZ, GS, OM, TV, or MC). All participants were recruited to one of two long-running fetal imaging studies that allowed for the development of fetal cardiac MRI (REC 07/H0707/105, REC 14/LO/1806) and provided written consent. Eligible women had a pregnancy of 18 weeks or longer at the time of the scan and were aged 18 years or older. Women were excluded if they weighed more than 125 kg, had claustrophobia, had a contraindication to MRI, or were unable to understand study information given in written form and explained verbally.

### Procedures

All fetal data were acquired with a 1.5 Tesla Ingenia MRI system (Philips, Best, Netherlands) using standard T2-weighted single-shot fast spin echo (SSFSE) sequences, which produce black-blood-like contrast between the fetal vessels and the surrounding tissues. Source images consisted of six to 12 multi-slice stacks of 2D images, acquired to cover the fetal thorax in three orthogonal planes. Sequence parameters were: repetition time 20000 ms, echo time 50 ms, flip angle 90°, voxel size 1.25×1.25 mm, slice thickness 2.5 mm, and slice overlap 1.25 mm. Total scan time per stack (approximately 100 slices) was roughly

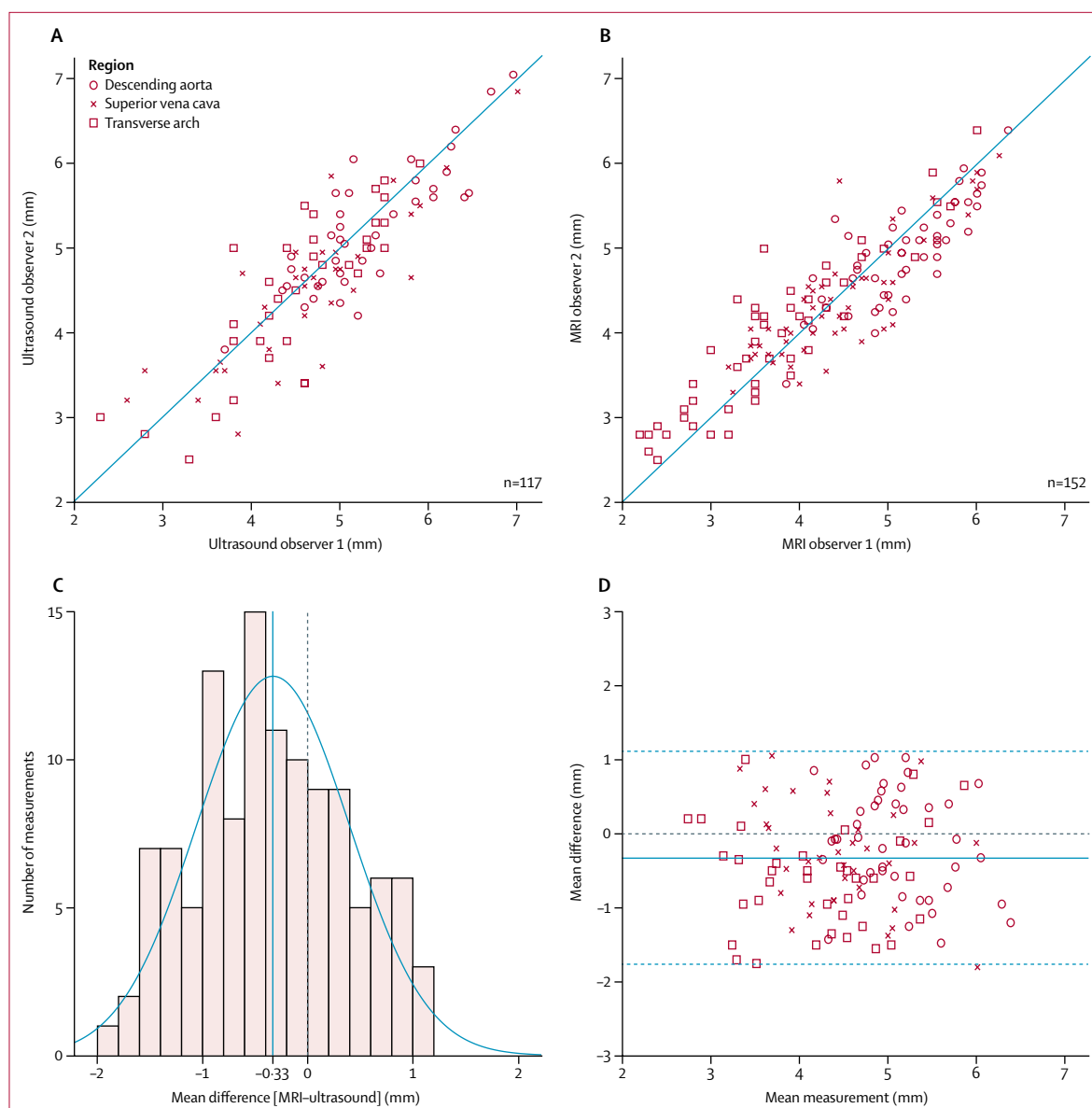

**Figure 1: Scatter plots comparing measurements from two independent observers for echocardiography (A) and MRI (B)**

The blue line represents the line of equality in both panels. The distribution of errors is shown in panel C, with the Bland-Altman plot in panel D. There was a small but significant mean bias of  $-0.33$  mm (95% CI  $-0.46$  mm to  $-0.20$  mm;  $p < 0.0001$ ) in favour of larger echocardiography measurements of the same structure when compared with MRI.

100 s, depending on patient characteristics. A 3D mask of the fetal thorax was generated from the image stack with the least movement artifact; this stack was also used as the initial registration target. The remaining stacks were then automatically processed using a bespoke motion-correction algorithm, adapted from source code developed by our institutions, and publicly available under a creative commons public licence.<sup>16,17</sup> In technical terms, the algorithm applies an iterative loop to optimise 2D-to-3D registration on the basis of image intensities, incorporating edge-preserving anisotropic diffusion filtering and automatic exclusion of outlier data. In effect, the software

repositions each individual 2D image within a 3D space, aligning them to the correct orientation within an evolving 3D volume, while simultaneously excluding motion-corrupted or noise-corrupted data that vary beyond statistically defined limits. To account for relative or non-rigid transformations between slices (caused, for example, by fetal movement relative to the uterus, fetal limb movement, or maternal respiration) the masked area is treated as a single patch, with computation focused on this region only.<sup>17</sup> Acceptable computing time (approximately 5–10 min per reconstruction)<sup>17</sup> was achieved via parallel implementation of the motion compensation algorithms



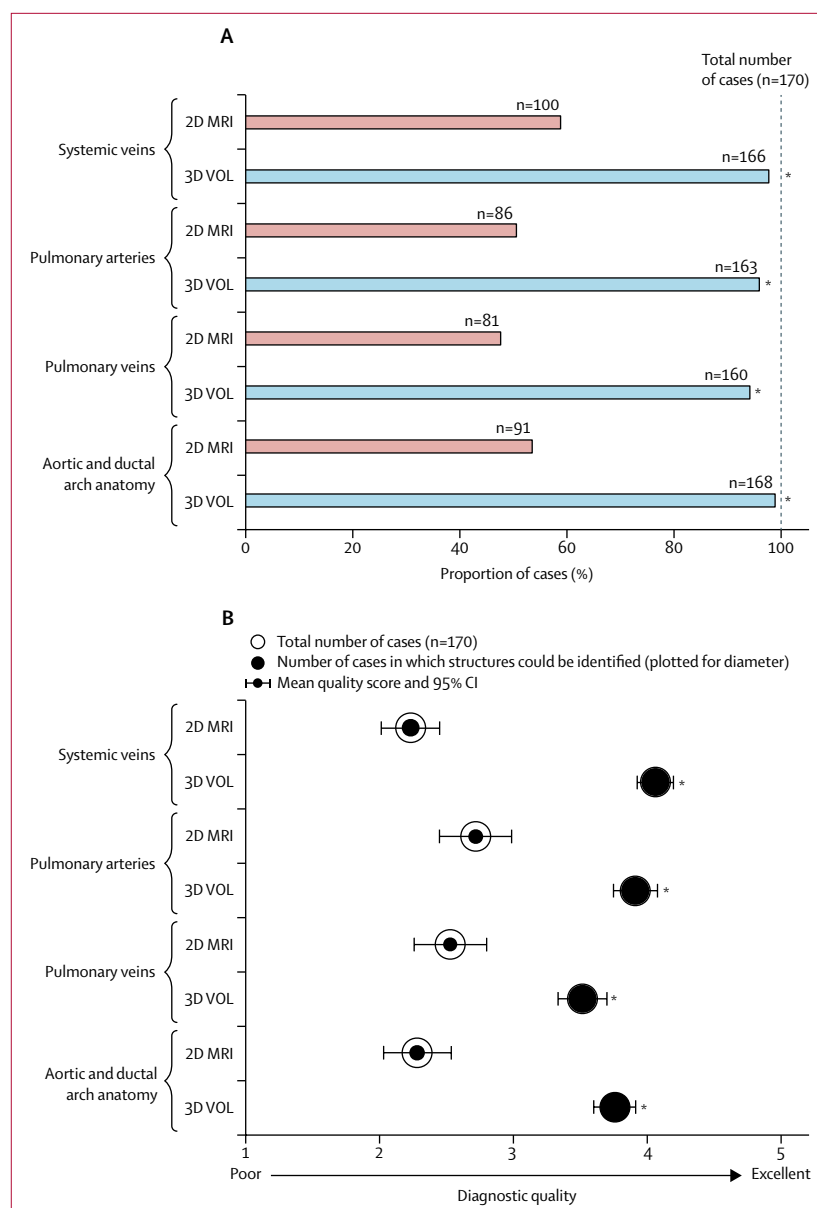

**Figure 2: Results of structured anatomical assessment from two independent observers, shown by anatomical category**

(A) Proportion of all cases in which structures of interest could be identified. (B) Diagnostic quality assessment. 2DMRI=two-dimensional MRI data. 3DVOL=three-dimensional motion-corrected MRI volume. \* $p<0.0001$ .

See Online for appendix

on a graphics processing unit; we used a standard computer with a GeForce GTX TITAN X graphics processing unit.

See Online for video 1

We did an initial proof-of-concept experiment to assess the general reliability of this technique using data from a 1-day-old neonate and a healthy pregnant volunteer at 38 weeks' gestation (video 1). A standard postnatal 3D balanced steady-state free precession MRI volume was acquired in the neonate under general anaesthetic with cardiac and respiratory gating (the image contrast generated using this sequence is analogous to T2-weighted

SSFSE sequences in fetal life, due to the change in lung signal characteristics after birth). The baby had coarctation of the aorta, with a patent arterial duct supported by intravenous prostaglandin, and had cardiac MRI for clinical reasons. No intravenous contrast was used. This volume was then artificially motion-corrupted by simulating nine stacks of 2D images from the 3D dataset and altering the spatial coordinates of each image. To simulate fetal-like motion, nine stacks of 2D MRI images in the same orientation were acquired from the 38-week fetus, and then processed using the reconstruction algorithm according to the methods described above. The spatial coordinates of each image before and after registration were obtained from the log file for the reconstruction; these data were then used to simulate identical displacement in the image stacks simulated from the ground truth neonatal volume. After processing these stacks independently using the motion-correction algorithm, with no a-priori knowledge of the original dataset, we generated a 3D volume of the neonate that was anatomically identical to the original input data (appendix p 1).

To assess the general metric agreement of 3D MRI datasets with ultrasound, when feasible, a paired fetal echocardiogram (Philips EPIQ 7, Philips Healthcare, Bothell, WA, USA), was acquired within 72 h of the MRI by a clinician with experience in fetal cardiology (JMS, TV, or DFAL). These datasets were examined retrospectively by two ultrasound observers (JMS and TV) and two MRI observers (KP and DFAL). Each observer was asked to generate three separate measurements: the mean descending aorta diameter at the level of the left atrium, the mean superior vena cava diameter in a high transverse plane, and the transverse arch diameter in the same plane as the mean superior vena cava diameter (appendix p 2). The echocardiographic observers independently determined the frame of measurement and recorded the widest internal diameter of the vessel of interest. For MRI, the plane of measurement was established by each observer independently navigating a 3D dataset in a multi-planar reconstruction format.

Two observers with expertise in congenital cardiac MRI (HB-R and SM) compared 3D datasets to the source 2D MRI images. A structured anatomical assessment, according to a standard segmental approach, was done consecutively in four areas on the source 2D data, followed by reconstructed 3D data: systemic venous return, pulmonary arterial supply, pulmonary venous return, and aortic and ductal arch anatomy. Two responses were collected for each type of data: first, whether the structure(s) of interest could be visualised or not, and second, if the structure was identified, a diagnostic quality score was given, ranging from 1 (low quality) to 5 (high quality). All observations were made independently and both clinicians were masked to postnatal findings.

All MRI data in this study were contemporaneously reviewed by clinicians with expertise in congenital cardiology (DFAL, KP, RR, and MPMvP, assisted by AS).



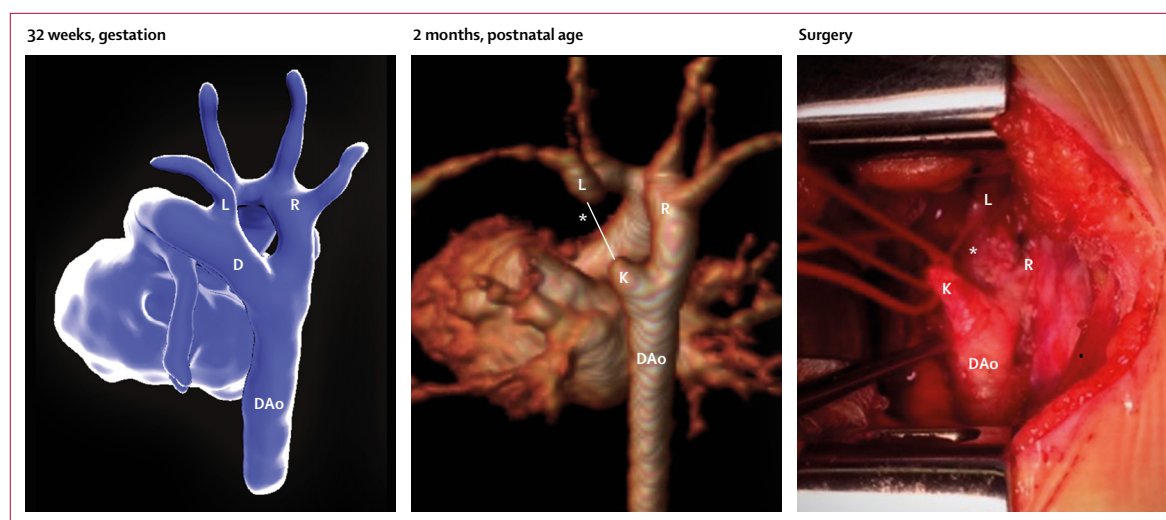

**Figure 3: Motion-corrected MRI data from a fetus with double aortic arch at 32 weeks**

Shown are the descending aorta (DAo), arterial duct (D), and left (L) and right (R) aortic arches. At 2 months postnatal age, contrast-enhanced MRI could show a right-sided arch (middle panel); however, a ligamentous remnant of the left arch was predicted on the basis of the fetal MRI findings (asterisk); this finding was confirmed at surgery (right panel). The distal remnant of the arterial duct—analogue to the diverticulum of Kommerell—is also seen (K). See video 3 for more detail.

A full written report was generated for each participant with specific regard to the anatomical areas specified by the referring physician, if applicable; reports were collaborative, with no individual comments, and were uploaded to a secure digital archive. All MRI report findings, along with relevant images, were presented to a multidisciplinary institutional panel before the birth of the affected fetus by one of the same clinicians listed previously. Because the objective was to assess MRI as a secondary diagnostic tool, observers were not masked to echocardiographic findings. If any extra-cardiac fetal abnormalities (new or known) were visualised on MRI, these were reported separately and archived in the same way as cardiac data. After delivery, a definitive cardiac diagnosis was obtained via postnatal imaging or cardiac surgery. Postnatal findings were then systematically compared with the prenatal diagnosis in each case by these same clinicians.

### Statistical analysis

We assessed inter-observer agreement of 3D MRI and ultrasound measurements by calculating the intra-class correlation coefficient, and compared the mean measurements across both methods using the intra-class correlation coefficient. A Kolmogorov–Smirnov test of normal distribution was applied to the mean differences between MRI and ultrasound measurements, after which we did a Bland–Altman analysis. We treated mean confidence scores as continuous variables and compared them using a standard *t*-test. When the structure of interest was visualised within both 2D and 3D datasets, we analysed any differences in scoring using a Wilcoxon signed rank test. We did all statistical analysis using SPSS (version 24.0).

### Role of the funding source

The funders had no role in study design, data collection, data analysis, data interpretation, or writing of the report. All named authors had access to all the data in the study and were involved in the decision to submit for publication.

### Results

Between Oct 8, 2015, and June 30, 2017, 101 patients were referred for MRI. All were carrying singleton pregnancies. Three patients fulfilled exclusion criteria: two had claustrophobia and one had undisclosed metal dental braces fitted within 24 h of MRI. Four patients delivered prematurely, before MRI could be performed, and two patients had a medical termination. Two patients could not be scanned because of inpatient medical treatment. A further five patients did not attend for MRI and did not make another appointment, leaving a total of 85 patients. The mean gestational age at MRI was 32 weeks (range 24–36; median 32 weeks [IQR 30–34]). A high-resolution 3D dataset of the fetal thorax (0.50–0.75 mm isotropic) was generated from 2D MRI images in all 85 patients. A full summary of all fetal diagnoses, imaging findings and postnatal diagnosis, is shown in the appendix (pp 5–11).

Paired MRI and echocardiography data were available for 51 patients. There was good inter-observer agreement across both methods, with an intraclass correlation coefficient of 0.92 (95% CI 0.89 to 0.95; *n*=117) for echocardiography and 0.94 (0.92 to 0.96; *n*=152) for MRI (figure 1A, 1B). There was moderate agreement between the mean measurements of the same structure across both methods (*n*=117), with an intraclass correlation coefficient of 0.78 (95% CI 0.68 to 0.84). The mean difference between MRI and echocardiographic measurements was –0.33 mm (95% CI –0.46 mm to –0.20 mm;





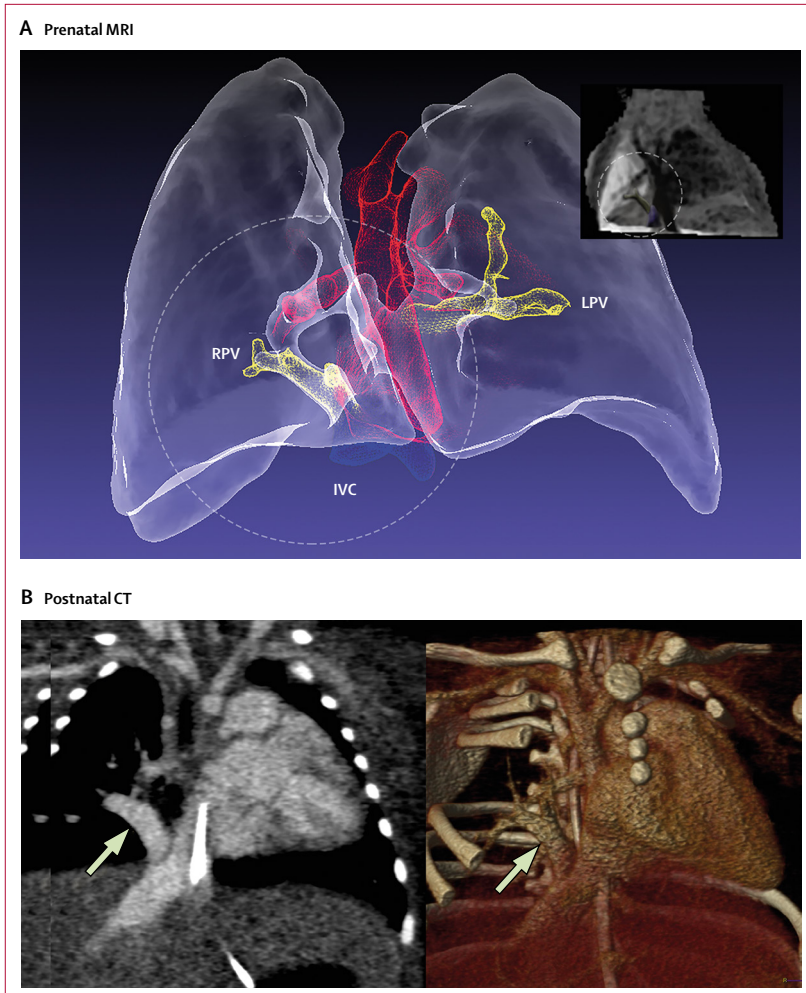

**Figure 4:** Example segmentation from motion-corrected 3D data, in a 33-week fetus referred because of abnormal right pulmonary veins on echocardiography

(A) In this anterior projection of the lungs and major blood vessels, a single right pulmonary vein (RPV) can be seen draining anomalously to the inferior vena cava (IVC) in the circled area. A single left pulmonary vein (LPV) was also noted. Inset: minimum-intensity projection of the 0.7mm isotropic volume used to generate segmentation (RPV=yellow, IVC=blue). (B) All findings were confirmed postnatally by contrast-enhanced CT, with the anomalous vein indicated with an arrow. See video 4 for more detail.

See Online for videos 2–4

$p < 0.0001$ ), suggesting a small but significant systematic bias towards smaller values from MRI compared with 2D echocardiographic measurements. A Kolmogorov–Smirnov test done on the mean differences resulted in a  $p$  value of 0.20, suggesting a normal distribution of errors (figure 1C); a Bland-Altman plot of these measurements is shown in figure 1D.

We did a structured assessment of 2D and 3D MRI data in all 85 patients. Each observer was asked to identify four anatomical areas in each fetus; these were identified in 358 (53%) of 680 instances in the 2D datasets, and 657 (97%) out of 680 instances in 3D data ( $p < 0.0001$ ). Figure 2A shows these results across the four major anatomical categories. When the structure of interest was identified, the mean overall quality score for 2D data was 2.4 out of 5 (median 2, IQR 1–3;  $n=358$ ), increasing

to 3.8 for 3D data (median 4, IQR 3–5;  $n=657$ ;  $p < 0.0001$ ). When the structure of interest was visualised in both 2D and 3D data ( $n=358$ ), observers gave a higher score for 3D data in 321 (90%) of cases, with 37 (10%) scores tied with 2D data, and no lower scores than for 2D data (Wilcoxon signed rank test  $p < 0.0001$ ). Mean scores analysed by anatomical category are shown in figure 2B.

A prenatal MRI report was generated for all patients, which was based on the analysis of both 2D and motion-corrected 3D data. Reports were focused on the aspects of fetal anatomy specified by the referring consultant (appendix pp 5–11), and each report was completed, presented, and archived before birth of the fetus. Example images from 3D reconstructed data are shown in figures 3–5; appendix p 3; videos 2–4). Definitive postnatal diagnosis was available in 83 cases, via cardiac surgery ( $n=35$ ), echocardiography ( $n=32$ ), CT ( $n=12$ ), MRI ( $n=2$ ), or cardiac catheterisation ( $n=2$ ). Two babies died soon after birth without definitive postnatal imaging: one baby with a large pulmonary arteriovenous malformation, and one with hypoplastic left heart syndrome and total anomalous pulmonary venous drainage. In both cases, a decision was made with the family to proceed with compassionate care only. No post-mortems were done.

Analysis of MRI detected additional anatomical findings in ten cases (four cases with right aortic arch found to have an aberrant left subclavian artery, three cases found to have a retro-aortic innominate vein, two cases with right aortic arch found to have a double aortic arch, and one case found to have bilateral superior vena cava; all confirmed postnatally). One case with suspected coarctation was found postnatally to have an anomalous left upper pulmonary vein, draining to the innominate vein, which had not been reported on fetal ultrasound or MRI. A summary of the diagnostic pathway for all patients referred is shown in the appendix (p 4).

Three predominant diagnostic categories emerged from the referral pattern for additional imaging. The first was aortic arch hypoplasia and suspected coarctation of the aorta ( $n=34$ ). The difficulties in accurately predicting postnatal coarctation of the aorta with prenatal imaging are well described.<sup>20</sup> Prognostic features based on the geometry of the aortic arch with respect to the arterial duct have been described using 2D echocardiography; however, specificity with these techniques is poor.<sup>21,22</sup> 3D analysis allows for a more detailed depiction of the aortic arch morphology (figure 6; video 2). Analysis of these data, in combination with other advanced echocardiographic and MRI techniques,<sup>23</sup> is the focus on ongoing research within our departments.

The second diagnostic category was right-sided or double aortic arch ( $n=27$ ). The incidence of isolated right or double aortic arch has increased markedly since the incorporation of the high mediastinal view into routine screening.<sup>24,25</sup> When there is an aberrant origin of the left subclavian artery or double aortic arch, important tracheoesophageal compression can become apparent

in early postnatal life, requiring surgical intervention. Double aortic arch can be difficult to visualise before birth,<sup>24</sup> and indeed after birth in cases when the distal left arch becomes atretic following closure of the arterial duct (a phenomenon that might be under-recognised).<sup>25</sup> 3D fetal imaging might directly inform postnatal imaging and further management in these cases (figure 4; video 3). Concomitant fetal airway imaging with 2D MRI could help stratify postnatal risk further.

The final diagnostic category was pulmonary vasculature (n=15). Abnormalities of the pulmonary arteries and veins have the greatest overall effect on long-term treatment when they are identified before birth.<sup>4</sup> They are also among the most difficult abnormalities to diagnose. Aortopulmonary collaterals, for example, can take myriad forms, with 2D echocardiographic assessment often complicated by multiple vessels passing in and out of a single sonographic plane.<sup>9,11</sup> Anomalous pulmonary venous drainage can be similarly difficult to define.<sup>10</sup> 3D visualisation can be a powerful adjunct in these cases (figures 5 and 6; video 4). Concomitant 2D MRI imaging of the fetal lungs can help to evaluate for evidence of pulmonary lymphangiectasia, an important determinant of long-term outcome in pulmonary venous obstruction.<sup>26</sup> One fetus in this study, with hypoplastic left heart syndrome and obstructed pulmonary venous return, had features of lymphangiectasia. The baby died at one day of age.

## Discussion

2D echocardiography is the mainstay for the diagnosis of congenital heart disease before birth. It is a safe and highly sensitive bedside test that can be employed from the first trimester of pregnancy.<sup>6</sup> However, there is an established and longstanding desire for a reliable adjunct to ultrasound, either because of patient-specific limitations, or in certain forms of congenital heart disease, when 3D visualisation could offer complementary anatomical information. In this study, we assessed the combination of fetal MRI with advanced open-source image processing algorithms, in terms of reliability, veracity, and clinical demand, in 85 fetuses with a range of congenital heart defects. To our knowledge, this is the largest study to date exploring the use of prenatal MRI in fetuses with congenital heart disease.

The effectiveness and reliability of most 2D MRI techniques is heavily influenced by fetal motion.<sup>8,15</sup> This limitation can lead to high incidence of failure in identifying the structure of interest,<sup>15</sup> with the loss of anatomical continuity between adjacent slices often impeding more detailed interrogation (video 1). By combining standard 2D MRI images with the motion-correction algorithms described in this study, we were able to generate a high-resolution, 3D output in all fetuses, with 90% of reconstructions showing improved diagnostic quality over the source data. In ten patients, these datasets allowed for the identification of new anatomical features



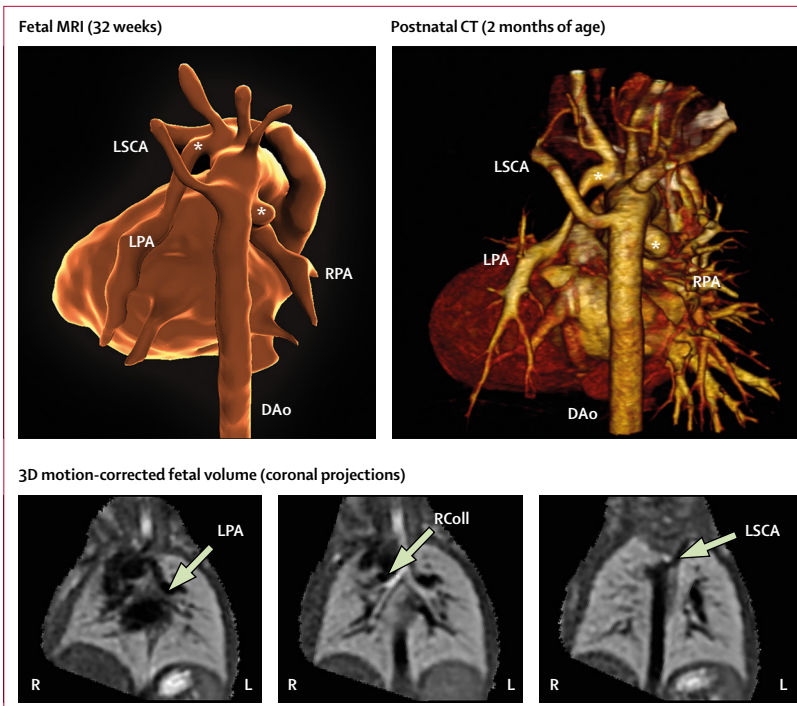

**Figure 5: Segmentation of a fetal heart from 3D data at 32 weeks in a fetus with pulmonary atresia and ventricular septal defect, right aortic arch, and disconnected pulmonary arteries**  
Fetal MRI showed two large collateral arteries (asterisks): the left pulmonary artery (LPA) was supplied by a large collateral vessel originating close to the origin of the left common carotid artery, with the right pulmonary artery (RPA) supplied by a tortuous collateral or arterial duct from the underside of the aortic arch. The left subclavian artery (LSCA) was also noted to be aberrant. All findings were confirmed with postnatal CT at 2 months (right panel). The bottom panel shows three coronal planes of the original 3D motion-corrected fetal data. These images were used for pre-birth surgical planning and parental counselling. DAo=descending aorta. RColl=right collateral.

that had not been previously described. All imaging in this study was generated from standard MRI sequences with widely available, non-modified computer hardware and software. We would anticipate less than 30 min of total MRI time and 30 min of post-processing to be ample for the majority of patients using our systems.

The ability to provide comprehensive and accurate prenatal confirmation of cardiovascular anatomy is potentially very valuable, particularly for conditions in which echocardiography can be limited, such as abnormalities of the pulmonary blood supply.<sup>9,10</sup> These patients might otherwise have waited until postnatal imaging was done to attain a similar level of confidence in diagnosis. The addition of 2D MRI imaging of the fetal lungs, airways, or other organ systems can add further valuable prognostic information in selected cases.<sup>26</sup> A comprehensive fetal diagnosis allows for unambiguous fetal counselling, as well as definitive planning of early postnatal management and surgical approach, well before the fetus is exposed to the risks of the transitional circulation.

Although these image processing techniques have previously been validated in a research setting,<sup>16</sup> this is their first application in clinical practice. The veracity of the 3D datasets was therefore explored in two ways: first,





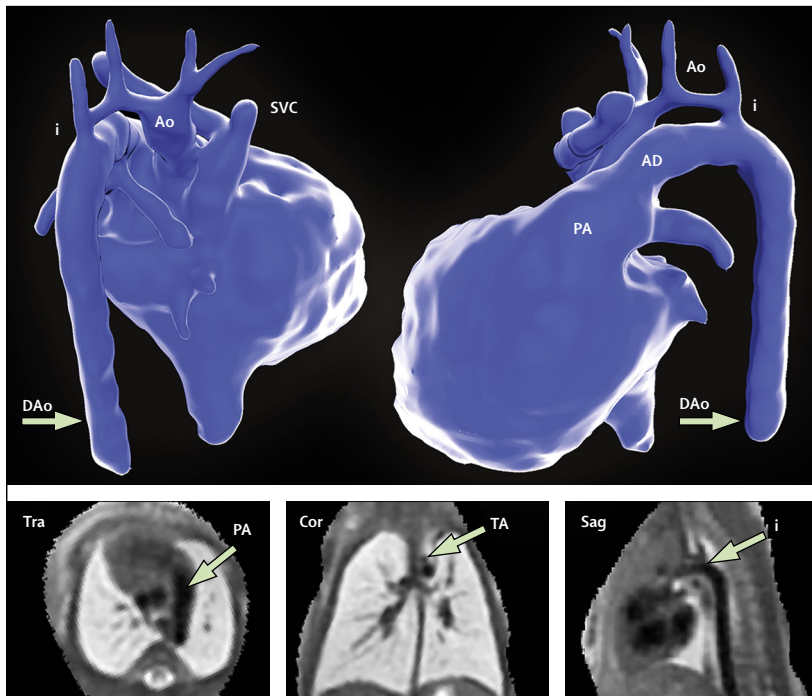

**Figure 6: Segmentation of motion-corrected MRI data of a fetus with suspected coarctation of the aorta at 33 weeks' gestation**

Posterior projection (top left) and left lateral projection (top right) are shown. The aorta (Ao), arterial duct (AD), descending aorta (DAo), aortic isthmus (i), and superior vena cava (SVC) are labelled. Coarctation was confirmed after birth and treated surgically. The bottom panel shows planes from the reconstructed 3D dataset in a transverse (Tra), coronal (Cor), and sagittal (Sag) orientation. See video 2 for more detail. TA=transverse arch. PA=pulmonary artery.

by showing anatomical congruity between a ground truth neonatal MRI volume and reconstructed 3D data from simulated fetal motion (appendix p 1) and second, in the correlation between MRI and ultrasound measurements in 51 cases with paired imaging data (figure 1). Both results were reassuring. The small but significant bias in favour of larger echocardiographic measurements could be explained by the fact that these measurements were taken at their widest point in the cardiac cycle, whereas non-gated 3D MRI volumes are effectively static averages of the maximum and minimum vascular dimensions.

Spatiotemporal image correlation is the most well described and widely available ultrasound method for 3D visualisation of the fetal vasculature. The modern version of spatiotemporal image correlation utilises a virtual 2D sweep of images from a 3D matrix array ultrasound probe, re-ordered into a single cardiac cycle to produce a four-dimensional volume for offline interrogation. The intra-cardiac anatomy is also represented, and the technique has been described as early as the first trimester. Despite these potential advantages, the technique is hindered by poor reliability in practice, with failure to obtain suitable volumes for further analysis in a third to two-thirds of cases.<sup>12,27</sup> The reliance on imaging from a single ultrasound probe means this method shares many similar limitations to general ultrasound, and, although the process only lasts a few seconds, even small amounts

of fetal or maternal motion can generate substantial stitching artifacts. The final volume is also non-isotropic, with reduced resolution in the imaging plane perpendicular to the usual acquisition planes of the probe. The MRI technique described in this study might be a promising and reliable alternative in cases where ultrasound assessment is limited. Looking forward, prospective studies directly comparing MRI with echocardiography could help to identify a robust set of fetal indications for further imaging, similar to those developed in postnatal life.

The software-based registration technique we describe is one thread amongst several exploring the potential marriage of fetal MRI with novel computational techniques. For example, methods to combine single-slice motion-correction with temporal re-ordering have been used to generate high-resolution 2D cine loops of fetal heart motion.<sup>14</sup> Combining these methods with those described here could allow for the generation of a fully spatiotemporally resolved, high-resolution four-dimensional volume of the fetal heart from MRI.<sup>28</sup> Post-hoc cardiac gating methods such as metric-optimised gating<sup>29</sup> have been used with phase contrast sequences to measure vascular flow rates in several scenarios, with T1 and T2 mapping techniques being investigated to estimate intravascular oxygen saturations.<sup>30</sup> The combination of these techniques could allow for a sophisticated multi-parametric analysis of the fetal cardiovascular system, akin to that available in postnatal life. Alongside advanced fetal ultrasound techniques<sup>23</sup> these tools could provide important insights in difficult prenatal diagnoses, such as coarctation of the aorta, as well as other strongly linked pathology, such as abnormal brain development,<sup>17,31</sup> placental dysfunction,<sup>19</sup> and long-term cardiovascular health.

The timing for MRI in this series was chosen prospectively because we felt it provided the optimum balance in terms of fetal size, stillness, and resolution. Most studies were therefore done in the early third trimester. The smaller size and increased potential range of movement of younger fetuses might affect the reliability of this technique at earlier gestation and was not formally investigated; this is an important area on which to focus future modifications. For safety and comfort in the MRI scanner, we excluded patients who weighed more than 125 kg. However, these patients can be difficult to image with ultrasound, and thus could be an important group to benefit from alternative imaging. The relative decrease in signal-to-noise ratios in heavier patients might be offset by the use of overlapping data and removal of outlying voxels in the registration algorithm. This is also an important area for future research.

Fetal cardiovascular MRI, incorporating novel open-source 3D image processing algorithms, can significantly improve the visualisation of major vascular abnormalities in late-gestation fetuses compared with 2D MRI. This freely available combination requires minimal additional infrastructure, and offers the potential for a safe, reliable

and highly complementary form of imaging of the fetal cardiovascular system.

# Contributors

DFAL was involved in the conception and design of this project, data acquisition and post-processing, statistical and clinical analysis, and the generation of this manuscript. KP and JMS were involved in the conception, design, analysis and interpretation of data, and provided clinical input and guidance. JFPvA was involved with MRI sequence development and data acquisition, initial optimisation experiments, and image reconstruction. MPMvP and AS were involved with MRI data acquisition, post-processing, and clinical analysis. BK and MD were responsible for the design and application of the registration algorithm used in this research. ML and JA were involved with MRI sequence development and data acquisition. SM and HB-R were responsible for data analysis during clinical validation experiments. TV was involved with patient recruitment and management, ultrasound data collection, analysis and interpretation, and clinical feedback. MC, OM, VZ, and GS were involved with patient recruitment, management, and clinical feedback. MR was involved with the conception and design of this project, and provided overall guidance and supervision. JH and RR were involved with the study design, analysis and interpretation of data, and provided overall guidance and supervision. All authors participated in the critical revision and final approval of this manuscript.

# Declaration of interests

We declare no competing interests.

# Acknowledgments

This work was supported by the Wellcome/Engineering and Physical Sciences Research Council Centre for Medical Engineering [WT 203148/ Z/16/Z], Wellcome Trust Innovative Engineering for Health Award [102431]. The research was funded by the National Institute for Health Research (NIHR) Biomedical Research Centre based at Guy's and St Thomas' NHS Foundation Trust and King's College London, and supported by the NIHR Clinical Research Facility at Guy's and St Thomas'. The views expressed are those of the author(s) and not necessarily those of the NHS, the NIHR, or the Department of Health. We would like to acknowledge Louise Reynolds, Carole Morland, Suzanne Hiscocks, Laura McCabe, Saheli Dodhia, Louise Rinaldi, Annette Jones, Nicky Callaghan, Judith Tenenbaum, Patrick Connolly, Adebisi Bankole, Matthew Fox, and Sophie Bertaud, without whose support this research would not have been possible.

# References

- Franklin O, Burch M, Manning N, Sleeman K, Gould S, Archer N. Prenatal diagnosis of coarctation of the aorta improves survival and reduces morbidity. *Heart* 2002; **87**: 67–69.
- Head CE, Jowett VC, Sharland GK, Simpson JM. Timing of presentation and postnatal outcome of infants suspected of having coarctation of the aorta during fetal life. *Heart* 2005; **91**: 1070–74.
- Hunter LE, Simpson JM. Prenatal screening for structural congenital heart disease. *Nat Rev Cardiol* 2014; **11**: 323–34.
- Bensemlali M, Stirnemann J, Le Bidois J, et al. Discordances Between Pre-Natal and Post-Natal Diagnoses of Congenital Heart Diseases and Impact on Care Strategies. *J Am Coll Cardiol* 2016; **68**: 921–30.
- Heymann MA, Rudolph AM. Effects of congenital heart disease on fetal and neonatal circulations. *Prog Cardiovasc Dis* 1972; **15**: 115–43.
- Allan LD, Sharland GK, Milburn A, et al. Prospective diagnosis of 1,006 consecutive cases of congenital heart disease in the fetus. *J Am Coll Cardiol* 1994; **23**: 1452–58.
- Zidere V, Bellsham-Revell H, Persico N, Allan LD. Comparison of echocardiographic findings in fetuses at less than 15 weeks' gestation with later cardiac evaluation. *Ultrasound Obstet Gynecol* 2013; **42**: 679–86.
- Votino C, Jani J, Damry N, et al. Magnetic resonance imaging in the normal fetal heart and in congenital heart disease. *Ultrasound Obstet Gynecol* 2012; **39**: 322–29.
- Vesel S, Rollings S, Jones A, Callaghan N, Simpson J, Sharland GK. Prenatally diagnosed pulmonary atresia with ventricular septal defect: echocardiography, genetics, associated anomalies and outcome. *Heart* 2006; **92**: 1501–05.
- Seale AN, Carvalho JS, Gardiner HM, et al. Total anomalous pulmonary venous connection: impact of prenatal diagnosis. *Ultrasound Obstet Gynecol* 2012; **40**: 310–18.
- Tometzki AJ, Suda K, Kohl T, Kovalchin JP, Silverman NH. Accuracy of prenatal echocardiographic diagnosis and prognosis of fetuses with conotruncal anomalies. *J Am Coll Cardiol* 1999; **33**: 1696–701.
- Goncalves LF, Espinoza J, Romero R, et al. Four-dimensional fetal echocardiography with spatiotemporal image correlation (STIC): a systematic study of standard cardiac views assessed by different observers. *J Matern Fetal Neonatal Med* 2005; **17**: 323–31.
- Griffiths PD, Bradburn M, Campbell MJ, et al. Use of MRI in the diagnosis of fetal brain abnormalities in utero (MERIDIAN): a multicentre, prospective cohort study. *Lancet* 2017; **389**: 538–46.
- van Amerom JFP, Lloyd DFA, Price AN, et al. Fetal cardiac cine imaging using highly accelerated dynamic MRI with retrospective motion correction and outlier rejection. *Magn Reson Med* 2017; **79**: 327–38.
- Lloyd DF, van Amerom JF, Pushparajah K, et al. An exploration of the potential utility of fetal cardiovascular MRI as an adjunct to fetal echocardiography. *Prenat Diagn* 2016; **36**: 916–25.
- Kuklisova-Murgasova M, Quaghebeur G, Rutherford MA, Hajnal JV, Schnabel JA. Reconstruction of fetal brain MRI with intensity matching and complete outlier removal. *Med Image Anal* 2012; **16**: 1550–64.
- Kainz B, Steinberger M, Wein W, et al. Fast volume reconstruction from motion corrupted stacks of 2D slices. *IEEE Trans Med Imaging* 2015; **34**: 1901–13.
- Kainz B, Malamateniou C, Murgasova M, et al. Motion corrected 3D reconstruction of the fetal thorax from prenatal MRI. *Med Image Comput Comput Assist Interv* 2014; **17**: 284–91.
- Miao H, Mistelbauer G, Karimov A, et al. Placenta maps: in utero placental health assessment of the human fetus. *IEEE Trans Vis Comput Graph* 2017; **23**: 1612–23.
- Sharland GK, Chan KY, Allan LD. Coarctation of the aorta: difficulties in prenatal diagnosis. *Br Heart J* 1994; **71**: 70–75.
- Jowett V, Aparicio P, Santhakumaran S, Seale A, Jicinska H, Gardiner HM. Sonographic predictors of surgery in fetal coarctation of the aorta. *Ultrasound Obstet Gynecol* 2012; **40**: 47–54.
- Familiari A, Morlando M, Khalil A, et al. Risk factors for coarctation of the aorta on prenatal ultrasound: a systematic review and meta-analysis. *Circulation* 2017; **135**: 772–85.
- Miranda JO, Hunter L, Tibby S, Sharland G, Miller O, Simpson JM. Myocardial deformation in fetuses with coarctation of the aorta: a case-control study. *Ultrasound Obstet Gynecol* 2017; **49**: 623–29.
- Zidere V, Tsapakis EG, Huggon IC, Allan LD. Right aortic arch in the fetus. *Ultrasound Obstet Gynecol* 2006; **28**: 876–81.
- Vigneswaran T V., Kapravelou E, Bell AJ, et al. Correlation of symptoms with bronchoscopic findings in children with a prenatal diagnosis of a right aortic arch and left arterial duct. *Pediatr Cardiol* 2018; **39**: 665–73.
- Victoria T, Andronikou S. The fetal MR appearance of 'nutmeg lung': findings in 8 cases linked to pulmonary lymphangiectasia. *Pediatr Radiol* 2014; **44**: 1237–42.
- Paladini D, Vassallo M, Sglavo G, Lapadula C, Martinelli P. The role of spatio-temporal image correlation (STIC) with tomographic ultrasound imaging (TUI) in the sequential analysis of fetal congenital heart disease. *Ultrasound Obs Gynecol* 2006; **27**: 555–61.
- van Amerom JFP, Lloyd DFA, Price AN, et al. Fetal whole-heart 3D cine reconstruction using motion-corrected multi-slice dynamic imaging. *arXiv* 2018; published online Dec 5. <https://arxiv.org/abs/1812.02249> (preprint).
- Seed M, van Amerom JFP, Yoo S, et al. Feasibility of quantification of the distribution of blood flow in the normal human fetal circulation using CMR: a cross-sectional study. *J Cardiovasc Magn Reson* 2012; **14**: 79.
- Portnoy S, Seed M, Sled JG, Macgowan CK. Non-invasive evaluation of blood oxygen saturation and hematocrit from T1 and T2 relaxation times: in-vitro validation in fetal blood. *Magn Reson Med* 2017; **78**: 2352–59.
- Lloyd DFA, Rutherford MA, Simpson JM, Razavi R. The neurodevelopmental implications of hypoplastic left heart syndrome in the fetus. *Cardiol Young* 2017; **27**: 217–23.