



King's Research Portal

DOI:

[10.1038/s41598-020-72009-3](https://doi.org/10.1038/s41598-020-72009-3)

Document Version

Publisher's PDF, also known as Version of record

[Link to publication record in King's Research Portal](#)

Citation for published version (APA):

Ng, I., Bonthron, A., Kelly, C., Cordero-Grande, L., Hughes, E., Price, A., Hutter, J., Victor, S., Schuh, A., Rueckert, D., Hajnal, J., Simpson, J., Edwards, D., Rutherford, M., Batalle, D., & Counsell, S. (2020). Investigating altered brain development in infants with congenital heart disease using tensor-based morphometry. *Nature Scientific Reports*, 10(1), [14909]. <https://doi.org/10.1038/s41598-020-72009-3>

Citing this paper

Please note that where the full-text provided on King's Research Portal is the Author Accepted Manuscript or Post-Print version this may differ from the final Published version. If citing, it is advised that you check and use the publisher's definitive version for pagination, volume/issue, and date of publication details. And where the final published version is provided on the Research Portal, if citing you are again advised to check the publisher's website for any subsequent corrections.

General rights

Copyright and moral rights for the publications made accessible in the Research Portal are retained by the authors and/or other copyright owners and it is a condition of accessing publications that users recognize and abide by the legal requirements associated with these rights.

- Users may download and print one copy of any publication from the Research Portal for the purpose of private study or research.
- You may not further distribute the material or use it for any profit-making activity or commercial gain
- You may freely distribute the URL identifying the publication in the Research Portal

Take down policy

If you believe that this document breaches copyright please contact librarypure@kcl.ac.uk providing details, and we will remove access to the work immediately and investigate your claim.



OPEN

Investigating altered brain development in infants with congenital heart disease using tensor-based morphometry

Isabel H. X. Ng¹, Alexandra F. Bonthron¹, Christopher J. Kelly¹, Lucilio Cordero-Grande^{1,2}, Emer J. Hughes¹, Anthony N. Price¹, Jana Hutter¹, Suresh Victor¹, Andreas Schuh³, Daniel Rueckert³, Joseph V. Hajnal^{1,4}, John Simpson⁵, A. David Edwards¹, Mary A. Rutherford¹, Dafnis Batalle^{1,6} & Serena J. Counsell¹✉

Magnetic resonance (MR) imaging studies have demonstrated reduced global and regional brain volumes in infants with congenital heart disease (CHD). This study aimed to provide a more detailed evaluation of altered structural brain development in newborn infants with CHD compared to healthy controls using tensor-based morphometry (TBM). We compared brain development in 64 infants with CHD to 192 age- and sex-matched healthy controls. T2-weighted MR images obtained prior to surgery were analysed to compare voxel-wise differences in structure across the whole brain between groups. Cerebral oxygen delivery (CDO₂) was measured in infants with CHD (n = 49) using phase contrast MR imaging and the relationship between CDO₂ and voxel-wise brain structure was assessed using TBM. After correcting for global scaling differences, clusters of significant volume reduction in infants with CHD were demonstrated bilaterally within the basal ganglia, thalami, corpus callosum, occipital, temporal, parietal and frontal lobes, and right hippocampus ($p < 0.025$ after family-wise error correction). Clusters of significant volume expansion in infants with CHD were identified in cerebrospinal fluid spaces ($p < 0.025$). After correcting for global brain size, there was no significant association between voxel-wise brain structure and CDO₂. This study localizes abnormal brain development in infants with CHD, identifying areas of particular vulnerability.

Congenital heart disease (CHD) is the most common congenital abnormality, with a reported prevalence of over 9 per 1,000 live births worldwide¹. As advances in management of CHD lead to improved mortality rates², morbidity and long-term outcomes have become of increasing concern. Infants and children with CHD may have impaired neurodevelopmental outcomes compared to healthy peers, even in the absence of known genetic syndromes^{3–10}. Impaired neurodevelopment in CHD leads not only to short-term impact on early childhood development, but also long-term impact, including poorer school performance and academic achievement, and an increased need for special education services^{11–14}.

The neurodevelopmental abnormalities observed in survivors of CHD may be related to abnormal brain development. Magnetic resonance (MR) imaging studies have identified brain injury and abnormal brain development in infants with CHD including impaired cortical folding and white and grey matter microstructural abnormalities^{15–26}. In addition, fetuses and infants with CHD have impaired brain growth, including reductions

¹Centre for the Developing Brain, School of Biomedical Engineering and Imaging Sciences, King's College London, London SE1 7EH, UK. ²Biomedical Image Technologies, ETSI Telecomunicación, Universidad Politécnica de Madrid and CIBER-BBN, Madrid, Spain. ³Biomedical Image Analysis Group, Department of Computing, Imperial College London, London, UK. ⁴Biomedical Engineering Department, School of Biomedical Engineering and Imaging Sciences, King's College London, London, UK. ⁵Paediatric Cardiology Department, Evelina London Children's Hospital, St Thomas' Hospital, London, UK. ⁶Department of Forensic and Neurodevelopmental Science, Institute of Psychiatry, Psychology and Neuroscience, King's College London, London, UK. ✉email: serena.counsell@kcl.ac.uk

Variable	Infants with CHD (n = 64)	Healthy controls (n = 192)	p-value
Gestational age at birth, weeks	38.57 (35.29–41.57)	38.86 (35.14–40.43)	0.06 [†]
Post-menstrual age at scan, weeks	39.29 (36.43–42.29)	39.43 (36.43–42.86)	0.23 [†]
Male, no. (%)	35 (55)	105 (55)	1.00 [#]
Birth weight, kg	3.11 (1.81–4.29)	3.11 (1.87–4.80)	0.37*
Birth weight z-score	− 0.83 (− 4.32 to 1.58)	− 0.65 (− 3.57 to 3.12)	0.23*
Birth head circumference, cm	33.70 (29.00–38.50)	34.00 (30.00–37.00)	0.48 [†]
Birth head circumference z-score	− 0.60 (− 4.92 to 3.09)	− 0.27 (− 3.96 to 2.75)	0.24 [†]
Head circumference at scan, cm	34.00 (29.50–37.40)	34.00 (28.50–37.50)	0.35 [†]
Head circumference at scan z-score	− 0.81 (− 4.60 to 2.15)	− 0.48 (− 5.61 to 2.70)	0.30 [†]
Mode of delivery, no. (%)			
Spontaneous/induced vaginal delivery	24 (38)	58 (30)	0.07 [#]
Instrumental delivery	11 (17)	38 (20)	
Elective C-section	7 (11)	48 (25)	
Emergency C-section	22 (34)	48 (25)	
Cardiac diagnosis, no. (%)			
Transposition of the great arteries	29 (45)	–	–
Coarctation of the aorta	15 (23)	–	–
Hypoplastic left heart syndrome	3 (5)	–	–
Pulmonary atresia	2 (3)	–	–
Tricuspid atresia	2 (3)	–	–
Tetralogy of Fallot	7 (11)	–	–
Pulmonary stenosis	4 (6)	–	–
Truncus arteriosus	1 (2)	–	–
Large ventricular septal defect	1 (2)	–	–

Table 1. Demographic details of infants with congenital heart disease (CHD) and healthy controls. Values shown are median (range), except where indicated. *Student's t-test used. [†]Mann–Whitney U test used. [#]Chi-squared test used.

in total and regional brain volumes, compared to healthy controls^{22–34}. These abnormalities are evident prior to surgery and have been associated with reduced cerebral oxygen delivery^{24,25,33}.

Tensor-based morphometry (TBM) is an MR analysis approach that enables the comparison of variation in shape and volume between the brains of individuals on a voxel-wise basis across the whole brain^{35,36}. This method enables increased precision in localizing structural variation between groups compared to methods that involve segmentation of pre-selected brain regions³⁷. Of note, TBM is able to identify structural differences that are independent of global scaling differences, ensuring observed differences do not merely reflect differences in global brain volume and head size.

The primary aim of this study was to assess differences in brain structure between infants with CHD and healthy controls using TBM in order to identify those areas at risk of abnormal development in infants with CHD. Our secondary aim was to assess the relationship between structural brain development at a voxel-wise level and cerebral oxygen delivery (CDO₂) in infants with CHD.

Results

Demographics. We studied 64 infants with CHD (35 male) and 192 healthy controls (105 male). There were no significant differences in gestational age (GA) at birth, post-menstrual age (PMA) at scan, sex, birthweight, head circumference at birth, head circumference at scan, or mode of delivery between infants with CHD and healthy controls (Table 1).

Of the 64 infants with CHD, white matter injury was identified in 19 infants and cerebellar haemorrhage was identified in 4 infants on MR imaging (Supplementary Table S1). Sixty of the 64 infants were diagnosed with CHD antenatally.

Tensor-based morphometry. CHD versus healthy controls. After factoring out global scaling differences, infants with CHD had clusters of significantly reduced volumes within the deep grey matter, corpus callosum, temporal, parietal, occipital and frontal lobes, compared to controls (Fig. 1a). Specifically, significant reductions in volume were identified bilaterally in the caudate nuclei, globus pallidi and anterior and medial thalami; in the right hippocampus; in the isthmus and splenium of the corpus callosum; the posterior cingulate gyri; within the frontal lobes bilaterally; the postcentral gyri; the medial occipital lobes, around the calcarine fissures and along the optic radiations; bilaterally within the middle and posterior parts of the superior temporal gyri and in the posterior part of the medial and inferior temporal gyri.

There were clusters of significantly expanded volumes in cerebrospinal fluid (CSF) spaces compared to controls (Fig. 1b). Significantly expanded volumes were identified within the cisterna magna, cisterna pontis, and

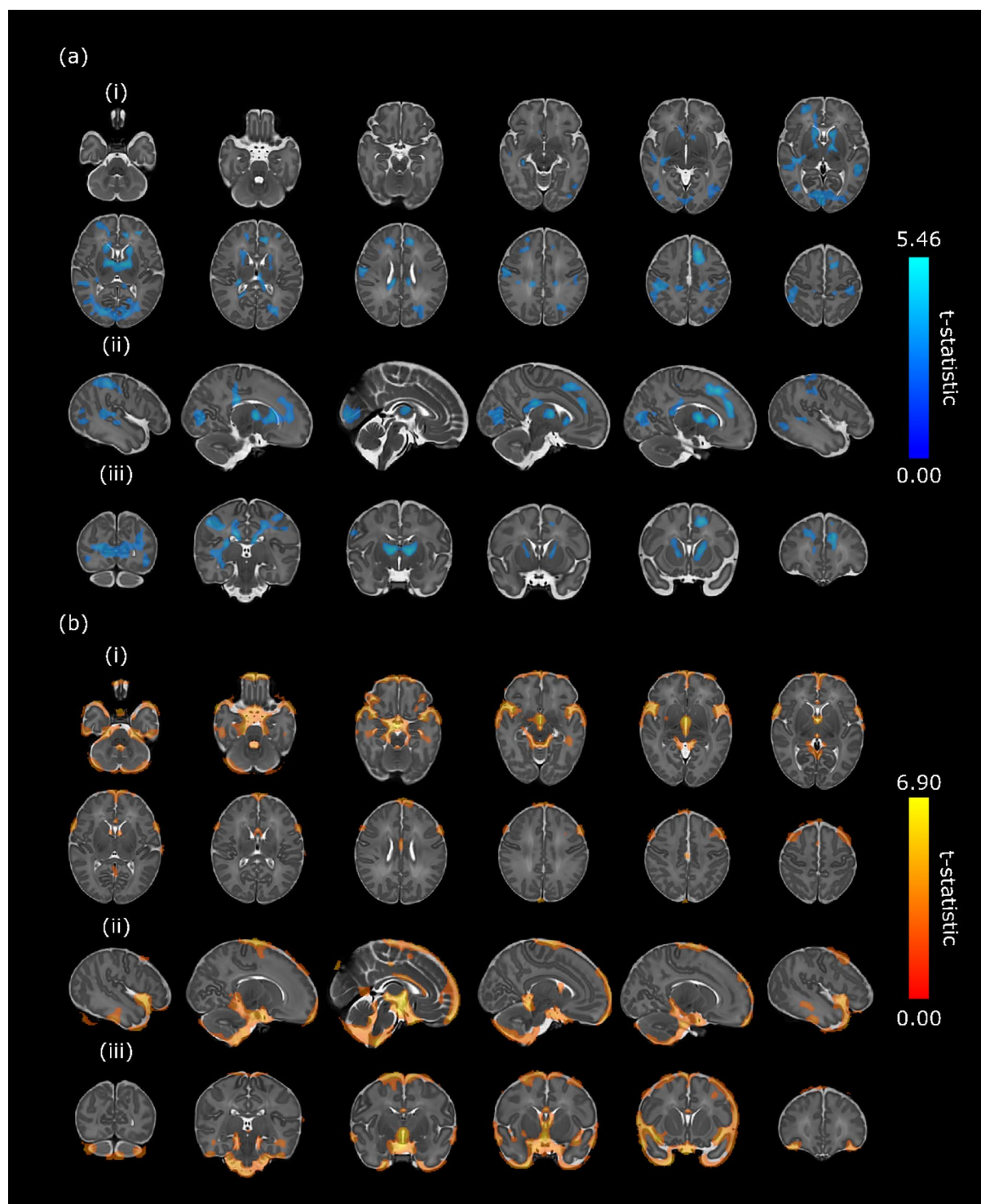

Figure 1. Map of *t*-statistic values of areas of significant (a) reductions and (b) expansions in volumes in infants with congenital heart disease compared to healthy controls (family-wise-error-corrected $p < 0.025$). Images in 3 planes are shown: (i) axial, (ii) sagittal, (iii) coronal. *t*-statistic range is shown on the colour bars. Results are overlaid on the template image with post-menstrual age at scan of 40 weeks. Left–right orientation follows radiological convention. Sagittal views are presented from right to left.

interpenduncular cistern, as well as bilaterally in the ambient cisterns, and extra-axial spaces around the sylvian fissures, frontal lobes, parietal lobes and inferior poles of the temporal lobes. Symmetrical clusters of significant expansions were also found in the third ventricle, fourth ventricle and in the caudothalamic notches bilaterally.

On comparison of total brain and regional brain volumes, we found that infants with CHD had significantly smaller total brain, cortical grey matter, white matter, deep grey matter, and cerebellum volumes than controls (Supplementary Table S2). There was no significant difference in relative regional volumes between groups (Supplementary Table S2). The results of subgroup analysis of abnormal mixing cardiac lesions ($n = 31$), left-sided cardiac lesions ($n = 18$), and right-sided cardiac lesions ($n = 15$) compared to matched controls are included in Supplementary Figure S1.

Brain development and cerebral oxygen delivery. Forty-nine infants with CHD underwent phase contrast flow imaging and cerebral blood flow (CBF) was measured and used to calculate CDO₂. The median CBF was 84.58 mL/min with range 45.58–123.16 mL/min and the median CDO₂ was 1657 mL O₂/min with range 1,106–3,023 mL O₂/min. There were no significant differences between infants in whom CDO₂ was measured, and those in whom CDO₂ was not (Supplementary Table S3). No significant association between voxel-wise brain structure and CDO₂ or CBF was found on TBM analysis.

There were no significant differences in CBF or CDO₂ between cardiac subgroups (Supplementary Figure S2). A significant positive correlation was observed between CDO₂ and total brain, cortical grey matter, and deep grey matter volumes (Supplementary Table S4).

Discussion

This study identified regions of abnormal brain development on preoperative MR imaging in infants with CHD compared to healthy age- and sex-matched controls after taking into account differences in overall brain size between groups. However, after accounting for global scaling, we did not identify any significant associations between CDO₂ and structural brain development at a voxel-wise level.

Previous studies have shown reductions in total brain volume, regional brain volumes^{23–29} and biometric measurements of brain size^{30,31}, and expansions in extra-axial CSF volume²⁴ in infants with CHD prior to surgery. Similar to our previous reports in a subsample of this cohort, we observed smaller total brain, white matter, deep grey matter and regional cortical grey matter volumes in infants with CHD compared to controls^{24,25}. However, we did not observe any significant differences in relative regional volumes between infants with CHD and controls, suggesting similar volume reductions across all brain regions at this coarse level of analysis. Our study used TBM to extend these analyses in order to identify specific locations of altered brain development in infants with CHD, taking into account global size differences, without the need for a priori definition of regions of interest or image segmentation.

In the analysis of different CHD subgroups, we observed different patterns of abnormal brain development in infants with different cardiac physiologies. However, there were no significant differences in measures of cerebral haemodynamics between cardiac subgroups. It is not clear whether the smaller regions of volume differences in the left- and right-sided lesion groups compared to controls are due to cardiac physiology or the small sample sizes of these 2 groups.

Assessing brain development may be useful in understanding the basis of impaired long-term neurodevelopment in survivors of CHD. Previous studies have demonstrated significant associations between brain volume and impaired neurodevelopment in this high-risk group. Reduced subcortical grey matter and increased CSF volumes in the neonatal period are associated with impaired behavioural state regulation and visual orienting in infants with CHD prior to surgery¹⁰. In addition, smaller cortical grey matter, white matter, cerebellar²⁸, basal ganglia and thalami, and brainstem³⁸ volumes in newborns with CHD after surgery are associated with poorer cognitive and language outcome scores²⁸ and below-average IQ³⁸ in later infancy²⁸ and childhood³⁸. These relationships persist into adolescence where reduced white matter, cerebellar³⁹, and hippocampal volumes^{39,40} are associated with impaired total IQ and other measures of cognitive, motor and executive functions^{39,40}.

In this study, we identified significant clusters of reduced volume in regions that are important for cognitive, behavioural and motor function including the caudate nuclei, globus pallidi, thalami, posterior cingulate gyri, frontal lobes, and the hippocampus. The basal ganglia and thalami are associated with cognitive, affective, somatosensory and motor function^{41,42} and reductions in volume within the thalami and basal ganglia have been linked to adverse neurodevelopment in CHD³⁸ and prematurity^{43,44}. In particular, the anterior thalami, where we localized volume reduction, have been associated with information processing and attention⁴², memory^{42,45} and spatial navigation⁴⁵. The hippocampi play a crucial role in intellectual function and memory^{46–48} and significant correlations have been observed between hippocampal volume and working memory⁴⁰, verbal comprehension⁴⁰, perceptual reasoning³⁹ and total IQ in adolescents with CHD^{39,40}. In addition, we localized volume reductions to the posterior cingulate gyri, regions which are linked to memory^{49,50}, emotional response⁵¹, attention⁵² and spatial orientation⁴⁹. We also observed clusters of significant reductions in the frontal lobes. The frontal lobes are associated with many higher cognitive functions, including attention, executive function, impulse control, language, and memory⁵³, functions which may be impaired in children with CHD^{54–56}.

We localized significant volume expansions in CSF spaces, including the basal cisterns, third and fourth ventricles and caudothalamic notches bilaterally. Increased CSF volume has been found in children with specific language impairment compared to controls⁵⁷ and has been linked to autism spectrum disorder in infants at high genetic risk⁵⁸, and to moderate-severe neurodevelopmental disability⁵⁹ and decreased working memory performance⁶⁰ in preterm infants.

There are a number of potential mechanisms underlying abnormal brain development in infants with CHD including altered cerebral haemodynamics^{24,61–63}, reduced substrate delivery to the brain⁶⁴, genetic factors^{65–67} and impaired placental development^{68,69}. We previously reported a correlation between CDO₂ and preoperative neonatal total brain and cortical grey matter volumes in our CHD cohort²⁴. In this study, we also observed significant associations between CDO₂ and total brain, cortical grey matter, and deep grey matter volumes. However,

after controlling for global scaling, we did not identify additional clusters of altered development on a voxel-wise level associated with CDO₂. This suggests that either (i) reduced CDO₂ impairs growth across the whole brain and there are no regions that are specifically vulnerable to low CDO₂ or (ii) there was insufficient statistical power to assess voxel-wise differences after correcting for multiple comparisons. Of note, the measurement of CDO₂ at a single postnatal timepoint may not reflect the full burden of hypoxia experienced by these infants. Indeed, reduced cerebral oxygenation has been associated with reduced brain volume in utero³³. While the reduction of CDO₂ is probably global, intrinsic vulnerabilities, such as high metabolic demand, could play a role in the impact on specific brain structures. In other at-risk populations of neonates, such as in those experiencing acute hypoxic-ischaemic events, patterns of injury involving structures with higher metabolic demand, including the basal ganglia and thalami, and hippocampus, have been observed^{70,71}.

However, in this study, we observed clusters of volume reductions, in regions including both the grey and white matter. This is presumably because the effect of chronic hypoxia differs from that of acute events, and different regions of the brain have varying metabolic demands at different stages of development^{72,73}. Furthermore, cerebral autoregulatory mechanisms play an important role⁶¹, and different regions of the brain may be affected by different degrees of “brain sparing”⁷⁴, particularly as the cerebral vasculature is itself developing during mid-late gestation⁷⁵.

A limitation of this study is that, as yet, we do not have neurodevelopmental outcome data for all of the infants. Further studies are required to examine the relationship between regions of altered brain development identified on voxel-wise analyses and neurodevelopmental outcome.

Conclusions

Using tensor-based morphometry, this study identified clusters of localized volume alterations in regions important for subsequent cognitive, behavioural and motor function in infants with CHD compared to healthy control infants. Whilst cerebral oxygen delivery was significantly associated with total brain and regional brain volumes, no significant relationship was found between cerebral oxygen delivery and voxel-wise brain volume after controlling for global size differences. Assessing brain structural abnormalities using a voxel-wise approach, such as tensor-based morphometry, refines our understanding of abnormal brain development in infants with CHD.

Methods

The project was approved by the National Research Ethics Service West London committee (CHD: 07/H0707/105; Controls: 14/LO/1169). Informed written parental consent was obtained before imaging. All methods and experiments were carried out in compliance with relevant guidelines and regulations.

Participants. A prospective cohort of 74 infants born with critical or serious CHD requiring surgery within one year, based on previously published UK classification^{76,77}, was recruited for MR neuroimaging from the Neonatal Intensive Care Unit at St Thomas’ Hospital, London. Exclusion criteria were known or suspected genetic syndromes, major abnormalities on MR imaging and GA at birth < 35 weeks. Sixty-four infants were included in the analysis (Fig. 2). Healthy controls were obtained from the Developing Human Connectome Project (dHCP) database⁷⁸ and were matched for GA at birth, PMA at scan, and sex, to each infant in the CHD group in a ratio of three healthy controls per one infant with CHD. Matching of healthy controls to infants with CHD was carried out in R, version 3.2.3⁷⁹, using an automated method based on the daisy dissimilarity matrix calculation^{25,80}.

MR imaging. High-resolution MR imaging was performed on a Philips Achieva 3-T system (Best, The Netherlands) using a 32-channel neonatal head coil and neonatal positioning device⁸¹. T2-weighted, T1-weighted, and diffusion-weighted MR images were acquired using the dHCP protocol optimized for neonatal scanning^{78,81,82}. Phase contrast flow imaging was also acquired for the CHD cases²⁴.

T2-weighted images were used for TBM analysis and were acquired using a multi-slice turbo spin echo sequence in 2 stacks of 2-dimensional slices in sagittal and axial planes, with pulse repetition time 12 s, echo time 156 ms, flip angle 90°, slice thickness 1.6 mm with 0.8 mm overlap, in-plane resolution 0.8 mm × 0.8 mm. Quantitative flow imaging was acquired using velocity-sensitized phase contrast imaging, with a single-slice spoiled gradient echo sequence, with field of view 100 mm × 100 mm, acquisition resolution 0.6 mm × 0.6 mm × 4.0 mm, repetition time 6.4 ms, echo time 4.3 ms, flip angle 10°, 20 cardiac phases, maximal encoding velocity 140 cm/s, and scan time 71 s⁸³. Other imaging parameters have been previously described²⁵. Infants were scanned in natural sleep without sedation, in the presence of a paediatrician experienced in MR imaging procedures. All images were reviewed for abnormalities by a paediatric neuroradiologist.

Infants had physiological monitoring (electrocardiography, respiratory rate, oxygen saturations and temperature) throughout the scan. Ear protection was used to minimize impact of scanner noise: ear plugs moulded from putty (President Putty, Coltene Whaledent, Mahwah, NJ, USA) placed in the external auditory meatus and covered with neonatal earmuffs (MiniMuffs, Natus Medical Inc., San Carlos, CA, USA), with an acoustic foam hood for noise absorption positioned over the infant in the scanner.

Structural image processing. Motion-correction and slice-to-volume image reconstruction were carried out retrospectively using a dedicated algorithm to obtain 0.8 mm³ isotropic T2-weighted images^{84,85}. These were segmented into tissue type (white matter, grey matter, cerebrospinal fluid (CSF), cerebellum, deep grey matter) using a multi-structure expectation-maximization-based segmentation technique in a neonatal-specific automated pipeline described previously^{86–88}.

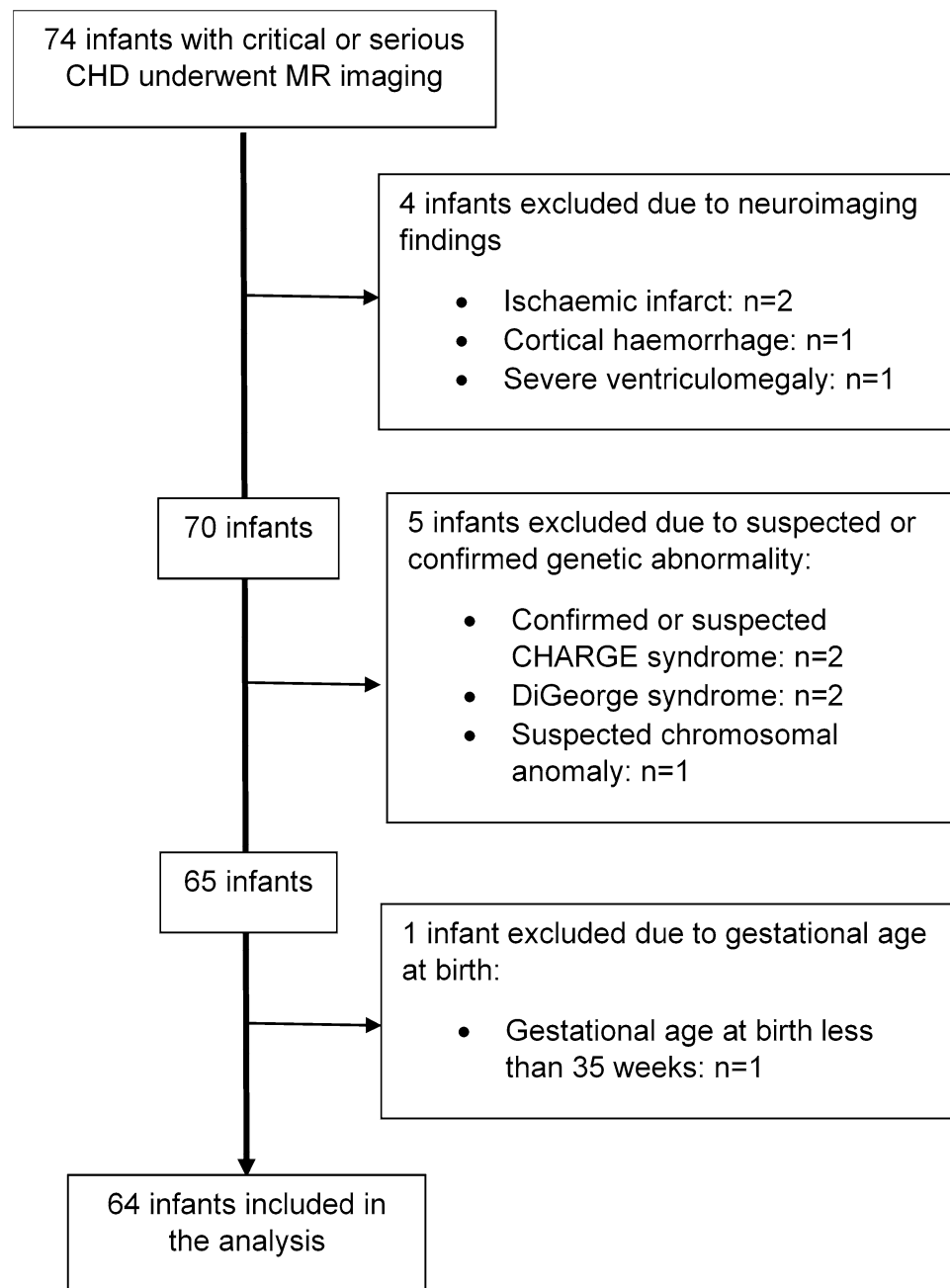

Figure 2. Flowchart showing number of cases excluded from further analysis.

Cerebral oxygen delivery. For infants with CHD, cerebral blood flow (CBF) was calculated from phase contrast MR imaging acquired in a plane perpendicular to both internal carotids and basilar arteries at the level of the sphenoid bone, using a previously described method^{24,83}. Haemoglobin (Hb) measurements were performed as part of routine clinical care, at a median (range) of 2 (– 1 to 10) days before the scan. Arterial oxygen saturation (SaO₂) was measured at the time of scan using a Masimo Radical-7 monitor (Masimo Corp, Irvine, CA) applied to the right hand. Cerebral oxygen delivery (CDO₂) was calculated using the following formula⁸⁹:

$$\text{CDO}_2 (\text{mL O}_2/\text{min}) = \text{SaO}_2 \times [\text{Hb}] (\text{g/dL}) \times 1.36 \times [\text{CBF}] (\text{mL/min})$$

where 1.36 is the amount of oxygen bound per gram of haemoglobin at 1 atmosphere (Hüfner's constant)²⁹.

Tensor-based morphometry. Neonatal templates constructed for each week of gestation created from the dHCP neuroimaging database were used as templates for registration⁹⁰. Subject T2-weighted images were registered to an age-at-scan-matched template image using the Symmetric Normalization (SyN) algorithm from

Advanced Normalization Tools (ANTs), version 3.0⁹¹. Segmented T2-weighted images were included in the algorithm to improve the quality of registration.

Following rigid and affine transformations of the image, the non-linear transformations from the SyN algorithm were used to create deformation tensor fields within the template space. By using only non-linear transformations, global volume differences are factored out. The resulting tensor fields describing the voxel-wise shape and volume change from the template to each subject image were used to calculate scalar Jacobian determinants, which were subject to logarithm transformation, using ANTs⁹².

Log-Jacobian determinant maps were smoothed with a sigma of 3.5 mm full width at half maximum Gaussian filter. To facilitate processing, the log-Jacobian determinant maps were re-sized to a voxel size of 1 mm³ isotropic prior to statistical analysis.

Statistical analysis. Clinical data were compared between groups using Student's *t*-test or Mann–Whitney U for continuous variables, with prior normality testing using the Shapiro–Wilk test. Chi-squared test was used for categorical variables. A *p*-value of less than 0.05 was taken as significant. Missing values for clinical data were dealt with through pairwise deletion. Statistical analysis was performed with IBM SPSS Statistics for Windows, version 24 (IBM Corp., Armonk, N.Y., USA). Z-scores for birth weight and head circumference were calculated using the GrowthCharts^{UK-WHO} application, version 2.0.1⁹³, based on UK-WHO 2006 population reference data⁹⁴.

For TBM analysis, the 64 infants with CHD were first compared to age- and sex-matched healthy controls. Voxel-wise *t*-tests of log-Jacobian determinants between CHD and control groups were carried out using FSL Randomise (FSL, version 6.01)^{95,96}. Threshold-free cluster enhancement was used with a random permutation method with 10 000 permutations, based on a General Linear Model (GLM) matrix^{95,97}. Additionally, for CHD infants with successful phase contrast flow imaging (*n* = 49), voxel-wise regression analyses of log-Jacobian determinants with CDO₂ and CBF were performed. A brain mask for the template image at a PMA of 40-weeks was used in all analyses to include only brain tissue and CSF in the comparisons⁹⁰. GA at birth and sex were included as nuisance variables in each model. *P*-values were corrected for multiple comparisons. A family-wise-error-corrected *p*-value of less than 0.025 was considered significant, to account for testing differences in two directions (i.e. CHD > controls and CHD < controls, or in the case of CDO₂, a positive and negative correlation with CDO₂).

Further supplementary methods are included within the supplementary information.

Data availability

Anonymised data pertaining to the Developing Human Connectome Project have been made publicly available at the Developing Human Connectome Project repository and can be accessed at <https://www.developingconnectome.org/>. The remaining data, analytic methods, and study materials will be available to other researchers for the purposes of reproducing the results or replicating the procedure on reasonable request.

Received: 18 May 2020; Accepted: 24 July 2020

Published online: 10 September 2020

References

- van der Linde, D. *et al.* Birth prevalence of congenital heart disease worldwide. *J. Am. Coll. Cardiol.* **58**, 2241–2247 (2011).
- Gilboa, S. M., Salemi, J. L., Nembhard, W. N., Fixler, D. E. & Correa, A. Mortality resulting from congenital heart disease among children and adults in the United States, 1999 to 2006. *Circulation* **122**, 2254–2263 (2010).
- Snookes, S. H. *et al.* A systematic review of motor and cognitive outcomes after early surgery for congenital heart disease. *Pediatrics* **125**, e818–827 (2010).
- Mussatto, K. A. *et al.* Risk and prevalence of developmental delay in young children with congenital heart disease. *Pediatrics* **133**, e570–577 (2014).
- Clancy, T., Jordan, B., de Weerth, C. & Muscara, F. Early emotional, behavioural and social development of infants and young children with congenital heart disease: A systematic review. *J. Clin. Psychol. Med. Settings* (2019).
- Marino, B. S. *et al.* Neurodevelopmental outcomes in children with congenital heart disease: Evaluation and management. *Circulation* **126**, 1143–1172 (2012).
- Latal, B. Neurodevelopmental outcomes of the child with congenital heart disease. *Clin. Perinatol.* **43**, 173–185 (2016).
- Calderon, J. & Bellinger, D. C. Executive function deficits in congenital heart disease: Why is intervention important?. *Cardiol. Young* **25**, 1238–1246 (2014).
- Bellinger, D. C. Are children with congenital cardiac malformations at increased risk of deficits in social cognition?. *Cardiol. Young* **18**, 3–9 (2008).
- Owen, M. *et al.* Brain volume and neurobehavior in newborns with complex congenital heart defects. *J. Pediatr.* **164**, 1121–1127. e1 (2014).
- Farr, S. L., Downing, K. F., Riehle-Colarusso, T. & Abarbanell, G. Functional limitations and educational needs among children and adolescents with heart disease. *Congenit. Heart Dis.* **13**, 633–639 (2018).
- Mulkey, S. B. *et al.* Academic proficiency in children after early congenital heart disease surgery. *Pediatr. Cardiol.* **35**, 344–352 (2014).
- Mulkey, S. B. *et al.* School-age test proficiency and special education after congenital heart disease surgery in infancy. *J. Pediatr.* **178**, 47–54. e1 (2016).
- Riehle-Colarusso, T. *et al.* Congenital heart defects and receipt of special education services. *Pediatrics* **136**, 496–504 (2015).
- Miller, S. P. *et al.* Abnormal brain development in newborns with congenital heart disease. *N. Engl. J. Med.* **357**, 1928–1938 (2007).
- Licht, D. J. *et al.* Brain maturation is delayed in infants with complex congenital heart defects. *J. Thorac Cardiovasc Surg.* **137**, 529–537 (2009).
- Dimitropoulos, A. *et al.* Brain injury and development in newborns with critical congenital heart disease. *Neurology* **81**, 241–248 (2013).
- McQuillen, P. S. *et al.* Temporal and anatomic risk profile of brain injury with neonatal repair of congenital heart defects. *Stroke* **38**, 736–741 (2007).

19. Guo, T. *et al.* White matter injury in term neonates with congenital heart diseases: Topology & comparison with preterm newborns. *Neuroimage* **185**, 742–749 (2019).
20. Mulkey, S. B. *et al.* White matter injury in newborns with congenital heart disease-A diffusion tensor imaging study. *Pediatr. Neurol.* **51**, 377–383 (2014).
21. Ortinau, C. *et al.* Cortical folding is altered before surgery in infants with congenital heart disease. *J. Pediatr.* **163**, 1507–1510 (2013).
22. Clouchoux, C. *et al.* Delayed cortical development in fetuses with complex congenital heart disease. *Cereb. Cortex* **23**, 2932–2943 (2013).
23. Claessens, N. H. P. *et al.* Delayed cortical gray matter development in neonates with severe congenital heart disease. *Pediatr. Res.* **80**, 668–674 (2016).
24. Kelly, C. J. *et al.* Impaired development of the cerebral cortex in infants with congenital heart disease is correlated to reduced cerebral oxygen delivery. *Sci. Rep.* **7**, 15088 (2017).
25. Kelly, C. J. *et al.* Abnormal microstructural development of the cerebral cortex in neonates with congenital heart disease is associated with impaired cerebral oxygen delivery. *J. Am. Heart Assoc.* **8**, e009893 (2019).
26. Hagmann, C., Singer, J., Latal, B., Knirsch, W. & Makki, M. Regional microstructural and volumetric magnetic resonance imaging (MRI) abnormalities in the corpus callosum of neonates with congenital heart defect undergoing cardiac surgery. *J. Child Neurol.* **31**, 300–308 (2016).
27. von Rhein, M. *et al.* Severe congenital heart defects are associated with global reduction of neonatal brain volumes. *J. Pediatr.* **167**, 1259–1263.e1 (2015).
28. Meuwly, E. *et al.* Postoperative brain volumes are associated with one-year neurodevelopmental outcome in children with severe congenital heart disease. *Sci. Rep.* **9**, 10885 (2019).
29. Lim, J. M. *et al.* Cerebral oxygen delivery is reduced in newborns with congenital heart disease. *J. Thorac. Cardiovasc. Surg.* **152**, 1095–1103 (2016).
30. Ortinau, C. *et al.* Regional alterations in cerebral growth exist preoperatively in infants with congenital heart disease. *J. Thorac. Cardiovasc. Surg.* **143**, 1264–1270.e2 (2012).
31. Ortinau, C. *et al.* Congenital heart disease affects cerebral size but not brain growth. *Pediatr. Cardiol.* **33**, 1138–1146 (2012).
32. Limperopoulos, C. *et al.* Brain volume and metabolism in fetuses with congenital heart disease: Evaluation with quantitative magnetic resonance imaging and spectroscopy. *Circulation* **121**, 26–33 (2010).
33. Sun, L. *et al.* Reduced fetal cerebral oxygen consumption is associated with smaller brain size in fetuses with congenital heart disease. *Circulation* **131**, 1313–1323 (2015).
34. Andescavage, N. *et al.* 3-D volumetric MRI evaluation of the placenta in fetuses with complex congenital heart disease. *Placenta* **36**, 1024–1030 (2015).
35. Ashburner, J. & Friston, K. J. Voxel-based morphometry - The methods. *Neuroimage* **11**, 805–821 (2000).
36. Ashburner, J. *et al.* Identifying global anatomical differences: Deformation-based morphometry. *Hum. Brain Mapp.* **6**, 348–357 (1998).
37. Hanson, J. L. *et al.* Early stress is associated with alterations in the orbitofrontal cortex: A tensor-based morphometry investigation of brain structure and behavioral risk. *J. Neurosci.* **30**, 7466–7472 (2010).
38. Claessens, N. H. P. *et al.* Perioperative neonatal brain injury is associated with worse school-age neurodevelopment in children with critical congenital heart disease. *Dev. Med. Child Neurol.* **60**, 1052–1058 (2018).
39. Von Rhein, M. *et al.* Brain volumes predict neurodevelopment in adolescents after surgery for congenital heart disease. *Brain* **137**, 268–276 (2014).
40. Latal, B. *et al.* Hippocampal volume reduction is associated with intellectual functions in adolescents with congenital heart disease. *Pediatr. Res.* **80**, 531–537 (2016).
41. Arsalidou, M., Duerden, E. G. & Taylor, M. J. The centre of the brain: Topographical model of motor, cognitive, affective, and somatosensory functions of the basal ganglia. *Hum. Brain Mapp.* **34**, 3031–3054 (2013).
42. Fama, R. & Sullivan, E. V. Thalamic structures and associated cognitive functions: Relations with age and aging. *Neurosci. Biobehav. Rev.* **54**, 29–37 (2015).
43. Boardman, J. P. *et al.* A common neonatal image phenotype predicts adverse neurodevelopmental outcome in children born preterm. *Neuroimage* **52**, 409–414 (2010).
44. Loh, W. Y. *et al.* Neonatal basal ganglia and thalamic volumes: Very preterm birth and 7-year neurodevelopmental outcomes. *Pediatr. Res.* **82**, 970–978 (2017).
45. Jankowski, M. M. *et al.* The anterior thalamus provides a subcortical circuit supporting memory and spatial navigation. *Front. Syst. Neurosci.* **7** (2013).
46. Isaacs, Elizabeth B Lucas, A. *et al.* Hippocampal volume and everyday memory in children of very low birth weight. *Pediatr. Res.* **47**, 713–720 (2000).
47. Isaacs, E. B. *et al.* Brain morphometry and IQ measurements in preterm children. *Brain* **127**, 2595–2607 (2004).
48. Shohamy, D. & Turk-Browne, N. B. Mechanisms for widespread hippocampal involvement in cognition. *J. Exp. Psychol. Gen.* **142**, 1159–1170 (2013).
49. Beckmann, M., Johansen-Berg, H. & Rushworth, M. F. S. Connectivity-based parcellation of human cingulate cortex and its relation to functional specialization. *J. Neurosci.* **29**, 1175–1190 (2009).
50. Maddock, R. J., Garrett, A. S. & Buonocore, M. H. Remembering familiar people: The posterior cingulate cortex and autobiographical memory retrieval. *Neuroscience* **104**, 667–676 (2001).
51. Maddock, R. J., Garrett, A. S. & Buonocore, M. H. Posterior cingulate cortex activation by emotional words: fMRI evidence from a valence decision task. *Hum. Brain Mapp.* **18**, 30–41 (2003).
52. Leech, R. & Sharp, D. J. The role of the posterior cingulate cortex in cognition and disease. *Brain* **137**, 12–32 (2014).
53. Chayer, C. & Freedman, M. Frontal lobe functions. *Curr. Neurol. Neurosci. Rep.* **1**, 547–552 (2001).
54. Miatton, M., De Wolf, D., François, K., Thiery, E. & Vingerhoets, G. Neuropsychological performance in school-aged children with surgically corrected congenital heart disease. *J. Pediatr.* **151**, 73–78 (2007).
55. Cassidy, A. R., White, M. T., DeMaso, D. R., Newburger, J. W. & Bellinger, D. C. Executive function in children and adolescents with critical cyanotic congenital heart disease. *J. Int. Neuropsychol. Soc.* **21**, 34–49 (2015).
56. Howell, H. B. *et al.* Neurodevelopmental outcomes of children with congenital heart disease: A review. *Curr. Probl. Pediatr. Adolesc. Health Care* **49**, 100685 (2019).
57. Girbau-Massana, D., Garcia-Marti, G., Marti-Bonmati, L. & Schwartz, R. G. Gray-white matter and cerebrospinal fluid volume differences in children with specific language impairment and/or reading disability. *Neuropsychologia* **56**, 90–100 (2014).
58. Shen, M. D. *et al.* Increased extra-axial cerebrospinal fluid in high-risk infants who later develop autism. *Biol Psychiatry* **82**, 186–193 (2017).
59. Inder, T. E., Warfield, S. K., Wang, H., Hüppi, P. S. & Volpe, J. J. Abnormal cerebral structure is present at term in premature infants. *Pediatrics* **115**, 286–294 (2005).
60. Woodward, L. J., Edgin, J. O., Thompson, D. & Inder, T. E. Object working memory deficits predicted by early brain injury and development in the preterm infant. *Brain* **128**, 2578–2587 (2005).

61. Donofrio, M. T. *et al.* Autoregulation of cerebral blood flow in fetuses with congenital heart disease: The brain sparing effect. *Pediatr. Cardiol.* **24**, 436–443 (2003).
62. Kaltman, J. R., Di, H., Tian, Z. & Rychik, J. Impact of congenital heart disease on cerebrovascular blood flow dynamics in the fetus. *Ultrasound Obstet. Gynecol.* **25**, 32–36 (2005).
63. Modena, A. *et al.* Fetuses with congenital heart disease demonstrate signs of decreased cerebral impedance. *Am. J. Obstet. Gynecol.* **195**, 706–710 (2006).
64. Rudolph, A. M. Impaired cerebral development in fetuses with congenital cardiovascular malformations: Is it the result of inadequate glucose supply? *Pediatr. Res.* **80**, 172–177 (2016).
65. Russell, M. W., Chung, W. K., Kaltman, J. R. & Miller, T. A. Advances in the understanding of the genetic determinants of congenital heart disease and their impact on clinical outcomes. *J. Am. Heart Assoc.* **7**, e006906 (2018).
66. Homsy, J. *et al.* De novo mutations in congenital heart disease with neurodevelopmental and other congenital anomalies. *Science* **350**, 1262–1266 (2015).
67. Bruneau, B. G. The developmental genetics of congenital heart disease. *Nature* **451**, 943–948 (2008).
68. Schlatterer, S. D. *et al.* Placental pathology and neuroimaging correlates in neonates with congenital heart disease. *Sci. Rep.* **9**, 4137 (2019).
69. Matthiesen, N. B. *et al.* Congenital heart defects and indices of placental and fetal growth in a nationwide study of 924 422 liveborn infants. *Circulation* **134**, 1546–1556 (2016).
70. Okereafor, A. *et al.* Patterns of brain injury in neonates exposed to perinatal sentinel events. *Pediatrics* **121**, 906–914 (2008).
71. Mañeru, C. *et al.* Residual hippocampal atrophy in asphyxiated term neonates. *J. Neuroimaging* **13**, 68–74 (2003).
72. Kinnala, A. *et al.* Cerebral metabolic rate for glucose during the first six months of life: An FDG positron emission tomography study. *Arch. Dis. Child. Fetal Neonatal Ed.* **74**, F153–F157 (1996).
73. Abrams, R. M. *et al.* Local cerebral glucose utilization in fetal and neonatal sheep. *Am. J. Physiol.* **246**, R608–R618 (1984).
74. Dubiel, M., Gunnarsson, G. Ö & Gudmundsson, S. Blood redistribution in the fetal brain during chronic hypoxia. *Ultrasound Obstet. Gynecol.* **20**, 117–121 (2002).
75. Kuban, K. C. & Gilles, F. H. Human telencephalic angiogenesis. *Ann. Neurol.* **17**, 539–548 (1985).
76. Kelly, C. J. *et al.* Neuroimaging findings in newborns with congenital heart disease prior to surgery: An observational study. *Arch. Dis. Child.* **104**, 1042–1048 (2019).
77. Ewer, A. K. *et al.* Pulse oximetry screening for congenital heart defects in newborn infants (PulseOx): A test accuracy study. *Lancet* **378**, 785–794 (2011).
78. The Developing Human Connectome Project. (2019). <https://www.developingconnectome.org/>.
79. R Core Team. *R: A Language and Environment for Statistical Computing*. (R Foundation for Statistical Computing, Vienna, 2015). <https://www.r-project.org/>.
80. Kaufman, L. & Rousseeuw, P. J. *Finding Groups in Data: An Introduction to Cluster Analysis*. (Wiley, 1990).
81. Hughes, E. J. *et al.* A dedicated neonatal brain imaging system. *Magn. Reson. Med.* **78**, 794–804 (2017).
82. Hutter, J. *et al.* Time-efficient and flexible design of optimized multishell HARDI diffusion. *Magn. Reson. Med.* **79**, 1276–1292 (2018).
83. Varela, M., Groves, A. M., Arichi, T. & Hajnal, J. V. Mean cerebral blood flow measurements using phase contrast MRI in the first year of life. *NMR Biomed.* **25**, 1063–1072 (2012).
84. Cordero-Grande, L., Hughes, E. J., Hutter, J., Price, A. N. & Hajnal, J. V. Three-dimensional motion corrected sensitivity encoding reconstruction for multi-shot multi-slice MRI: Application to neonatal brain imaging. *Magn. Reson. Med.* **79**, 1365–1376 (2018).
85. Kuklisova-Murgasova, M., Quaghebeur, G., Rutherford, M. A., Hajnal, J. V. & Schnabel, J. A. Reconstruction of fetal brain MRI with intensity matching and complete outlier removal. *Med. Image Anal.* **16**, 1550–1564 (2012).
86. Makropoulos, A. *et al.* Automatic whole brain MRI segmentation of the developing neonatal brain. *IEEE Trans. Med. Imaging* **33**, 1818–1831 (2014).
87. Makropoulos, A. *et al.* Regional growth and atlasing of the developing human brain. *Neuroimage* **125**, 456–478 (2016).
88. Makropoulos, A. *et al.* The developing human connectome project: A minimal processing pipeline for neonatal cortical surface reconstruction. *Neuroimage* **173**, 88–112 (2018).
89. McLellan, S. A. & Walsh, T. S. Oxygen delivery and haemoglobin. *Contin. Educ. Anaesth. Crit. Care Pain* **4**, 123–126 (2004).
90. Andreas Schuh *et al.* Unbiased construction of a temporally consistent morphological atlas of neonatal brain development. *bioRxiv* (2018). <https://doi.org/10.1101/251512>
91. Avants, B. B., Epstein, C. L., Grossman, M. & Gee, J. C. Symmetric diffeomorphic image registration with cross-correlation: Evaluating automated labeling of elderly and neurodegenerative brain. *Med. Image Anal.* **12**, 26–41 (2008).
92. Avants, B. & Gee, J. C. Geodesic estimation for large deformation anatomical shape averaging and interpolation. *Neuroimage* **23**, S139–S150 (2004).
93. Kelly, C. *Growth Charts UK-WHO*. (2017).
94. World Health Organisation. *WHO Child Growth Standards*. (2006). www.who.int/childgrowth/en.
95. Winkler, A. M., Ridgway, G. R., Webster, M. A., Smith, S. M. & Nichols, T. E. Permutation inference for the general linear model. *Neuroimage* **92**, 381–397 (2014).
96. Jenkinson, M., Beckmann, C. F., Behrens, T. E. J., Woolrich, M. W. & Smith, S. M. FSL. *Neuroimage* **62**, 782–790 (2012).
97. Smith, S. M. & Nichols, T. E. Threshold-free cluster enhancement: Addressing problems of smoothing, threshold dependence and localisation in cluster inference. *Neuroimage* **44**, 83–98 (2009).

Acknowledgements

We are indebted to the families who supported this study. We thank the staff from the St Thomas' Neonatal Intensive Care Unit; the Evelina London Children's Hospital Foetal and Paediatric Cardiology Departments; the Evelina London Paediatric Intensive Care Unit; the Centre for the Developing Brain at King's College London; our research radiologists, including Sophie Arulkumaran, Kelly Pegoretti, and Olivia Carney; our research radiographers, including Joanna Allsop, Ana Dos Santos Gomes, and Elaine Green; and our neonatal scanning team including Katy Vecchiato, Claire Caldwell, Julia Wurie, José Bueno Conde, Maryann Sharma, Beatriz Santamaria, Camilla O'Keeffe, and Jacqueline Brandon. This research was funded by the Medical Research Council UK (MR/L011530/1), the British Heart Foundation (FS/15/55/31649), and Action Medical Research (GN2630). This work received funding from the European Research Council under the European Union's Seventh Framework Program (FP7/20072013)/ERC grant agreement no. 319456 (dHCP project), and was supported by the Wellcome Engineering and Physical Sciences Research Council Centre for Medical Engineering at Kings College London (WT 203148/Z/16/Z), MRC strategic grant (MR/K006355/1), Medical Research Council Centre grant (MR/N026063/1), and by the National Institute for Health Research (NIHR) Biomedical Research Centre based at Guy's and St Thomas' NHS Foundation Trust and Kings College London. I.H.X.N. is supported by the NIHR

Academic Clinical Fellowship. The views expressed are those of the author(s) and not necessarily those of the NHS, the NIHR or the Department of Health.

Author contributions

I.H.X.N. processed, analysed and interpreted the data and drafted the manuscript, A.F.B. assisted with collection and analysis of the data, C.J.K. collected the data, L.C.-G. developed the motion correction methods and processed the structural images, E.J.H. supervised and conducted image acquisition, A.N.P., J.H. and J.V.H. developed the neonatal-specific MRI sequences, S.V. provided clinical assistance, A.S. and D.R. assisted with analysis of the data, J.S. provided clinical assistance and cardiology input, A.D.E. assisted with interpretation of the data, M.A.R. reviewed all images, D.B. supervised image processing and analysis of the data, S.J.C. supervised imaging, image processing, analysis and interpretation of the data. All authors reviewed and approved the manuscript.

Competing interests

The authors declare no competing interests.

Additional information

Supplementary information is available for this paper at <https://doi.org/10.1038/s41598-020-72009-3>.

Correspondence and requests for materials should be addressed to S.J.C.

Reprints and permissions information is available at www.nature.com/reprints.

Publisher's note Springer Nature remains neutral with regard to jurisdictional claims in published maps and institutional affiliations.



Open Access This article is licensed under a Creative Commons Attribution 4.0 International License, which permits use, sharing, adaptation, distribution and reproduction in any medium or format, as long as you give appropriate credit to the original author(s) and the source, provide a link to the Creative Commons licence, and indicate if changes were made. The images or other third party material in this article are included in the article's Creative Commons licence, unless indicated otherwise in a credit line to the material. If material is not included in the article's Creative Commons licence and your intended use is not permitted by statutory regulation or exceeds the permitted use, you will need to obtain permission directly from the copyright holder. To view a copy of this licence, visit <http://creativecommons.org/licenses/by/4.0/>.

© The Author(s) 2020