



## King's Research Portal

DOI:

[10.1590/abd1806-4841.20153501](https://doi.org/10.1590/abd1806-4841.20153501)

*Document Version*

Publisher's PDF, also known as Version of record

[Link to publication record in King's Research Portal](#)

*Citation for published version (APA):*

de Almeida, H. L., Goetze, F. M., Fong, K., Lai-Cheong, J., & McGrath, J. (2015). Is adermatoglyphia an additional feature of Kindler Syndrome? *ANAIS BRASILEIROS DE DERMATOLOGIA*, 90(4), 592-3.  
<https://doi.org/10.1590/abd1806-4841.20153501>

### **Citing this paper**

Please note that where the full-text provided on King's Research Portal is the Author Accepted Manuscript or Post-Print version this may differ from the final Published version. If citing, it is advised that you check and use the publisher's definitive version for pagination, volume/issue, and date of publication details. And where the final published version is provided on the Research Portal, if citing you are again advised to check the publisher's website for any subsequent corrections.

### **General rights**

Copyright and moral rights for the publications made accessible in the Research Portal are retained by the authors and/or other copyright owners and it is a condition of accessing publications that users recognize and abide by the legal requirements associated with these rights.

- Users may download and print one copy of any publication from the Research Portal for the purpose of private study or research.
- You may not further distribute the material or use it for any profit-making activity or commercial gain
- You may freely distribute the URL identifying the publication in the Research Portal

### **Take down policy**

If you believe that this document breaches copyright please contact [librarypure@kcl.ac.uk](mailto:librarypure@kcl.ac.uk) providing details, and we will remove access to the work immediately and investigate your claim.



## Is adermatoglyphia an additional feature of Kindler Syndrome?\*

Hiram Larangeira de Almeida Jr<sup>1</sup>  
Kenneth Fong<sup>3</sup>  
John McGrath<sup>3</sup>

Fernanda Mendes Goetze<sup>2</sup>  
Joey Lai-Cheong<sup>3</sup>

DOI: <http://dx.doi.org/10.1590/abd1806-4841.20153501>

**Abstract:** A typical feature of Kindler Syndrome is skin fragility; this condition is currently classified as a form of epidermolysis bullosa. We describe a rarely reported feature of two cases, one sporadic and one familial; both patients noticed acquired adermatoglyphia. The loss of dermatoglyphics could be an additional feature of this syndrome.

**Keywords:** Epidermolysis Bullosa; Genetic Diseases, Inborn; Signs and Symptoms

Kindler syndrome (KS; OMIM 173650) is an autosomal recessive genodermatosis characterized by skin blistering, particularly affecting acral sites, with skin fragility and progressive poikiloderma.<sup>1</sup> Mucosal involvement may be present and lead to severe inflammation of the orogenital, ocular and anal mucosa resulting in stenosis and synechiae.<sup>1</sup> Pathogenic mutations in the *FERMT1* gene have been shown to cause molecular KS. The *FERMT1* gene encodes fermitin family homolog (FFH1) protein, also known as kindlin-1, a focal adhesion protein recently implicated in integrin activation in human keratinocytes.<sup>2</sup> Immunofluorescence microscopy studies show reduced kindlin-1 expression in KS skin and cultured keratinocytes.<sup>2</sup>

In the current study, we investigated the molecular basis of KS in a female with suspected KS. We also report the unusual finding of adermatoglyphia involving her digits as well as in another confirmed case of KS. The proband is a 26 year-old Brazilian female of African descent who presented with trauma-induced skin fragility, skin atrophy predominantly involving the dorsal surface of hands as well as severe anal, genital and esophageal stenosis. In addition,

she complained that she had been unable to provide adequate fingerprints for official identification purposes in the last few years (Figure 1). On closer inspection, dermatoglyphics were absent on the pulps of her fingers (Figure 1). On the plantar surface of her toes dermatoglyphics were also absent (Figure 1). To investigate whether the patient has KS, a peripheral blood sample was taken from the proband for genomic DNA extraction, polymerase chain reaction amplification of the coding exons and flanking introns of the *FERMT1* gene and bi-directional sequencing as previously described.<sup>3</sup> Bi-directional sequencing revealed a homozygous mutation of the *FERMT1* gene, which confirmed the diagnosis of KS. The clinical aspects of this case have already been published.<sup>4</sup>

We then sought to investigate whether other patients with KS have the same clinical finding of adermatoglyphia. Our second case belongs to a large Brazilian pedigree with KS whose clinical details and molecular analysis was published elsewhere.<sup>5</sup> Briefly, this patient was a 36 year-old male of Italian descent who had skin atrophy, blistering as well as photosensitivity (Figure 2). He also mentioned

Received on 03.03.2014.

Approved by the Advisory Board and accepted for publication on 28.04.2014.

\* Work performed at the confocal microscopy outpatient clinic of the Dermatology Department, Santa Casa de Misericórdia de São Paulo – São Paulo (SP), Brazil.

Financial Support: None.

Conflict of Interest: None.

<sup>1</sup> Universidade Federal de Pelotas (UFPel) – Pelotas (RS), Brazil.

<sup>2</sup> Hospital Militar de Porto Alegre – Porto Alegre (RS), Brazil.

<sup>3</sup> St John's Institute of Dermatology Research Laboratories – London, England.



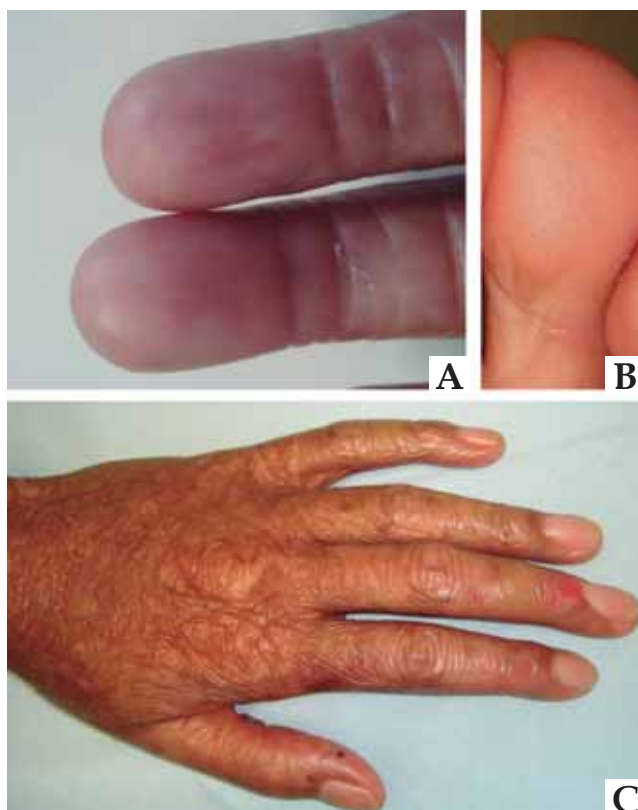

**FIGURE 1:** First patient with adermatoglyphia of fingers (A) and toes (B). Typical aspect of the dorsum of the hand, note a recent erosion in the middle finger (C)



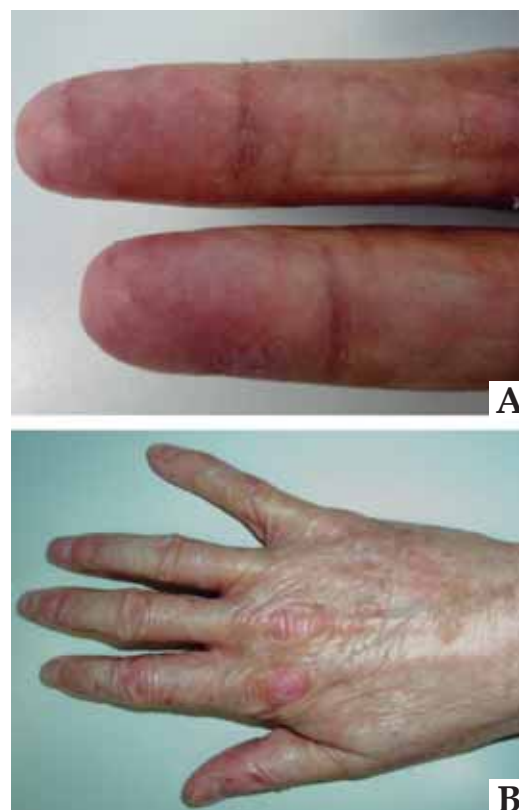

**FIGURE 2:** Patient number two with absence of dermatoglyphics (A) and skin atrophy with actinic keratoses (B)

that his fingerprints could no longer be obtained for identification purposes as a result of absent dermatoglyphics (Figure 2).

Adermatoglyphia has previously been described in ectodermal dysplasias and in ADULT syndrome. The first report of acquired adermatoglyphia in KS

was in two German patients, which was described as loss of epidermal ridges.<sup>6-8</sup>

Probably the typical acral fragility of KS, due to the changes in the dermo-epidermal junction, may lead to secondary absence of dermatoglyphics, which should be regarded as a KS feature. □

## REFERENCES

1. Lai-Cheong JE, McGrath JA. Kindler syndrome. *Dermatol Clin*. 2010;28:119-24.
2. Lai-Cheong JE, Tanaka A, Hawche G, Emanuel P, Maari C, Taskesen M, et al. 2009. Kindler syndrome: a focal adhesion genodermatosis. *Br J Dermatol*. 2009;160:233-42.
3. Siegel DH, Ashton GH, Penagos HG, Lee JV, Feiler HS, Wilhelmsen KC, et al. Loss of kindlin-1, a human homolog of the *Caenorhabditis elegans* actin-extracellular-matrix linker protein UNC-112, causes Kindler syndrome. *Am J Hum Genet*. 2003;73:174-87.
4. Almeida HL Jr, Heckler GT, Fong K, Lai-Cheong J, McGrath J. Sporadic Kindler Syndrome with a novel mutation. *An Bras Dermatol*. 2013;88:212-5.
5. Martignago BC, Lai-Cheong JE, Liu L, McGrath JA, Cestari TF. Recurrent KIND1 (C20orf42) gene mutation, c.676insC, in a Brazilian pedigree with Kindler syndrome. *Br J Dermatol*. 2007;157:1281-4.
6. Pinheiro M, Freire-Maia N. Ectodermal dysplasias: a clinical classification and a causal review. *Am J Med Genet*. 1994;53:153-62.
7. de Almeida HL Jr, Caspary P, Duquia RP, Meijer R, van Steensel M. Adermatoglyphia, previously unrecognized manifestation in ADULT syndrome. *Am J Med Genet A*. 2010;152A:2656-7.
8. Has C, Burger B, Volz A, Kohlhasse J, Bruckner-Tuderman L, Itin P. Mild clinical phenotype of Kindler syndrome associated with late diagnosis and skin cancer. *Dermatology*. 2010;221:309-12.

## MAILING ADDRESS:

Hiram Larangeira de Almeida Jr  
Faculdade de Medicina  
Av. Duque de Caxias 250  
96030-000 Pelotas, RS.  
E-mail: hiramalmeidajr@hotmail.com

**How to cite this article:** Almeida HL Jr, Goetze FM, Fong K, Lai-Cheong JE, McGrath J. Is adermatoglyphia an additional feature of Kindler Syndrome? *An Bras Dermatol*. 2015;90(4):592-3.