



King's Research Portal

DOI:

[10.1016/j.crad.2016.02.023](https://doi.org/10.1016/j.crad.2016.02.023)

Document Version

Peer reviewed version

[Link to publication record in King's Research Portal](#)

Citation for published version (APA):

Scarsbrook, A. F., & Barrington, S. F. (2016). PET-CT in the UK: current status and future directions. *Clinical Radiology*. <https://doi.org/10.1016/j.crad.2016.02.023>

Citing this paper

Please note that where the full-text provided on King's Research Portal is the Author Accepted Manuscript or Post-Print version this may differ from the final Published version. If citing, it is advised that you check and use the publisher's definitive version for pagination, volume/issue, and date of publication details. And where the final published version is provided on the Research Portal, if citing you are again advised to check the publisher's website for any subsequent corrections.

General rights

Copyright and moral rights for the publications made accessible in the Research Portal are retained by the authors and/or other copyright owners and it is a condition of accessing publications that users recognize and abide by the legal requirements associated with these rights.

- Users may download and print one copy of any publication from the Research Portal for the purpose of private study or research.
- You may not further distribute the material or use it for any profit-making activity or commercial gain
- You may freely distribute the URL identifying the publication in the Research Portal

Take down policy

If you believe that this document breaches copyright please contact librarypure@kcl.ac.uk providing details, and we will remove access to the work immediately and investigate your claim.

**PET-CT for Staging & Early Response: Results from 'Response Adapted Therapy in
 Advanced Hodgkin Lymphoma' (RATHL) (CRUK/07/033)**

Sally F Barrington¹, Amy A Kirkwood², Antonella Franceschetto³, Michael J Fulham^{4,5},
 Thomas H Roberts², Helén Almquist⁶, Eva Brun⁷, Karin Hjorthaug⁸, Zaid N Viney⁹,
 Lucy C Pike¹, Massimo Federico¹⁰, Stefano Luminari¹⁰, John Radford¹¹, Judith Trotman^{5,12},
 Alexander Fosså¹³, Leanne Berkahn¹⁴, Daniel Molin¹⁵, Francesco D'Amore¹⁶
 Donald A Sinclair¹, Paul Smith², Michael J O'Doherty¹, Lindsey Stevens² Peter W Johnson¹⁷

Running Head: PET-CT for staging and response in the RATHL trial

PET Imaging Centre, Division of Imaging Sciences and Biomedical Engineering, King's College
 London, King's Health Partners, St. Thomas' Hospital, London, SE1 7EH, United Kingdom ¹;
 Cancer Research UK and UCL Cancer Trials Centre, UK, London, UK ²; Department of Nuclear
 Medicine, University of Modena and Reggio Emilia, Modena, Italy ³; Department of
 Molecular Imaging (PET-CT), Royal Prince Alfred Hospital⁴, and Sydney Medical School,
 University of Sydney⁵, Australia ; Department of Medical Imaging and Physiology ⁶ and
 Department of Oncology and Radiation Physics ⁷, Skane University Hospital, Lund University,
 Sweden; Department of Nuclear Medicine & PET Centre, Aarhus University Hospital, Aarhus,
 Denmark ⁸; Department of Radiology, Guy's and St Thomas' NHS Foundation Trust, London,
 UK ⁹; Oncology Unit, Department of Diagnostic, Clinical and Public Health Medicine,
 University of Modena and Reggio Emilia, Modena, Italy ¹⁰; The University of Manchester and
 the Christie NHS Foundation Trust, Manchester, UK ¹¹; Concord, Repatriation General
 Hospital ¹² and Sydney Medical School, University of Sydney, Australia ⁵; Department of
 Oncology, Norwegian Radium Hospital, Oslo, Norway ¹³; Haematology, Auckland City

Hospital, Auckland, New Zealand ¹⁴; Department of Genetics and Pathology, Experimental and Clinical Oncology, Uppsala University, Uppsala, Sweden ¹⁵; Haematology, Aarhus University, Aarhus, Denmark ¹⁶; Cancer Research UK Centre, University of Southampton, Southampton, UK ¹⁷.

Corresponding Author: Dr Sally F Barrington

PET Imaging Centre, St Thomas' Hospital, Westminster Bridge Road

London SE1 7EH UK

+ 44 207 188 4988 (phone)

+44 207 620 0790 (fax)

sally.barrington@kcl.ac.uk

Presented in part at the 12th International Conference on Malignant Lymphomas, Lugano Switzerland June 2013

Key points:

PET-CT is the modern standard for staging Hodgkin Lymphoma and can replace contrast enhanced CT in the vast majority of cases.

Agreement between expert and local readers is sufficient for the Deauville criteria to assess response in clinical trials and the community.

Abstract

International guidelines recommend PET-CT should replace CT in Hodgkin Lymphoma (HL). The aims of this study were to i) compare PET-CT with CT for staging and ii) measure agreement between expert and local readers, using a five-point scale (Deauville criteria), to adapt treatment in a clinical trial 'Response Adapted Therapy in Advanced Hodgkin Lymphoma' (RATHL) www.cancer.gov/clinicaltrials, reference NCT00678327. Patients were staged for the trial using clinical assessment, CT and bone marrow biopsy (RATHL stage). PET-CT was performed at baseline (PET0) and after 2 chemotherapy cycles (PET2) in a response-adapted design. PET-CT was reported centrally by experts at 5 national core labs. Local readers optionally scored PET2 scans. The RATHL and PET-CT stages were compared. Agreement amongst experts and between expert and local readers was measured. RATHL and PET0 stage were concordant in 938 (80%) patients. PET-CT upstaged 159 (14%) and downstaged 74 (6%) patients. Upstaging by extranodal disease in bone marrow (92), lung (11) or multiple sites (12) on PET-CT accounted for most discrepancies. Follow-up of discrepant findings confirmed the PET characterisation of lesions in the vast majority. Five patients were upstaged by marrow biopsy; 7 by contrast-enhanced CT in bowel and/or liver or spleen. PET2 agreement amongst experts (140 scans) with kappa (95% CI) of 0.84 (0.76 – 0.91) was very good and between experts and local readers (300 scans) at 0.77 (0.68-0.86) was good. These results confirm PET-CT as the modern standard for staging HL and that response assessment using Deauville criteria is robust enabling translation of RATHL results into clinical practice.

Introduction

Positron Emission Tomography (PET) and PET-CT, using 2-deoxy-2-[fluorine-18]fluoro-D-glucose (FDG), has been extensively used for imaging patients with Hodgkin Lymphoma (HL)¹⁻⁵. International guidelines recently recommended that PET-CT be used for routine staging of FDG-avid lymphomas and for response assessment using a five-point scale (5-PS), the so-called 'Deauville criteria'^{6,7}.

PET-CT was preferred for staging due to improved accuracy compared with CT and as a baseline for subsequent response assessment⁶. Contrast enhanced CT (ceCT) may be required if accurate nodal measurement is needed e.g. in clinical trials, assessment of bowel involvement, compression/thrombosis of central vessels and for radiation planning⁷. Direct comparison between ceCT and PET-CT when the CT component is performed as a low-dose unenhanced scan, suggests that higher dose ceCT has no impact on lymphoma management^{8,9}. Further, changes in FDG uptake are more relevant than changes in nodal size for response assessment⁶. Despite this, both ceCT and PET-CT are frequently performed at diagnosis, with added cost and radiation exposure.

PET is reported to alter stage compared with CT^{3,10}, but most publications are retrospective and used stand-alone PET¹¹⁻¹⁶. Previous publications compared imaging techniques but do not report the impact of imaging on the more relevant final clinical stage, inclusive of bone marrow biopsy and some publications included patients with HL and non-Hodgkin lymphoma (NHL)¹⁷⁻²¹.

Response assessment with the 5-PS has been reported by a number of investigators to have good interobserver agreement in a training set of 50 patients²², in a study of 260 advanced

HL patients with international expert readers²³ and in paediatric HL²⁴. The 5-PS also improves the positive predictive value of PET compared with previous International Harmonisation Criteria²⁵. These studies, however, were all retrospective and the 5-PS was not used to direct therapy.

The aims of this study were to determine in a large cohort of patients with advanced HL, within a prospectively acquired clinical trial:

1. the difference in staging when unenhanced PET-CT is used in place of standard assessment with clinical examination, ceCT, and bone marrow biopsy and,
2. the agreement amongst experts and between local readers using the 5-PS to adapt treatment in 'real time'.

Methods

Patients were registered in the 'Response Adapted Therapy in Advanced Hodgkin Lymphoma' (RATHL) study (www.cancer.gov/clinicaltrials, reference NCT00678327) and gave written informed consent in accordance with the Declaration of Helsinki. The study had Human Ethics Committee approval in all participating countries.

i) Staging

Patients underwent clinical assessment, ceCT of neck, thorax, abdomen, pelvis and bone marrow biopsy to assess stage. RATHL included patients with stages IIB-IV and stage IIA with adverse features. Patients also underwent a PET-CT scan with low-dose unenhanced CT at staging (PET0). ceCT and PET-CT scans were performed within 28 days of enrolment. PET-CT scans were acquired around 60 minutes after the intravenous injection of 350-550MBq FDG. The ceCT scans at diagnosis were reported by the radiologist at the recruiting centre and

clinical assessment, CT findings and bone marrow biopsy were used to assign the final RATHL stage by the treating clinician on the case report form (CRF). In individual cases, ultrasound or MRI were also used for staging. Inclusion in the study was based on the RATHL stage not PET-CT. The PET-CT stage was assigned by central readers at core labs in UK, Italy, Sweden, Denmark and Australia without knowledge of RATHL stage, marrow biopsy or patient outcome. Causes for discrepancy in stage between PET-CT and other modalities were assessed with reference to the imaging reports, bone marrow biopsy results and by observing the changes that occurred with treatment on PET scans performed during chemotherapy. ceCT scans were not re-reviewed centrally. PET-CT scans were performed at multiple international centres using standardised methods for acquisition and quality control²⁶.

ii) Response assessment

PET-CT was repeated after two cycles of doxorubicin, bleomycin, vinblastine, dacarbazine (ABVD) chemotherapy (PET2). All scans were PET-CT and stand-alone PET scans were not permitted in the trial. PET2 scans were performed 9-13 days after day 15 of cycle 2. PET2 was scored using the 5-PS⁶, according to the level of the most intense residual FDG uptake at involved sites on PET0 as follows:

1. no uptake
2. uptake \leq mediastinum
3. uptake $>$ mediastinum but \leq liver
4. uptake moderately higher than liver
5. uptake markedly higher than liver and/or new lesions

X new areas of uptake unlikely to be related to lymphoma

Scores 1, 2, 3 were regarded as 'negative' and scores 4, 5 as 'positive'. Score 5 was regarded as uptake > 3 times the maximum SUV in normal liver.

Patients with negative PET2 were randomised to continue with four cycles of ABVD or have de-escalation of treatment with four cycles of AVD. Patients with positive PET2 had escalated treatment with bleomycin, etoposide, doxorubicin, cyclophosphamide, vincristine, procarbazine, prednisone (BEACOPP)-escalated or BEACOPP-14, according to the treating centre preference. A third PET-CT (PET3) was performed 9-13 days after day 8 of cycle 3 of BEACOPP-escalated or 2-6 days after day 8 of cycle 4 of BEACOPP-14 to ensure effectiveness of therapy. It was left to the treating physician's discretion whether patients were offered salvage therapy if PET3 remained positive. An end-of treatment PET scan was not mandated. Patients with a negative PET2 or PET3 scan were not recommended to receive consolidation radiotherapy as routine, although local investigators had discretion to use radiotherapy if they felt it necessary.

PET2 was scored at the core labs within 72 hours and this score was used to direct treatment. To assess the level of agreement, readers from all core labs read the same paired PET0 and PET2 scans from: 1) a training set of 50 patients²² 2) the first 10 patients scored at each core lab and 3) a further 10 patients scored at each core lab during the trial. Readers at 'local' PET Centres were given the option to score scans. Levels of agreement were measured between central (core lab) readers and between local and central readers, using non-weighted kappa statistics²⁷ [Stata version 12.1; Stata Corp, Texas]. Using this threshold, uptake in lesions higher than normal liver uptake resulted in treatment escalation. Agreement was also measured regarding score 1,2 as negative and score 3,4,5

as positive, as this threshold has been used as a benchmark for de-escalation in trials involving patients with HL^{1,28,29}.

Kappa values between 0.81-1.00 indicate very good agreement, 0.61-0.80 good agreement, 0.41 -0.60 moderate agreement, 0.21- 0.4 fair agreement³⁰.

Results

i) Staging

1214 patients were registered from 2008 - 2012. 1171 baseline PET-CT scans were available for staging assessment which was performed retrospectively (Figure 1).

There was agreement between the RATHL stage and the PET-CT stage in 938 (80%) patients. 159 patients (14%) were upstaged and 74 patients (6%) were downstaged by PET-CT (Table 1). The main reason for upstaging was detection of extranodal disease (Table 2), most commonly in bone marrow (Figure 2). Upstaging due to nodal involvement also occurred, mostly below the diaphragm (Table 2). Reasons for downstaging included enlarged nodes and/or spleen which were not FDG-avid and extranodal sites with abnormal morphology but no FDG uptake (Table 2).

The PET2 scans of patients with discrepant staging findings were compared with the PET0 scan (Supplementary Table 1). At PET2, FDG uptake at sites that resulted in upstaging, decreased in parallel with other sites of disease during treatment in all cases (Table 2).

Twenty patients had extranodal lesions on CT that were not FDG-avid. Five of these twenty patients had lesions that did not change on treatment (Figure 3) and were considered unlikely to represent lymphoma (1 adrenal adenoma, 3 lung nodule/s, 1 bone lesion). One patient had a 37mm cavitating lung nodule on CT, which enlarged from 5mm seven days

prior on PET-CT, and was probably inflammatory. Six patients had indeterminate lung nodules and one patient had lobar consolidation that all resolved; 3 patients had pleural effusions that resolved – in all these cases the changes may have been reactive, inflammatory or related to lymphoma. There were four patients - small bowel (1), liver lesions (2) and 1 patient with bowel and liver lesions - where ceCT was considered more likely to indicate the correct stage. Three patients had splenic lesions on ceCT not seen on PET. Bone marrow involvement was missed on PET-CT but identified on biopsy in five patients.

There were 21 cases where review of the reports suggested that the same imaging findings had been differently interpreted by the local radiologist and the core lab PET CT reader or the local radiologist and the treating clinician (Table 2).

ii) **Reporting of early response assessment**

1123 PET2 scans were assessable in the trial (Figure 1). 223 PET2 scans were performed in the PET Centre of one of the core labs (Figure 1). Local readers scored 300 of the remaining 900 scans (33%). 140 PET2 scans were scored by all readers at the five core labs.

When the liver threshold was used, there was agreement between core labs that a scan was 'negative' (score 1-3) or 'positive' (score 4 or 5) in 122/140 scans; Kappa (95% CI): 0.84 (0.76 – 0.91) indicating very good agreement. There was agreement between central and local readers in 276/300 scans; Kappa (95% CI): 0.77 (0.68 – 0.86) (Table 3A) indicating good agreement.

When the mediastinal threshold was used, there was agreement between core labs that a scan was 'negative' (score 1 or 2) or 'positive' (score 3-5) in 81/140 scans; Kappa (95% CI):

0.58 (0.50 – 0.66) indicating moderate agreement. There was agreement between central and local readers in 249/305 scans, Kappa (95% CI): 0.64 (0.55 – 0.73) (Table 3B) indicating good agreement.

Identical scores ranging from 1-5 were given in 169/300 PET2 scans by central and local readers (Table 3C). When assigning scans as positive or negative, 15 PET2 scans scored by local readers as 'positive' were deemed 'negative' by central review whereas 9 PET2 scans scored by local readers as 'negative' were deemed 'positive' by central review using the liver threshold that determined treatment.

161 PET3 scans were performed, 26 at the PET Centre of one of the core labs (Figure 1). Local readers scored 47 of the remaining PET3 scans (36%). Using the liver threshold, there was agreement amongst central and local readers that a scan was 'negative' or 'positive' in 45/47 scans; Kappa (95% CI): 0.91 (0.78 – 1.00) indicating very good agreement. For the mediastinal threshold, there was agreement in 39/47 scans; Kappa (95% CI): 0.61 (0.45 – 0.87) indicating good agreement.

Identical scores ranging from 1-5 were given in 24/47 PET3 scans by central and local readers using the liver threshold.

Discussion

Our study is the first to compare PET-CT staging with the established standard of clinical assessment, contrast-enhanced CT and bone marrow biopsy stage in a large cohort of patients with advanced HL in an international trial. PET-CT altered staging in 20% of patients compared with the standard approach, which is at variance with earlier reports that

suggested stage change occurred more often in patients with early stage rather than advanced disease^{10,20}. Upstaging occurred more frequently than downstaging with extranodal disease accounting for 74% of the upstaged scans, mostly due to an increased sensitivity of PET for detecting bone marrow involvement.

Baseline and response scans were compared and the findings were correlated with other imaging, where available, to determine the etiology of lesions that accounted for the discrepancy in stage. This supported the notion that PET-CT stage is more accurate than CT in the majority of cases. There were only 4 patients with organ involvement and 3 with probable splenic involvement identified on ceCT that were missed on PET-CT. Bone marrow biopsy identified involvement in 5 cases (0.4%) where there was a normal marrow appearance on PET-CT confirming that routine bone marrow biopsy is no longer required^{7,31}.

We cannot determine if staging by PET-CT impacted on management because patients were registered in the trial based on having at least stage IIA disease with adverse risk factors on other imaging and marrow biopsy. Upstaging by PET-CT would have been unlikely to impact management as patients had already been assessed as requiring full course chemotherapy. Similarly, downstaging from stage 4 to stage 3 would not have impacted on treatment. PET-CT, however, downstaged 56 patients to stage 2 and 1 patient to stage 1 (5% of the study population) and this could potentially influence treatment choices.

Our results are in keeping with earlier reports^{11,13-16} that PET stages HL patients differently to ceCT in approximately 15 - 30% of cases. Early reports had fewer patients, were retrospective and published prior to the widespread introduction of PET-CT¹¹⁻¹⁶. More recently Hutchings et al³ compared PET with CT staging prospectively in 99 patients with HL, (61 with PET-CT) and Rigacci in 186 patients (56 with PET-CT)¹⁰. Upstaging, especially by

identification of extranodal sites, occurred more frequently than downstaging, similar to our findings.³ Lesions were also overlooked on CT and more easily identified on PET^{3,10,20}.

The 'truth' as to whether lesions identified only on PET represent lymphoma is difficult to determine as biopsy of discrepant lesions is rarely performed. Correlative imaging, treatment response, follow-up, biopsy, or a combination, usually serves as a reference standard^{3,10-14}. Young et al, in 49 HL patients, verified stage by laparotomy in 11 patients and biopsy of discordant lesions in the remainder³². PET stage was correct in 26 upstaged patients and a single patient downstaged compared to CT. Taken together, these studies demonstrated improved sensitivity and similar specificity using PET compared to CT.

Changes in management were reported in 12/186 patients by Rigacci et al¹⁰. Ten patients were upstaged from limited to advanced disease and 2 patients had an increase in the radiotherapy field using PET. Hutchings et al³, reported that 7 patients upstaged by PET to advanced disease were treated for limited disease but only 1 patient developed progressive lymphoma. Eighteen patients had disease progression overall, suggesting that understaging by CT probably did not adversely impact on outcome. The same group later reported, however, that the routine use of PET-CT in their clinical practice resulted in stage migration, with a higher risk of progression associated with focal FDG-avid skeletal lesions³³. Bone marrow involvement was the most common reason for discrepancy in stage between PET and CT in our series. Munker et al¹³ also reported significantly more treatment failures among patients staged as I or II on CT yet III or IV on PET compared with patients who were stage I or II by both CT and PET. More accurate delineation of disease is thus likely to be of benefit for patient management and for radiation planning^{10,15}.

International guidelines have recommended that PET-CT should be used for staging of FDG-avid lymphomas⁷, because it is more accurate than CT and because a staging scan improves the accuracy of response assessment⁶. The role of ceCT in staging is still debated although the international guidelines concluded that ceCT had limited application⁷ as it rarely altered staging or management.^{8,9} Our study confirms this conclusion; organ involvement was detected on ce-CT but not PET-CT in 4 patients and splenic lesions in 3 patients, leading to stage change. On the other hand PET-CT detected extranodal disease in 118 patients and splenic FDG-avid foci in 7 patients and stage was changed. Further the effective dose associated with ceCT is approximately 16mSv, which is similar to the combined dose from PET with lower dose unenhanced CT. Avoiding ceCT for staging would thus reduce a patient's radiation dose by 50%. Although ceCT may be required for planning radiotherapy, in our study, less than 10% of patients required this⁷.

PET-CT is recommended for response assessment in FDG-avid lymphomas using the 5-PS³⁴. The 5-PS has good interobserver agreement^{22,24,25,35-37} and is predictive of patient outcomes^{29,35,38-40}, especially in advanced HL^{37,41}. An advantage of the 5-PS is that the threshold used to define complete metabolic response can be altered according to the clinical context or research question³⁴. In the RATHL design where patients with a 'positive' scan received escalation from ABVD to BEACOPP, investigators preferred to use the liver threshold to avoid the risk of over-treating patients. In some trials designed to explore de-escalation strategies, a lower mediastinal threshold has been used to avoid the risk of under-treating patients^{1,28,29}. Yahalom expressed concern that the good agreement reported amongst expert readers may not be reproducible in the community setting, in

particular, if treatment was adapted on the basis of the result⁴². Our study demonstrated similar levels of agreement amongst experts and local readers, with good or very good agreement for the liver but lower moderate to good agreement for the mediastinal threshold. In RATHL the outcome for patients with a 'negative' scan was not influenced by the PET2 score⁴³ and our observations suggest that the liver is likely to be a more reproducible threshold, although readers may possibly have paid closer attention to the decision to assign a score of 4 rather than 3, knowing this would result in treatment escalation. The better agreement using the liver⁴³ may be explained by the higher uptake in liver than mediastinum, so the contrast between lesions with low-grade uptake and the reference region is easier to appreciate^{22,23}. In addition, there is more uniform uptake in the liver than the mediastinum where uptake can be heterogeneous with focal uptake in the vessel wall. Standardisation of patient preparation and scanning are important to ensure homogenous uptake in the liver⁴⁴. The agreement for scoring at PET3 was good, which has not previously been reported, although the numbers assessed were small. This is reassuring as BEACOPP chemotherapy can be associated with diffuse bone marrow uptake, which might have made interpretation more challenging.

The main limitations to our study were that it was not possible for ceCT scans to be reviewed alongside PET-CT scans and we could not measure the impact of PET-CT on management. Bias may have occurred in the scoring of response scans by local readers as it was optional to score scans, although readers were evenly split between academic and non-academic institutions.

Conclusion

Staging of HL patients in this large prospective study confirms that an important proportion will be staged differently using PET-CT compared to clinical assessment, CT and bone marrow biopsy. When discordance occurs in the imaging stage, PET-CT is usually more accurate than CT, which may impact on management^{3, 10, 14, 32}. These findings support the move to a modern standard using PET-CT for staging and suggests that in the vast majority of cases ceCT is not required^{6, 7}.

Good agreement between local and expert readers indicates that the 5-PS is robust for assessing response when standardised PET protocols are used and it works effectively in the community setting and in clinical trials. The final results of the RATHL trial will determine if response adaptation using the 5-PS is successful at improving outcomes in advanced HL. In the meantime, our results strengthen the application of the 5-PS as the optimal method for response assessment in HL.

Acknowledgements

The authors are grateful to Cancer Research UK (CRUK/07/033) , the Associazione Angela Serra for Cancer Research, Modena, Italy, Larvik kreftforening, Norway and Cancer Australia's Priority Driven Collaborative Cancer Research Scheme who provided funding for the RATHL trial. The authors are also grateful to Cancer Research UK, the National Institute for Health Research in England and the Departments of Health for Scotland, Wales and Northern Ireland (C19631/A16091 – MRPTADR) for funding the UK NCRI PET Core Lab. The enthusiastic support of PET reviewers, PET Centres, Trial Investigators, Patients and their families is also gratefully acknowledged.

Author Contributions

SFB, PWJ designed the research; all authors performed research; SFB, AAK, THR, LP, MF, SL, JR, JT, AFossa, LB, DM, FD'A, DS, PS, PWJ collected data; SFB, AAK, A Franceschetto, MJF, HA, EB, KH analyzed and interpreted data; AAK performed statistical analysis; all authors wrote and approved the manuscript.

Conflict of Interest

Peter Johnson - paid consultancies for Takeda and Bristol-Myers Squibb

All other authors have no conflicts of interest.

References

1. Engert A, Haverkamp H, Kobe C, et al. Reduced-intensity chemotherapy and PET-guided radiotherapy in patients with advanced stage Hodgkin's lymphoma (HD15 trial): a randomised, open-label, phase 3 non-inferiority trial. *Lancet*. May 12 2012;379(9828):1791-1799.
2. Gallamini A, Hutchings M, Rigacci L, et al. Early interim 2- F-18 Fluoro-2-Deoxy-D-Glucose positron emission tomography is prognostically superior to international prognostic score in advanced-stage Hodgkin's lymphoma: A report from a joint Italian-Danish study. *Journal of Clinical Oncology*. Aug 20 2007;25(24):3746-3752.
3. Hutchings M, Loft A, Hansen M, et al. Position emission tomography with or without computed tomography in the primary staging of Hodgkin's lymphoma. *Haematologica*. Apr 2006;91(4):482-489.
4. Hutchings M, Loft A, Hansen M, et al. FDG-PET after two cycles of chemotherapy predicts treatment failure and progression-free survival in Hodgkin lymphoma. *Blood*. Jan 1 2006;107(1):52-59.
5. Hutchings M, Mikhaeel NG, Fields PA, Nunan T, Timothy AR. Prognostic value of interim FDG-PET after two or three cycles of chemotherapy in Hodgkin lymphoma. *Annals of Oncology*. Jul 2005;16(7):1160-1168.
6. Barrington SF, Mikhaeel NG, Kostakoglu L, et al. Role of imaging in the staging and response assessment of lymphoma: consensus of the International Conference on Malignant Lymphomas Imaging Working Group. *Journal of clinical oncology*. Sep 20 2014;32(27):3048-3058.

7. Cheson BD, Fisher RI, Barrington SF, Cavalli F, Schwartz LH, Lister TA.
Recommendations for initial evaluation, staging, and response assessment of
Hodgkin and non-Hodgkin lymphoma: the Lugano classification. *Journal of clinical
oncology*. Sep 20 2014;32(27):3059-3068.
8. Chalye J LA, Meignan M, Enache C, Amraoui K, Beaussart P, Lhermite C, Haioun C,
Rahmouni A, Itti E. Clinical impact of contrast-enhanced computed tomography
(CECT) combined with low-dose FDG PET/CT on lymphoma patient management.
Journal of Nuclear Medicine. 2012;53:1369.
9. Pinilla I, Gomez-Leon N, Del Campo-Del Val L, et al. Diagnostic value of CT, PET and
combined PET/CT performed with low-dose unenhanced CT and full-dose enhanced
CT in the initial staging of lymphoma. *QJ Nucl Med Mol Imaging*. 2011;55(5):567-
575.
10. Rigacci L, Vitolo U, Nassi L, et al. Positron emission tomography in the staging of
patients with Hodgkin's lymphoma. A prospective multicentric study by the
Intergruppo Italiano Linfomi. *Annals of hematology*. Dec 2007;86(12):897-903.
11. Bangerter M, Moog F, Buchmann I, et al. Whole-body 2-[18F]-fluoro-2-deoxy-D-
glucose positron emission tomography (FDG-PET) for accurate staging of Hodgkin's
disease. *Annals of oncology*. 1998;9(10):1117-1122.
12. Jerusalem G, Beguin Y, Fassotte MF, et al. Whole-body positron emission
tomography using 18F-fluorodeoxyglucose compared to standard procedures for
staging patients with Hodgkin's disease. *Haematologica*. 2001;86(3):266-273.
13. Munker R, Glass J, Griffeth LK, et al. Contribution of PET imaging to the initial staging
and prognosis of patients with Hodgkin's disease. *Annals of oncology*.
2004;15(11):1699-1704.

14. Naumann R, Beuthien-Baumann B, Reiss A, et al. Substantial impact of FDG PET imaging on the therapy decision in patients with early-stage Hodgkin's lymphoma. *British Journal of Cancer*. 2004;90(3):620-625.
15. Partridge S, Timothy A, O'Doherty MJ, Hain SF, Rankin S, Mikhaeel G. 2-Fluorine-18-fluoro-2-deoxy-D glucose positron emission tomography in the pretreatment staging of Hodgkin's disease: influence on patient management in a single institution. *Annals of oncology*. 2000;11(10):1273-1279.
16. Weihrauch MR, Re D, Bischoff S, et al. Whole-body positron emission tomography using 18F-fluorodeoxyglucose for initial staging of patients with Hodgkin's disease. *Annals of Hematology*. 2002;81(1):20-25.
17. Buchmann I, Reinhardt M, Elsner K, et al. 2-(fluorine-18)fluoro-2-deoxy-D-glucose positron emission tomography in the detection and staging of malignant lymphoma. A bicenter trial. *Cancer*. 2001;91(5):889-899.
18. Elstrom R, Leonard JP, Coleman M, Brown RK. Combined PET and low-dose, noncontrast CT scanning obviates the need for additional diagnostic contrast-enhanced CT scans in patients undergoing staging or restaging for lymphoma. *Annals of Oncology*. 19(10):1770-1773.
19. Pelosi E, Pregno P, Penna D, et al. Role of whole-body [18F] fluorodeoxyglucose positron emission tomography/computed tomography (FDG-PET/CT) and conventional techniques in the staging of patients with Hodgkin and aggressive non-Hodgkin lymphoma. *Radiol Med*. 2008;113(4):578-590.
20. Raanani P, Shasha Y, Perry C, et al. Is CT scan still necessary for staging in Hodgkin and non-Hodgkin lymphoma patients in the PET/CT era? *Ann Oncol*. 2006;17(1):117-122.

21. Wirth A, Seymour JF, Hicks RJ, et al. Fluorine-18 fluorodeoxyglucose positron emission tomography, gallium-67 scintigraphy, and conventional staging for Hodgkin's disease and non-Hodgkin's lymphoma. *Am J Med.* 2002;112(4):262-268.
22. Barrington SF, Qian W, Somer EJ, et al. Concordance between four European centres of PET reporting criteria designed for use in multicentre trials in Hodgkin lymphoma. *European Journal of Nuclear Medicine and Molecular Imaging.* 2010;37(10):1824-1833.
23. Biggi A, Gallamini A, Chauvie S, et al. International validation study for interim PET in ABVD-treated, advanced-stage hodgkin lymphoma: interpretation criteria and concordance rate among reviewers. *Journal of Nuclear Medicine.* May 2013;54(5):683-690.
24. Furth C, Amthauer H, Hautzel H, et al. Evaluation of interim PET response criteria in paediatric Hodgkin's lymphoma-results for dedicated assessment criteria in a blinded dual-centre read. *Annals of Oncology.* 2011;22(5):1198-1203.
25. Le Roux PY, Gastinne T, Le Gouill S, et al. Prognostic value of interim FDG PET/CT in Hodgkin's lymphoma patients treated with interim response-adapted strategy: comparison of International Harmonization Project (IHP), Gallamini and London criteria. *Eur J Nucl Med Mol Imaging.* 2011;38(6):1064-1071.
26. Barrington SF, MacKewn JE, Schleyer P, et al. Establishment of a UK-wide network to facilitate the acquisition of quality assured FDG-PET data for clinical trials in lymphoma. *Annals of Oncology.* 2011;22(3):739-745.
27. Cohen J. A coefficient of agreement for nominal scales. *Educ Psychol Meas* 1960;20:37-46.

28. Raemaekers JM, Andre MP, Federico M, et al. Omitting radiotherapy in early positron emission tomography-negative stage I/II Hodgkin lymphoma is associated with an increased risk of early relapse: Clinical results of the preplanned interim analysis of the randomized EORTC/LYSA/FIL H10 trial. *Journal of clinical oncology*. Apr 20 2014;32(12):1188-1194.
29. Radford J, Illidge T, Counsell N, et al. Results of a trial of PET-directed therapy for early-stage Hodgkin's lymphoma. *N Engl J Med*. 2015;372(17):1598-1607.
30. Altman D. Some common problems in medical research. Practical statistics for medical research. . Chapman & Hall/CRC; 1999:396-439.
31. El-Galaly TC, d'Amore F, Mylam KJ, et al. Routine Bone Marrow Biopsy Has Little or No Therapeutic Consequence for Positron Emission Tomography/Computed Tomography-Staged Treatment-Naive Patients With Hodgkin Lymphoma. *Journal of clinical oncology*. 2012;30(36):4508-4514.
32. Young CS, Young BL, Smith SM. Staging Hodgkin's Disease with 18-FDG PET. Comparison with CT and Surgery. *Clin Positron Imaging*. 1998;1(3):161-164.
33. El-Galaly TC, Hutchings M, Mylam KJ, et al. Impact of 18F-fluorodeoxyglucose positron emission tomography/computed tomography staging in newly diagnosed classical Hodgkin lymphoma: fewer cases with stage I disease and more with skeletal involvement. *Leuk Lymphoma*. 2014;55(10):2349-2355.
34. Barrington SF, Mikhaeel NG. When should FDG-PET be used in the modern management of lymphoma? *British Journal of Haematology*. 2014;164(3):315-328.
35. Dupuis J, Berriolo-Riedinger A, Julian A, et al. Impact of [18F]Fluorodeoxyglucose Positron Emission Tomography Response Evaluation in Patients With High-Tumor Burden Follicular Lymphoma Treated With Immunochemotherapy: A Prospective

Study From the Groupe d'Etudes des Lymphomes de l'Adulte and GOELAMS. *Journal of clinical oncology*. 2012;30(35):4317-4322.

36. Itti E, Meignan M, Berriolo-Riedinger A, et al. An international confirmatory study of the prognostic value of early PET/CT in diffuse large B-cell lymphoma: comparison between Deauville criteria and DeltaSUVmax. *European Journal of Nuclear Medicine and Molecular Imaging*. 2013;40(9):1312-1320.
37. Oki Y, Chuang H, Chasen B, et al. The prognostic value of interim positron emission tomography scan in patients with classical Hodgkin lymphoma. *British Journal of Haematology*. 2014;165(1):112-116.
38. Nols N, Mounier N, Bouazza S, et al. Quantitative and qualitative analysis of metabolic response at interim positron emission tomography scan combined with International Prognostic Index is highly predictive of outcome in diffuse large B-cell lymphoma. *Leuk Lymphoma*. 2014;55(4):773-780.
39. Pregno P, Chiappella A, Bello M, et al. Interim 18-FDG-PET/CT failed to predict the outcome in diffuse large B-cell lymphoma patients treated at the diagnosis with rituximab-CHOP. *Blood*. 2012;119(9):2066-2073.
40. Trotman J, Luminari S, Boussetta S, et al. Prognostic value of PET-CT after first-line therapy in patients with follicular lymphoma: a pooled analysis of central scan review in three multicentre studies. *The Lancet Haematology*. 2014;1(1):e17-e27.
41. Gallamini A, Barrington SF, Biggi A, et al. The predictive role of interim positron emission tomography for Hodgkin lymphoma treatment outcome is confirmed using the interpretation criteria of the Deauville five-point scale. *Haematologica*. 2014;99(6):1107-1113.

42. Yahalom J. Chemotherapy only in early-stage Hodgkin lymphoma: more relapses but "same" (or possibly worse) survival--reconsidering the misguided trend to omit radiotherapy. *Curr Hematol Malig Rep*. 2014;9(3):212-216.
43. Johnson PW, Federico M, Fossa A, et al. Response-adapted therapy based on interim FDG-PET scans in advanced Hodgkin Lymphoma: First analysis of the safety of de-escalation and efficacy of escalation in the International RATHL study (CRUK/07/033). *Hematological Oncology (Oral presentations)*. 2015;33:100-180; Abstract 008.
44. Boellaard R, Delgado-Bolton R, Oyen WJ, et al. FDG PET/CT: EANM procedure guidelines for tumour imaging: version 2.0. *European Journal of Nuclear Medicine and Molecular Imaging*. 2015;42(2):328-354.

Table 1 -level of agreement between RATHL stage (assigned by clinical assessment, ceCT and bone marrow biopsy) and the baseline PET-CT.

PET-CT	RATHL stage			
	1	2	3	4
1	0	1	2	0
2	0	406	37	19
3	0	38	240	15
4	0	47	74	292

Table 2 - Reasons for upstaging and downstaging according to PET-CT compared with the RATHL stage.

Upstaging by PET-CT due to	N (% of upstaged pts)
Extranodal disease on PET-CT in the following sites:	118 (74.2)
Bone marrow	92
Lung	11
Liver	2
Pleura	1
Multiple organs	12
Nodal disease :	35 (22.0)
Normal sized nodes that were FDG avid below the diaphragm	20
Normal sized nodes that were FDG avid above the diaphragm	7
Splenic FDG avid foci	7
Both of the above	1
Difference in opinion :	6 (3.8)
Imaging findings interpreted differently by the local radiologist and the core lab PET CT reader or the treating clinician	6
Downstaging by PET-CT due to	N (% of downstaged pts)
Extranodal disease :	25 (33.8)
Lung	11
Bone marrow	5
Pleura	3
Bone	1
Adrenal gland	1
Liver	2
Small bowel	1
Multiple organs	1
Nodal disease :	34 (45.9)
Enlarged nodes that were not FDG avid below the diaphragm	21
Enlarged nodes that were not FDG avid above the diaphragm	1
Splenomegaly on CT, normal FDG uptake	8
Splenic lesion/s on ceCT not FDG avid	3
Splenomegaly on CT & enlarged nodes not FDG avid	1
Difference in opinion :	15(20.3)
Imaging findings interpreted differently by the local radiologist and the core lab PET CT reader or the local radiologist and the treating clinician	15

Table 3 - Agreement between 'central' and 'local' readers at PET2 using liver threshold (A)
mediastinal threshold(B) and scores 1-5 (C)

A PET2 (using liver threshold)

Local	Central	
	Positive	Negative
Positive	54	15
Negative	9	222

B PET2 (using mediastinal threshold)

Local	Central	
	Positive	Negative
Positive	85	12
Negative	39	164

C PET2 (using five scores)

		Central score				
		1	2	3	4	5
Local score	1	55	59	15	2	0
	2	3	47	20	2	0
	3	3	1	19	5	0
	4	3	5	7	34	2
	5	0	0	0	4	14

Legends

Figures

Figure 1

Consort flow diagram demonstrating progress of patients through the trial from baseline to PET3.

Figure 2

CT (left) PET (right) coronal images show a case upstaged by PET-CT.

Nodal and splenic involvement was reported on CT and interpreted as stage 3. The PET scan showed multifocal uptake in bone marrow upstaging to stage 4.

Figure 3

CT (left) PET (right) axial images show a case downstaged by PET-CT.

There was nodal disease in the mediastinum and a 22mm lung nodule in the left lung (arrowed), reported on CT as stage 4. The PET scan showed high uptake in lymph nodes but no FDG uptake in the lung nodule suggesting the nodule was unlikely to be due to lymphoma interpreted as stage 2 (Panel A). After treatment, there was resolution of uptake in lymph nodes but the lung nodule (arrowed) was unchanged (Panel B).

Figure 1



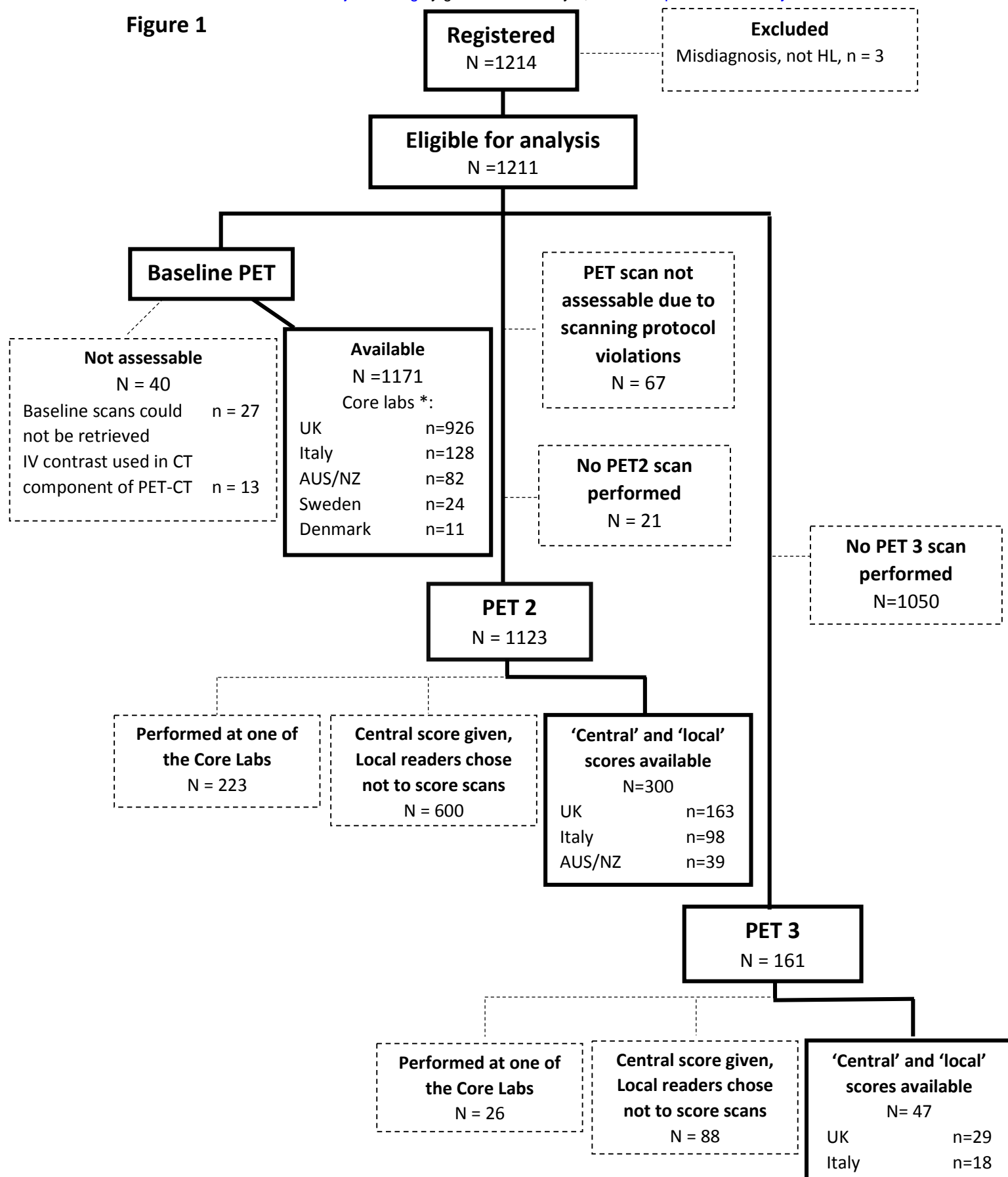

*UK Core Lab read scans from UK & Norway

Australia Core Lab read scans from Australia and New Zealand

10.0

0.0

Left



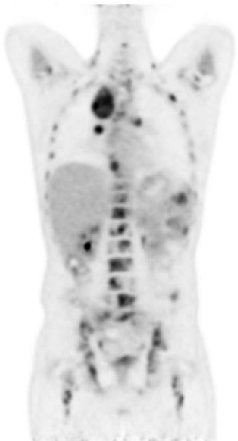

Left



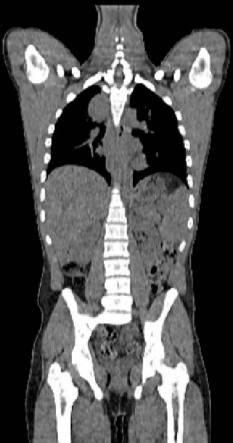

A



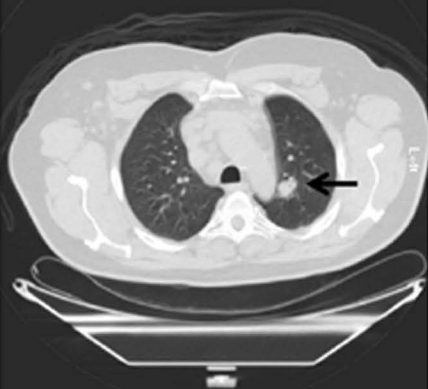

Posterior



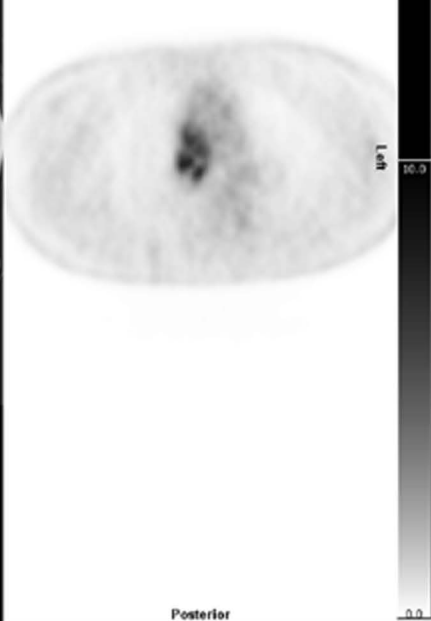

Posterior

B



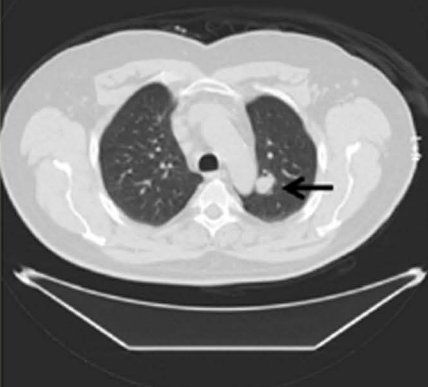

Posterior



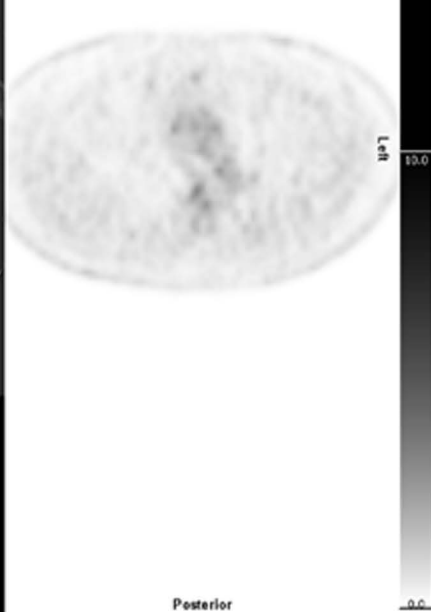

Posterior



blood

Prepublished online January 8, 2016;
doi:10.1182/blood-2015-11-679407

PET-CT for staging & early response: results from 'Response Adapted Therapy in Advanced Hodgkin Lymphoma' (RATHL) (CRUK/07/033)

Sally F. Barrington, Amy A. Kirkwood, Antonella Franceschetto, Michael J. Fulham, Thomas H. Roberts, Helén Almquist, Eva Brun, Karin Hjorthaug, Zaid N. Viney, Lucy C. Pike, Massimo Federico, Stefano Luminari, John Radford, Judith Trotman, Alexander Fosså, Leanne Berkahn, Daniel Molin, Francesco D'Amore, Donald A. Sinclair, Paul Smith, Michael J. O'Doherty, Lindsey Stevens and Peter W. Johnson

Information about reproducing this article in parts or in its entirety may be found online at:
http://www.bloodjournal.org/site/misc/rights.xhtml#repub_requests

Information about ordering reprints may be found online at:
<http://www.bloodjournal.org/site/misc/rights.xhtml#reprints>

Information about subscriptions and ASH membership may be found online at:
<http://www.bloodjournal.org/site/subscriptions/index.xhtml>

Advance online articles have been peer reviewed and accepted for publication but have not yet appeared in the paper journal (edited, typeset versions may be posted when available prior to final publication). Advance online articles are citable and establish publication priority; they are indexed by PubMed from initial publication. Citations to Advance online articles must include digital object identifier (DOIs) and date of initial publication.