



King's Research Portal

DOI:

[10.1016/j.schres.2014.12.022](https://doi.org/10.1016/j.schres.2014.12.022)

Document Version

Peer reviewed version

[Link to publication record in King's Research Portal](#)

Citation for published version (APA):

Fraguas, D., Díaz-Caneja, C. M., Pina-Camacho, L., Janssen, J., & Arango, C. (2016). Progressive brain changes in children and adolescents with early-onset psychosis: A meta-analysis of longitudinal MRI studies. *Schizophrenia Research*, 173(3), 132-139. <https://doi.org/10.1016/j.schres.2014.12.022>

Citing this paper

Please note that where the full-text provided on King's Research Portal is the Author Accepted Manuscript or Post-Print version this may differ from the final Published version. If citing, it is advised that you check and use the publisher's definitive version for pagination, volume/issue, and date of publication details. And where the final published version is provided on the Research Portal, if citing you are again advised to check the publisher's website for any subsequent corrections.

General rights

Copyright and moral rights for the publications made accessible in the Research Portal are retained by the authors and/or other copyright owners and it is a condition of accessing publications that users recognize and abide by the legal requirements associated with these rights.

- Users may download and print one copy of any publication from the Research Portal for the purpose of private study or research.
- You may not further distribute the material or use it for any profit-making activity or commercial gain
- You may freely distribute the URL identifying the publication in the Research Portal

Take down policy

If you believe that this document breaches copyright please contact librarypure@kcl.ac.uk providing details, and we will remove access to the work immediately and investigate your claim.

Progressive brain changes in children and adolescents with early-onset psychosis: a meta-analysis of longitudinal MRI studies

David Fraguas, MD, PhD,¹ Covadonga M. Díaz-Caneja, MD,¹ Laura Pina-Camacho, MD,^{1,2} Joost Janssen, PhD,^{1,3} Celso Arango, MD, PhD¹

1. Child and Adolescent Psychiatry Department, Hospital General Universitario Gregorio Marañón, CIBERSAM, Instituto de Investigación Sanitaria Gregorio Marañón (IiSGM), School of Medicine, Universidad Complutense, Madrid, Spain
2. Department of Child and Adolescent Psychiatry, Institute of Psychiatry, King's College London, London, UK
3. Brain Center Rudolf Magnus, Department of Psychiatry, University Medical Center Utrecht, The Netherlands

Corresponding author:

Celso Arango, MD, PhD

Child and Adolescent Psychiatry Department

Hospital General Universitario Gregorio Marañón

IiSGM, CIBERSAM.

C/ Ibiza 43

28009 Madrid, Spain

Tel.: 00 34 914 265 005 // Fax: 00 34 914 265 004

e-mail: carango@hggm.es, website: www.ua.hggm.es

ABSTRACT:

Background: Studies on longitudinal brain volume changes in patients with early-onset psychosis (EOP) are particularly valuable for understanding the neurobiological basis of brain abnormalities associated with psychosis. However, findings have not been consistent across studies in this population. We aimed to conduct a meta-analysis on progressive brain volume changes in children and adolescents with EOP.

Methods: A systematic literature search of magnetic resonance imaging (MRI) studies comparing longitudinal brain volume changes in children and adolescents with EOP and healthy controls was conducted. The annualized rates of relative change in brain volume by region of interest (ROI) were used as raw data for the meta-analysis. The effect of age, sex, duration of illness, and specific diagnosis on volume change was also evaluated.

Results: Five original studies with 156 EOP patients (mean age at baseline MRI in the five studies ranged from 13.3 to 16.6 years, 67.31% males) and 163 age- and sex-matched healthy controls, with a mean duration of follow-up of 2.46 years (range 2.02-3.40), were included. Frontal gray matter (GM) was the only region in which significant differences in volume change over time were found between patients and controls (Hedges' g -0.435, 95% confidence interval (CI): -0.678 to -0.193, $p < 0.001$). Younger age at baseline MRI was associated with greater loss of temporal GM volume over time in patients as compared with controls ($p = 0.005$). Within patients, a diagnosis of schizophrenia was related to greater occipital GM volume loss over time ($p = 0.001$).

Conclusions: Compared with healthy individuals, EOP patients show greater progressive frontal GM loss over the first few years after illness onset. Age at baseline MRI and diagnosis of schizophrenia appear to be significant moderators of particular specific brain volume changes.

Key words: brain volume; gray matter; early-onset psychosis; meta-analysis; MRI; longitudinal.

1. Introduction

Recent meta-analyses assessing longitudinal brain changes over a 2- to 10-year follow-up period in patients with adult-onset schizophrenia suggest progressive decreases over time in cortical gray matter (GM) volume compared with healthy controls (Fusar-Poli et al., 2013; Haijma et al., 2013; Olabi et al., 2011; Vita et al., 2012). These changes seem to be even greater in patients with early-onset psychosis (EOP, i.e., patients with psychotic symptoms appearing before the age of 18 years and diagnosed with psychotic disorder) (Gogate et al., 2001; Vita et al., 2012), especially during the first 1-3 years after the onset of psychotic symptoms (Arango et al., 2012; Brent et al., 2013).

In particular, compared with healthy controls, patients with EOP – both those with first-episode psychosis (FEP) and non-FEP patients – show greater progressive GM volume decreases over time in total GM volume (TGV), and frontal GM and parietal GM volumes (Arango et al., 2012; Gogtay et al., 2004b; Jacobsen et al., 1998; Rapoport et al., 1999; Reig et al., 2009a; Thompson et al., 2001). EOP patients also show greater decreases in cerebellar (Greenstein et al., 2011; Keller et al., 2003a), hippocampal (Giedd et al., 1999; Jacobsen et al., 1998; Johnson et al., 2013b; Mattai et al., 2011a; Nugent et al., 2007), and thalamic volume (James et al., 2002; Janssen et al., 2012; Rapoport et al., 1997), and greater increases in lateral ventricle volume (Giedd et al., 1999; James et al., 2004; Rapoport et al., 1997).

However, findings in EOP patients have not been consistent across longitudinal studies. One study reported loss of corpus callosum (CC) volume over time (Keller et al., 2003b), which was not reported in (Johnson et al., 2013a). Several studies showed greater progressive loss of temporal GM volume over time compared with healthy controls (Gogtay et al., 2004b; Jacobsen et al., 1998; James et al., 2004; Rapoport et al., 1999), but see (Arango et al., 2012). There were even two studies reporting an absence of progressive brain changes in patients over the first 2-3 years of follow-up (James et al., 2004; James et al., 2002).

Discrepant volumetric findings in young people may be at least partly attributable to different factors and conditions that moderate the detected pattern of structural brain changes, i.e., 1) differences in sex proportion

(Janssen et al., 2012; Lenroot et al., 2007), 2) age at onset (Vita et al., 2012), 3) duration of illness (Haijma et al., 2013), 4) duration of follow-up (Haijma et al., 2013; Vita et al., 2012), 5) brain regions of interest (ROIs) under study (Arango et al., 2008), 6) use of voxel-based morphometry (VBM) versus ROI-based approaches (Giuliani et al., 2005), 7) exposure to lithium or antipsychotic treatment (Fusar-Poli et al., 2013; Hafeman et al., 2012; Haijma et al., 2013; Ho et al., 2011; Navari and Dazzan, 2009), 8) symptom presentation and severity (Arango et al., 2012; DeLisi et al., 1998; Nery et al., 2009; Strakowski et al., 2002), and 9) diagnostic heterogeneity (Arango et al., 2008; Arango et al., 2012).

Childhood-onset schizophrenia (COS) is defined as schizophrenia with onset prior to age 13 years. Individuals with COS are reported to show a higher rate of pre-psychotic neurodevelopmental problems as compared with adolescent-onset cases (Arango et al., 2008; Hollis, 1995). Cross-sectional and longitudinal studies report GM volume deficits in COS that could be considered an *exaggeration* of GM development reported in typically developing subjects (Burke et al., 2008; Greenstein et al., 2006; Thompson et al., 2001), while studies in patients with late-adolescent-onset and adult-onset forms of the disease (adult-onset schizophrenia – AOS) report less marked differences in parietal GM volume and more marked differences in the later maturing prefrontal and temporal cortices as compared with their childhood-onset counterparts (Janssen et al., 2014a; Rimol et al., 2010; Rimol et al., 2012). This is also true for first-episode non-schizophrenia patients (e.g., patients with early-onset bipolar disorder) who are reported to show similar, albeit less marked and widespread, age-related GM volume abnormalities and trajectories than SSD patients (El-Sayed et al., 2010; Farrow et al., 2005; Janssen et al., 2014b; Janssen et al., 2008). This suggests a neurobiological continuum between EOP and adult-onset psychosis (AOP) (Arango et al., 2008), with the former following a more severe clinical and functional course (Bernardo and Bioque, 2014; Driver et al., 2013).

In typically developing individuals, maturation of TGV includes an increase during childhood with a peak around puberty, followed by a sustained decrease during adolescence (Gogtay et al., 2004a). However, rate and amount of GM

loss varies by region and age, supposedly starting in the dorsal parietal cortices around puberty and then spreading rostrally over the frontal cortex (after reaching peak volume at 11-12 years of age) and caudally and laterally over the occipital, parietal, and finally the temporal cortex (after reaching peak volume at 16-17 years of age) (Gogtay et al., 2004a) and the dorsolateral prefrontal cortex, which does not reach adult dimensions until the early 20s (Lenroot et al., 2007). In fact, longitudinal trajectories suggest that the rate of cortical and hippocampal GM loss plateaus during adolescence (Giedd et al., 1999; Sporn et al., 2003). The pattern of morphological brain changes in EOP patients may thus be modulated by age (and thus stage of brain development) at illness onset.

Studies on brain volume changes in children and adolescents with psychosis seem to be particularly valuable for understanding the neurobiological basis of the illness overall (Brent et al., 2013). However, to date, a meta-analysis on progressive brain volume changes in children and adolescents with EOP has never been conducted.

The primary goal of the current meta-analysis was to examine to what extent EOP patients undergo progressive brain volume changes compared with healthy controls. We also aimed to assess the effect of factors potentially affecting brain volume change, such as age, male to female ratio, duration of illness, and specific diagnosis.

2. Methods

2.1. Selection procedures

2.1.1. Search strategies

Using the Preferred Reporting Items for Systematic Reviews and Meta-analyses (PRISMA) flow diagram for literature search, a systematic two-step literature search was conducted to identify appropriate studies (Moher et al., 2009). First, a PubMed, Web of Science, and Embase search was performed to detect putative longitudinal MRI studies in EOP. The search was conducted from inception through May 2014. The following search terms were used: “magnetic resonance imaging” (MRI) (OR “MRI” OR “neuroimaging”) AND “psychosis” (OR

“schizophrenia”) AND adolescent (OR “child”) AND “longitudinal” (OR “progressive” OR “follow-up”) NOT review, and combinations of the above terms. Second, the reference list of the selected articles was manually checked for any studies not identified by the computerized literature search. There was no language restriction.

2.1.2. Selection criteria

Studies were considered for review if they met the following hierarchical criteria: 1) they were published as original peer-reviewed articles; 2) they compared patients with a diagnosis of psychotic disorder (according to DSM-IV, DSM-III-R, or ICD-10) with age- and sex-matched healthy controls; 3) patients were younger than 18 years old at the beginning of the psychotic illness; 4) the studies had a longitudinal design (i.e., patients and controls were followed over a time period and underwent two or more MRI assessments); and 5) they used ROI volumetric analysis of structural MRI data (studies providing information on areas, volume estimation by means of an inadequate number of slices, VBM, cortical pattern matching, diffusion tensor imaging, tractography, or other techniques that do not provide brain volumetric data for a priori defined anatomical regions of interest were not included).

Studies were excluded if 1) there were fewer than five subjects in the EOP group and/or the control group; 2) the data overlapped with those of another publication assessing the same ROIs, in which case the publication with the largest group size was selected; 3) the data did not contribute to an ROI included in the meta-analyses (meta-analyses were conducted when at least 3 independent studies reported the volume of the specific ROI); and 4) the means and standard deviations (SD) of the baseline and follow-up volumes of the included ROIs were not reported (or could not be extracted from the reported data or retrieved from the authors).

Supplementary Table 1 provides a summary of longitudinal MRI studies in EOP and the reason for exclusion from this meta-analysis as appropriate.

2.1.3. ROI selection and data abstraction

The following ROIs were included in the meta-analysis: total brain volume (TBV), TGV, frontal GM volume, parietal GM volume, temporal GM volume, and occipital GM volume. For each of the ROIs, brain volume changes were extracted as the primary outcome. Specifically, volume was extracted in mL, and the mean and SD of the percentage change in volume was computed as follows: $[(\text{volume at follow-up} - \text{volume at baseline}) / \text{volume at baseline}] * 100$. Annualized rates of loss of brain volume were then estimated by dividing the percentage volume change over time in each study by the mean inter-scan interval (all included studies had a mean interval > 1 year). These were the raw data used for meta-analysis (see Supplementary Table 2 for details).

When articles provided data for defined subgroups (for example, by sex or by left/right hemisphere), the data were combined (weighted by the sample size of each group) so that each study contributed only one datapoint per ROI to the meta-analysis. This was done in order to make the data from the different studies comparable.

The data extracted from the studies also included author names, year of publication, number of participants, age at baseline, proportion of male participants, handedness, diagnosis, duration of illness (as the time from the reported age at onset to MRI acquisition), and duration of follow-up (as the mean interval between MRI scans). In instances where the primary outcome measures and/or the above-mentioned demographic/clinical data could not be retrieved from the original publication, the corresponding authors were contacted by e-mail.

2.2. Statistical analysis

Data were entered into an electronic database and analyzed with a quantitative meta-analytical approach using Comprehensive Meta-Analysis (CMA) Software version 2 (Biostat, Inc., Englewood, NJ) (Borenstein et al., 2005).

The effect size was estimated by calculating Hedges' unbiased *g*. Negative values reflected greater brain volume reduction in patients compared with controls from baseline to follow-up. Standardized effect sizes were combined to produce a single summary estimate using random-effects techniques based on

the method of maximum likelihood (DerSimonian and Laird, 1986). To limit the risk of false positive (type I) errors arising from multiple comparisons, we adjusted the p-value by dividing it by the number of meta-analyses conducted (corrected $p = 0.0083$ ($0.05/6$)).

To assess the heterogeneity among study point estimates, we calculated the Q statistic, with magnitude of heterogeneity being evaluated using the I^2 statistic (a measure of the proportion of variance in summary effect size attributable to heterogeneity) (Lipsey and Wilson, 2000).

Publication bias was assessed by visually inspecting funnel plots and applying Egger's regression test (Egger et al., 1997). In addition, we used Orwin's fail-safe N (Orwin, 1983). This generated the number of unpublished studies that would be needed to move estimates to a non-significant threshold. When the funnel plot or test statistics suggested publication bias, we used the Duval and Tweedie trim-and-fill method to estimate an effect size corrected for publication bias (Duval and Tweedie, 2000).

The influence of demographic and clinical variables was tested using weighted linear meta-regression analyses (mixed effects regression, unrestricted maximum likelihood), with study effect size as the independent variable and either age (as mean age of patients at baseline MRI in years), sex (as percentage of male patients), duration of illness (as time from the reported age at onset to MRI acquisition in years), and specific diagnosis (as percentage of patients with a diagnosis of schizophrenia) as the dependent variables.

3. Results

3.1. Search results

The initial literature search yielded 1047 studies. After removing 777 duplicates, 270 potential studies were fully assessed. Of the 270 studies, 21 fulfilled the inclusion criteria. Of those, 16 met at least one exclusion criterion (Supplementary Table 1). The final meta-analysis database comprised five original independent studies (Arango et al., 2012; Gogtay et al., 2004b; James et al., 2004; Reig et al., 2009a; Sporn et al., 2003). The study by Gogtay and colleagues (Gogtay et al., 2004b) provided separate volumetric data for two

independent groups of EOP patients: COS and psychosis not otherwise specified (NOS). Thus, for purposes of this meta-analysis, they were considered two different studies. The overall sample was composed of 156 EOP patients and 163 healthy controls. The mean duration of follow-up was 2.46 years (range 2.02 to 3.40). Figure 1 shows the flowchart of the systematic literature search strategy.

FIGURE 1 ABOUT HERE

3.2. *Demographic characteristics*

The mean age of EOP patients in each of the five included studies ranged from 13.3 to 16.6 years. The percentage of male patients in each of the five included studies ranged from 56.3% to 84.2%, with male patients outnumbering female patients overall (male patients $n=105$ (67.31%), female patients $n=51$ (32.69%)). Of the 156 patients, 82 (52.6%) were experiencing their first episode of psychosis. Details of the included studies are shown in Table 1.

TABLE 1 ABOUT HERE

3.3. *Results of the main meta-analysis*

Random effects analyses were conducted for 6 ROIs: TBV, TGV, frontal GM volume, parietal GM volume, temporal GM volume, and occipital GM volume. Results are presented in Table 2.

After correction for multiple comparisons, greater frontal GM volume reductions over time were found in EOP patients compared with healthy controls (mean Hedges' g -0.435, 95% confidence interval (CI): -0.678 to -0.193, corrected $p<0.001$). Figure 2 shows the forest plot for the meta-analysis of the three studies assessing longitudinal changes in frontal GM volume (Arango et al., 2012; Reig et al., 2009a; Sporn et al., 2003).

TABLE 2 ABOUT HERE

FIGURE 2 ABOUT HERE

There were no significant differences between patients and controls in changes over time in TBV, TGV, parietal, temporal, or occipital GM volumes (all p-values > 0.05, except for occipital GM volume for which significant differences were found before correction for multiple comparisons (uncorrected $p = 0.047$)) (see Table 2).

3.4. *Publication bias, heterogeneity, and sensitivity analysis*

Statistically significant heterogeneity was detected for temporal ($Q=9.607$, $I^2=79.18\%$, $p=0.008$) and occipital ($Q=11.893$, $I^2=83.18\%$, $p=0.003$) GM volumes. Egger's test indicated a presence of publication bias for TBV ($p=0.010$), TGV ($p=0.049$), and parietal GM volume ($p=0.025$). Indeed, trim-and-fill adjustment showed that, after correction for publication bias, differences in parietal GM volume change over time between patients and controls were significant at the uncorrected level (mean Hedges' g after trim-and-fill method - 0.369, 95% CI -0.560 to -0.138) (see Table 2). Frontal GM volume was the only measure for which neither significant heterogeneity nor publication bias was found.

For each ROI, the modifying effects of age, male proportion, duration of illness, and diagnosis were investigated using meta-regression analyses. Two significant associations were found between these variables and effect size. First, mean age of patients at baseline MRI was associated with effect size in temporal GM, thus the younger the patient, the greater the loss of temporal GM volume over the follow-up period compared with the control group (Beta=1.425, 95% CI: 0.427 to 2.423, $p=0.005$). Second, within patients, a diagnosis of schizophrenia was related to greater loss of occipital GM volume over the follow-up period (Beta= -0.013, 95% CI: -0.021 to -0.005, $p=0.001$). The effect of diagnosis (having schizophrenia vs. other psychotic disorders) on changes in TBV, TGV, and frontal, parietal, or temporal GM volume was not significant (all p-values > 0.05). The effects of sex (proportion of males) and duration of illness

on the effect size of volume changes in the assessed ROIs were not significant either. Supplementary Table 3 summarizes the meta-regression data.

4. Discussion

Findings from the present meta-analysis suggest that, compared with age- and sex-matched healthy controls, patients with EOP exhibit greater progressive loss in frontal GM, but not in TBV, TGV, parietal GM volume, temporal GM volume, or occipital GM volume over the first few years after illness onset. These results suggest that progressive cortical GM changes in EOP occur with regional specificity.

Recent meta-analyses in adult patients with schizophrenia (Haijma et al., 2013; Olabi et al., 2012) have reported larger decreases over time in TGV, frontal GM volume, temporal GM volume, parietal GM volume, and occipital GM volume in patients relative to healthy controls. These results have been replicated in mixed samples of adolescent and adult patients with schizophrenia (Vita et al., 2012) as well as in original studies in EOP patients (Arango et al., 2012; Jacobsen et al., 1998; Rapoport et al., 1999; Thompson et al., 2001). Nevertheless, these findings have not been consistent across studies (e.g., it has been reported that occipital GM volume shows a positive annualized percentage of change both in patients and controls (Vita et al., 2012). Even though our meta-analysis found a pattern of GM loss for TGV, frontal GM, parietal GM, and temporal GM for both EOP patients and controls, and occipital GM loss for patients only, that loss was significantly larger only in the frontal lobe for patients compared with controls.

A type II error, i.e., a failure to detect an effect that is present, may underlie our regional-specific findings. In our study, the difference in volume loss over the follow-up period between patients and controls in both occipital GM and parietal GM showed a trend towards significance ($p=0.047$, and $p=0.052$, respectively). Indeed, after correction for publication bias, differences in parietal GM volume change reached statistical significance (although this finding did not survive multiple comparison correction, see Table 2). In this context, frontal GM would be merely the ROI that showed the most marked difference between patients

and controls during follow-up. This is congruent with findings in adult patients with schizophrenia showing the greatest effect size for frontal volume loss as compared with the other lobes (Haijma et al., 2013; Olabi et al., 2012; Vita et al., 2012). Furthermore, it is consistent with a recent study showing decreased frontal cortical thickness and increased sulcal width in adolescents with psychoses who were diagnosed with schizophrenia or bipolar disorder with psychotic symptoms after a two-year clinical follow-up when compared with controls (Janssen et al., 2014a). In addition, although our meta-analysis did not find a significantly greater loss of temporal GM volume in EOP patients compared with controls, it showed that mean age of patients at baseline MRI was associated with the effect size in this ROI, thus the younger the patient, the greater the loss of temporal GM volume over the follow-up period compared with controls. This effect of age could partly explain the heterogeneous temporal GM volume findings in previous studies.

Some of the discrepancies between previous results of meta-analyses of longitudinal MRI studies, e.g., (Haijma et al., 2013; Olabi et al., 2012; Vita et al., 2012), and our findings could be partially explained by the particular developmental stage of patients included in our study and their region-related brain development pattern. The mean age of patients of the five studies included in the present meta-analysis ranged from 13.3 to 16.6 years. At that developmental stage, frontal and occipital poles are likely to be the ones that are most affected and show greater differences compared with controls, as they are actually undergoing active maturation at these ages, while the temporal lobe shows a later maturation pattern (Arango et al., 2008). Our results would thus support the hypothesis that, in EOP, there is an exaggeration of the *normal* brain GM loss that takes place in adolescence, a physiological process in which volume loss (Gogtay et al., 2004a) and flattening of cortical GM appear to be greatest in the frontal and occipital regions as compared with other cortical regions (Aleman-Gomez et al., 2013). In fact, purely adolescent EOP cohorts are reported to show frontal (but not parietal or temporal) GM volume deficits compared with age-matched healthy individuals, both in cross-sectional (Moreno et al., 2005) and longitudinal studies (Reig et al., 2009a). Of note, mean age at scan of the patients of the five studies included in this meta-

analysis (13.3 to 16.6 years) should not be considered equal to mean age at onset of psychosis. Indeed, duration of illness (and thus patient age at onset) varied among studies (from 0.27 years in adolescent-onset psychosis studies to 5.50 years in COS studies). Thus, age-related findings in our study could be potentially confounded by a time-of-measurement effect. That said, the effect of duration of illness on brain volume changes over the follow-up period was not significant for any of the ROIs.

The mechanisms that lead to an *exaggeration* of progressive GM loss in EOP patients may include anomalous neurodevelopmental processes (most likely glial and vascular rather than purely neuronal changes (Rapoport and Gogtay, 2008), excessive and aberrant synaptic pruning with a reduction of neuropil rather than a deficit in the total number of neurons (Cannon et al., 2014; Whitford et al., 2007), aberrant neurogenesis, axonal growth, myelination, or synaptogenesis, and GM disorganization (Mauney et al., 2013; van Os et al., 2010)), dopamine sensitization (Howes and Murray, 2014), epigenetic changes (van Os et al., 2010), oxidative damage (Fraguas et al., 2012), and pro-inflammatory status (Garcia-Bueno et al., 2014). According to the two-hit hypothesis, early GM loss in EOP patients would be due to the interaction of genetic or very early vulnerabilities (first *hit*) with a second *hit* around adolescence (typical age of onset of psychosis) (Brown, 2011; Maynard et al., 2001). These *hits* could trigger or maintain pathophysiological mechanisms that would lead to abnormal brain development and may pre-date illness onset (Rapoport et al., 2012). The two-hit hypothesis appears to be supported by prospective neuroimaging studies of non-psychotic full siblings of COS patients. These individuals show a pattern of frontal and temporal GM deficits in childhood that appear to *normalize* by the time they reach late adolescence (Raznahan et al., 2011). The normalization of cortical GM loss would represent a *resilient phenotype* in siblings. Early GM loss in siblings would be due to genetic vulnerabilities (first *hit*), but the second *hit* around adolescence would be absent or overcome by a plastic response of *normalization* of the early GM abnormalities. Conversely, EOP patients would represent a group in which the *two-hits* are present so they do not develop this *resilient phenotype* (Rapoport

et al., 2012). This observation was recently replicated in a *non-overlapping* sample of healthy siblings and matched healthy controls (Mattai et al., 2011b).

There are several limitations to this study that should be taken into account when interpreting the results. Firstly, we assessed patients with EOP, which is a diagnostically heterogeneous group. The small sample size limited the capacity of analysis for a specific diagnosis, such as schizophrenia. To reduce the consequences of this limitation, we conducted a meta-regression with specific diagnosis (percentage of patients with a diagnosis of schizophrenia) as the dependent variable. Within the group of EOP patients, a diagnosis of schizophrenia was related only to greater loss of occipital GM volume during follow-up, while effect of a diagnosis of schizophrenia on the other ROIs was not significant. Although the pioneering studies assessing progressive cortical loss in COS as compared with other childhood-onset psychoses suggested that progressive cortical loss may be diagnostically specific to the former group (Gogtay et al., 2004b), our results suggest that differences between schizophrenia and affective psychosis are more quantitative than qualitative, with observed morphometric measures for bipolar patients positioned between healthy controls and schizophrenia patients (Arango et al., 2014). Since some of these brain abnormalities seem to predict outcome, they may represent a marker of severity rather than of specific psychosis diagnosis. Indeed, excessive GM loss in the early stages of psychotic illness may be considered a marker of poorer prognosis (e.g., it has been associated with longer duration of hospitalization during follow-up and with less improvement in psychotic symptoms) (Arango et al., 2012). In this sense, the schizophrenia finding may be an epiphenomenon driven by severity and/or medication (Arango et al., 2014).

Secondly, within the group of EOP patients, we did not distinguish between childhood-onset (i.e., onset before 13 years of age) and adolescent-onset cases and, given the limited sample size, we did not conduct specific subanalyses for childhood-onset patients (who seem to follow a clinical and neurobiological continuum with the adolescent- and adult-onset cases (Arango et al., 2008; Driver et al., 2013)).

Thirdly, it has been suggested that progressive GM volume decreases in schizophrenia patients are associated with exposure to antipsychotic treatment (Fusar-Poli et al., 2013; Haijma et al., 2013; Vita et al., 2012). However, antipsychotic dose over the follow-up period was not available for 3 out of the 5 studies included in the meta-analysis. This is relevant because young people may be especially sensitive to antipsychotic-related adverse effects (e.g., extrapyramidal side effects, sedation, prolactin elevation, weight gain) (Kumra et al., 2008), and it is not known if the heightened sensitivity also moderates the putative relationship between antipsychotic drugs and brain volume changes. However, a recent study examining lobar cortical thickness and surface area width in healthy controls, EOP-schizophrenia and EOP-bipolar disorder with psychotic symptoms found no within-patient correlation between anatomical variation and dose of chlorpromazine equivalents used (Janssen et al., 2014a).

Fourthly, although data annualization allows comparison between studies, it makes the assumption that brain volume loss is equivalent over all years of follow-up. However, it is unlikely that this loss is linear over time (Weinberger and McClure, 2002).

Fifthly, different brain imaging acquisition and processing techniques may have an impact on observed effect sizes. A study assessing the increase in variability when combining volumetric data from different scanners showed that occipital lobe volumes had greater intersite coefficient of variation than frontal, parietal, or temporal lobes (Reig et al., 2009b). Although this may be due to a size effect, i.e., small variations in smaller regions have a greater effect than small variations in larger regions, significant heterogeneity in temporal GM volume and occipital GM volume may be a consequence, at least in part, of greater intersite coefficient of variation. Furthermore, we did not control for slice thickness of MRI scans. In the meta-analysis by Vita and colleagues, slice thickness of MRI scans was a significant moderator of effect size for whole brain and superior temporal gyrus GM, indicating more evident differences between patients and controls detected in technologically more sophisticated studies (Vita et al., 2012). That said, all but one of the studies included in this meta-analysis used the same slice thickness (i.e., 1.5 mm).

Sixthly, we were not able to investigate the effect of left/right asymmetry. This is a controversial topic. The meta-analysis by Vita and colleagues reported that progressive cortical changes more markedly affect the left hemisphere (Vita et al., 2012). However, the meta-analysis by Haijma and colleagues concluded that significant differences in effect sizes between the left and right hemisphere were observed only for the planum temporale, without significant effects for frontal, parietal, or occipital regions (Haijma et al., 2013). Moreover, including separate left and right measures in this meta-analysis would have resulted in a need to increase the number of comparisons with a derived increased risk of finding false positive associations.

Seventhly, effect of intelligence quotient (IQ) on brain volume changes was not investigated. The largest cross-sectional meta-analysis of brain volume in adult schizophrenia patients did not find a significant moderating effect of IQ on brain volume differences between patients and controls (Haijma et al., 2013).

In conclusion, this meta-analysis revealed that, during the first few years after illness onset, children and adolescents with EOP show greater progressive frontal GM loss compared with healthy controls. Future studies should focus on the neurobiological underpinnings of these pathologic progressive brain changes. The correlates of volume changes at cellular and network levels and the study of neurodevelopmental trajectories associated with different psychotic disorders may be promising areas of research for developing new therapeutic tools.

5. Acknowledgments

This study was supported by the Spanish Ministry of Economy and Competitiveness, Instituto de Salud Carlos III (FIS PS09/01442 and PI12/1303), CIBERSAM, Madrid Regional Government (S2010/BMD-2422 AGES), European Union Structural Funds and European Union Seventh Framework Program under grant agreements FP7-HEALTH-2009-2.2.1-2-241909 (Project EU-GEI), FP7-HEALTH-2009-2.2.1-3-242114 (Project OPTiMISE), FP7-HEALTH-2013-2.2.1-2-603196 (Project PSYSCAN) and FP7-HEALTH-2013-2.2.1-2-602478 (Project METSY); Fundación Alicia Koplowitz (FAK2012,

FAK2013), Fundación Mutua Madrileña (FMM2009), and ERA-NET NEURON (Network of European Funding for Neuroscience Research) (PIM2010ERN-00642).

6. Conflicts of interest

Dr. David Fraguas has been a consultant and/or advisor to and has received honoraria from AstraZeneca, Bristol-Myers-Squibb, Janssen, Lundbeck, Otsuka, and Pfizer.

Dr. Covadonga M. Diaz-Caneja has held a Río Hortega grant, Instituto de Salud Carlos III, Spanish Ministry of Economy and Competitiveness, and a grant from the Fundación Alicia Koplowitz.

Dr. Laura Pina-Camacho holds a grant from the Fundación Alicia Koplowitz and has previously held a Río Hortega grant, Instituto de Salud Carlos III, Spanish Ministry of Economy and Competitiveness.

Dr. Joost Janssen has no conflict of interest.

Dr. Celso Arango. has been a consultant to or has received honoraria or grants from Abbot, Amgen, AstraZeneca, Bristol-Myers-Squibb, Caja Navarra, CIBERSAM, Fundación Alicia Koplowitz, Instituto de Salud Carlos III, Janssen Cilag, Lundbeck, Merck, Spanish Ministry of Science and Innovation, Ministry of Health, Ministry of Economy and Competitiveness, Mutua Madrileña, Otsuka, Pfizer, Roche, Servier, Shire, Takeda, and Schering-Plough.

7. References

Aleman-Gomez, Y., Janssen, J., Schnack, H., Balaban, E., Pina-Camacho, L., Alfaro-Almagro, F., Castro-Fornieles, J., Otero, S., Baeza, I., Moreno, D., Bargallo, N., Parellada, M., Arango, C., Desco, M., 2013. The human cerebral cortex flattens during adolescence. *J Neurosci* 33(38), 15004-15010.

Arango, C., Fraguas, D., Parellada, M., 2014. Differential neurodevelopmental trajectories in patients with early-onset bipolar and schizophrenia disorders. *Schizophr Bull* 40 Suppl 2, S138-146.

Arango, C., Moreno, C., Martinez, S., Parellada, M., Desco, M., Moreno, D., Fraguas, D., Gogtay, N., James, A., Rapoport, J., 2008. Longitudinal brain changes in early-onset psychosis. *Schizophr Bull* 34(2), 341-353.

- Arango, C., Rapado-Castro, M., Reig, S., Castro-Fornieles, J., Gonzalez-Pinto, A., Otero, S., Baeza, I., Moreno, C., Graell, M., Janssen, J., Parellada, M., Moreno, D., Bargallo, N., Desco, M., 2012. Progressive brain changes in children and adolescents with first-episode psychosis. *Arch Gen Psychiatry* 69(1), 16-26.
- Bernardo, M., Bioque, M., 2014. What have we learned from research into first-episode psychosis? *Rev Psiquiatr Salud Ment* 7(2), 61-63.
- Borenstein, M.H.L., Higgins, J., Rothstein, H., 2005. *Comprehensive Meta-Analysis Version 2. .* Biostat, Englewood, NJ, USA.
- Brent, B.K., Thermenos, H.W., Keshavan, M.S., Seidman, L.J., 2013. Gray matter alterations in schizophrenia high-risk youth and early-onset schizophrenia: a review of structural MRI findings. *Child Adolesc Psychiatr Clin N Am* 22(4), 689-714.
- Brown, A.S., 2011. The environment and susceptibility to schizophrenia. *Prog Neurobiol* 93(1), 23-58.
- Burke, L., Androutsos, C., Jogia, J., Byrne, P., Frangou, S., 2008. The Maudsley Early Onset Schizophrenia Study: the effect of age of onset and illness duration on fronto-parietal gray matter. *Eur Psychiatry* 23(4), 233-236.
- Cannon, T.D., Chung, Y., He, G., Sun, D., Jacobson, A., van Erp, T.G., McEwen, S., Addington, J., Bearden, C.E., Cadenhead, K., Cornblatt, B., Mathalon, D.H., McGlashan, T., Perkins, D., Jeffries, C., Seidman, L.J., Tsuang, M., Walker, E., Woods, S.W., Heinssen, R., 2014. Progressive Reduction in Cortical Thickness as Psychosis Develops: A Multisite Longitudinal Neuroimaging Study of Youth at Elevated Clinical Risk. *Biol Psychiatry*.
- DeLisi, L.E., Sakuma, M., Ge, S., Kushner, M., 1998. Association of brain structural change with the heterogeneous course of schizophrenia from early childhood through five years subsequent to a first hospitalization. *Psychiatry Res* 84(2-3), 75-88.
- DerSimonian, R., Laird, N., 1986. Meta-analysis in clinical trials. *Control Clin Trials* 7(3), 177-188.
- Driver, D.I., Gogtay, N., Rapoport, J.L., 2013. Childhood onset schizophrenia and early onset schizophrenia spectrum disorders. *Child Adolesc Psychiatr Clin N Am* 22(4), 539-555.
- Duval, S., Tweedie, R., 2000. Trim and fill: A simple funnel-plot-based method of testing and adjusting for publication bias in meta-analysis. *Biometrics* 56(2), 455-463.
- Egger, M., Davey Smith, G., Schneider, M., Minder, C., 1997. Bias in meta-analysis detected by a simple, graphical test. *Bmj* 315(7109), 629-634.
- El-Sayed, M., Steen, R.G., Poe, M.D., Bethea, T.C., Gerig, G., Lieberman, J., Sikich, L., 2010. Brain volumes in psychotic youth with schizophrenia and mood disorders. *Journal of psychiatry & neuroscience : JPN* 35(4), 229-236.
- Farrow, T.F., Whitford, T.J., Williams, L.M., Gomes, L., Harris, A.W., 2005. Diagnosis-related regional gray matter loss over two years in first episode schizophrenia and bipolar disorder. *Biol Psychiatry* 58(9), 713-723.
- Fraguas, D., Gonzalez-Pinto, A., Mico, J.A., Reig, S., Parellada, M., Martinez-Cengotitabengoa, M., Castro-Fornieles, J., Rapado-Castro, M., Baeza, I., Janssen, J., Desco, M., Leza, J.C., Arango, C., 2012. Decreased glutathione levels predict loss of brain volume in children and adolescents with first-episode psychosis in a two-year longitudinal study. *Schizophr Res* 137(1-3), 58-65.
- Fusar-Poli, P., Smieskova, R., Kempton, M.J., Ho, B.C., Andreasen, N.C., Borgwardt, S., 2013. Progressive brain changes in schizophrenia related to antipsychotic

treatment? A meta-analysis of longitudinal MRI studies. *Neurosci Biobehav Rev* 37(8), 1680-1691.

Garcia-Bueno, B., Bioque, M., Mac-Dowell, K.S., Barcones, M.F., Martinez-Cengotitabengoa, M., Pina-Camacho, L., Rodriguez-Jimenez, R., Saiz, P.A., Castro, C., Lafuente, A., Santabarbara, J., Gonzalez-Pinto, A., Parellada, M., Rubio, G., Garcia-Portilla, M.P., Mico, J.A., Bernardo, M., Leza, J.C., 2014. Pro-/anti-inflammatory dysregulation in patients with first episode of psychosis: toward an integrative inflammatory hypothesis of schizophrenia. *Schizophr Bull* 40(2), 376-387.

Giedd, J.N., Jeffries, N.O., Blumenthal, J., Castellanos, F.X., Vaituzis, A.C., Fernandez, T., Hamburger, S.D., Liu, H., Nelson, J., Bedwell, J., Tran, L., Lenane, M., Nicolson, R., Rapoport, J.L., 1999. Childhood-onset schizophrenia: progressive brain changes during adolescence. *Biol Psychiatry* 46(7), 892-898.

Giuliani, N.R., Calhoun, V.D., Pearlson, G.D., Francis, A., Buchanan, R.W., 2005. Voxel-based morphometry versus region of interest: a comparison of two methods for analyzing gray matter differences in schizophrenia. *Schizophr Res* 74(2-3), 135-147.

Gogate, N., Giedd, J., Janson, K., Rapoport, J.L., 2001. Brain imaging in normal and abnormal brain development: new perspectives for child psychiatry. *Clin Neurosci Res* 1(4), 283-290.

Gogtay, N., Giedd, J.N., Lusk, L., Hayashi, K.M., Greenstein, D., Vaituzis, A.C., Nugent, T.F., 3rd, Herman, D.H., Clasen, L.S., Toga, A.W., Rapoport, J.L., Thompson, P.M., 2004a. Dynamic mapping of human cortical development during childhood through early adulthood. *Proc Natl Acad Sci U S A* 101(21), 8174-8179.

Gogtay, N., Sporn, A., Clasen, L.S., Nugent, T.F., 3rd, Greenstein, D., Nicolson, R., Giedd, J.N., Lenane, M., Gochman, P., Evans, A., Rapoport, J.L., 2004b. Comparison of progressive cortical gray matter loss in childhood-onset schizophrenia with that in childhood-onset atypical psychoses. *Arch Gen Psychiatry* 61(1), 17-22.

Greenstein, D., Lenroot, R., Clausen, L., Chavez, A., Vaituzis, A.C., Tran, L., Gogtay, N., Rapoport, J., 2011. Cerebellar development in childhood onset schizophrenia and non-psychotic siblings. *Psychiatry Res* 193(3), 131-137.

Greenstein, D., Lerch, J., Shaw, P., Clasen, L., Giedd, J., Gochman, P., Rapoport, J., Gogtay, N., 2006. Childhood onset schizophrenia: cortical brain abnormalities as young adults. *J Child Psychol Psychiatry* 47(10), 1003-1012.

Hafeman, D.M., Chang, K.D., Garrett, A.S., Sanders, E.M., Phillips, M.L., 2012. Effects of medication on neuroimaging findings in bipolar disorder: an updated review. *Bipolar disorders* 14(4), 375-410.

Haijma, S.V., Van Haren, N., Cahn, W., Koolschijn, P.C., Hulshoff Pol, H.E., Kahn, R.S., 2013. Brain volumes in schizophrenia: a meta-analysis in over 18 000 subjects. *Schizophr Bull* 39(5), 1129-1138.

Ho, B.C., Andreasen, N.C., Ziebell, S., Pierson, R., Magnotta, V., 2011. Long-term antipsychotic treatment and brain volumes: a longitudinal study of first-episode schizophrenia. *Arch Gen Psychiatry* 68(2), 128-137.

Hollis, C., 1995. Child and adolescent (juvenile onset) schizophrenia. A case control study of premorbid developmental impairments. *Br J Psychiatry* 166(4), 489-495.

Howes, O.D., Murray, R.M., 2014. Schizophrenia: an integrated sociodevelopmental-cognitive model. *Lancet* 383(9929), 1677-1687.

Jacobsen, L.K., Giedd, J.N., Castellanos, F.X., Vaituzis, A.C., Hamburger, S.D., Kumra, S., Lenane, M.C., Rapoport, J.L., 1998. Progressive reduction of temporal lobe structures in childhood-onset schizophrenia. *Am J Psychiatry* 155(5), 678-685.

- James, A.C., James, S., Smith, D.M., Javaloyes, A., 2004. Cerebellar, prefrontal cortex, and thalamic volumes over two time points in adolescent-onset schizophrenia. *Am J Psychiatry* 161(6), 1023-1029.
- James, A.C., Javaloyes, A., James, S., Smith, D.M., 2002. Evidence for non-progressive changes in adolescent-onset schizophrenia: follow-up magnetic resonance imaging study. *Br J Psychiatry* 180, 339-344.
- Janssen, J., Aleman-Gomez, Y., Reig, S., Schnack, H.G., Parellada, M., Graell, M., Moreno, C., Moreno, D., Mateos-Perez, J.M., Udias, J.M., Arango, C., Desco, M., 2012. Regional specificity of thalamic volume deficits in male adolescents with early-onset psychosis. *Br J Psychiatry* 200(1), 30-36.
- Janssen, J., Aleman-Gomez, Y., Schnack, H., Balaban, E., Pina-Camacho, L., Alfaro-Almagro, F., Castro-Fornieles, J., Otero, S., Baeza, I., Moreno, D., Bargallo, N., Parellada, M., Arango, C., Desco, M., 2014a. Cortical morphology of adolescents with bipolar disorder and with schizophrenia. *Schizophr Res*.
- Janssen, J., Aleman-Gomez, Y., Schnack, H., Balaban, E., Pina-Camacho, L., Alfaro-Almagro, F., Castro-Fornieles, J., Otero, S., Baeza, I., Moreno, D., Bargallo, N., Parellada, M., Arango, C., Desco, M., 2014b. Cortical morphology of adolescents with bipolar disorder and with schizophrenia. *Schizophr Res* 158(1-3), 91-99.
- Janssen, J., Reig, S., Parellada, M., Moreno, D., Graell, M., Fraguas, D., Zabala, A., Garcia Vazquez, V., Desco, M., Arango, C., 2008. Regional gray matter volume deficits in adolescents with first-episode psychosis. *Journal of the American Academy of Child and Adolescent Psychiatry* 47(11), 1311-1320.
- Johnson, S.L., Greenstein, D., Clasen, L., Miller, R., Lalonde, F., Rapoport, J., Gogtay, N., 2013a. Absence of anatomic corpus callosal abnormalities in childhood-onset schizophrenia patients and healthy siblings. *Psychiatry Res* 211(1), 11-16.
- Johnson, S.L., Wang, L., Alpert, K.I., Greenstein, D., Clasen, L., Lalonde, F., Miller, R., Rapoport, J., Gogtay, N., 2013b. Hippocampal shape abnormalities of patients with childhood-onset schizophrenia and their unaffected siblings. *J Am Acad Child Adolesc Psychiatry* 52(5), 527-536 e522.
- Keller, A., Castellanos, F.X., Vaituzis, A.C., Jeffries, N.O., Giedd, J.N., Rapoport, J.L., 2003a. Progressive loss of cerebellar volume in childhood-onset schizophrenia. *Am J Psychiatry* 160(1), 128-133.
- Keller, A., Jeffries, N.O., Blumenthal, J., Clasen, L.S., Liu, H., Giedd, J.N., Rapoport, J.L., 2003b. Corpus callosum development in childhood-onset schizophrenia. *Schizophr Res* 62(1-2), 105-114.
- Kumra, S., Oberstar, J.V., Sikich, L., Findling, R.L., McClellan, J.M., Vinogradov, S., Charles Schulz, S., 2008. Efficacy and tolerability of second-generation antipsychotics in children and adolescents with schizophrenia. *Schizophr Bull* 34(1), 60-71.
- Lenroot, R.K., Gogtay, N., Greenstein, D.K., Wells, E.M., Wallace, G.L., Clasen, L.S., Blumenthal, J.D., Lerch, J., Zijdenbos, A.P., Evans, A.C., Thompson, P.M., Giedd, J.N., 2007. Sexual dimorphism of brain developmental trajectories during childhood and adolescence. *Neuroimage* 36(4), 1065-1073.
- Lipsey, M., Wilson, D., 2000. *Practical Meta-analysis*. Sage Publications, Thousand Oaks, CA.
- Mattai, A., Hosanagar, A., Weisinger, B., Greenstein, D., Stidd, R., Clasen, L., Lalonde, F., Rapoport, J., Gogtay, N., 2011a. Hippocampal volume development in healthy siblings of childhood-onset schizophrenia patients. *Am J Psychiatry* 168(4), 427-435.

- Mattai, A.A., Weisinger, B., Greenstein, D., Stidd, R., Clasen, L., Miller, R., Tossell, J.W., Rapoport, J.L., Gogtay, N., 2011b. Normalization of cortical gray matter deficits in nonpsychotic siblings of patients with childhood-onset schizophrenia. *J Am Acad Child Adolesc Psychiatry* 50(7), 697-704.
- Mauney, S.A., Athanas, K.M., Pantazopoulos, H., Shaskan, N., Passeri, E., Berretta, S., Woo, T.U., 2013. Developmental pattern of perineuronal nets in the human prefrontal cortex and their deficit in schizophrenia. *Biol Psychiatry* 74(6), 427-435.
- Maynard, T.M., Sikich, L., Lieberman, J.A., LaMantia, A.S., 2001. Neural development, cell-cell signaling, and the "two-hit" hypothesis of schizophrenia. *Schizophr Bull* 27(3), 457-476.
- Moher, D., Liberati, A., Tetzlaff, J., Altman, D.G., 2009. Preferred reporting items for systematic reviews and meta-analyses: the PRISMA statement. *BMJ* 339, b2535.
- Moreno, D., Burdalo, M., Reig, S., Parellada, M., Zabala, A., Desco, M., Baca-Baldomero, E., Arango, C., 2005. Structural neuroimaging in adolescents with a first psychotic episode. *Journal of the American Academy of Child and Adolescent Psychiatry* 44(11), 1151-1157.
- Navari, S., Dazzan, P., 2009. Do antipsychotic drugs affect brain structure? A systematic and critical review of MRI findings. *Psychol Med* 39(11), 1763-1777.
- Nery, F.G., Chen, H.H., Hatch, J.P., Nicoletti, M.A., Brambilla, P., Sassi, R.B., Mallinger, A.G., Keshavan, M.S., Soares, J.C., 2009. Orbitofrontal cortex gray matter volumes in bipolar disorder patients: a region-of-interest MRI study. *Bipolar disorders* 11(2), 145-153.
- Nugent, T.F., 3rd, Herman, D.H., Ordonez, A., Greenstein, D., Hayashi, K.M., Lenane, M., Clasen, L., Jung, D., Toga, A.W., Giedd, J.N., Rapoport, J.L., Thompson, P.M., Gogtay, N., 2007. Dynamic mapping of hippocampal development in childhood onset schizophrenia. *Schizophr Res* 90(1-3), 62-70.
- Olabi, B., Ellison-Wright, I., Bullmore, E., Lawrie, S.M., 2012. Structural brain changes in First Episode Schizophrenia compared with Fronto-Temporal Lobar Degeneration: a meta-analysis. *BMC Psychiatry* 12, 104.
- Olabi, B., Ellison-Wright, I., McIntosh, A.M., Wood, S.J., Bullmore, E., Lawrie, S.M., 2011. Are there progressive brain changes in schizophrenia? A meta-analysis of structural magnetic resonance imaging studies. *Biol Psychiatry* 70(1), 88-96.
- Orwin, R.G., 1983. A fail-safe N for effect size in meta-analysis. *J Edu Stat* 8, 157-159.
- Rapoport, J.L., Giedd, J., Kumra, S., Jacobsen, L., Smith, A., Lee, P., Nelson, J., Hamburger, S., 1997. Childhood-onset schizophrenia. Progressive ventricular change during adolescence. *Arch Gen Psychiatry* 54(10), 897-903.
- Rapoport, J.L., Giedd, J.N., Blumenthal, J., Hamburger, S., Jeffries, N., Fernandez, T., Nicolson, R., Bedwell, J., Lenane, M., Zijdenbos, A., Paus, T., Evans, A., 1999. Progressive cortical change during adolescence in childhood-onset schizophrenia. A longitudinal magnetic resonance imaging study. *Arch Gen Psychiatry* 56(7), 649-654.
- Rapoport, J.L., Giedd, J.N., Gogtay, N., 2012. Neurodevelopmental model of schizophrenia: update 2012. *Mol Psychiatry* 17(12), 1228-1238.
- Rapoport, J.L., Gogtay, N., 2008. Brain neuroplasticity in healthy, hyperactive and psychotic children: insights from neuroimaging. *Neuropsychopharmacology* 33(1), 181-197.
- Raznahan, A., Greenstein, D., Lee, Y., Long, R., Clasen, L., Gochman, P., Addington, A., Giedd, J.N., Rapoport, J.L., Gogtay, N., 2011. Catechol-o-methyl transferase (COMT) val158met polymorphism and adolescent cortical development in patients with

childhood-onset schizophrenia, their non-psychotic siblings, and healthy controls. *Neuroimage* 57(4), 1517-1523.

Reig, S., Moreno, C., Moreno, D., Burdalo, M., Janssen, J., Parellada, M., Zabala, A., Desco, M., Arango, C., 2009a. Progression of brain volume changes in adolescent-onset psychosis. *Schizophr Bull* 35(1), 233-243.

Reig, S., Sanchez-Gonzalez, J., Arango, C., Castro, J., Gonzalez-Pinto, A., Ortuno, F., Crespo-Facorro, B., Bargallo, N., Desco, M., 2009b. Assessment of the increase in variability when combining volumetric data from different scanners. *Hum Brain Mapp* 30(2), 355-368.

Rimol, L.M., Hartberg, C.B., Nesvag, R., Fennema-Notestine, C., Hagler, D.J., Jr., Pung, C.J., Jennings, R.G., Haukvik, U.K., Lange, E., Nakstad, P.H., Melle, I., Andreassen, O.A., Dale, A.M., Agartz, I., 2010. Cortical thickness and subcortical volumes in schizophrenia and bipolar disorder. *Biol Psychiatry* 68(1), 41-50.

Rimol, L.M., Nesvag, R., Hagler, D.J., Jr., Bergmann, O., Fennema-Notestine, C., Hartberg, C.B., Haukvik, U.K., Lange, E., Pung, C.J., Server, A., Melle, I., Andreassen, O.A., Agartz, I., Dale, A.M., 2012. Cortical volume, surface area, and thickness in schizophrenia and bipolar disorder. *Biol Psychiatry* 71(6), 552-560.

Sporn, A.L., Greenstein, D.K., Gogtay, N., Jeffries, N.O., Lenane, M., Gochman, P., Clasen, L.S., Blumenthal, J., Giedd, J.N., Rapoport, J.L., 2003. Progressive brain volume loss during adolescence in childhood-onset schizophrenia. *Am J Psychiatry* 160(12), 2181-2189.

Strakowski, S.M., DelBello, M.P., Zimmerman, M.E., Getz, G.E., Mills, N.P., Ret, J., Shear, P., Adler, C.M., 2002. Ventricular and periventricular structural volumes in first-versus multiple-episode bipolar disorder. *Am J Psychiatry* 159(11), 1841-1847.

Thompson, P.M., Vidal, C., Giedd, J.N., Gochman, P., Blumenthal, J., Nicolson, R., Toga, A.W., Rapoport, J.L., 2001. Mapping adolescent brain change reveals dynamic wave of accelerated gray matter loss in very early-onset schizophrenia. *Proc Natl Acad Sci U S A* 98(20), 11650-11655.

van Os, J., Kenis, G., Rutten, B.P., 2010. The environment and schizophrenia. *Nature* 468(7321), 203-212.

Vita, A., De Peri, L., Deste, G., Sacchetti, E., 2012. Progressive loss of cortical gray matter in schizophrenia: a meta-analysis and meta-regression of longitudinal MRI studies. *Transl Psychiatry* 2, e190.

Weinberger, D.R., McClure, R.K., 2002. Neurotoxicity, neuroplasticity, and magnetic resonance imaging morphometry: what is happening in the schizophrenic brain? *Arch Gen Psychiatry* 59(6), 553-558.

Whitford, T.J., Rennie, C.J., Grieve, S.M., Clark, C.R., Gordon, E., Williams, L.M., 2007. Brain maturation in adolescence: concurrent changes in neuroanatomy and neurophysiology. *Hum Brain Mapp* 28(3), 228-237.

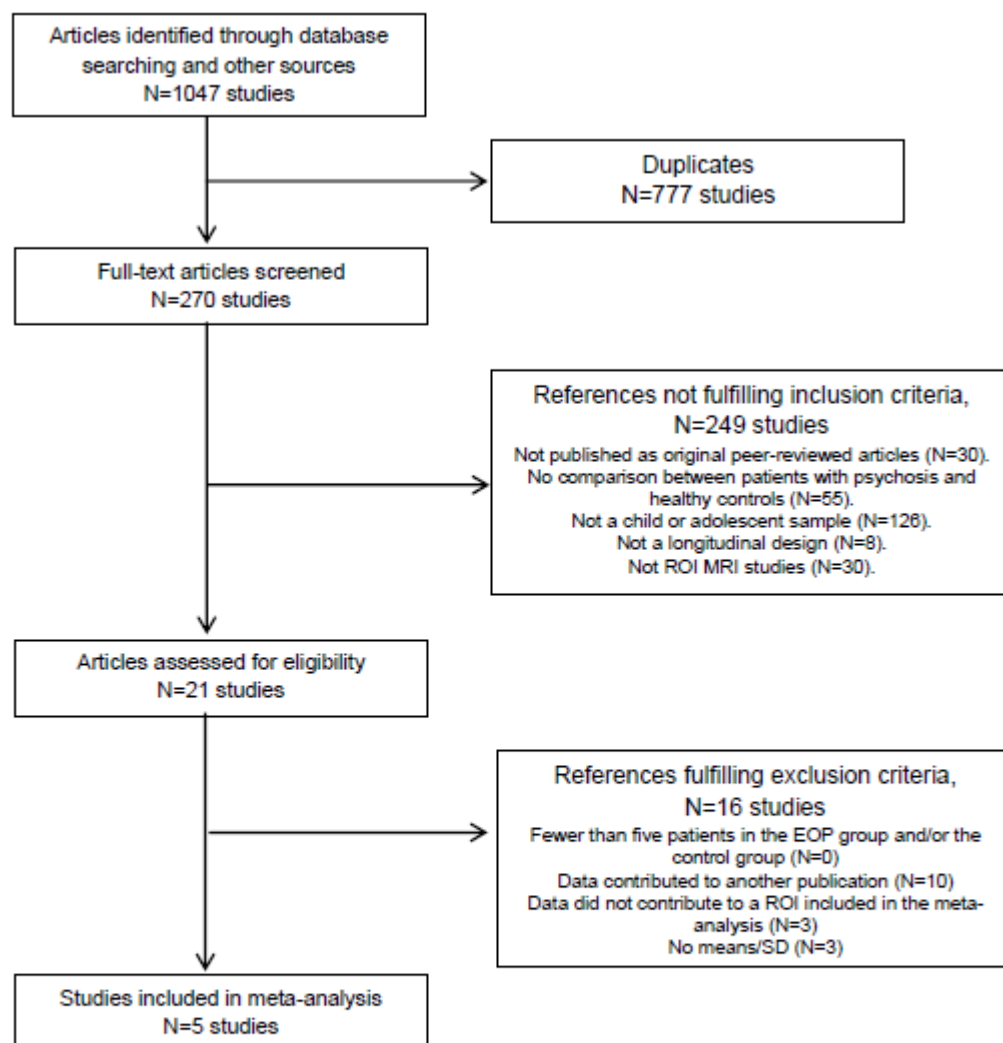

Figure 1. Flowchart of study selection (according to PRISMA flow diagram for literature search).
Abbreviations: EOP: early-onset psychosis. MRI: magnetic resonance imaging. ROI: region of interest.
SD: standard deviation.

Figure 2. Meta-analysis frontal GM, forest plot

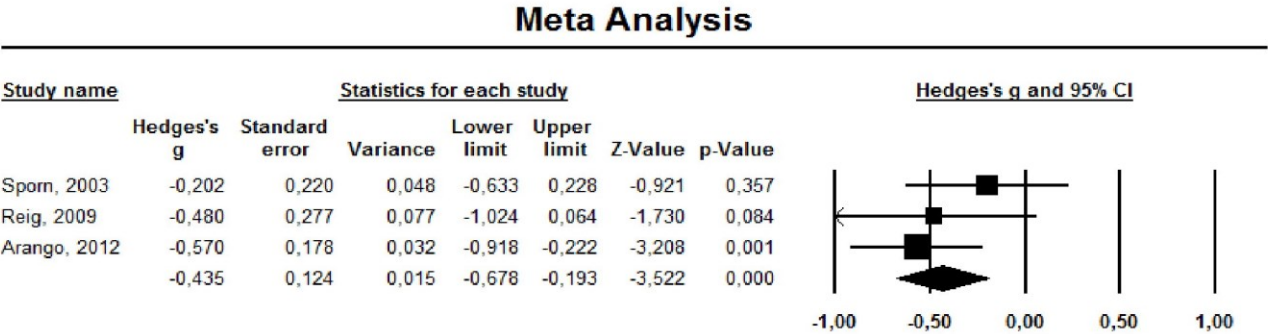

Table S1. Summary of longitudinal MRI studies in EOP		
Author, Year	Finally included in the meta-analysis	Reason for exclusion
(Arango et al., 2012)	Yes	NA
(Clark et al., 2010)	No	No contribution to finally included ROIs
(Fraguas et al., 2012)	No	Duplicated data
(Frazier et al., 1996)	No	Duplicated data
(Giedd et al., 1999)	No	Duplicated data
(Gogtay et al., 2004)	Yes	NA
(Greenstein et al., 2011)	No	No contribution to finally included ROIs
(Jacobsen et al., 1998)	No	No means/SD
(James et al., 2002)	No	No means/SD
(James et al., 2004)	Yes	NA
(Johnson et al., 2013a)	No	No contribution to finally included ROIs
(Johnson et al., 2013b)	No	No means/SD
(Keller et al., 2003a)	No	Duplicated data
(Keller et al., 2003b)	No	Duplicated data
(Mattai et al., 2011)	No	Duplicated data
(Nugent et al., 2007)	No	Duplicated data
(Parellada et al., 2011)	No	Duplicated data
(Rapoport et al., 1997)	No	Duplicated data
(Rapoport et al., 1999)	No	Duplicated data
(Reig et al., 2009)	Yes	NA
(Sporn et al., 2003)	Yes	NA
Abbreviations: Duplicated data: The data overlapped with those of another publication assessing the same ROIs, in which case the publication with the largest group size was selected. EOP: Early-onset psychosis. MRI: Magnetic resonance imaging. NA: Not applicable. No contribution to finally included ROIs: data did not contribute to an ROI included in the meta-analyses (meta-analyses were conducted when at least 3 independent studies reported the volume of the specific ROI). No means/SD: Means and standard deviations of the baseline and follow-up volumes of the included ROIs were not reported. ROIs: Regions of interest.		

REFERENCES (Table S1):

- Arango, C., Rapado-Castro, M., Reig, S., Castro-Fornieles, J., Gonzalez-Pinto, A., Otero, S., Baeza, I., Moreno, C., Graell, M., Janssen, J., Parellada, M., Moreno, D., Bargallo, N., Desco, M., 2012. Progressive brain changes in children and adolescents with first-episode psychosis. *Arch Gen Psychiatry* 69(1), 16-26.
- Clark, G.M., Mackay, C.E., Davidson, M.E., Iversen, S.D., Collinson, S.L., James, A.C., Roberts, N., Crow, T.J., 2010. Paracingulate sulcus asymmetry; sex difference, correlation with semantic fluency and change over time in adolescent onset psychosis. *Psychiatry Res* 184(1), 10-15.
- Fraguas, D., Gonzalez-Pinto, A., Mico, J.A., Reig, S., Parellada, M., Martinez-Cengotitabengoa, M., Castro-Fornieles, J., Rapado-Castro, M., Baeza, I., Janssen, J., Desco, M., Leza, J.C., Arango, C., 2012. Decreased glutathione levels predict loss of brain volume in children and adolescents with first-episode psychosis in a two-year longitudinal study. *Schizophr Res* 137(1-3), 58-65.
- Frazier, J.A., Giedd, J.N., Kaysen, D., Albus, K., Hamburger, S., Alaghband-Rad, J., Lenane, M.C., McKenna, K., Breier, A., Rapoport, J.L., 1996. Childhood-onset schizophrenia: brain MRI rescan after 2 years of clozapine maintenance treatment. *Am J Psychiatry* 153(4), 564-566.
- Giedd, J.N., Jeffries, N.O., Blumenthal, J., Castellanos, F.X., Vaituzis, A.C., Fernandez, T., Hamburger, S.D., Liu, H., Nelson, J., Bedwell, J., Tran, L., Lenane, M., Nicolson, R., Rapoport, J.L., 1999. Childhood-onset schizophrenia: progressive brain changes during adolescence. *Biol Psychiatry* 46(7), 892-898.
- Gogtay, N., Sporn, A., Clasen, L.S., Nugent, T.F., 3rd, Greenstein, D., Nicolson, R., Giedd, J.N., Lenane, M., Gochman, P., Evans, A., Rapoport, J.L., 2004. Comparison of progressive cortical gray matter loss in childhood-onset schizophrenia with that in childhood-onset atypical psychoses. *Arch Gen Psychiatry* 61(1), 17-22.
- Greenstein, D., Lenroot, R., Clausen, L., Chavez, A., Vaituzis, A.C., Tran, L., Gogtay, N., Rapoport, J., 2011. Cerebellar development in childhood onset schizophrenia and non-psychotic siblings. *Psychiatry Res* 193(3), 131-137.
- Jacobsen, L.K., Giedd, J.N., Castellanos, F.X., Vaituzis, A.C., Hamburger, S.D., Kumra, S., Lenane, M.C., Rapoport, J.L., 1998. Progressive reduction of temporal lobe structures in childhood-onset schizophrenia. *Am J Psychiatry* 155(5), 678-685.
- James, A.C., James, S., Smith, D.M., Javaloyes, A., 2004. Cerebellar, prefrontal cortex, and thalamic volumes over two time points in adolescent-onset schizophrenia. *Am J Psychiatry* 161(6), 1023-1029.
- James, A.C., Javaloyes, A., James, S., Smith, D.M., 2002. Evidence for non-progressive changes in adolescent-onset schizophrenia: follow-up magnetic resonance imaging study. *Br J Psychiatry* 180, 339-344.
- Johnson, S.L., Greenstein, D., Clasen, L., Miller, R., Lalonde, F., Rapoport, J., Gogtay, N., 2013a. Absence of anatomic corpus callosal abnormalities in childhood-onset schizophrenia patients and healthy siblings. *Psychiatry Res* 211(1), 11-16.
- Johnson, S.L., Wang, L., Alpert, K.I., Greenstein, D., Clasen, L., Lalonde, F., Miller, R., Rapoport, J., Gogtay, N., 2013b. Hippocampal shape abnormalities of patients with childhood-onset schizophrenia and their unaffected siblings. *J Am Acad Child Adolesc Psychiatry* 52(5), 527-536 e522.
- Keller, A., Castellanos, F.X., Vaituzis, A.C., Jeffries, N.O., Giedd, J.N., Rapoport, J.L., 2003a. Progressive loss of cerebellar volume in childhood-onset schizophrenia. *Am J Psychiatry* 160(1), 128-133.
- Keller, A., Jeffries, N.O., Blumenthal, J., Clasen, L.S., Liu, H., Giedd, J.N., Rapoport, J.L., 2003b. Corpus callosum development in childhood-onset schizophrenia. *Schizophr Res* 62(1-2), 105-114.

- Mattai, A., Hosanagar, A., Weisinger, B., Greenstein, D., Stidd, R., Clasen, L., Lalonde, F., Rapoport, J., Gogtay, N., 2011. Hippocampal volume development in healthy siblings of childhood-onset schizophrenia patients. *Am J Psychiatry* 168(4), 427-435.
- Nugent, T.F., 3rd, Herman, D.H., Ordonez, A., Greenstein, D., Hayashi, K.M., Lenane, M., Clasen, L., Jung, D., Toga, A.W., Giedd, J.N., Rapoport, J.L., Thompson, P.M., Gogtay, N., 2007. Dynamic mapping of hippocampal development in childhood onset schizophrenia. *Schizophr Res* 90(1-3), 62-70.
- Parellada, M., Boada, L., Fraguas, D., Reig, S., Castro-Fornieles, J., Moreno, D., Gonzalez-Pinto, A., Otero, S., Rapado-Castro, M., Graell, M., Baeza, I., Arango, C., 2011. Trait and state attributes of insight in first episodes of early-onset schizophrenia and other psychoses: a 2-year longitudinal study. *Schizophr Bull* 37(1), 38-51.
- Rapoport, J.L., Giedd, J., Kumra, S., Jacobsen, L., Smith, A., Lee, P., Nelson, J., Hamburger, S., 1997. Childhood-onset schizophrenia. Progressive ventricular change during adolescence. *Arch Gen Psychiatry* 54(10), 897-903.
- Rapoport, J.L., Giedd, J.N., Blumenthal, J., Hamburger, S., Jeffries, N., Fernandez, T., Nicolson, R., Bedwell, J., Lenane, M., Zijdenbos, A., Paus, T., Evans, A., 1999. Progressive cortical change during adolescence in childhood-onset schizophrenia. A longitudinal magnetic resonance imaging study. *Arch Gen Psychiatry* 56(7), 649-654.
- Reig, S., Moreno, C., Moreno, D., Burdalo, M., Janssen, J., Parellada, M., Zabala, A., Desco, M., Arango, C., 2009. Progression of brain volume changes in adolescent-onset psychosis. *Schizophr Bull* 35(1), 233-243.
- Sporn, A.L., Greenstein, D.K., Gogtay, N., Jeffries, N.O., Lenane, M., Gochman, P., Clasen, L.S., Blumenthal, J., Giedd, J.N., Rapoport, J.L., 2003. Progressive brain volume loss during adolescence in childhood-onset schizophrenia. *Am J Psychiatry* 160(12), 2181-2189.

Table S2. Data abstraction for brain volume by ROI

Brain región (ROI)	Author, Year	Mean diff. Pt	SD diff. Pt	Mean diff. C	SD diff. C	Mean rel. Ch. % Pt	SD rel. Ch. Pt	Mean rel. Ch. % C	SD rel. Ch. C	Mean adj. rel. Ch. Pt	SD adj. rel. Ch. Pt	Mean adj. rel. Ch. C	SD adj. rel. Ch. C
TBV	Sporn, 2003	-27.3	26.51	-10.3	27.23	-2.51	8.03	-0.92	8.14	-0.74	4.36	-0.27	4.41
	James, 2004	18.4	40.12	3.37	17.17	1.38	5.04	0.26	4.75	0.65	3.47	0.12	3.27
	Gogtay, 2004 (Psych NOS)	-4.12	41.27	-5.15	20.45	-0.39	1.27	-0.45	6.03	-0.15	0.79	-0.17	3.74
TGV	Sporn, 2003	-35.9	17.79	-16.2	16.29	-5.17	13.63	-2.25	6.07	-1.52	7.39	-0.66	3.29
	Gogtay, 2004 (Psych NOS)	-3.91	25.22	-11.45	14.24	-0.57	1.50	-1.53	5.21	-0.22	0.93	-0.59	3.23
	Reig, 2009	-12.62	24.57	-12.87	16.36	-1.53	4.39	-1.52	5.63	-0.76	3.09	-0.75	3.96
	Arango, 2012	-32.78	14.25	-14.5	12.4	-3.89	11.29	-1.70	4.24	-1.83	7.74	-0.80	2.91
Frontal GM volume	Sporn, 2003	-13.6	5.87	-8.5	4.84	-6.38	9.32	-3.81	3.24	-1.88	5.05	-1.12	1.76
	Reig, 2009	-4.6	3.77	-1.64	2.42	-2.87	3.63	-1.01	1.90	-1.42	2.55	-0.50	1.33
	Arango, 2012	-6.55	2.89	-1.5	2.53	-4.12	5.19	-0.92	1.98	-1.93	3.56	-0.43	1.35
Parietal	Sporn, 2003	-7.4	3.01	-5.4	2.97	-6.55	6.96	-4.50	2.71	-1.93	3.78	-1.32	1.47

GM volume	Reig, 2009	-3.24	2.98	-3.52	2.49	-2.55	2.87	-2.68	2.17	-1.26	2.02	-1.33	1.53
	Arango, 2012	-8.04	2.76	-4.5	2.47	-6.13	7.02	-3.40	2.15	-2.88	4.81	-1.60	1.47
Temporal GM volume	Sporn, 2003	-5.10	4.79	-0.9	3.94	-2.83	3.80	-0.49	2.90	-0.83	2.06	-0.14	1.57
	Reig, 2009	-0.85	3.12	-3.21	2.38	-0.54	0.68	-1.99	1.88	-0.27	0.48	-0.99	1.32
	Arango, 2012	-6.80	3.27	-4.3	2.45	-4.12	5.29	-2.63	1.91	-1.93	3.63	-1.23	1.31
Occipital GM volume	Gogtay, 2004 (Psych NOS)	1.27	3.01	1.58	2.05	2.12	1.64	2.31	2.48	0.82	1.02	0.89	1.54
	Gogtay, 2004 (COS)	-2.54	3.36	1.58	2.05	-3.95	3.17	2.31	2.48	-1.57	2.00	0.89	1.57
	Reig, 2009	-5.16	3.62	-0.18	2.7	-5.52	5.34	-0.19	2.78	-2.73	3.76	-0.09	1.96
Abbreviations: adj. rel. Ch.: adjusted relative change (annualized rates of loss of brain volume). C: control. COS: childhood-onset schizophrenia. diff.: difference. GM: gray matter. Psych NOS: psychosis not otherwise specified. Pt: patients. Rel. Ch.: relative change (volume at follow-up – volume at baseline) / volume at baseline). ROI: region of interest. SD: standard deviation. TBV: total brain volume. TGV: total GM volume.													

Table S3. Summary of the meta-regressions

Table S3. Summary of the meta-regressions						
Brain region (ROI)	Moderator	Beta			Q	p
		Mean	95% CI			
TBV	Mean age of patients at initial MRI (years)	0.03	-0.228	0.289	0.053	0.818
	Males (%)	0	-0.027	0.027	0	0.987
	Duration of illness	-0.049	-0.263	0.165	0.202	0.653
	SCZ (%)	0	-0.007	0.006	0.013	0.910
TGV	Mean age of patients at initial MRI (years)	-0.107	-0.393	0.179	0.537	0.464
	Males (%)	0.008	-0.008	0.024	0.936	0.333
	Duration of illness	0.023	-0.071	0.478	0.229	0.633
	SCZ (%)	-0.002	-0.009	0.004	0.440	0.570
Frontal GM	Mean age of patients at initial MRI (years)	-0.428	-1.417	0.561	0.720	0.396
	Males (%)	0.012	-0.014	0.038	0.781	0.377
	Duration of illness	0.079	-0.042	0.199	1.650	0.199

	SCZ (%)	0.006	-0.003	0.014	1.622	0.203
Parietal GM	Mean age of patients at initial MRI (years)	0.328	-0.653	1.309	0.429	0.513
	Males (%)	0.015	-0.011	0.041	1.329	0.249
	Duration of illness	0.009	0.111	0.129	0.020	0.887
	SCZ (%)	0	-0.008	0.009	0.009	0.924
Temporal GM	Mean age of patients at initial MRI (years)	1.425	0.427	2.423	7.829	0.005
	Males (%)	0.030	-0.048	0.107	0.559	0.455
	Duration of illness	-0.126	-0.484	0.231	0.478	0.489
	SCZ (%)	-0.010	-0.034	0.015	0.561	0.454
Occipital GM	Mean age of patients at initial MRI (years)	-0.237	-0.553	0.078	2.170	0.141
	Males (%)	0.017	-0.025	0.058	0.617	0.432
	Duration of illness	0.131	-0.017	0.279	3.027	0.082
	SCZ (%)	-0.013	-0.021	-0.005	10.804	0.001
Abbreviations: CI: confidence interval. GM: gray matter volume. MRI: magnetic resonance imaging. ROI: region of interest. SCZ: schizophrenia. TBV: total brain volume. TGV: total gray matter volume.						