



King's Research Portal

DOI:

[10.1016/j.neurobiolaging.2016.06.019](https://doi.org/10.1016/j.neurobiolaging.2016.06.019)

Document Version

Peer reviewed version

[Link to publication record in King's Research Portal](#)

Citation for published version (APA):

Scotter, E. L., Smyth, L., Bailey, J. W. T., Wong, C. H., de Majo, M., Vance, C. A., Synek, B. J., Turner, C., Pereira, J., Charleston, A., Waldvogel, H. J., Curtis, M. A., Dragunow, M., Shaw, C. E., Smith, B. N., & Faull, R. L. M. (2016). C9ORF72 and UBQLN2 are genetic causes of ALS in New Zealand: A genetic and pathological study using banked human brain tissue. *Neurobiology of Aging*.
<https://doi.org/10.1016/j.neurobiolaging.2016.06.019>

Citing this paper

Please note that where the full-text provided on King's Research Portal is the Author Accepted Manuscript or Post-Print version this may differ from the final Published version. If citing, it is advised that you check and use the publisher's definitive version for pagination, volume/issue, and date of publication details. And where the final published version is provided on the Research Portal, if citing you are again advised to check the publisher's website for any subsequent corrections.

General rights

Copyright and moral rights for the publications made accessible in the Research Portal are retained by the authors and/or other copyright owners and it is a condition of accessing publications that users recognize and abide by the legal requirements associated with these rights.

- Users may download and print one copy of any publication from the Research Portal for the purpose of private study or research.
- You may not further distribute the material or use it for any profit-making activity or commercial gain
- You may freely distribute the URL identifying the publication in the Research Portal

Take down policy

If you believe that this document breaches copyright please contact librarypure@kcl.ac.uk providing details, and we will remove access to the work immediately and investigate your claim.

Accepted Manuscript

C9ORF72 and *UBQLN2* are genetic causes of ALS in New Zealand: A genetic and pathological study using banked human brain tissue

E.L. Scotter, L. Smyth, J.W.T. Bailey, C.H. Wong, M. de Majo, C.A. Vance, B.J. Synek, C. Turner, J. Pereira, A. Charleston, H.J. Waldvogel, M.A. Curtis, M. Dragunow, C.E. Shaw, B.N. Smith, R.L.M. Faull

PII: S0197-4580(16)30119-1

DOI: [10.1016/j.neurobiolaging.2016.06.019](https://doi.org/10.1016/j.neurobiolaging.2016.06.019)

Reference: NBA 9645

To appear in: *Neurobiology of Aging*

Received Date: 9 April 2016

Revised Date: 7 June 2016

Accepted Date: 25 June 2016

Please cite this article as: Scotter, E., Smyth, L., Bailey, J., Wong, C., de Majo, M., Vance, C., Synek, B., Turner, C., Pereira, J., Charleston, A., Waldvogel, H., Curtis, M., Dragunow, M., Shaw, C., Smith, B., Faull, R., *C9ORF72* and *UBQLN2* are genetic causes of ALS in New Zealand: A genetic and pathological study using banked human brain tissue, *Neurobiology of Aging* (2016), doi: 10.1016/j.neurobiolaging.2016.06.019.

This is a PDF file of an unedited manuscript that has been accepted for publication. As a service to our customers we are providing this early version of the manuscript. The manuscript will undergo copyediting, typesetting, and review of the resulting proof before it is published in its final form. Please note that during the production process errors may be discovered which could affect the content, and all legal disclaimers that apply to the journal pertain.



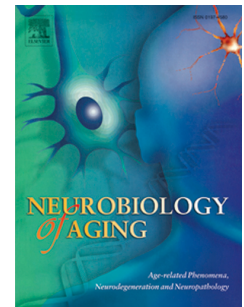

***C9ORF72* and *UBQLN2* are genetic causes of ALS in New Zealand: A genetic and pathological study using banked human brain tissue**

EL Scotter^{1,2}, L Smyth^{1,2}, JWT Bailey³, CH Wong³, M de Majo³, CA Vance³, BJ Synek⁴, C Turner⁴, J Pereira^{1,5}, A Charleston⁵, HJ Waldvogel^{1,6}, MA Curtis^{1,6}, M Dragunow^{1,2}, CE Shaw³, BN Smith³, RLM Faull^{1,6}

¹Centre for Brain Research, University of Auckland, NZ; ²Department of Pharmacology, University of Auckland, NZ; ³Institute of Psychiatry, Psychology and Neuroscience, King's College London, UK; ⁴Department of Anatomical Pathology, LabPlus, Auckland City Hospital Auckland, NZ; ⁵Department of Neurology, Auckland City Hospital, NZ; ⁶Department of Anatomy and Medical Imaging, University of Auckland, NZ.

Corresponding author: EL Scotter, emma.scotter@auckland.ac.nz

Running title: ALS in New Zealand

Abstract

Amyotrophic lateral sclerosis (ALS) is a devastating neurodegenerative disease which causes progressive and eventually fatal loss of motor function. Here we describe genetic and pathological characterisation of brain tissue banked from 19 ALS patients over nearly 20 years at the Department of Anatomy and the Centre for Brain Research, University of Auckland, New Zealand. We screened for mutations in *SOD1*, *TARDBP*, *FUS*, and *C9ORF72* genes, and for neuropathology caused by phosphorylated TDP-43, dipeptide repeats and ubiquilin. We identified two cases with *C9ORF72* repeat expansions. Both harboured phosphorylated TDP-43 and dipeptide repeat inclusions. We show that dipeptide repeat inclusions can incorporate or occur independently of ubiquilin. We also identified one case with a *UBQLN2* mutation, which showed phosphorylated TDP-43 and characteristic ubiquilin protein inclusions. This is the first study of ALS genetics in New Zealand, adding New Zealand to the growing list of countries in which *C9ORF72* repeat expansion and *UBQLN2* mutations are detected in ALS cases.

Keywords: Motor neurone disease, amyotrophic lateral sclerosis, TARDBP, brain bank, C9ORF72, ubiquilin

1. Introduction

The Neurological Foundation of New Zealand Human Brain Bank at the Centre for Brain Research, University of Auckland, was established in 1994 to collect brain and associated tissue from donors with neurological diseases including amyotrophic lateral sclerosis (ALS). With a growing number of genetic causes of ALS identified by researchers internationally we sought to examine the genetics and neuropathology of our ALS brain bank cases as a subset of ALS patients in New Zealand.

The genetic basis for approximately 18% of ALS cases is accounted for, with the GGGGCC expansion mutation in intron 1 of *C9ORF72* alone comprising ~10% of all ALS. Exonic mutations in *SOD1*, *FUS* and *TARDBP*, along with rarer ALS genes (*UBQLN2*, *OPTN*, *TBK1*, *SQSTM1* etc.) found predominantly in FALS cases, comprise the remaining cases (Renton, et al., 2014). Despite the diverse genetic and environmental factors, ~97% of all ALS cases show a common neuropathology characterised by the deposition of phosphorylated TDP-43 aggregates (Neumann, et al., 2006). The presence of additional protein aggregates can indicate specific genetic causes of ALS. For example, in addition to TDP-43 pathology, *C9ORF72* mutations also cause dipeptide repeat (DPR) protein aggregates in the cerebellum and hippocampus (Ash, et al., 2013, Mori, et al., 2013). Conversely, *FUS* and *SOD1* mutant cases do not show TDP-43 proteinopathy, but rather deposition of the mutant proteins themselves (Mackenzie, et al., 2007, Vance, et al., 2009). Neuropathological analyses can therefore be used in conjunction with genetics to fully characterise ALS cases.

Here we examine genetic and pathological features of ALS in New Zealand using banked brain tissue. We identify *C9ORF72* and *UBQLN2* as genetic causes of ALS in New Zealand and confirm that cases with these mutations display characteristic neuropathological lesions. These findings will allow us to best utilise and share our existing bequests as well as establishing a platform for larger genetic and neuropathological studies of ALS in New Zealand.

2. Materials and Methods

2.1 Subjects, ethics and human tissue banking

Brain tissue was collected from 4 controls and 19 ALS cases through the Neurological Foundation of NZ Human Brain Bank from 1995-2013. Clinical and neuropathological diagnoses were performed by consultant neurologists and neuropathologists at Auckland City or Middlemore Hospitals, Auckland,

NZ. Informed written consent was obtained from all donors and next of kin. Ethical approval was granted by the University of Auckland Human Participants Ethics Committee.

2.2 DNA extraction from fixed and fresh brain tissue

One hundred mg fixed-frozen tissue and/or 300 mg fresh-frozen tissue from lateral cerebellum and/or rostral superior frontal gyrus was used. DNA was extracted from fresh tissue (n=10 cases) using standard phenol-chloroform-isoamyl alcohol extraction and DNA clean-up performed using Microclean (Microzone). DNA was extracted from fixed-frozen tissue (n=17 cases) using the QiaAmp FFPE Tissue Kit (Qiagen).

2.3 Sanger sequencing and repeat-primed PCR

All coding exons and flanking sequence of *SOD1* (Refseq NM_00454), exon 6 of *TARDBP* (Refseq NM_007375), and exons 6, 14 and 15 of *FUS* (Refseq NM_001170937) were amplified using standard PCR and directly sequenced with Big-Dye Terminator v1.1 on an ABI3130 DNA analyser (Applied Biosystems). Samples were screened for the *C9ORF72* GGGGCC repeat expansion mutation using repeat-primed PCR (DeJesus-Hernandez, et al., 2011) and fragment analysis conducted on an ABI3130 DNA analyser and peaks visualized using Genemapper 4.0.

2.4 Neuropathology

Fifty micron free-floating sections were taken from fixed-frozen sensory-motor cortex blocks or hippocampus blocks and immunohistochemistry performed using antibodies listed in Supplementary material (Waldvogel, et al., 2008, Waldvogel, et al., 2006). Wide-field images were acquired using a Nikon Eclipse Ni microscope (20x magnification, 0.13 NA) and confocal images sourced using a Zeiss LSM 710 inverted confocal microscope (63x magnification, 1.4 NA, Z-step 0.34 μ m) with ZEN 2012 software (Carl Zeiss). Maximum intensity Z-projections and orthogonal projections were generated using ImageJ software (<http://imagej.nih.gov/ij/>).

3. Results

3.1 Demographics of ALS in New Zealand

	Controls (n=4)	ALS cases		
		All cases (n=19)	<i>C9ORF72</i> - negative (n=17)	<i>C9ORF72</i> - positive (n=2)
Male: female (n)	50% (2):50% (2)	47% (9): 53% (10)	53% (9): 47% (8)	0%:100% (2)
Family history of ALS (n)	-	26% (5)	18% (3)	100% (2)
Mean age at onset (years \pm SD, range)	-	58.3 \pm 14.9, 32-87	59.3 \pm 15.9, 32-87	49.5 \pm 3.5, 47-52
Mean age at death (years \pm SD, range)	64.3 \pm 2.9, 60-67	61.7 \pm 13.5, 41-88	62.8 \pm 14.3, 41-88	53.0 \pm 0, 53-53
Mean post mortem delay (hours \pm SD, range)	19.1 \pm 6.9, 9-23.5		20.8 \pm 17.1, 3-69*	

*Excluding MN2 for which this information was unavailable.

A detailed clinical description of cases harbouring mutations can be found in Supplementary Material.

3.2 Genetic analysis of banked ALS cases

One of our cases had tested positive for *UBQLN2* p.T487I mutation in life (patient IV:18 in (Williams, et al., 2012)). Another case tested negative for *C9ORF72*, *SOD1*, *TARDBP* and *FUS* during life. All other cases were screened for these genes using DNA extracted from brain. Fresh-frozen brain DNA, available for 10 cases, gave a high rate of sequencing success. Fixed-frozen brain DNA gave only ~50% viable sequence. We identified one fALS patient (MN18) with *C9ORF72* repeat expansion (Fig. 1A), however DNA was not available from other affected family members to test segregation.

3.3 Neuropathology of banked ALS cases

We next conducted immunohistochemistry on all 19 cases. All showed classical phosphorylated TDP-43 deposits in the motor cortex (Fig. 1B), thus ruling out *SOD1* and *FUS* gene mutations (Mackenzie, et al., 2007, Vance, et al., 2009). No phosphorylated TDP-43 inclusions were seen in controls, nor when phospho-TDP-43 primary antibody was omitted. We also screened using an antibody to the poly-glycine-proline DPR (Ash, et al., 2013). The *C9ORF72*-positive case (MN18) showed hallmark deposition of DPR aggregates in the dentate gyrus and cornu ammonis (CA) regions of the hippocampus (Fig. 1C a-d). A second fALS case (MN2) also showed DPRs. For this case, *C9ORF72* repeat-primed PCR of fixed-frozen brain DNA had been unsuccessful, however follow-up with the

patient's family revealed an affected offspring had tested positive. No DPR staining was seen in control hippocampus, any *C9ORF72*-negative ALS cases, nor when primary antibody was omitted. Finally, by screening using an antibody to ubiquitin 2 we confirmed that the case with *UBQLN2* p.T487I mutation (MN17) showed deposition of ubiquitin in the hippocampus, particularly in the parahippocampal region and molecular layer of the dentate gyrus but not in the granular layer (Fig. 1D a-d). In cases with *C9ORF72* mutation, ubiquitin-positive inclusions were observed in the CA regions and in both the granular and molecular layers (Fig. 1D e-h). Using double-label confocal microscopy we found that DPRs in the granular layer could be found alone, or decorating a core of ubiquitin (Fig. 1E). No ubiquitin staining was seen when primary antibody was omitted.

4. Discussion

This study is the first to explore the genetics and neuropathology of ALS in New Zealand. With a total population of only 4.5 million, and an estimated current cohort of 300 people living with ALS, ALS research in New Zealand to date has been on a small scale. However after 20 years of banking brain tissue, and with growing national and international support for ALS research, the time was ripe for characterisation of our bank as a foundation for growth of a New Zealand ALS research programme.

Using combined genetic and neuropathological screening we identified two *C9ORF72* mutation carriers and a *UBQLN2* p.T487I carrier. The *C9ORF72*-positive cases showed abundant deposition of DPRs in the hippocampus. Although TDP-43 proteinopathy correlates better with regional neurodegeneration (Mackenzie, et al., 2013), DPRs are pathognomonic for *C9ORF72*-linked disease thus staining for DPRs can augment genetic screening. Before the discovery of DPRs it was found that *C9ORF72*-positive cases could also be distinguished by the presence of p62 and ubiquitin protein pathology in the hippocampus and cerebellum (Al-Sarraj, et al., 2011, Brettschneider, et al., 2012). Although TDP-43 inclusions can be ubiquitin-modified (Deng, et al., 2011) they are rare in hippocampus before late stage (Brettschneider, et al., 2013) therefore hippocampal ubiquitin pathology is considered a surrogate for DPRs (Brettschneider, et al., 2012, Mann, et al., 2013). We showed using double-label immunofluorescence that polyGP DPRs are ubiquitin-modified in the dentate granular layer, while ubiquitin inclusions in the molecular layer were DPR-negative. Ubiquitin inclusions have also been seen in the hippocampus and spinal cord in ALS caused by

UBQLN2 gene mutation (Deng, et al., 2011, Williams, et al., 2012), and indeed we detected hippocampal ubiquilin inclusions in case MN17 with *UBQLN2* p.T487I mutation.

While this study was essential for characterising our banked tissue for future use, we screened only a small number of patients who may not necessarily be representative of the wider New Zealand ALS cohort. For instance, 5 of our 19 cases (26%) had a family history of ALS while most studies report that 5-10% of ALS is familial. Their over-representation in our brain bank may suggest that familial ALS patients are more highly motivated to bequeath tissue for research. For this reason, the inclusion in our cohort of a case with a rare *UBQLN2* mutation should not be over interpreted. The frequency of *C9ORF72* mutation in our cohort, 2 of 5 familial cases (40%), agrees with the expected frequency of 37.6% for European populations (Majounie, et al., 2012).

This study profiles ALS genetics and pathology in a small New Zealand cohort. Moving forward, we seek to press for inclusion of New Zealand ALS patients in international cohort studies and clinical trials.

Acknowledgements

This publication is dedicated to the patients and families who contribute to our research. The work was supported by Sir Thomas and Lady Duncan Trust, Coker Family Trust, the Hugh Green Foundation, and the Health Research Council of NZ. Genetic analysis was supported by the Noreen Murray Foundation, UK. ELS is funded by an Aotearoa Foundation Fellowship. BNS is funded by a Fellowship from the Medical Research Foundation, UK. We thank Sue-Ling Kim, Marika Eszes, and Dr. Claire Troakes for technical advice, and the Neurological Foundation of NZ for their ongoing financial support of the Brain Bank.

Figure legend

Figure 1. Phosphorylated TDP-43, *C9ORF72* dipeptide repeat, and ubiquilin pathology in New Zealand ALS patients.

(A) Repeat-primed PCR showed *C9ORF72* repeat expansion in MN18. (B) Phospho-TDP-43 inclusions were seen in the motor cortex of all ALS patients. p-TDP-43 neuronal cytoplasmic inclusions (NCI) (a, arrow), threads (b) skeins (c) and dystrophic neurites (DN, d). Scale bars 20 μ m. (C) Poly-GP DPRs were seen in MN2 and MN18 hippocampus. Both cases showed abundant NCI in

pyramidal cells of CA1-4 (a) and granule cells of the dentate gyrus (DG) (c). Pyramidal cells with diffuse staining with or without concomitant NCI (b), dipeptide-containing DN (d), and dot-like intranuclear inclusions (a, arrow) were seen occasionally. Scale bars 20 μ m. (D) Ubiquilin inclusions were seen in the hippocampus of three ALS patients. MN17, harbouring a *UBQLN2* p.T487I mutation, showed abundant neuritic inclusions in the molecular layer of the DG (a, enlarged in b). Parahippocampal gyrus (c, enlarged in d) had the highest load of neuritic inclusions and occasional pyramidal NCI (d, arrow head). The granular layer of the DG, devoid of inclusions in MN17, showed abundant NCI in *C9ORF72* repeat expansion cases MN2 and MN18 (e left, enlarged in g). In these cases the CA regions and the molecular layer of the DG showed diffuse and aggregated neuritic ubiquilin and DN (e right, enlarged in f). Occasional pyramidal NCI were seen in the CA regions (arrow head). Scale bars 20 μ m (b,d,f-h,) or 50 μ m (a,c,e). (E) Colocalisation of ubiquilin and DPRs. In MN2 and MN18 ubiquilin inclusions were found with (a,b, arrow heads) or without (a, arrow) a shell of DPRs. DPRs without a ubiquilin core were also seen (a, red arrow). Main images are maximum intensity z-projections, panels are orthogonal projections. Scale bars 20 μ m.

References

- Al-Sarraj, S., King, A., Troakes, C., Smith, B., Maekawa, S., Bodi, I., Rogelj, B., Al-Chalabi, A., Hortobagyi, T., Shaw, C.E. 2011. p62 positive, TDP-43 negative, neuronal cytoplasmic and intranuclear inclusions in the cerebellum and hippocampus define the pathology of *C9orf72*-linked FTL and MND/ALS. *Acta Neuropathol* 122, 691-702.
- Ash, P.E., Bieniek, K.F., Gendron, T.F., Caulfield, T., Lin, W.L., DeJesus-Hernandez, M., van Blitterswijk, M.M., Jansen-West, K., Paul, J.W., 3rd, Rademakers, R., Boylan, K.B., Dickson, D.W., Petrucelli, L. 2013. Unconventional translation of *C9ORF72* GGGGCC expansion generates insoluble polypeptides specific to c9FTD/ALS. *Neuron* 77, 639-46.
- Brettschneider, J., Del Tredici, K., Toledo, J.B., Robinson, J.L., Irwin, D.J., Grossman, M., Suh, E., Van Deerlin, V.M., Wood, E.M., Baek, Y., Kwong, L., Lee, E.B., Elman, L., McCluskey, L., Fang, L., Feldengut, S., Ludolph, A.C., Lee, V.M., Braak, H., Trojanowski, J.Q. 2013. Stages of pTDP-43 pathology in amyotrophic lateral sclerosis. *Ann. Neurol.* 74, 20-38.
- Brettschneider, J., Van Deerlin, V.M., Robinson, J.L., Kwong, L., Lee, E.B., Ali, Y.O., Safren, N., Monteiro, M.J., Toledo, J.B., Elman, L., McCluskey, L., Irwin, D.J., Grossman, M., Molina-Porcel, L., Lee, V.M., Trojanowski, J.Q. 2012. Pattern of ubiquilin pathology in ALS and FTL indicates presence of *C9ORF72* hexanucleotide expansion. *Acta Neuropathol* 123, 825-39.
- DeJesus-Hernandez, M., Mackenzie, I.R., Boeve, B.F., Boxer, A.L., Baker, M., Rutherford, N.J., Nicholson, A.M., Finch, N.A., Flynn, H., Adamson, J., Kouri, N., Wojtas, A., Sengdy, P., Hsiung, G.Y., Karydas, A., Seeley, W.W., Josephs, K.A., Coppola, G., Geschwind, D.H., Wszolek, Z.K., Feldman, H., Knopman, D.S., Petersen, R.C., Miller, B.L., Dickson, D.W., Boylan, K.B., Graff-Radford, N.R., Rademakers, R. 2011. Expanded GGGGCC hexanucleotide repeat in noncoding region of *C9ORF72* causes chromosome 9p-linked FTD and ALS. *Neuron* 72, 245-56.

- Deng, H.X., Chen, W., Hong, S.T., Boycott, K.M., Gorrie, G.H., Siddique, N., Yang, Y., Fecto, F., Shi, Y., Zhai, H., Jiang, H., Hirano, M., Rampersaud, E., Jansen, G.H., Donkervoort, S., Bigio, E.H., Brooks, B.R., Ajroud, K., Sufit, R.L., Haines, J.L., Mugnaini, E., Pericak-Vance, M.A., Siddique, T. 2011. Mutations in UBQLN2 cause dominant X-linked juvenile and adult-onset ALS and ALS/dementia. *Nature* 477, 211-5.
- Mackenzie, I.R., Arzberger, T., Kremmer, E., Troost, D., Lorenzl, S., Mori, K., Weng, S.M., Haass, C., Kretzschmar, H.A., Edbauer, D., Neumann, M. 2013. Dipeptide repeat protein pathology in C9ORF72 mutation cases: clinico-pathological correlations. *Acta Neuropathol* 126, 859-79.
- Mackenzie, I.R., Bigio, E.H., Ince, P.G., Geser, F., Neumann, M., Cairns, N.J., Kwong, L.K., Forman, M.S., Ravits, J., Stewart, H., Eisen, A., McCluskey, L., Kretzschmar, H.A., Monoranu, C.M., Highley, J.R., Kirby, J., Siddique, T., Shaw, P.J., Lee, V.M., Trojanowski, J.Q. 2007. Pathological TDP-43 distinguishes sporadic amyotrophic lateral sclerosis from amyotrophic lateral sclerosis with SOD1 mutations. *Ann. Neurol.* 61, 427-34.
- Majounie, E., Renton, A.E., Mok, K., Dopfer, E.G., Waite, A., Rollinson, S., Chio, A., Restagno, G., Nicolaou, N., Simon-Sanchez, J., van Swieten, J.C., Abramzon, Y., Johnson, J.O., Sendtner, M., Pampflett, R., Orrell, R.W., Mead, S., Sidle, K.C., Houlden, H., Rohrer, J.D., Morrison, K.E., Pall, H., Talbot, K., Ansorge, O., Chromosome, A.L.S.F.T.D.C., French research network on, F.F.A., Consortium, I., Hernandez, D.G., Arepalli, S., Sabatelli, M., Mora, G., Corbo, M., Giannini, F., Calvo, A., Englund, E., Borghero, G., Floris, G.L., Remes, A.M., Laaksovirta, H., McCluskey, L., Trojanowski, J.Q., Van Deerlin, V.M., Schellenberg, G.D., Nalls, M.A., Drory, V.E., Lu, C.S., Yeh, T.H., Ishiura, H., Takahashi, Y., Tsuji, S., Le Ber, I., Brice, A., Drepper, C., Williams, N., Kirby, J., Shaw, P., Hardy, J., Tienari, P.J., Heutink, P., Morris, H.R., Pickering-Brown, S., Traynor, B.J. 2012. Frequency of the C9orf72 hexanucleotide repeat expansion in patients with amyotrophic lateral sclerosis and frontotemporal dementia: a cross-sectional study. *Lancet Neurol.* 11, 323-30.
- Mann, D.M., Rollinson, S., Robinson, A., Bennion Callister, J., Thompson, J.C., Snowden, J.S., Gendron, T., Petrucelli, L., Masuda-Suzukake, M., Hasegawa, M., Davidson, Y., Pickering-Brown, S. 2013. Dipeptide repeat proteins are present in the p62 positive inclusions in patients with frontotemporal lobar degeneration and motor neurone disease associated with expansions in C9ORF72. *Acta neuropathologica communications* 1, 68.
- Mori, K., Weng, S.M., Arzberger, T., May, S., Rentzsch, K., Kremmer, E., Schmid, B., Kretzschmar, H.A., Cruts, M., Van Broeckhoven, C., Haass, C., Edbauer, D. 2013. The C9orf72 GGGGCC repeat is translated into aggregating dipeptide-repeat proteins in FTLN/ALS. *Science* 339, 1335-8.
- Neumann, M., Sampathu, D.M., Kwong, L.K., Truax, A.C., Micsenyi, M.C., Chou, T.T., Bruce, J., Schuck, T., Grossman, M., Clark, C.M., McCluskey, L.F., Miller, B.L., Masliah, E., Mackenzie, I.R., Feldman, H., Feiden, W., Kretzschmar, H.A., Trojanowski, J.Q., Lee, V.M. 2006. Ubiquitinated TDP-43 in frontotemporal lobar degeneration and amyotrophic lateral sclerosis. *Science* 314, 130-3.
- Renton, A.E., Chio, A., Traynor, B.J. 2014. State of play in amyotrophic lateral sclerosis genetics. *Nat Neurosci* 17, 17-23.
- Vance, C., Rogelj, B., Hortobagyi, T., De Vos, K.J., Nishimura, A.L., Sreedharan, J., Hu, X., Smith, B., Ruddy, D., Wright, P., Ganesalingam, J., Williams, K.L., Tripathi, V., Al-Saraj, S., Al-Chalabi, A., Leigh, P.N., Blair, I.P., Nicholson, G., de Bellerche, J., Gallo, J.M., Miller, C.C., Shaw, C.E. 2009. Mutations in FUS, an RNA processing protein, cause familial amyotrophic lateral sclerosis type 6. *Science* 323, 1208-11.
- Waldvogel, H.J., Bullock, J.Y., Synek, B.J., Curtis, M.A., van Roon-Mom, W.M., Faull, R.L. 2008. The collection and processing of human brain tissue for research. *Cell Tissue Bank* 9, 169-79.
- Waldvogel, H.J., Curtis, M.A., Baer, K., Rees, M.I., Faull, R.L. 2006. Immunohistochemical staining of post-mortem adult human brain sections. *Nat. Protoc.* 1, 2719-32.
- Williams, K.L., Warraich, S.T., Yang, S., Solski, J.A., Fernando, R., Rouleau, G.A., Nicholson, G.A., Blair, I.P. 2012. UBQLN2/ubiquilin 2 mutation and pathology in familial amyotrophic lateral sclerosis. *Neurobiol. Aging* 33, 2527 e3-10.

Supplementary Material

Immunohistochemistry

Primary antibodies:

Phosphorylated TDP-43 (rabbit anti-phosphoserine 409/410, 1 in 50,000, #CAC-TIP-PTD-P02, RRID: AB_1961898, Cosmo Bio Co. Ltd., Tokyo, Japan); *C9ORF72* dipeptide repeat proteins (rabbit anti-C9RANT, 1 in 15,000, #NBP2-25018, Novus Biologicals, Littleton, CO); Ubiquilin (mouse anti-PLIC-2 (QR-2) Ubiquilin 2 antibody (also detects ubiquilins 1 and 4), 1 in 1000, #SC-100612, RRID: AB_2272422, Santa Cruz Biotechnology, Dallas, TX). Antigen retrieval (microwaving 30 s in 0.1 M sodium citrate buffer, pH 4.6) was performed for phosphorylated TDP-43 only, before blocking. Biotinylated secondary antibody (goat anti-rabbit, #B7389, RRID: AB_258613; or anti-mouse, #B7264, RRID: AB_258607, 1 in 1000, Sigma-Aldrich, St. Louis, MO) was applied overnight and ExtrAvidin peroxidase (1 in 1000, #E2886, Sigma-Aldrich) applied for 4 h at room temperature. Colour development with 3,3'-Diaminobenzidine (DAB) was allowed to proceed for 20 min. After de- and re-hydration, sections were counterstained with cresyl violet (Nissl stain) for 15 min. For fluorescent immunolabelling, secondary antibodies were added overnight at room temperature (1 in 500, Alexa Fluor® 488-conjugated goat anti-mouse, #A11029, RRID: AB_2534088; and Alexa Fluor® 594-conjugated goat anti-rabbit, #A11012, RRID: AB_2534079, ThermoFisher Scientific, Waltham MA), followed by counterstaining with Hoechst 33342 (1 µg/mL, #H3570, ThermoFisher Scientific) for 15 minutes at room temperature and mounted with ProLong® Gold antifade mountant (#P36930, ThermoFisher Scientific).

Clinical features of *C9ORF72* and *UBQLN2* positive cases

Patient MN2

The patient was a European female presenting at age 52 with ALS of spinal onset, with wasting and weakness of the upper limbs progressing to quadriplegia. The patient developed a bulbar palsy and prior to death was severely dysphagic and almost entirely anarthric. The patient died at the age of 53. The patient's grandmother was diagnosed with progressive muscular atrophy. The patient's mother died at the age of 55, likely of FTD; her autopsy revealed frontal and temporal atrophy, diagnosed as

Pick's disease but neither neurofibrillary tangles nor plaques were detected. The patient's brother and two aunts also died of ALS.

Patient MN18

The patient was a European (Australian) female with onset at age 47, presenting with lower limb weakness. Concomitant FTD was not suspected. The patient died at the age of 53. The patient's mother was diagnosed with early Alzheimer's at age 60, and a maternal aunt was diagnosed with unspecified dementia. A maternal uncle was diagnosed with MND but was not known to have dementia.

Patient MN17

The patient was a European female, presenting with ALS of spinal onset at the age of 58 with distal upper limb weakness, progressing to severe weakness in all limbs and anarthria within 3 years. FTD was suspected clinically, developing fairly late, with confirmed executive dysfunction. The patient died at the age of 61. The patient's mother, sister, and brother died of ALS aged 48, 38, and 43 years, respectively. The family history of ALS was extensive. At the time of her death, 9 of 22 of the patient's family had died of ALS. No male-to-male transmission was seen, consistent with X-linked disease. This patient and kindred have been described in detail previously, during the patient's life (Williams, et al., 2012).

A Repeat-primed PCR



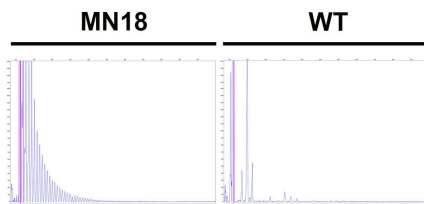

B Motor cortex phospho-TDP-43

MN12

Sporadic ALS



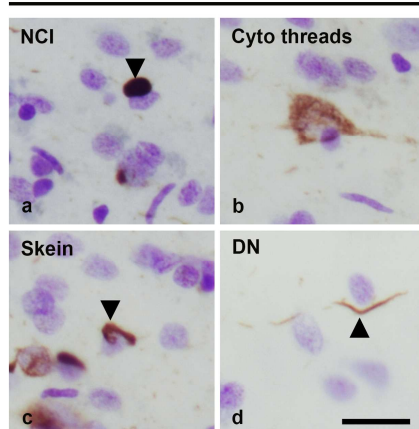

C Hippocampus polyGP DPRs

MN18

C9 +ve ALS



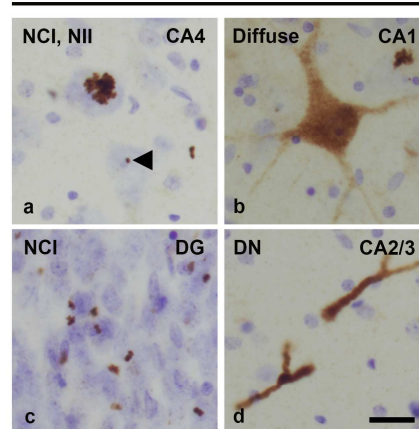

D Hippocampus ubiquitin

MN17

UBQLN2 p.T487I ALS



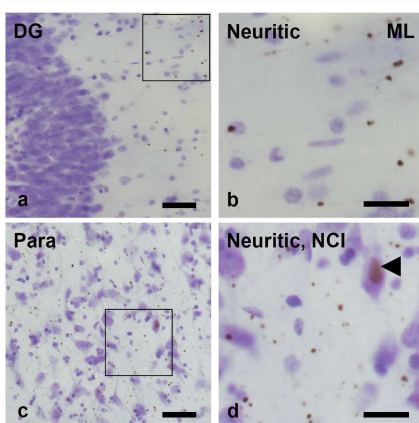

MN18

C9 +ve ALS



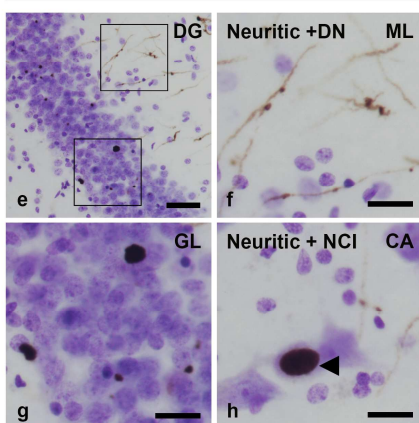

E Hippocampus ubiquitin + polyGP DPRs

MN2 hippocampus granular layer

C9 +ve ALS



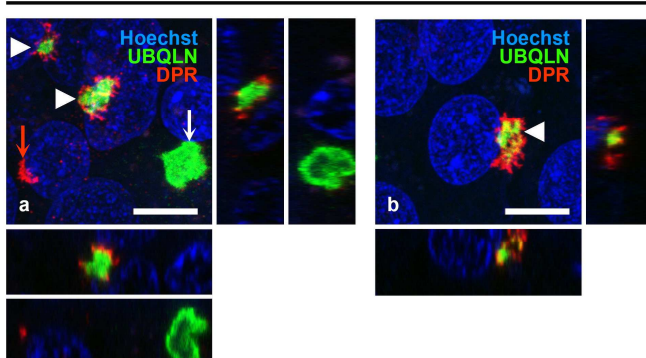

Highlights

- Genetic and neuropathological characterisation of 19 ALS patients in New Zealand
- *C9ORF72* and *UBQLN2* mutations are genetic causes of ALS in New Zealand
- Hippocampal ubiquilin distinguishes *UBQLN2*, *C9ORF72*-negative and -positive cases
- Hippocampal dipeptide repeat inclusions surround or occur independently of ubiquilin