



King's Research Portal

DOI:

[10.1371/journal.pone.0155475](https://doi.org/10.1371/journal.pone.0155475)

Document Version

Publisher's PDF, also known as Version of record

[Link to publication record in King's Research Portal](#)

Citation for published version (APA):

Sarkar, S., Dell'Acqua, F., Walsh, S. F., Blackwood, N., Scott, S., Craig, M. C., Deeley, Q., & Murphy, D. G. M. (2016). A whole-brain investigation of white matter microstructure in adolescents with conduct disorder. *PLoS One*, 11(6), [e0155475]. <https://doi.org/10.1371/journal.pone.0155475>

Citing this paper

Please note that where the full-text provided on King's Research Portal is the Author Accepted Manuscript or Post-Print version this may differ from the final Published version. If citing, it is advised that you check and use the publisher's definitive version for pagination, volume/issue, and date of publication details. And where the final published version is provided on the Research Portal, if citing you are again advised to check the publisher's website for any subsequent corrections.

General rights

Copyright and moral rights for the publications made accessible in the Research Portal are retained by the authors and/or other copyright owners and it is a condition of accessing publications that users recognize and abide by the legal requirements associated with these rights.

- Users may download and print one copy of any publication from the Research Portal for the purpose of private study or research.
- You may not further distribute the material or use it for any profit-making activity or commercial gain
- You may freely distribute the URL identifying the publication in the Research Portal

Take down policy

If you believe that this document breaches copyright please contact librarypure@kcl.ac.uk providing details, and we will remove access to the work immediately and investigate your claim.

RESEARCH ARTICLE

A Whole-Brain Investigation of White Matter Microstructure in Adolescents with Conduct Disorder

Sagari Sarkar^{1,2*}, Flavio Dell'Acqua^{1,3}, Seán Froudish Walsh⁵, Nigel Blackwood^{1,4}, Stephen Scott⁶, Michael C. Craig^{1,4}, Quinton Deeley^{1,4}, Declan G. M. Murphy^{1,4}



1 King's College London, Sackler Institute for Translational Neurodevelopment and the Department of Forensic and Neurodevelopmental Sciences, Institute of Psychiatry, Psychology and Neuroscience, London, United Kingdom, **2** King's College London, Department of Neuroimaging, Institute of Psychiatry, Psychology and Neuroscience, London, United Kingdom, **3** King's College London, Natbrainlab, Department of Neuroimaging, Institute of Psychiatry, Psychology and Neuroscience, London, United Kingdom, **4** King's College London, NIHR Biomedical Research Centre for Mental Health at South London and Maudsley NHS Foundation Trust and Institute of Psychiatry, Psychology and Neuroscience, London, United Kingdom, **5** Friedman Brain Institute, Icahn School of Medicine at Mount Sinai, New York, New York, United States of America, **6** King's College London, Department of Child and Adolescent Psychiatry, Institute of Psychiatry, Psychology and Neuroscience, London, United Kingdom

OPEN ACCESS

Citation: Sarkar S, Dell'Acqua F, Froudish Walsh S, Blackwood N, Scott S, Craig MC, et al. (2016) A Whole-Brain Investigation of White Matter Microstructure in Adolescents with Conduct Disorder. PLoS ONE 11(6): e0155475. doi:10.1371/journal.pone.0155475

Editor: Pew-Thian Yap, University of North Carolina, UNITED STATES

Received: July 22, 2014

Accepted: April 29, 2016

Published: June 6, 2016

Copyright: © 2016 Sarkar et al. This is an open access article distributed under the terms of the [Creative Commons Attribution License](https://creativecommons.org/licenses/by/4.0/), which permits unrestricted use, distribution, and reproduction in any medium, provided the original author and source are credited.

Data Availability Statement: All relevant data are within the paper and its Supporting Information files.

Funding: This work was funded by a private donation (to DGMM), together with infrastructure support from the Mortimer D. and Theresa Sackler Foundation (to DGMM), the Medical Research Council (MRC, United Kingdom), AIMS Network (G0400061/69344, DGMM, principle investigator), an ongoing MRC funded study of brain myelination in neurodevelopmental disorders (G0800298/87573)(to DGMM), and the National Institute Health Research (NIHR) Biomedical Research Centre for Mental

These authors contributed equally to this work.

* Sagari.Sarkar@kcl.ac.uk

Abstract

Background

The biological basis of severe antisocial behaviour in adolescents is poorly understood. We recently reported that adolescents with conduct disorder (CD) have significantly increased fractional anisotropy (FA) of the uncinate fasciculus (a white matter (WM) tract that connects the amygdala to the frontal lobe) compared to their non-CD peers. However, the extent of WM abnormality in other brain regions is currently unclear.

Methods

We used tract-based spatial statistics to investigate whole brain WM microstructural organisation in 27 adolescent males with CD, and 21 non-CD controls. We also examined relationships between FA and behavioural measures. Groups did not differ significantly in age, ethnicity, or substance use history.

Results

The CD group, compared to controls, had clusters of significantly greater FA in 7 brain regions corresponding to: 1) the bilateral inferior and superior cerebellar peduncles, cortico-pontocerebellar tract, posterior limb of internal capsule, and corticospinal tract; 2) right superior longitudinal fasciculus; and 3) left cerebellar WM. Severity of antisocial behavior and callous-unemotional symptoms were significantly correlated with FA in several of these regions across the total sample, but not in the CD or control groups alone.

Health at King's College London, Institute of Psychiatry and South London & Maudsley NHS Foundation Trust (to DGMM). The funders had no role in study design, data collection and analysis, decision to publish, or preparation of the manuscript.

Competing Interests: The authors have declared that no competing interests exist.

Conclusions

Adolescents with CD have significantly greater FA than controls in WM regions corresponding predominantly to the fronto-cerebellar circuit. There is preliminary evidence that variation in WM microstructure may be dimensionally related to behaviour problems in youngsters. These findings are consistent with the hypothesis that antisocial behaviour in some young people is associated with abnormalities in WM 'connectivity'.

Introduction

Conduct disorder (CD) is defined by a persistent display of antisocial behaviour such as deception, theft, vandalism and violence within a 6–12 month period in under-18s [1], and occurs in up to 16% of school aged children [2]. Children with severe CD cost society 10 times more to support into adulthood than those without CD [3]. Further, CD is strongly associated with other mental health problems (e.g. substance abuse [4] and mood disorders [5]), and antisocial personality disorder (ASPD) as adults [6]. It is likely that CD arises from a complex constellation of factors—and cannot be simply explained by any one putative social or biological causative agent alone. Nevertheless, despite the significant impact of CD on affected individuals and society as a whole, its biological determinants are still poorly understood.

Attempts to identify the neurobiological bases of CD using *in vivo* brain imaging have reported abnormalities in the structure [7–12] and function [13–18] of temporo-limbic and prefrontal brain regions. Hence there is increasing evidence that specific brain regions may be implicated in CD. However, brain regions do not act in isolation—they form part of large scale neural networks. Thus it is important to also examine the 'connectivity' of particular neural systems.

There is preliminary evidence that antisocial behaviour is associated with functional differences in the limbic-prefrontal network (that is associated with the generation of complex social and emotional behaviours) [15, 18–20]. The anatomical substrate for these functional differences in neural networks is unknown. However, we can now address this issue as the microstructural organisation of white matter (WM) tracts connecting neural systems can be indexed by measuring their fractional anisotropy (FA) using diffusion tensor magnetic resonance imaging (DT-MRI). FA is an index that quantifies directional differences in the diffusion of water molecules inside tissues. FA values range from 0 (perfectly isotropic diffusion) to 1 (perfectly anisotropic diffusion)—providing a proxy measure of tissue microstructural organization [21]. The microstructural basis for FA value is thought to lie with properties such as the organisation within and between fibres, axonal diameter, and myelination [22, 23].

We recently reported that adolescents with CD have increased FA of the uncinate fasciculus (UF) a major limbic-prefrontal WM connection, as compared to non-CD controls [24]. However, we used tractography based methods and so only examined a predefined tract of interest, and not whole brain. Therefore, the regional specificity of our previous finding (i.e. whether any additional tracts show abnormal microstructural diffusion properties in CD) is unknown. Tract-based spatial statistics (TBSS) is an automated method of whole-brain voxel based WM analysis [25].

Several studies of antisocial adults and children have examined whole brain WM using TBSS. For example, Sundram et al [26] reported reduced FA in the corpus callosum, corona radiata, inferior fronto-occipital fasciculus (IFOF), uncinate fasciculus, and internal capsule in males with ASPD. Similarly, Hoppenbrouwer et al's [27] study of psychopathic offenders reported reduced FA in areas including the uncinate fasciculus, IFOF, and anterior thalamic

radiation. However, studies of developmental samples have produced discrepant findings, reporting FA to be increased [28, 29], decreased [30] or no different [31] in adolescents with CD compared to controls.

The discrepancies between these studies may lie with methodological differences, including small sample size [31], and mixed sex samples [30, 31]. Specifically, in typical children and adolescents WM develops at a greater rate in males than females [32], so the increased FA we and others have observed in boys with CD may indicate an exaggeration of typical patterns of WM development [24, 28, 29, 33]. Furthermore, recent studies highlight important sex differences in the strength and distribution of WM ‘connectivity’ between sexes [34]. Our study sought to clarify the nature and extent of whole brain WM differences in CD using TBSS using a large, well characterised sample of adolescent males with CD and a group of non-CD controls.

Methods and Materials

This study was approved by the Joint South London and Maudsley Research Ethics Committee (243/00).

Participants

Twenty seven participants with CD aged between 12 and 19 years were recruited as part of a larger study (see [24]) from: (i) a Kings College London, Institute of Psychiatry database of adolescents with conduct problems; (ii) three Youth Offending Teams; (iii) five Pupil Referral Units (facilities providing education to children who cannot attend mainstream schools, e.g. following school exclusion); (iv) four youth projects; and (v) two mainstream educational institutions. A further twenty-one right handed males were recruited as controls from the general public, through schools and youth services (i.e. youth clubs, ‘Connexions’, and several youth charities) within the same geographical areas (deprived and inner city) as the CD group. Groups did not significantly differ in age, ethnicity, and self-reported history of alcohol or cannabis use. Furthermore, measures of current hyperactivity did not differ significantly between groups (see Table 1) and each group contained an equal number of boys with a prior diagnosis of ADHD ($n = 2$). To check for comorbid conditions, participants and parents were interviewed to ensure participants had no previous psychiatric diagnoses.

All study participants: satisfied MRI safety requirements and were medication free, did not have psychiatric or substance use disorders (other than CD, ADHD, or referrals for anger management), spoke English as their first language, and were right handed as assessed by the Edinburgh Handedness Inventory [35]. IQ was measured using the vocabulary and matrix reasoning subtests of the Wechsler Abbreviated Scale of Intelligence (WASI; [36]). We excluded individuals with IQ <80. Controls had a significantly higher IQ than CD individuals. Hence we co-varied for IQ in all subsequent analyses (see S1 Dataset).

Measures

Questionnaires. Parent and self-report versions of the Strengths and Difficulties Questionnaire (SDQ; [37]) and Antisocial Process Screening Device (APSD; [38]) were administered. The SDQ was used to obtain conduct problem, emotional problem, and hyperactivity measures, while the APSD assessed callous-unemotional (CU) traits, narcissism, and impulsivity. Following methods of other groups, accepted subscales for both measures comprised the higher rater’s score for each item [14].

Interviews. CD and Oppositional defiant disorder (ODD) subsections of the Kiddie Schedule for Affective Disorders and Schizophrenia—Present and Lifetime version (K-SADS-PL; [39]) were used to obtain a research diagnosis of CD. Screening interviews for

Table 1. Group characteristics. FSIQ—Full Scale Intelligence Quotient; SDQ—Strengths and Difficulties Questionnaire; APSD—Antisocial Process Screening Device; SD—standard deviation; #Excluding alcohol.

	Conduct disorder (n = 27) Mean (SD)	Healthy controls (n = 21) Mean (SD)	P value
Age in years	16 (2)	16 (2)	0.99
Mean FSIQ	99 (8)	110 (15)	0.01*
Conduct problems (SDQ)	6 (2)	3 (1)	0.00**
Hyperactivity (SDQ)	7 (2)	6 (2)	0.20
Emotional problems (SDQ)	2 (2)	3 (2)	0.15
Total problems (SDQ)	19 (5)	13 (4)	0.00**
Callous-unemotional traits (APSD)	7 (2)	5 (2)	0.00**
Total score (APSD)	25 (7)	18 (6)	0.00**
Ethnicity (%)			Chi²
White	52	62	0.49
Black/African-Caribbean	33	24	0.47
Other	15	14	0.96
Substance use (%)	n = 20	n = 20	Chi²
Cannabis—ever used	60	45	0.34
Cannabis—past month	30	35	0.74
Alcohol—ever used	75	95	0.08
Alcohol—past month	55	65	0.52
# Any other drug—ever used	44	43	0.09

*significant p value <0.05

**significant p value p<0.01

doi:10.1371/journal.pone.0155475.t001

these disorders were administered to all participants, with those meeting criteria for CD or ODD given complete interviews for both disorders. No participants met criteria for ODD in the absence of CD. Finally, in order to assess psychopathic traits participants meeting CD criteria who additionally scored ≥ 20 on the APSD parent or self-report questionnaire were then interviewed using the Psychopathy Checklist Youth Version (PCL-YV; [40]). Scores of ≥ 20 were used to indicate the presence of psychopathic traits [41]. Interviews were conducted by a research psychologist (SSarkar) trained and supervised by a psychiatrist (QD). Additional information about antisocial behaviour was gathered from teachers, youth club workers, social workers and parents

Participants in the CD group had a history of serious aggressive and violent behaviour, including: robbery, burglary, grievous bodily harm, and sexual assault.

Procedure

Full written informed consent was taken from participants, and additionally from a parent/guardian where boys were under 16 years old.

DT-MRI acquisition. Each DT-MRI image was acquired using a GE Signa HDx 3.0T MR scanner (General Electric, Waukshua, WI, USA), with actively shielded magnetic field gradients (maximum amplitude 40 mT m^{-1}). The body coil was used for RF transmission, and an 8 channel head coil for signal reception, allowing a parallel imaging (ASSET) speed up factor of two. Head movement was minimised by fitting extra padding beside participants' heads. Each volume was acquired using a multi-slice peripherally-gated doubly refocused spin echo EPI sequence, optimised for precise measurement of the diffusion tensor in parenchyma, from 60 contiguous near-axial slice locations with a voxel size of $1.875 \times 1.875 \times 2.4 \text{ mm}$. The echo time was 104.5 ms while the effective repetition time varied between subjects in the range 12 and 20

RR intervals. Based on the recommendations of Jones *et al* [42], the maximum diffusion weighting was 1300 s mm^{-2} , and at each slice location, 4 images were acquired with no diffusion gradients applied, together with 32 diffusion-weighted images in which gradient directions were uniformly distributed in space. The sequence ran for approximately 15 minutes.

DT-MRI data pre-processing. All data were first converted to NIFTI format and then each raw diffusion dataset underwent a full quality control check where all B_0 s and Diffusion Weighted volumes were visually inspected for image corruption, motion artefacts, and signal drop-out effects using the light-box function available inside fslview (fmrib Software Library, www.fmrib.ox.ac.uk/fsl). Datasets showing more than 2 motion artefacts in different volumes on the same slice were removed from the study. Datasets showing significant head movements ($>1 \text{ cm}$) were removed. No participant data acquired in this study required removal due to motion artefacts. Data were eddy current and motion corrected using Explore-DTI [43]. The diffusion tensor was estimated following removal of outlier data (RESTORE function [44]), and FA and MD maps were generated. Full details are given elsewhere [42].

DT-MRI analysis and statistics. First, the FA maps were transformed into standard stereotactic space using a study specific template generated in FSL (www.fmrib.ox.ac.uk/fsl), which was the FA map most representative of all FA images within the sample. All FA maps were averaged into a mean FA map for the whole sample and an average skeleton was created onto which each participant's aligned FA data was projected. Finally, TBSS (part of FSL [45]) was applied to diffusion data for voxelwise analysis of whole brain WM [25]. Age and FSIQ, by group, were included as covariates in the design matrices used in the analysis, and results were corrected for multiple comparisons by FSL. The relevant contrasts identified regions where: FA in CD>Controls; FA in Controls>CD; FA in CD positively correlated with age; and FA in controls positively correlated with age. Regions showing significant FA differences (with a threshold of $p<0.05$; corrected for multiple comparisons) between groups were identified with reference to WM atlases [46]. For later correlation analysis (with behavioural and age data) it was necessary to extract FA values from regions of interest using masks created in FSL using the John Hopkins University (JHU) WM atlas [47]. FA values were correlated with SDQ and APSD behavioural scores, using Spearman's rho non-parametric correlations; correlations were Bonferroni corrected (see [S1 Dataset](#)).

Results

Between group analysis

The CD group had significantly greater FA as compared to non-CD controls in 7 regions: 1) bilaterally in the inferior and superior cerebellar peduncles, corticopontocerebellar tract, posterior limb of internal capsule, and corticospinal tract; 2) in the right superior longitudinal fasciculus; and 3) in left cerebellar WM (see [Fig 1](#)). Controls had no areas with significantly greater FA in comparison to the CD group.

Behavioural relationships

There was no significant correlation between age and FA in either group, and there were no significant correlations between behaviour and FA within the CD or non-CD control groups alone.

In the whole sample, however, SDQ and APSD scores were positively correlated with FA values in all of the 7 regions that showed between group differences (see [Table 2](#) and [Fig 2](#)).

Discussion

We used whole-brain voxel-based DT-MRI to explore WM microstructural diffusion properties in a sample of adolescent boys with CD and a non-CD comparison group. There was

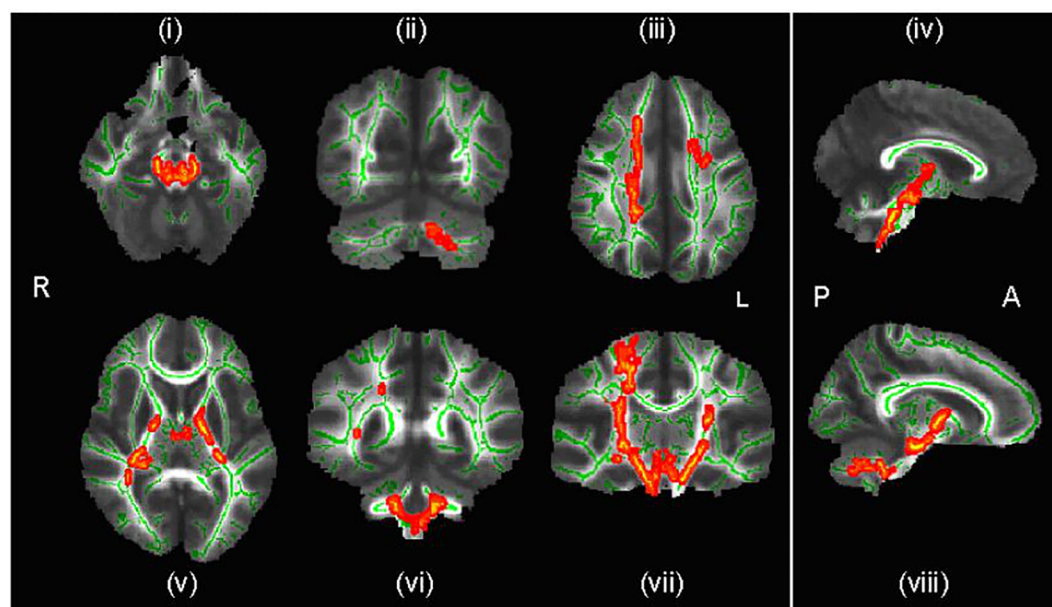

Fig 1. Regions of significantly increased fractional anisotropy in conduct disordered adolescents compared to healthy controls. Key: R-right; L- left; A-anterior; P-posterior; green indicates mean FA (fractional anisotropy) skeleton; red denotes areas of significantly greater ($p < .05$) FA in CD in: (i) bilateral superior cerebellar peduncle; (ii) left cerebellar white matter; (iii) right superior longitudinal fasciculus; (iv) bilateral corticopontocerebellar tract; (v) bilateral posterior limb of internal capsule; (vi) bilateral inferior cerebellar peduncle; (vii) bilateral corticospinal tract; (viii) bilateral corticopontocerebellar tract

doi:10.1371/journal.pone.0155475.g001

significantly increased FA within regions corresponding with the trajectories of several WM tracts in CD boys compared to non-CD controls, namely: 1) bilaterally in the inferior and superior cerebellar peduncle, corticospinal tract, internal capsule (posterior limb), and corticopontocerebellar tract; 2) in the right superior longitudinal fasciculus; and 3) in the left cerebellar WM. There were no areas of significantly reduced FA in CD as compared to controls. There were significant positive correlations between FA and behavioural variables in all 7 tract regions showing between group differences in the total sample, but not in the CD or control groups alone.

Firstly, it is important to note that our analysis did not identify between group differences in limbic tracts such as the uncinate fasciculus (UF), as was the case in our group's previous DT-MRI tractography study [24]. The reason for this may arise from the nature of TBSS analysis. The software used to perform the voxel-wise statistics (Randomise) sequentially compares every voxel to its corresponding voxel within each participant's brain. Thus, differences seen using TBSS can be viewed as more locally defined (i.e. clusters of voxels) than tractography. In contrast, tractography can be used to detect more subtle differences along specific tracts. Thus, while we reported increased FA in the UF compared to the non-limbic control tracts in our prior study, this is likely not as pronounced in individual groups of voxels as the increases in FA found in the projection tracts observed in this study.

The increased FA we report contrasts with findings from studies of antisocial adults (e.g. [48]), possibly resulting from abnormal/precocious WM development in CD during childhood, which plateaus later in development [29]. This hypothesis is consistent with similar patterns of WM maturation observed in other specific neurodevelopmental disorders. For instance, structural MRI studies show that compared to neurotypical controls, people with autistic spectrum conditions (ASC) show increased WM volume in early childhood, but the opposite pattern (i.e. decreased volume) during adolescence [49]. This early acceleration also corresponds with

Table 2. Correlations between SDQ and APSD scores and fractional anisotropy in whole sample. JHU—John Hopkins University; SDQ—Strengths and Difficulties Questionnaire; APSD—Antisocial Process Screening Device; CU—callous-unemotional; r—Spearman's correlation coefficient; p—two-tailed significance level.

JHU white matter atlas region	SDQ				APSD					
	Total problems		Conduct problems		Total problems		CU traits		Impulsivity	
	r	p	r	p	r	p	r	p	r	p
Corticospinal tract										
Left	0.48	.00*	0.41	.00*	0.21	.15	0.19	.20	0.12	.40
Right	0.48	.00*	0.41	.00*	0.28	.06	0.23	.11	0.21	.14
Internal capsule										
Left posterior limb	0.33	.03	0.42	.00*	0.28	.06	0.34	.02	0.26	.08
Right posterior limb	0.43	.00*	0.41	.00*	0.30	.04	0.44	.00*	0.28	.05
Cerebellar peduncle										
Left superior	0.48	.00*	0.42	.00*	0.22	.14	0.20	.17	0.13	.40
Right superior	0.44	.00*	0.36	.01	0.26	.07	0.23	.12	0.18	.22
Left inferior	0.29	.05	0.36	.01	0.31	.03	0.24	.11	0.25	.09
Right inferior	0.38	.01	0.38	.01	0.31	.03	0.22	.14	0.37	.01
Corticopontocerebellar tract										
Left	0.43	.01	0.45	.00*	0.27	.06	0.29	.05	0.23	.12
Right	0.50	.00*	0.40	.01	0.30	.04	0.30	.04	0.27	.07
Superior longitudinal fasciculus										
Right	0.31	.03	0.25	.09	0.33	.02	0.32	.03	0.28	.06
Cerebellar white matter										
Left	0.35	.02	0.50	.00*	0.32	.03	0.36	.01	0.21	.15

*significant at $p < 0.05$ after Bonferroni correction

doi:10.1371/journal.pone.0155475.t002

DT-MRI research showing FA to be increased in specific brain regions (e.g. right inferior frontal gyrus and left occipital lobe [50]; corpus callosum and cingulum [51] in ASC. Future longitudinal studies should be undertaken to clarify whether this mechanism also occurs in CD.

However, that our study revealed FA to be increased, rather than decreased in the CD group is consistent with Zhang et al's [28] study, and our group and others' previous tractography study findings [24, 29]. Zhang et al reported increased FA in the corpus callosum and bilateral corona radiata. Although we did not find FA differences in the CC, the corticopontocerebellar and corticospinal tracts in which we found FA increases, project through the corona radiata on their path from the cortex [52]. Therefore, while the precise location of FA increases differs between the two studies, both results may point to FA increases in the same tract. Finally, our results are in line with findings of increased FA in frontal WM associated with greater risk taking in young people [53]. The authors proposed that early WM maturation may stem from greater number/type of life experiences.

Although the precise significance of FA is not agreed on, it is regarded as a measure of inter- and intra-axonal properties, including the organisation within and between fibres, axonal diameter, and myelination [22, 23]. Therefore, the increased FA reported here most likely reflects differences in WM organisation or greater myelination of axonal tracts in CD. Alternatively, it is possible that rather than acceleration of the progressive process of myelination, increased FA in CD may reflect dysfunction in axonal pruning, the process by which surplus neuronal processes laid down in earlier developmental stages are removed, thereby refining



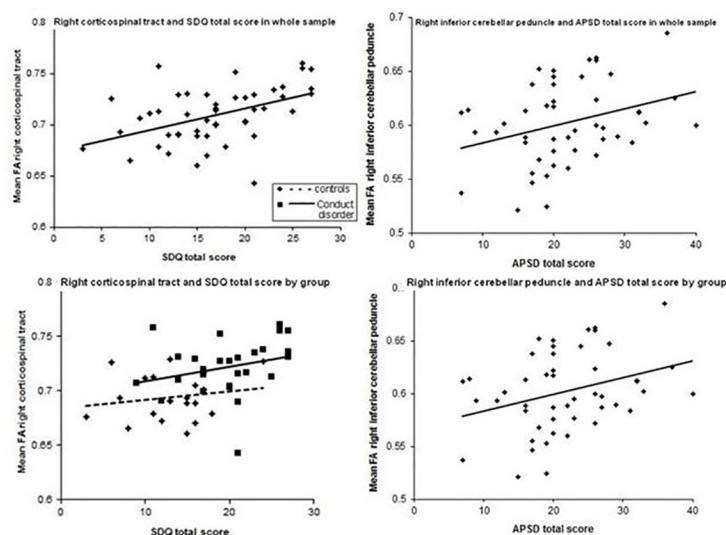

SDQ – Strengths and Difficulties Questionnaire; APSD – Antisocial Process Screening Device; FA – Fractional anisotropy; top plots show significant correlations between tract regions and behavioural scores in the whole sample; lower plots show the non-significant correlations of the same data by group.

Fig 2. Correlations between FA and behavioural measures in whole sample (above) and by group (below). There were significant correlations between: 1) SDQ total problems and FA of the bilateral corticospinal tract, posterior limb of the internal capsule, superior cerebellar peduncle, and corticopontocerebellar tract; left cerebellar WM; and the right inferior cerebellar peduncle, and superior longitudinal fasciculus; 2) SDQ conduct problems and FA of the bilateral corticospinal tract, posterior limb of the internal capsule, superior cerebellar peduncle, inferior cerebellar peduncle, and corticopontocerebellar tract; and left cerebellar WM; 3) APSD total problems and FA of the bilateral inferior cerebellar peduncle; left cerebellar WM; and the right posterior limb of the internal capsule, superior longitudinal fasciculus, and corticopontocerebellar tract; 4) APSD callous-unemotional traits and FA of the right posterior limb of the internal capsule, superior longitudinal fasciculus, corticopontocerebellar tract; and left cerebellar WM; and 5) APSD impulsivity and the right inferior cerebellar peduncle.

doi:10.1371/journal.pone.0155475.g002

information processing. However, it was not possible to directly test these two competing explanations in this study—but this issue could be addressed using *in vivo* myelin mapping [54].

The clusters of significantly increased FA we observed in the CD group correspond predominantly to projection tracts, which connect cortical and subcortical regions, including: the corticospinal and corticopontocerebellar tracts, and the posterior limb of the internal capsule (which carries the corticospinal tract fibres [55]). These WM tracts connect the cerebral cortex with the brainstem and the pons (which is further connected to the cerebellum). As well as its role in sleep and respiration, functions of the pons include sensory analysis, motor control, and the production of facial expressions. Animal studies demonstrate that pontine stimulation can provoke predatory attack [56]. This may explain how significant WM differences (which could cause differences in signal conduction through this region) may be associated with aggressive behaviour in CD.

The tracts within the prefrontal-thalamic-cerebellar circuit that we found to be abnormal in CD are also abnormal in both adolescents [57] and adults with alcohol use disorders [58–60]. These disorders, alongside early alcohol use, are predicted by childhood antisocial behaviour [61, 62]. Moreover, it has been suggested that these disorders arise from a common pathway [61]. Therefore, disruption to the prefrontal-thalamic-cerebellar WM pathways in CD may be related to, or underlie, the structural abnormalities seen in AUDs. Alternatively, the abnormalities we found in CD may be confounded by differences in alcohol use. However, this is unlikely to fully explain the differences we found, as the CD and control samples in our study did not

significantly differ in self-reported alcohol and substance use. Thus, abnormalities in these tracts in a) young people with alcohol use disorders and b) young people with antisocial behaviour may reflect shared biological determinants affecting WM microstructure which (respectively) moderate risk of alcohol misuse and antisocial behaviour.

Cerebellar peduncle

We also found between group differences in FA in the superior and inferior cerebellar peduncles. These fibre bundles are composed of efferent projections to the thalamus (superior cerebellar peduncle) or afferent projections from the spinal cord (inferior cerebellar peduncle). The major input to the cerebellar peduncle originates from the prefrontal, as opposed to the motor, cortex (PFC) [63], and this input is received in the most part via the corticopontine tract [64]. Thus, FA differences in these areas may indicate abnormal microstructure within the WM circuit connecting the PFC to the pons and cerebellum in boys with CD. The cause of this is unknown—but may stem from abnormal input from the PFC—as a number of prior neuroimaging studies have reported that CD individuals have significant differences in the anatomy and function of this brain region (e.g. [11, 41]). However, the current data cannot determine whether abnormality of the PFC is primary or secondary to differences in this tract. Longitudinal studies are required to elucidate this issue.

Evidence that increased FA of the cerebellar peduncle may be relevant to the generation of antisocial behaviour comes from patients with damage to PFC-cerebellar circuits. These individuals display some of the same deficits observed in antisocial children and adults. (i.e. emotional processing difficulties [65–67] and deficits of conditional associative learning [68]). Further, abnormal microstructural organization of cerebellar tracts has been reported in other neurodevelopmental disorders with differences in social function; e.g. in people with Autism Spectrum Disorders and schizophrenia [69, 70]. Thus, we do not suggest that abnormalities in PFC-cerebellar connections are specific to CD. Rather, they may underlie some aspects of social cognition deficits in a number of neurodevelopmental disorders. Nevertheless, these studies of other disorders only reported abnormality in selective tracts within the cortical-cerebellar-thalamic-cortical network, or of increased FA in some tracts but decreases in others. For example, reduced FA of the superior cerebellar peduncle was reported in Asperger syndrome, in the absence of deficits in cerebellar input pathways [69]. Further, in people with schizophrenia, increased FA of the superior cerebellar peduncle was found alongside reduced FA of the middle cerebellar peduncle, which contains afferent fibres [70]. In contrast, we found that individuals with CD have uniformly increased FA in all major cortical-cerebellar connections as compared with controls (i.e. the cerebellar peduncle, corticopontocerebellar tract, corticospinal tract, cerebellar WM). This suggests that a more generalized cortico-cerebellar ‘dysconnectivity’ (i.e. ‘abnormal functional integration of brain processes’ [71]) may underlie the emotional and behavioural deficits that characterise CD. Several studies have reported that young people with CD have concurrent abnormality in both prefrontal and cerebellar anatomy [8, 11, 12] or function [16, 18]. This suggests that both these regions may be abnormal in CD and that it is abnormal *interconnection* between these two regions that is of importance. Taken together, this study and that of others support the conjecture that boys with CD have abnormal cortico-cerebellar ‘connectivity’. It is unknown, however, which comes first (i.e. differences in brain anatomy or function, or behaviour).

Corticospinal tract

Individuals with CD also had increased FA in the corticospinal tract. This tract contains predominantly motor axons, yet some prior work also suggests that it may be involved in emotion processing. For example, others reported [72], using transcranial magnetic stimulation, that in healthy controls threat signals, such as fearful facial expressions, increased the motor evoked

potential of the corticospinal tract significantly more than positive or neutral faces [72]. This suggests that the corticospinal tract interacts closely with the limbic system to coordinate the motor response to threat-related stimuli. In this context, the increased FA of this tract detected by us in CD may indicate abnormality in responding to such cues. This suggestion fits with reports of abnormal neural responsivity to fearful faces and affective stimuli in both children with CD/CU traits [14–17], and adults with ASPD and psychopathy [73–75]. Future studies could investigate this relationship through correlating emotion processing measures, evoked potentials, and FA of the corticospinal tract.

Superior longitudinal fasciculus

The area showing increased FA in CD corresponded with one of the subsections of the superior longitudinal fasciculus (SLF1), which connects the dorsal and medial parietal lobe with the dorsal and medial frontal lobe [76]. The precise function of this tract is not clear, as *in vivo* investigation of its anatomical characteristics has not long been possible [77]. However, the SLF1 is associated with the updating of verbal, as well as spatial, information; and deficits in verbal intelligence are noted in children with CD [78]. Thus, increased FA in this tract in CD may interfere with normal information processing and manifest as a verbal cognitive deficit. Investigations using DT-MRI tractography to correlate SFL1 integrity with verbal IQ scores may verify this.

Behavioural relationships

In addition to the between group differences in FA, our behavioural analysis suggests that the regions in which greater FA was reported in CD may contribute towards the generation of the emotional and behavioural features of this disorder. While antisocial behaviour measures and FA were not correlated within the CD group, there was a significant positive correlation in the sample as a whole. It is possible that this correlation is caused by the fact that we merged data from two different sources—and so is ‘driven’ simply by between group differences and does not reflect a true dimensional (as opposed to categorical) relationship. In contrast, the regions of increased FA in CD may be dimensionally associated with antisocial behaviour across all adolescents, but the small sample size in this study may have prevented the correlations within each group from reaching significance. Preliminary support for this suggestion is provided by Fig 2, which exemplifies the distribution of SDQ and APSD scores against FA. This fits with the idea that conduct problems may fall along a continuum, and that the relationship between differences in brain and antisocial personality traits should be viewed as dimensional, rather than categorical [79].

Alternatively, however, it is possible that instead of FA differences underlying behavioural differences, it is the behavioural differences themselves that drive differences in WM micro-structure. Support for this suggestion comes from studies investigating how social and emotional experience can modulate FA. For example, children who experienced severe deprivation in childhood had significantly reduced FA of the left uncinate fasciculus as compared to controls [80]. Similarly, others reported that young adults exposed to high levels of parental verbal abuse in childhood have significantly decreased FA in two left hemisphere limbic tracts (cingulum and fornix) and the arcuate fasciculus [81]. Conversely, increased FA appears can result from experience, such as after extensive practice of piano playing [82], meditation [83], and possibly from activity-dependent myelination resulting from social experiences [84]. Together with evidence of increased FA in high risk taking adolescents [53], it could be argued that the increased FA observed in CD may reflect increased myelination occurring as a result of these adolescents experiencing greater numbers/types of life experiences at an earlier age than their typical peers.

Therefore, the differences in tract integrity observed in developmental psychopathologies, such as in our study, most likely arise through a complex mixture of neurobiological, environmental and social factors. Future studies of WM maturation should consider (for example) the relative contribution of social and environmental variables in order to evaluate the potential relevance of early interventions to moderate or prevent the course of developmental disorders.

Limitations

First, our groups showed a significant difference in mean FSIQ. Low IQ relative to the general population is characteristic of antisocial disorders [85, 86], so that cases and controls who are otherwise well matched may nevertheless significantly differ in IQ. We co-varied for FSIQ during our TBSS analyses to increase confidence that between group differences in FA are due to differences in conduct problems rather than IQ. Equally, there does not appear to be a simple relationship between IQ and FA in these tracts in adolescent boys (e.g. [87]).

Second, we did not find any correlations between FA and age in either group. This is in contrast to evidence of increased FA in adolescents who score highly on a scale of 'risk taking' [53]. A difference in sample size may explain these discrepant findings; therefore, future studies with larger sample sizes may reveal a relationship between age and WM in CD.

Third, it should be noted that methodological factors may have contributed to the increased FA values we detected. For example, DT-MRI derived outputs do not take into account complex WM organisation i.e. 'crossing fibres' [88, 89]. In the presence of multiple fibre orientations within the same voxel, the diffusion tensor provides only an average description of the real diffusion and this could make the interpretation of FA changes more difficult. For example, within the right corticospinal tract of Fig 1 (vii) there is an area that shows no significant FA difference flanked by two areas that do (corresponding to the corticospinal tract). It is possible either that the area showing no FA difference does not differ between groups, or, alternatively, that the two areas show increased FA only because there are fewer fibres crossing these portions of the cortical spinal tract.

However, crossing fibres cannot explain the behavioural associations we observed in our data, as within both groups of subjects the same regions were associated with behavioural scores. Nevertheless, possible methods for overcoming this limitation could be considered in the future by using tract specific indices that are not/less affected by the presence of crossing fibres. (see [90, 91]), and using the latest methods of dealing with this issue [92]

Fourth, while our groups did not significantly differ in self-reported alcohol and cannabis use it is widely noted that self-reported measures may be inaccurate. Furthermore, alcohol and substance use variables were coded for in a binary manner, which did not permit us to further control for these variables in our analyses. Future studies would benefit from assessing substance use quantitatively and obtaining objective measures of alcohol/substance use (e.g. using analysis of hair samples). However, given that FA changes in white matter associated with alcohol misuse tend to be diffuse reductions that affect multiple (mainly frontal) tracts suggests that substance misuse alone is unlikely to be driving our findings [93].

Last, it is important to note that while this study has identified correlations (i.e. associations) between brain structure and CD, it is not possible to clearly ascribe *causation*, define potential biological pathways, or rule out the influence of other factors on these neurodevelopmental outcomes. For example, data were not available that pertained to childhood trauma, negative family experiences, illnesses, and other events/neurochemical mechanisms that may influence brain development throughout infancy and childhood.

In summary, this study examined whole brain WM in boys with CD. Adolescent males with CD have significantly greater FA than controls in WM regions corresponding to the fronto-cerebellar circuit. There is preliminary evidence that variation in WM microstructure may be

dimensionally related to behaviour problems in some youngsters. These findings are consistent with the hypothesis that antisocial behaviour in young people is associated with abnormalities in WM ‘connectivity’ within the fronto-cerebellar network.

Supporting Information

S1 Dataset.

(SAV)

Acknowledgments

This work was generously funded by a private donation; together with infrastructure support from the Mortimer D and Theresa Sackler Foundation, the Medical Research Council (MRC, UK) AIMS Network (G0400061/69344, DGMM, principle investigator), an ongoing MRC funded study of brain myelination in neurodevelopmental disorders (G0800298/87573), and the NIHR Biomedical Research Centre for Mental Health at King’s College London, Institute of Psychiatry and South London & Maudsley NHS Foundation Trust.

Author Contributions

Conceived and designed the experiments: SS (first author) DM FD. Performed the experiments: SS (first author). Analyzed the data: SS (first author) FD SFW. Contributed reagents/materials/analysis tools: SS (first author) FD SFW. Wrote the paper: SS (first author) DM SS (fifth author) MCC NB QD.

References

1. American PA. Diagnostic and Statistical Manual of Mental Disorders Fourth Edition—Text Revision. 2000.
2. Olsson M. DSM diagnosis of conduct disorder (CD)—A review. *Nordic Journal of Psychiatry*. 2008;1–11.
3. Scott S, Knapp M, Henderson J, Maughan B. Financial cost of social exclusion: Follow up study of anti-social children into adulthood. *British Medical Journal*. 2001; 323:191–4. PMID: [11473907](#)
4. Kessler RC, Nelson CB, McGonagle KA, Edlund MJ, Frank RG, Leaf PJ. The epidemiology of co-occurring addictive and mental disorders: implications for prevention and service utilisation. *Am J Orthopsychiatry*. 1996; 66(1):17–31. PMID: [8720638](#)
5. Vloet TD, Konrad K, Huebner T, Herpertz S, Herpertz-Dahlmann B. Structural and functional MRI- findings in children and adolescents with antisocial behavior. *Behav Sci Law*. 2008; 26(1):99–111. doi: [10.1002/bsl.794](#) PMID: [18327828](#)
6. Gelhorn HL, Sakai JT, Price RK, Crowley TJ. DSM-IV conduct disorder criteria as predictors of antisocial personality disorder. *Compr Psychiatry*. 2007; 48(6):529–38. PMID: [17954138](#)
7. Fairchild G, Passamonti L, Hurford G, Hagan CC, von dem Hagen EAH, van Goozen SHM, et al. Brain structure abnormalities in early-onset and adolescent-onset conduct disorder. *Am J Psychiatry*. 2011; 168(6):624–33. doi: [10.1176/appi.ajp.2010.10081184](#) PMID: [21454920](#)
8. Huebner T, Vloet TD, Marx I, Konrad K, Fink GR, Herpertz SC, et al. Morphometric brain abnormalities in boys with conduct disorder. *J Am Acad Child Adolesc Psychiatry*. 2008; 47(5):540–7. doi: [10.1097/CHI.0b013e3181676545](#) PMID: [18356764](#)
9. Sterzer P, Stadler C, Poustka F, Kleinschmidt A. A structural neural deficit in adolescents with conduct disorder and its association with lack of empathy. *Neuroimage*. 2007; 37(1):335–42. PMID: [17553706](#)
10. Kruesi MJ, Casanova MF, Mannheim G, Johnson-Bilder A. Reduced temporal lobe volume in early onset conduct disorder. *Psychiatry Res*. 2004; 132(1):1–11. PMID: [15546698](#)
11. De Brito SA, Mechelli A, Wilke M, Laurens KR, Jones AP, Barker GJ, et al. Size matters: increased grey matter in boys with conduct problems and callous-unemotional traits. *Brain*. 2009; 132(Pt 4):843–52. doi: [10.1093/brain/awp011](#) PMID: [19293245](#)
12. Fahim C, He Y, Yoon U, Chen J, Evans AC, Perusse D. Neuroanatomy of childhood disruptive behavior disorders. *Aggress Behav*. 2011; 37:1–12.

13. Herpertz SC, Huebner T, Marx I, Vloet TD, Fink GR, Stoecker T, et al. Emotional processing in male adolescents with childhood-onset conduct disorder. *J Child Psychol Psychiatry*. 2008; 49(7):781–91. doi: [10.1111/j.1469-7610.2008.01905.x](https://doi.org/10.1111/j.1469-7610.2008.01905.x) PMID: [18598245](https://pubmed.ncbi.nlm.nih.gov/18598245/)
14. Jones AP, Laurens KR, Herba CM, Barker GJ, Viding E. Amygdala hypoactivity to fearful faces in boys with conduct problems and callous-unemotional traits. *Am J Psychiatry*. 2009; 166(1):95–102. doi: [10.1176/appi.ajp.2008.07071050](https://doi.org/10.1176/appi.ajp.2008.07071050) PMID: [18923070](https://pubmed.ncbi.nlm.nih.gov/18923070/)
15. Marsh AA, Finger EC, Mitchell DG, Reid ME, Sims C, Kosson DS, et al. Reduced amygdala response to fearful expressions in children and adolescents with callous-unemotional traits and disruptive behavior disorders.[see comment][erratum appears in *Am J Psychiatry*. 2008 Jul;165(7):920]. *Am J Psychiatry*. 2008; 165(6):712–20. doi: [10.1176/appi.ajp.2007.07071145](https://doi.org/10.1176/appi.ajp.2007.07071145) PMID: [18281412](https://pubmed.ncbi.nlm.nih.gov/18281412/)
16. Passamonti L, Fairchild G, Goodyer I, Hurford G, Hagan CC, Rowe JB, et al. Neural abnormalities in early-onset and adolescence-onset conduct disorder. *Arch Gen Psychiatry*. 2010; 67(7):729–38. doi: [10.1001/archgenpsychiatry.2010.75](https://doi.org/10.1001/archgenpsychiatry.2010.75) PMID: [20603454](https://pubmed.ncbi.nlm.nih.gov/20603454/)
17. Sterzer P, Stadler C, Krebs A, Kleinschmidt A, Poustka F. Abnormal neural responses to emotional visual stimuli in adolescents with conduct disorder. *Biol Psychiatry*. 2005; 57(1):7–15. PMID: [15607294](https://pubmed.ncbi.nlm.nih.gov/15607294/)
18. Rubia K, Smith AB, Halari R, Matsukura F, Mohammad M, Taylor E, et al. Disorder-specific dissociation of orbitofrontal dysfunction in boys with pure conduct disorder during reward and ventrolateral prefrontal dysfunction in boys with pure ADHD during sustained attention. *Am J Psychiatry*. 2009; 166(1):83–94. doi: [10.1176/appi.ajp.2008.08020212](https://doi.org/10.1176/appi.ajp.2008.08020212) PMID: [18829871](https://pubmed.ncbi.nlm.nih.gov/18829871/)
19. Decety J, Michalska KJ, Akitsuki Y, Lahey BB. Atypical empathic responses in adolescents with aggressive conduct disorder: a functional MRI investigation. *Biol Psychol*. 2009; 80(2):203–11. doi: [10.1016/j.biopsycho.2008.09.004](https://doi.org/10.1016/j.biopsycho.2008.09.004) PMID: [18940230](https://pubmed.ncbi.nlm.nih.gov/18940230/)
20. Craig MC, Catani M, Deeley Q, Latham R, Daly E, Kanaan R, et al. Altered connections on the road to psychopathy. *Mol Psychiatry*. 2009; 14(10):946–53. doi: [10.1038/mp.2009.40](https://doi.org/10.1038/mp.2009.40) PMID: [19506560](https://pubmed.ncbi.nlm.nih.gov/19506560/)
21. Horsfield MA, Jones DK. Applications of diffusion-weighted and diffusion tensor MRI to white matter diseases—a review. *NMR in biomedicine*. 2002; 15(7–8):570–7. PMID: [12489103](https://pubmed.ncbi.nlm.nih.gov/12489103/)
22. Beaulieu C. The biological basis of diffusion anisotropy. In: Johansen-Berg HB, T. E. J., editor. *Diffusion MRI: from quantitative measurement to in vivo neuroanatomy*. London: Elsevier; 2009.
23. Paus T. Growth of white matter in the adolescent brain: myelin or axon? *Brain Cogn*. 2010; 72:26–35. doi: [10.1016/j.bandc.2009.06.002](https://doi.org/10.1016/j.bandc.2009.06.002) PMID: [19595493](https://pubmed.ncbi.nlm.nih.gov/19595493/)
24. Sarkar S, Craig MC, Catani M, Dell'acqua F, Fahy T, Deeley Q, et al. Frontotemporal white-matter microstructural abnormalities in adolescents with conduct disorder: a diffusion tensor imaging study. *Psychol Med*. 2013; 43(2):401–11. doi: [10.1017/S003329171200116X](https://doi.org/10.1017/S003329171200116X) PMID: [22617495](https://pubmed.ncbi.nlm.nih.gov/22617495/)
25. Smith SM, Jenkinson M, Johansen-Berg H, Rueckert D, Nichols TE, Mackay CE, et al. Tract-based spatial statistics: Voxelwise analysis of multi-subject diffusion data. *Neuroimage*. 2006; 31:1487–505. PMID: [16624579](https://pubmed.ncbi.nlm.nih.gov/16624579/)
26. Sundram F, Deeley Q, Sarkar S, Daly E, Latham R, Craig M, et al. White matter microstructural abnormalities in the frontal lobe of adults with antisocial personality disorder. *Cortex*. 2012; 48(2):216–29. doi: [10.1016/j.cortex.2011.06.005](https://doi.org/10.1016/j.cortex.2011.06.005) PMID: [21777912](https://pubmed.ncbi.nlm.nih.gov/21777912/)
27. Hoppenbrouwer SS, Nazeri A, de Jesus DR, Stirpe T, Felsky D, Schutter DJLG, et al. White matter deficits in psychopathic offenders and correlation with factor structure. *PLoS ONE*. 2013; 8(8):8.
28. Zhang J, Zhu X, Wang X, Gao J, Shi H, Huang B, et al. Increased structural connectivity in corpus callosum in adolescent males with conduct disorder. *J Am Acad Child Adolesc Psychiatry*. 2014; 53(4):466–75. doi: [10.1016/j.jaac.2013.12.015](https://doi.org/10.1016/j.jaac.2013.12.015) PMID: [24655656](https://pubmed.ncbi.nlm.nih.gov/24655656/)
29. Passamonti L, Fairchild G, Fornito A, Goodyer IM, Nimmo-Smith I, Hagan CC, et al. Abnormal Anatomical Connectivity between the Amygdala and Orbitofrontal Cortex in Conduct Disorder. *PLoS ONE*. 2012; 7(11):e48789. doi: [10.1371/journal.pone.0048789](https://doi.org/10.1371/journal.pone.0048789) PMID: [23144970](https://pubmed.ncbi.nlm.nih.gov/23144970/)
30. Caron-Haney E, Caprihan A, Stevens MC. DTI-measured white matter abnormalities in adolescents with conduct disorder. *J Psychiatr Res*. 2014; 48(1):111–20. doi: [10.1016/j.jpsychires.2013.09.015](https://doi.org/10.1016/j.jpsychires.2013.09.015) PMID: [24139595](https://pubmed.ncbi.nlm.nih.gov/24139595/)
31. Finger EC, Marsh A, Blair KS, Majestic C, Evangelou I, Gupta K, et al. Impaired functional but preserved structural connectivity in limbic white matter tracts in youth with conduct disorder or oppositional defiant disorder plus psychopathic traits. *Psychiatry Res*. 2012; 202(3):239–44. doi: [10.1016/j.psychres.2011.11.002](https://doi.org/10.1016/j.psychres.2011.11.002) PMID: [22819939](https://pubmed.ncbi.nlm.nih.gov/22819939/)
32. Lenroot RK, Gogtay N, Greenstein DK, Wells EM, Wallace GL, Clasen LS, et al. Sexual dimorphism of brain developmental trajectories during childhood and adolescence. *Neuroimage*. 2007; 36(4):1065–73. PMID: [17513132](https://pubmed.ncbi.nlm.nih.gov/17513132/)
33. Zhang J, Gao J, Shi H, Huang B, Wang X, Situ W, et al. Sex differences of uncinate fasciculus structural connectivity in individuals with conduct disorder. *BioMed research international*. 2014; 2014.

34. Ingalhalikar M, Smith A, Parker D, Satterthwaite TD, Elliott MA, Ruparel K, et al. Sex differences in the structural connectome of the human brain. *Proceedings of the National Academy of Sciences*. 2014; 111(2):823–8.
35. Oldfield RC. The assessment and analysis of handedness: The Edinburgh inventory. *Neuropsychologia*. 1971; 9(1):97–113. PMID: [5146491](#)
36. Wechsler D. Wechsler Abbreviated Scale of Intelligence. Pearson Education, Inc; 1999.
37. Goodman R. The extended version of the strengths and difficulties questionnaire as a guide to child psychiatric cases and consequent burden. *Journal of child psychology and Psychiatry*. 1999; 40:779–99.
38. Frick PJ, Hare RD. The Antisocial Process Screening Version (ASPD). Multi-Health Systems Inc., Toronto, Canada. 2001.
39. Kaufman J, Birhamer B, Brent D, Rao U, Flynn C, Moreci P, et al. Schedule for Affective Disorders and Schizophrenia for school-age children—Present and Lifetime version (K-SADS-PL): initial reliability and validity data. *J Am Acad Child Adolesc Psychiatry*. 1997; 36:980–8. PMID: [9204677](#)
40. Forth AE, Kosson D, Hare RD. Hare Psychopathy Checklist: Youth Version (PCL:YV). Multi-Health Systems Inc., Toronto, Canada. 2003.
41. Finger EC, Marsh AA, Mitchell DG, Reid ME, Sims C, Budhani S, et al. Abnormal ventromedial prefrontal cortex function in children with psychopathic traits during reversal learning. *Arch Gen Psychiatry*. 2008; 65(5):586–94. doi: [10.1001/archpsyc.65.5.586](#) PMID: [18458210](#)
42. Jones DK, Williams SCR, Gasston D, Horsfield MA, Simmons A, Howard R. Isotropic resolution diffusion tensor imaging with whole brain acquisition in a clinically acceptable time. *Hum Brain Mapp*. 2002; 15:216–30. PMID: [11835610](#)
43. Leemans A, Jeurissen B, Sijbers J, Jones DK. ExploreDTI: a graphical toolbox for processing analyzing, and visualizing diffusion MR data. *Proceedings of the International Society for Magnetic Resonance in Medicine*. 2009; 17(2):3537.
44. Chang LC, Jones DK, Pierpaoli C. RESTORE: robust estimation of tensors by outlier rejection. *Magn Reson Med*. 2005; 53(5):1088–95. PMID: [15844157](#)
45. Smith A, Jenkinson M, Woolrich MW, Beckmann CF, Behrens TEJ, Johansen-Berg H, et al. Advances in functional and structural MR image analysis and implementation as FSL. *Neuroimage*. 2004; 23((S1)):208–19.
46. Catani M, Thiebaut de Schotten M. A diffusion tensor imaging tractography atlas for virtual in vivo dissections. *Cortex*. 2008; 44(8):1105–32. doi: [10.1016/j.cortex.2008.05.004](#) PMID: [18619589](#)
47. Mori S, Wakana S, van Zijl PCM, Nagae-Poetscher LM. MRI atlas of human white matter. Amsterdam: Elsevier; 2005.
48. Craig MC, Catani M, Deeley Q, Latham R, Daly E, Kanaan R, et al. Altered connections on the road to psychopathy. *Mol Psychiatry*. 2009; 14(10):946–53, 07. doi: [10.1038/mp.2009.40](#) PMID: [19506560](#)
49. Courchesne E, Karns CM, Davis HR, Ziccardi R, Carper RA, Tigue ZD, et al. Unusual brain growth patterns in early life in patients with autistic disorder. *Neurology*. 2001; 57:245–54. PMID: [11468308](#)
50. Cheung C, Chua S, Cheung V, Khong P, Tai K, Wong T, et al. White matter fractional anisotropy differences and correlates of diagnostic symptoms in autism. *Journal of Child and Adolescent Psychology and Psychiatry*. 2009; 50(9):1102–12.
51. Weinstein M, Ben-Sira L, Levy Y, Zachor DA, Itzhak EB, Artzi M, et al. Abnormal white matter integrity in young children with autism. Wiley Subscription Services, Inc., A Wiley Company; 2010.
52. Catani M, Thiebaut de Schotten M. Atlas of human brain connections. UK: Oxford University Press; 2012. 544 p.
53. Berns GS, Moore S, Capra CM, Berns GS, Moore S, Capra CM. Adolescent engagement in dangerous behaviors is associated with increased white matter maturity of frontal cortex. *PLoS ONE*. 2009; 4(8): e6773. doi: [10.1371/journal.pone.0006773](#) PMID: [19707512](#)
54. Deoni SCL, Mercure E, Blasi A, Gasston D, Thomson A, Johnson M, et al. Mapping infant brain myelination with magnetic resonance imaging. *J Neurosci*. 2011; 31(2):784–91. doi: [10.1523/JNEUROSCI.2106-10.2011](#) PMID: [21228187](#)
55. Paus T, Zijdenbos A, Worsley K, Collins DL, Blumenthal J, Giedd JN, et al. Structural maturation of neural pathways in children and adolescents: in vivo study. *Science*. 1999; 258:1908–11.
56. Berntson GG. Attack, grooming, and threat elicited by stimulation of the pontine tegmentum in cats. *Physiol Behav*. 1973; 11:91–7.
57. De Bellis MD, Narasimhan A, Thatcher DL, Keshavan MS, Soloff P, Clark DB. Prefrontal cortex, thalamus, and cerebellar volumes in adolescents and young adults with adolescent-onset alcohol use disorders and comorbid mental disorders. *Alcohol Clin Exp Res*. 2005; 29(9):1590–600. PMID: [16205359](#)

58. Nicolas JM, Fernandez-Sola J, Antunez RE, Cofan M, Cardenal C, Sacanella E, et al. High ethanol intake and malnutrition in alcoholic cerebellar shrinkage. *QJM*. 2000; 93(7):449–56. PMID: [10874054](#)
59. Pfefferbaum A, Sullivan EV, Mathalon H, Lim KO. Frontal lobe volume loss observed with magnetic resonance imaging in older chronic alcoholics. *Alcohol Clin Exp Res*. 1997; 21(3):521–9. PMID: [9161613](#)
60. Sullivan EV. Compromised pontocerebellar and cerebellothalamocortical systems: speculations on their contributions to cognitive and motor impairment in nonamnesic alcoholism. *Alcohol Clin Exp Res*. 2003; 27(9):1409–19. PMID: [14506401](#)
61. Cadoret RJ, Yates WR, Troughton E, Woodworth g, Stewart MA. Adoption study demonstrating two genetic pathways to drug abuse. *Arch Gen Psychiatry*. 1995; 52(1):42–52. PMID: [7811161](#)
62. Lynskey MT, Fergusson DM. Childhood conduct problems, attention deficit behaviors, and adolescent alcohol, tobacco, and illicit drug use. *J Abnorm Child Psychol*. 1995; 23(3):281–302. PMID: [7642838](#)
63. Ramnani N, Behrens TEJ, Johansen-Berg H, Richter MC, Pinski MA, Andersson JLR, et al. The evolution of prefrontal, inputs to the cortico-pontine system: diffusion imaging evidence from macaque monkeys and humans. *Cereb Cortex*. 2006; 16(6):811–8. PMID: [16120793](#)
64. Tomasch J. The numerical capacity of the human cortico-pontocerebellar system. *Brain Res*. 1969; 13(3):476–84. PMID: [5305681](#)
65. Schmahmann JD, Sherman JC. The cerebellar cognitive affective syndrome. *Brain Cogn*. 1998; 121:561–79.
66. Stoodley CJ, Schmahmann JD. Functional topography in the human cerebellum: a meta-analysis of neuroimaging studies. *Neuroimage*. 2009; 44(2):489–501. doi: [10.1016/j.neuroimage.2008.08.039](#) PMID: [18835452](#)
67. Turner BM, Paradiso S, Marvel CL, Pierson R, Boles Ponto LL, Hichwa RD, et al. The cerebellum and emotional experience. *Neuropsychologia*. 2007; 45:1331–41. PMID: [17123557](#)
68. Sacchetti B, Scelfo B, Strata P. Cerebellum and emotional behavior. *Neuroscience*. 2009; 162:756–62. doi: [10.1016/j.neuroscience.2009.01.064](#) PMID: [19409218](#)
69. Catani M, Jones DK, Daly E, Embiricos N, Deeley Q, Pugliese L, et al. Altered cerebellar feedback projections in Asperger syndrome. *Neuroimage*. 2008; 41:1184–91. doi: [10.1016/j.neuroimage.2008.03.041](#) PMID: [18495494](#)
70. Okugawa G, Nobuhara K, Minami T, Takase K, Sugimoto T, Saito Y, et al. Neural disorganization in the superior cerebellar peduncle and cognitive abnormality in patients with schizophrenia: a diffusion tensor imaging study. *Prog Neuropsychopharmacol Biol Psychiatry*. 2006; 30(8):1408–12. PMID: [16844275](#)
71. Klaas S, Friston KJ, Frith CD. Dysconnection in schizophrenia: from abnormal synaptic plasticity to failures of self-monitoring. *Schizophr Bull*. 2009; 35(3):509–27. doi: [10.1093/schbul/sbn176](#) PMID: [19155345](#)
72. Schutter DJG, Hofman D, Van Honk J. Fearful faces selectively increase corticospinal motor tract excitability: a transcranial magnetic stimulation study. *Psychophysiology*. 2008; 45(3):345–8. doi: [10.1111/j.1469-8986.2007.00635.x](#) PMID: [18221448](#)
73. Birbaumer N, Veit R, Lotze M, Erb M, Hermann C, Grodd W, et al. Deficient fear conditioning in psychopathy: a functional magnetic resonance imaging study. *Arch Gen Psychiatry*. 2005; 62(7):799–805. PMID: [15997022](#)
74. Deeley Q, Daly E, Surguladze S, Tunstall N, Mezey G, Beer D, et al. Facial emotion processing in criminal psychopathy. Preliminary functional magnetic resonance imaging study. *Br J Psychiatry*. 2006; 189:533–9. PMID: [17139038](#)
75. Kiehl KA, Smith AM, Hare RD, Mendrek A, Forster BB, Brink J, et al. Limbic abnormalities in affective processing by criminal psychopaths as revealed by functional magnetic resonance imaging. *Biol Psychiatry*. 2001; 50(9):677–84. PMID: [11704074](#)
76. Makris N, Kennedy DN, McInerney S, Gregory Sorensen A, Wang R, Caviness VSJ, et al. Segmentation of subcomponents within the superior longitudinal fascicle in humans: a quantitative, *in vivo*, DT-MRI study. *Cereb Cortex*. 2005; 15(6):854–69. PMID: [15590909](#)
77. Jang SH, Hong JH. The anatomical characteristics of superior longitudinal fasciculus 1 in human brain: diffusion tensor tractography study. *Neurosci Lett*. 2011; 506(1):146–8. doi: [10.1016/j.neulet.2011.10.069](#) PMID: [22085696](#)
78. Donnellan MB, Ge X, Wenk E. Cognitive abilities in adolescent-limited and life-course-persistent criminal offenders. *J Abnorm Psychol*. 2000; 109(3):396–402. PMID: [11016109](#)
79. Marcus DK, Lilienfeld SO, Edens JF, Poythress NG. Is antisocial personality disorder continuous or categorical? A taxonomic analysis. *Psychol Med*. 2006; 36(11):1571–81. PMID: [16836795](#)

80. Elovathingal TJ, Chugani HT, Behen ME, Juhasz C, Muzik O, Maqbool M, et al. Abnormal brain connectivity in children after early severe socioemotional deprivation: a diffusion tensor imaging study. *Pediatrics*. 2006; 117:2093–100. PMID: [16740852](#)
81. Choi J, Jeong BS, Rohan ML, Polcari AM, Teicher MH. Preliminary evidence for white matter tract abnormalities in young adults exposed to parental verbal abuse. *Biol Psychiatry*. 2009; 65:227–34. doi: [10.1016/j.biopsych.2008.06.022](#) PMID: [18692174](#)
82. Bengetsson SL, Nagy Z, Skare S, Forsman L, Forssberg H, Ullen F. Extensive piano practicing has regionally specific effects on white matter development. *Nat Neurosci*. 2005; 8(9):1148–50. PMID: [16116456](#)
83. Tang Y-Y, Lu Q, Geng X, Stein EA, Yang Y, Posner MI. Short-term meditation induces white matter changes in the anterior cingulate. *Proceedings of the National Academy of Sciences*. 2010; 107(35):15649–52.
84. Toritsuka M, Makinodan M, Kishimoto T. Social Experience-Dependent Myelination: An Implication for Psychiatric Disorders. *Neural Plas*. 2015; 2015:6.
85. Raine A, Moffitt TE, Caspi A, Loeber R, Stouthamer-Loeber M, Lynam D. Neurocognitive impairments in boys on the life-course persistent antisocial path. *J Abnorm Psychol*. 2005; 114(1):38–49. PMID: [15709810](#)
86. Goodman R, Simonoff E, Stevenson J. The impact of child IQ, parent IQ and sibling IQ on child behavioural deviance scores. *Journal of Child Psychology and Psychiatry*. 1995; 36(3):409–25. PMID: [7782405](#)
87. Wang Y, Adamson C, Yuan W, Altaye M, Rajagopal A, Byars AW, et al. Sex differences in white matter development during adolescence: a DTI study. *Brain Res*. 2012; 1478:1–15. doi: [10.1016/j.brainres.2012.08.038](#) PMID: [22954903](#)
88. Descoteaux M, Deriche M. Mapping neuronal fiber crossings in the human brain. *Biomedical Optics and Medical Imaging*. 2008.
89. Jones DK. Studying connections in the living human brain with diffusion MRI. *Cortex*. 2008; 44:936–52. doi: [10.1016/j.cortex.2008.05.002](#) PMID: [18635164](#)
90. Wolff JJ, Gu H, Gerig G, Elison JT, Styner M, Gouttard S, et al. Differences in white matter fiber tract development present from 6 to 24 months in infants with autism. *Am J Psychiatry*. 2012; 169(6):589–600. doi: [10.1176/appi.ajp.2011.11091447](#) PMID: [22362397](#)
91. Maier-Hein KH, Brunner R, Lutz K, Henze R, Parzer P, Feigl N, et al. Disorder-Specific White Matter Alterations in Adolescent Borderline Personality Disorder. *Biol Psychiatry*. 2013.
92. Dell'Acqua F, Simmons A, Williams SC, Catani M. Can spherical deconvolution provide more information than fiber orientations? Hindrance modulated orientational anisotropy, a true-tract specific index to characterize white matter diffusion. *Hum Brain Mapp*. 2013; 34(10):2464–83. doi: [10.1002/hbm.22080](#) PMID: [22488973](#)
93. Fortier CB, Leritz EC, Salat DH, Lindemer E, Maksimovskiy AL, Shepel J, et al. Widespread effects of alcohol on white matter microstructure. *Alcohol Clin Exp Res*. 2014; 38(12):2925–33. doi: [10.1111/acer.12568](#) PMID: [25406797](#)