



King's Research Portal

DOI:

[10.1016/j.jhep.2016.07.017](https://doi.org/10.1016/j.jhep.2016.07.017)

Document Version

Peer reviewed version

[Link to publication record in King's Research Portal](#)

Citation for published version (APA):

Grammatikopoulos, T., Sambrotta, M., Strautnieks, S., Foskett, P., Knisely, A. S., Wagner, B., Deheragoda, M., Starling, C., Mieli-Vergani, G., Smith, J., Genomics, U. O. W. C. F. M., Bull, L., & Thompson, R. J. (2016). Mutations in DCDC2 (doublecortin domain-containing protein 2) in neonatal sclerosing cholangitis. *Journal of Hepatology*, 65(6), 1179–1187. <https://doi.org/10.1016/j.jhep.2016.07.017>

Citing this paper

Please note that where the full-text provided on King's Research Portal is the Author Accepted Manuscript or Post-Print version this may differ from the final Published version. If citing, it is advised that you check and use the publisher's definitive version for pagination, volume/issue, and date of publication details. And where the final published version is provided on the Research Portal, if citing you are again advised to check the publisher's website for any subsequent corrections.

General rights

Copyright and moral rights for the publications made accessible in the Research Portal are retained by the authors and/or other copyright owners and it is a condition of accessing publications that users recognize and abide by the legal requirements associated with these rights.

- Users may download and print one copy of any publication from the Research Portal for the purpose of private study or research.
- You may not further distribute the material or use it for any profit-making activity or commercial gain
- You may freely distribute the URL identifying the publication in the Research Portal

Take down policy

If you believe that this document breaches copyright please contact librarypure@kcl.ac.uk providing details, and we will remove access to the work immediately and investigate your claim.

Accepted Manuscript

Mutations in *DCDC2* (doublecortin domain-containing protein 2) in neonatal sclerosing cholangitis

Tassos Grammatikopoulos, Melissa Sambrotta, Sandra Strautnieks, Pierre Foscett, A.S. Knisely, Bart Wagner, Maesha Deheragoda, Chris Starling, Giorgina Mieli-Vergani, Joshua Smith, University of Washington Center for Mendelian Genomics, Laura Bull, Richard J. Thompson

PII: S0168-8278(16)30342-7
DOI: <http://dx.doi.org/10.1016/j.jhep.2016.07.017>
Reference: JHEPAT 6194

To appear in: *Journal of Hepatology*

Received Date: 1 January 2016
Revised Date: 12 July 2016
Accepted Date: 12 July 2016

Please cite this article as: Grammatikopoulos, T., Sambrotta, M., Strautnieks, S., Foscett, P., Knisely, A.S., Wagner, B., Deheragoda, M., Starling, C., Mieli-Vergani, G., Smith, J., University of Washington Center for Mendelian Genomics, Bull, L., Thompson, R.J., Mutations in *DCDC2* (doublecortin domain-containing protein 2) in neonatal sclerosing cholangitis, *Journal of Hepatology* (2016), doi: <http://dx.doi.org/10.1016/j.jhep.2016.07.017>

This is a PDF file of an unedited manuscript that has been accepted for publication. As a service to our customers we are providing this early version of the manuscript. The manuscript will undergo copyediting, typesetting, and review of the resulting proof before it is published in its final form. Please note that during the production process errors may be discovered which could affect the content, and all legal disclaimers that apply to the journal pertain.



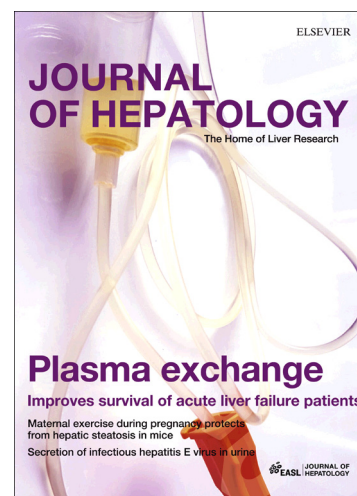

Mutations in *DCDC2* (doublecortin domain-containing protein 2) in neonatal sclerosing cholangitis

Tassos Grammatikopoulos^{1,2}, Melissa Sambrotta², Sandra Strautnieks³, Pierre Foscett³, A S Knisely^{3*}, Bart Wagner⁴, Maesha Deheragoda³, Chris Starling³, Giorgia Mieli-Vergani^{1,2}, Joshua Smith⁵, University of Washington Center for Mendelian Genomics⁵, Laura Bull⁶, Richard J Thompson^{1,2}

1. Paediatric Liver, GI & Nutrition Centre, King's College Hospital, London, UK
2. Institute of Liver Studies, Division of Transplantation Immunology and Mucosal Biology, King's College London, London, UK
3. Institute of Liver Studies, King's College Hospital, London, UK
4. Histopathology Department, Royal Hallamshire Hospital, Sheffield, UK
5. Department of Genome Sciences, University of Washington, Seattle, WA, USA
6. Liver Center Laboratory, Department of Medicine and Institute for Human Genetics, University of California San Francisco, CA, USA

Short title: Genetic cause of neonatal sclerosing cholangitis (43/45)

Corresponding author:

Dr Tassos Grammatikopoulos

Paediatric Liver, GI & Nutrition Centre

King's College Hospital,

Denmark Hill, London, SE5 9RS, UK

Tel: +44 20 3299 1162

Fax: +44 20 3299 4228

Email: t.grammatikopoulos@nhs.net

Word count: 5743 /6000 (including references, abstract)

Figures: 2 colour (8 panels)

1 greyscale (2 panels), 1 black & white

Tables: 2 main manuscript, 2 supplementary material

*Present affiliation: Institut für Pathologie, Medizinische Universität Graz, Auenbruggerplatz 25, A-8036 Graz, Österreich / Austria

Disclosures: none

List of abbreviations

ADPKD	Autosomal dominant polycystic kidney disease
ARPKD	Autosomal recessive polycystic kidney disease
ACALT	Acetylated alpha tubulin
BA	Biliary atresia
Ca ²⁺	Calcium
CHF	Congenital hepatic fibrosis
DCDC2	Doublecortin domain containing protein 2
DCX	Doublecortin gene family
ERCP	Endoscopic retrograde cholangiopancreatography
ERK	Extracellular signal-regulated kinase
GGT	γ -Glutamyltransferase
IFT	Intraflagellary transport system
KCH	King's College Hospital
LT	Liver transplantation
MAP	Microtubule-associated protein
MDR3	Multidrug resistance protein 3
MRCP	Magnetic resonance cholangiopancreatography
NPHP-RC	Nephronophthisis-related ciliopathies
NSC	Neonatal sclerosing cholangitis
PSC	Primary sclerosing cholangitis
TEM	Transmission electron microscopy
WES	Whole exome sequencing

Keywords: neonate; cholangiopathy; doublecortin domain-containing protein 2; ciliopathy; acetylated alpha tubulin

Author contributions

Tassos Grammatikopoulos: Initiated, designed, and performed study, and drafted manuscript

Melissa Sambrotta: Contributed to genetic analysis and manuscript

Sandra Strautnieks: Contributed to genetic analysis and manuscript

Pierre Fokkett: Contributed to genetic analysis and manuscript

AS Knisely: Funded study; initiated and supervised liver histopathologic study and contributed to manuscript

Bart Wagner: Contributed to liver electron microscopic study and manuscript

Maesha Deheragoda: Contributed to liver histopathologic study and manuscript

Chris Starling: Contributed to liver histopathologic study

Giorgina Mieli-Vergani: Initiated and supervised study and contributed to manuscript

Joshua Smith: Contributed to genetic analysis and manuscript

University of Washington Center for Mendelian Genomics: Contributed to genetic analysis

Laura Bull: Obtained funding, designed genetic study, contributed to genetic analysis and manuscript

Richard Thompson: Obtained funding, initiated, designed, and supervised study, and contributed to manuscript

Abstract

Background & Aims: Neonatal sclerosing cholangitis (NSC) is a severe neonatal-onset cholangiopathy commonly leading to liver transplantation (LT) for end-stage liver disease in childhood. Liver-biopsy findings histopathologically resemble those in biliary atresia (BA); however, in NSC extrahepatic bile ducts are patent, whilst in BA their lumina are obliterated. NSC is commonly seen in consanguineous kindreds, suggesting autosomal recessive inheritance.

Methods: From 29 NSC patients (24 families) identified, DNA was available in 24 (21 families). Thirteen (7 male) patients (12 families) of consanguineous parentage were selected for whole exome sequencing. Sequence variants were filtered for homozygosity, pathogenicity, minor allele frequency, quality score, and encoded-protein expression pattern.

Results: Four of 13 patients were homozygous and two were compound heterozygous for mutations in DCDC2, encoding doublecortin domain containing 2 (DCDC2), expressed in cholangiocyte cilia. Another 11 patients were sequenced: one (with one sibling pair) was compound heterozygous for DCDC2 mutations. All mutations were protein-truncating. In available liver tissue from patients with DCDC2 mutations, immunostaining for human DCDC2 and the ciliary protein acetylated alpha-tubulin (ACALT) showed no expression (n=6) and transmission electron microscopy found that cholangiocytes lacked primary cilia (n=5). DCDC2 and ACALT were expressed in NSC patients without DCDC2 mutations (n=22). Of the DCDC2, one patient died awaiting LT; five came to LT, of whom one died 2 years later. The other 4 are well.

Conclusion: Among 24 NSC patients with available DNA, 7 had mutations in DCDC2 (6 of 19 families). NSC patients in substantial proportion harbour mutations in DCDC2. Their disease represents a novel liver-based ciliopathy.

Lay summary: Neonatal sclerosing cholangitis (NSC) is a rare genetic form of liver disease presenting in infancy. Through Next Generation Sequencing we identified mutations in the gene encoding for doublecortin domain containing 2 (DCDC2) protein in a group of NSC children. DCDC2 is a signalling and structural protein found in primary cilia of cholangiocytes. Cholangiocytes are the cells forming the biliary system which is the draining system of the liver.

Introduction

Neonatal sclerosing cholangitis (NSC) is a rare form of severe liver disease first reported in 8 children presenting in early infancy with jaundice, hepatosplenomegaly, pale stools, and high serum γ -glutamyltransferase activity (GGT) [1]. Ductular proliferation, moderate portal-tract inflammation, and fibrosis were found at liver biopsy. Percutaneous cholangiography confirmed intrahepatic cholangiopathy in all; 2 had earlier undergone laparotomy to exclude biliary atresia (BA). Most developed biliary cirrhosis. Three patients were born to consanguine parents, suggesting recessive inheritance. The term NSC was first used for high-GGT neonatal-onset cholangiopathy in another consanguine sibling pair. Biliary cirrhosis required liver transplantation (LT) for survival [2]. A distinct hepatorenal disorder was later suggested in 2 siblings with renal disease, high GGT activity, and, on endoscopic retrograde cholangiopancreatography (ERCP) and liver biopsy, early-onset changes like those of primary sclerosing cholangitis [3]. Cholangiopathy in children has been attributed to immune dysregulation (autoimmune sclerosing cholangitis, immunodeficiency or Langerhans cell histiocytosis [4]) and to single-gene disorders (deficiency of multidrug associated protein 3 (MDR3), encoded by *ABCB4* [5], claudin-1 deficiency [6] or Kabuki syndrome [7, 8]); as with BA, it also may have multiple different causes [9].

The aim of this study was to identify genes mutated in NSC patients seen at King's College Hospital [10]. We describe the clinical and laboratory features, presentation, and disease progression of NSC in these patients; the process and results of whole exome sequencing (WES) in a subgroup of these patients, with Sanger-sequencing confirmation of candidate-gene mutations and selective sequencing of candidate genes, when possible, in the remaining patients; and the findings within liver and biliary tract on immunohistochemical assessment of encoded-protein and comparison-protein expression as well as on ultrastructural study.

Patients and Methods

Patients

The diagnosis of NSC was assigned to 29 patients (24 families) whose disorder clinically presented during infancy; who had cholestasis with elevated GGT; and in whom cholangiopathy was demonstrated on histopathologic study or imaging. Exclusion criteria were evidence of ichthyosis-like skin lesions, extrahepatic abnormalities suggesting Alagille syndrome, mutations in *ABCB4*, or immune dysregulation. Patients had normal serum immunoglobulin values (IgM, IgG, IgA), lacked demonstrable autoantibodies (anti-nuclear, -

smooth muscle, -liver – kidney microsome, -mitochondrial, -gastric parietal cell), and had normal complement levels (C3 / C4).

Histologic features of cholangiopathy and cholestasis, present in all available specimens (28 patients), included porto-septal bridging fibrosis, ductular reaction, hepatocellular metallothionein deposits, and intralobular bile-pigment accumulations (Figure 1A). MDR3 expression was demonstrated immunohistochemically (Figure 1F, inset) in all specimens. Radiological features included irregular dilatation and strictures in intrahepatic or extrahepatic bile ducts, consistent with a cholangiopathy.

Stored blood or DNA was available in 24 patients (19 families). Blood was retrieved for WES from the Paediatric Liver Centre biobank for 13 children (12 families) chosen for parental consanguinity and availability of DNA suitable for next generation sequencing (supplementary information, Table S1). The remaining 11 patients subsequently underwent Sanger sequencing of *DCDC2*. Parental or patient consent had previously been obtained for research investigation in accordance with institutional guidelines. Ethical-review committee approval for this specific study was obtained, with samples anonymised before use.

Whole Exome Sequencing

WES was undertaken using the Roche Nimblegen SeqCap EZ Human Exome Library v2.0, as per manufacturer's protocol. Initial analysis focused on finding variants distributed in a pattern consistent with autosomal-recessive disease inheritance. WES to permit cataloguing of genetic variation in patients followed published protocols [11]. Variants were annotated with Variant Effect Predictor and loaded into Gemini software [12]. Variants with minor-allele frequency > 1% in the 1000 Genome or the Exome Sequencing Project data were excluded, as were intergenic variants and variants that were flagged as low quality or potential false-positives (quality scores ≤ 30 ; long homopolymer runs > 5; low quality by depth < 5; occurrence within a cluster of single-nucleotide polymorphisms). Variants of interest (see above) were prioritised for biological relevance.

Sanger sequencing

Sanger sequencing confirmed variants identified by WES in the first set of patients. Forward and reverse primers were designed and annealing temperatures were set for genes of interest (Supplementary information, Table S2). PCR amplification and sequencing reactions were performed using standard protocols [13, 14].

Histopathologic and ultrastructural studies

Archival formalin-fixed, paraffin-embedded liver-biopsy or hepatectomy materials obtained for clinical diagnosis were available from 12 of the 13 patients in whom WES was conducted. For each patient, tissue sections were cut at 4 μ m and stained with haematoxylin-eosin and with orcein. To exclude MDR3 deficiency, parallel sections were immunostained with P311-26, a monoclonal antibody against MDR3 (Alexis Biochemicals ALX-801-028, Nottingham, UK); as a control, parallel sections also were immunostained with M2-III-6, a monoclonal antibody against a homologous bile-canalculus transporter, human multidrug resistance-associated protein 2 (Alexis Biochemicals ALX-801-016-C250). Sections also were immunostained using a mouse anti-human DCDC2 monoclonal antibody (Santa Cruz / Insight Biotechnology, Wembley, UK; DCDC2 [C4], sc-166051, recognizing C-terminus amino-acid residues 331-476; 1:50 dilution, 10 minutes pre-treatment at pH9) with BondMax reagents and automated equipment (Leica Microsystems, Milton Keynes, UK). For comparison purposes, hepatobiliary marking for DCDC2 expression in control patients with cholestasis (BA, alpha-1-antitrypsin storage disorder, primary sclerosing cholangitis, primary biliary cirrhosis, Wilson disease) and in tissue from patients without cholestasis also was assessed. To identify primary cilia, parallel sections were immunostained using a mouse monoclonal antibody against acetylated alpha tubulin (ACALT; Sigma-Aldrich (Gillingham, Dorset, UK); clone 6-11B-1; 1:6,000 dilution, epitope unmasked by heating at 100°C for 20 minutes in citrate buffer at pH6).

Liver material from 5 probands, primarily fixed in paraformaldehyde / glutaraldehyde, either at bedside on sampling or on retrieval from -80°C storage, was post-fixed (OsO₄) and embedded in resin. Ultrathin sections stained with uranyl acetate / lead citrate were evaluated by transmission electron microscopy (TEM), with particular attention to cholangiocytes. NSC cases with no DCDC2 mutations, and other cholestatic disorders as described above, were used as controls for ultrastructural studies.

Results

Demographics

Twenty-nine children (15 male) from 24 families met inclusion criteria (Table 1 & supplementary Table S1). Parental consanguinity was identified in 16 patients from 12 families. Ethnic background was Arab (8 cases), European (11), and South Asian (9), with mixed ancestry in 1 child. Five patients underwent no genetic testing due to lack of DNA.

Clinical features, disease course, and investigations

Most patients presented in their first year of life with a median age of 6 weeks [range, 1-57]. Patient 19, who was asymptomatic, was identified (raised liver enzymes) aged 4 years through family screening. Patient 28 had been ill for an undefined period when, aged 5 years, medical attention was sought due to jaundice and pale stools (Table 1 & supplementary Table S1).

Presenting features were jaundice (27), pale stools (10), hepatomegaly (1), coagulopathy (3), gastrointestinal bleeding (3), ascites (2), and splenomegaly (9); some patients manifested disease in more than one way. Median values [and ranges] for serum bilirubin were 111 $\mu\text{mol/l}$ [5-250], GGT 435 IU/l [148-1,120], alkaline phosphatase 694 IU/l [215-1,200], aspartate aminotransferase 179 IU/l [35-482], and albumin 36 g/l [25-48]. ERCP was performed in 15 patients and magnetic resonance cholangiopancreatography (MRCP) in one. Bile duct changes varied. Attenuation and irregular strictures of the common bile duct were usual, with clubbed and irregular smaller ducts, segmental dilatation and stricturing anywhere from common hepatic duct to third-order ducts (Figure 2). Gallbladders were normal. No patient had cholelithiasis.

Liver biopsy was performed at KCH in 25 patients. Liver-biopsy material obtained elsewhere from 3 patients was reviewed at KCH. Patient 29 underwent cholecystojejunostomy aged 18 years for persistent cholestasis. Percutaneous transhepatic cholangiography at age 21 years showed no obstruction; however, biliary emptying was delayed. ERCP a year later showed papillary stenosis and sphincterotomy was performed, without relief. In view of persistent cholestasis, she underwent LT aged 23 years.

Extrahepatic disease was recorded in 5 patients. Three patients (1, 6, and 12) developed renal disease. Patient 1 suffered subarachnoid haemorrhage from a posterior cerebral artery aneurysm, which was clipped at age 12 years. She had previously required splenic embolization twice for thrombocytopenia ascribed to portal hypertension and underwent splenectomy aged 13 years. End-stage liver disease developed, as did end-stage renal disease requiring dialysis. She died aged 16 years from a catastrophic oesophageal variceal haemorrhage. Patient 6 developed hepatorenal syndrome type 2 before LT; this resolved, with restoration of normal renal function, after LT. Patient 12 developed end-stage renal failure and 2 years after LT underwent a living-related-donor renal transplant aged 4 years. Her explanted kidney showed thrombotic microangiopathic changes possibly related to her immunosuppression with no cystic changes or features suggestive of nephronophthisis. Patient 11 had Prader-Willi syndrome. Patient 2 developed hepatopulmonary syndrome, fully reversed after LT. No history of intellectual impairment, neurologic dysfunction,

sensorineural hearing loss, dysmorphism, osteochondrodysplasia, or other renal disease was recorded.

In all, 16 patients (55%) underwent LT and 2 died of end-stage liver disease whilst awaiting LT. Two patients died after LT, one of unknown causes while in her native country and the other from complications of end-stage renal disease. Liver graft function was unremarkable in both. Overall mortality was 14%. Patients had a median follow-up of 12 years [range, 2-34].

DNA sequencing

WES in 13 patients identified a total of 998 homozygous or compound-heterozygous variants in 310 genes inherited in an autosomal recessive mode. Genes were categorized by number of patients in whom homozygous variations were identified. In 64 genes 2 or more patients had homozygous mutations. Genes with homozygous variants were filtered further based on predicted impact of mutation, prioritising any protein-truncating mutations through the introduction of a stop codon directly or downstream via frameshift changes. Such mutations were found in 24 genes. These were investigated individually, with priority based on liver tissue expression recorded in GeneCards (<http://www.genecards.org>) and Online Mendelian Inheritance in Man (OMIM; <http://www.omim.org>). Eight genes exhibited homozygous variation in 3-patient groups and copy number variant analysis was undertaken. Compound heterozygous changes were also investigated in these candidate genes.

Six (of 13) patients had mutations in *DCDC2* (OMIM #605755), encoding doublecortin domain containing protein 2 (DCDC2). Four patients had homozygous changes (2 frameshift, 2 stop codon) and 2 patients had compound heterozygous changes (2 frameshift, 1 stop codon). All mutations were therefore predicted to be protein truncating (Table 2). Sanger sequencing of *DCDC2* in patient 7, an affected sibling of patient 4, found the same mutations in exons 4 and 7 as those identified by WES in her sister. Sanger sequencing of *DCDC2* in the remaining 10 NSC patients (8 families), numbered 15-24 in the supplementary material table, found no mutations. In the parents of patient 5, Sanger sequencing confirmed heterozygous status in the father (c.123_124delGT) and mother (c.890T>A). DNA was not available from any other parents. WES data (not shown) however, showed quite convincingly that no patient was hemizygous rather than homozygous for a given *DCDC2* mutation.

Histopathologic and ultrastructural studies

On biopsy at presentation in patients aged eight months or less, varying degrees of portal-tract fibrosis without oedema were found. Numbers of bile-duct profiles were increased in interlobular portal tracts, with occasional intraductal bile plugs (Figure 1A). Persistence of the ductal plate was identified in two patients (Patients 3 and 7). Two patients were biopsied at later time points (Patient 7 at nine years and Patient 5 at six years). Their specimens demonstrated paucity of interlobular bile ducts and mild portal tract fibrosis. At hepatectomy, however, portal tracts deficient in portal-venule radicles were broadened by fibrosis. Biliary-pattern cirrhosis with parenchymal extinction was found in the periphery. Small septal bile ducts and interlobular bile ducts often were lacking (Figure 1C). Concentric periductal lamellar fibrosis was seen focally, as were disarray and atrophy of ductal epithelium. Hepatocytes, Kupffer cells, and canaliculi contained accumulations of bile pigment, particularly in subcapsular regions. Juxtaseptal hepatocytes contained metallothionein deposits. Large septal bile ducts and hilar bile ducts were preserved, with varying dilatation (Figure 1B). In no specimens were biliary hamartomata (von Meyenburg complexes) identified; however, ectasia of large ducts in some patients suggested Caroli-disease-like changes. MDR3 was normally expressed in all patients (Figure 1F, inset).

In control material, DCDC2 was generally expressed by cuboidal cholangiocytes (neocholangioles, interlobular bile ducts, small septal bile ducts), but only faint focal marking was seen in columnar cholangiocytes (large septal bile ducts, hilar bile ducts, extrahepatic biliary tract with gallbladder). Similar findings were observed in liver material from the NSC patients with no *DCDC2* mutations (Figure 1E). However, in patients with proven *DCDC2* mutation, no expression of DCDC2 was found at any site (Figure 1D), consistent with absence of the protein.

Immunostaining for the primary-cilium protein ACALT, conducted to assess presence or absence of primary cilia at cholangiocytes, found good expression in small interlobular ducts as well as in larger septal and perihilar bile ducts (Figure 3C, inset). In *DCDC2*-mutated probands, however, ACALT expression was entirely absent in septal and perihilar bile ducts, with only very focal and irregular expression in interlobular bile ducts (Figures 3C, 3D). The findings suggested absence of normally constituted primary cilia in association with *DCDC2* mutation.

In control tissue examined by TEM, primary ciliary structures were identified within interlobular bile ducts and neocholangioles (Figure 3B; green arrow). In the 5 probands with tissue available for TEM, lobular cytoplasmic necrosis, dilatation of canalicular lumina with amorphous bile, blunting of microvilli, and cytoplasmic blebbing into the canalicular lumen

were seen. Coarsely granular “Byler bile”, tight-junction abnormalities, and cholangiocellular primary cilia were not identified (Figure 3A).

Discussion

Neonatal sclerosing cholangitis is a rare and severe form of cholangiopathy. Among our 29 patients, 4 died in childhood (14%). More than half (18) developed end-stage liver disease as children, with LT performed in 16. Liver disease like that of NSC has not recurred after LT.

Utilising WES, we identified mutations in *DCDC2* (OMIM #605755) in a subgroup of NSC patients. The encoded protein, DCDC2, is part of the microtubule structure involved in ciliary function. *DCDC2* belongs to the doublecortin gene family, the first identified member of which is *DCX* (OMIM #300067). Mutations in *DCX*, located at Xq23, are associated with subcortical band heterotopia in females and lissencephaly in males [15]. In humans and mouse 11 paralogs in the *DCX*-repeat gene family have been described [16]. *Dcdc2* knockout mice exhibit multiply disrupted development in memory capacity and phonological processing as well as bile duct proliferation and liver fibrosis [17, 18].

Five different mutations in *DCDC2* (3 frameshift, 2 introducing premature stop codons; all protein-truncating) were identified in 7 NSC patients, with variants found in exons 1, 4, 5, 6, and 7. The *DCDC2* locus contains an antisense transcript, *KAAG1* (or *RU2AS*), on the opposite DNA strand. Six of 7 mutations are predicted to have no effect on this transcript. Only 1 of the 7 mutations was present in the antisense transcript. That our patients’ phenotype is the consequence of mutational effects on this other transcript, rather than on that of *DCDC2*, thus seems highly unlikely.

Patients 2 – 5 and 7 underwent LT (with living-related donation in patient 3) for cholestasis and severe pruritus at mean age 14 years [range, 10-15]. Patient 4 died suddenly, of unknown causes, 2 years after LT. Patients 2, 3, and 6 are well, with good graft function. Median follow-up from presentation in these 5 patients is 16 years [range, 6-24]. Patient 1 died awaiting LT. How disease has evolved in patient 5, not followed at KCH, is not known.

In 2 of the 6 families with NSC and *DCDC2* mutation, the parents acknowledged consanguinity. The other 5 patients were all Greek; however, the parents in their 4 families came from different parts of Greece, and all sets of Greek parents denied consanguinity.

Among the patients with *DCDC2* mutation and NSC, only patient 7 had liver cysts; two, described as “small”, were found in preparation for LT. Renal ultrasonography during LT assessment in 6 patients (1 – 4, 6, 7) found only one cyst, 18 mm in diameter, in the right kidney of patient 4. Renal function was normal at listing for LT in all 6 patients. Patient 2

was assessed by cystatin C (0.73 mg/l, n.v. < 1.00 mg/l) and patients 1, 3, 4, 6, and 7 had normal age corrected glomerular filtration rate with a median of 103 ml/min/1.73m² [range, 92-111). Whilst awaiting LT, patient 1 subsequently developed end-stage renal disease that required dialysis. To date no further renal disease has appeared in the *DCDC2*-mutated patients.

In our patients with *DCDC2*-associated NSC, immunohistochemical study found a complete lack of expression of *DCDC2*. Features at hepatectomy resembled those of congenital hepatic fibrosis centrally and those of sclerosing cholangitis peripherally. Of interest is that in our patients, interlobular and small septal bile ducts (normally lined by cuboidal cholangiocytes, which express *DCDC2* uniformly and well) first proliferated and then were lost, whilst bile ducts in larger septa and at the hilum (normally lined by columnar cholangiocytes, which express *DCDC2* only weakly and focally) were preserved. Furthermore, some patients, at hepatectomy, exhibited changes that suggested the ductal plate malformation. Models of *DCDC2* function that accommodate these observations remain to be developed. Studies of *ACALT* expression identified parallel loss of both *ACALT* and *DCDC2* expression in *DCDC2*-mutated patients but not in other NSC patients. On ultrastructural study, cholangiocytes lacked primary cilia, unlike cholangiocytes in other cholestatic disorders with patent biliary-tract lumina [19, 20]. These findings indicate that primary cilia fail to develop normally when biallelic protein-truncating mutation in *DCDC2* is present. How loss of ciliary integrity predisposes to inflammation and cholestasis, with the phenotype of neonatal-onset cholangiopathy, is at present unclear [21]. We suggest that the absence of *DCDC2* may be implicated either in the formation of “cytotoxic” bile or in dysregulation of the cholangiocyte’s homeostatic mechanisms, perhaps via Wnt signalling [17].

Cilia are structures enclosed by the plasma membrane of eukaryotic cells. They are divided into motile cilia such as those of respiratory and genital-tract mucosa and primary cilia (also known as sensory cilia) such as those of cholangiocytes [22]. Specialised cilia also exist, such as the kinocilia of neuroepithelium (see below). Each primary cilium consists of a microtubule-based axoneme and a basal body – a centriole-based microtubule centre from which the axoneme is derived. Primary cilia, when compared to motile cilia, have the basic structure of the 9+0 microtubule arrangement. However, they lack the inner and outer dynein arms and radial spokes of motile cilia, and consequently are non-motile.

Cholangiocyte cilia were first identified in mice in 1963 [23]. Their main function, through utilization of different sensory molecules, is threefold. Firstly, they can detect alterations in bile flow in the biliary-tract lumen via the receptors polycystin 1 & 2; changes in bile flow cause cilia to bend. This stimulus is transduced by polycystins, which form a functional

complex that allows calcium ions to enter the cholangiocyte, affecting its function. Secondly, they sense bile composition via purinoreceptors such as P2Y and via interactions with the small extracellular vesicles known as exosomes. P2Y receptors, which are expressed at the cholangiocyte apical membrane and on cilia, are stimulated by specific nucleotide concentrations in bile. Their activation influences cell proliferation and secretion. Exosomes are involved in intercellular communication. They attach themselves to cholangiocyte cilia; this attachment affects the extracellular signal-regulated kinase signalling pathway and influences cell proliferation [24, 25]. Thirdly, cilia act as osmotic sensors. As bile traverses the biliary tract, its osmolality alters due to absorption of bile acids and glucose, or to secretion of bicarbonate ions and water. Transient receptor potential vallinoid type 4 channels regulate intracellular ionised-calcium concentrations in response to changes in osmolality and biliary secretion, with increased cholangiocyte proliferation [26].

DCDC2 has been identified as a candidate gene for dyslexia [27]. *DCDC2* is highly expressed in the central nervous system throughout foetal and adult life. It is also present in other organs, including the liver. *DCDC2* contains two doublecortin domains, previously described in *DCX*. These domains are microtubule-binding modifiers. Microtubules are involved in cytoskeletal structure, cell movement and division, and intracellular transport. They are a key component of the internal structure of cilia. Microtubule-associated proteins (MAPs) have a regulatory role mediated via binding to microtubules in a nucleotide-independent process [28]. *DCDC2*, a known MAP, has the potential to interfere with tubulin binding and microtubule polymerisation, and accordingly with development of normal ciliary structure [28], as suggested by the lack of *ACALT* in our *DCDC2*-mutated patients. Ciliary proteins are synthesized in the cytoplasm and endoplasmic reticulum and transported within the cilium via the intraflagellary transport system, which is important in multiple ciliary functions. This system, composed of 20 proteins, relies on kinesin-2 or dynein 2/1b. It operates along microtubules. MAPs such as *DCDC2* affect its operation [29]. *DCDC2*, as a MAP, is localised at the ciliary axoneme, where it interacts with both the sonic hedgehog and the Wnt signalling pathways [17, 29-31].

Disorders associated with variants in *DCDC2* have been described. A homozygous point mutation in *DCDC2* (c.1271A>C, p.Gln424Pro) was reported in a Tunisian family with non-syndromic autosomal recessive hearing loss [10]. Immunofluorescence studies in rat inner ear neuroepithelial tissue found that *Dcdc2* localized to the primary cilia of nonsensory supporting cells and the kinocilia of sensory hair cells (a type of cilium on the apex of hair cells located in the sensory epithelium of the vertebrate inner ear), with increased density

toward the tip. They also demonstrated that *DCDC2* mutation could deregulate kinociliary axoneme length and stability with consequent loss of cell function[10].

Nephronophthisis-related ciliopathies (NPHP-RC) are associated with mutations in a variety of genes [32-39]. A recent study of 100 consanguine patients with NPHP-RC identified a homozygous truncating mutation in *DCDC2* (the same as that in our patient 1) in a single patient who also had liver disease. High-throughput exon sequencing of DNA from another 800 NPHP-RC families in the study found compound heterozygosity for two mutations in *DCDC2*, a frameshift mutation (the same as that in our patient 6) and a splice site mutation (c.349-2A>G), in a single patient with hepatic fibrosis but no renal disease up to age of 9 years. Whilst no specific liver phenotype-genotype correlations were found in the patients studied, hepatic portal fibrosis and bile duct proliferation were documented in *Dcdc2* knockout mice; in addition, interaction between *DCDC2* and Wnt signaling was confirmed in IMCD3 and NIH3T3 cell culture, as was localisation of *DCDC2* in the ciliary axoneme and mitotic spindle fibres [17].

Hepatorenal fibrocystic diseases, commonly known as ciliopathies, include autosomal-dominant and -recessive polycystic kidney diseases [40, 41] and Joubert [42], Jeune [43], Bardet-Biedl [44], Meckel-Gruber [45], and oro-facial-digital syndromes [46]. Liver manifestations have been described in congenital hepatic fibrosis, Caroli disease, Jeune and Caroli syndromes [43, 47, 48], and polycystic liver disease [49], with gene mutations confirmed in a proportion of affected patients [50]. Based on our data, a subset of NSC should be included among the ciliopathies.

In our patients with *DCDC2* mutations, only one manifested chronic renal disease, although another had a small renal cyst and another suffered transient renal impairment during an episode of liver failure. Other features of hepatorenal ciliopathies, such as osteochondrodysplasia or multiorgan cystic change, were not observed, and central nervous system dysfunction or hearing loss – potential concerns, given the pattern of *DCDC2* expression in early life and observations noted above – were not recognised. Our identification of *DCDC2* mutations in NSC patients, mostly without renal involvement, suggests a distinct type of ciliopathy.

Of particular interest in *DCDC2* deficiency is that biliary-tract inflammation, with scarring and cholestasis, predominates clinically. This is not the case in other hepatorenal ciliopathies. The predominance of liver disease over kidney disease in patients with mutations in *DCDC2* highlights differences in the function of primary cilia between the two organs. The mechanisms underlying these differences remain to be determined. Stimuli generated by

alterations of bile composition in the proximal biliary tract, and of urine composition in tubuloglomerular structures, could potentially direct different microtubular responses, with organ-specific, distinct phenotypes, such as that described in our probands. In the liver, we can only speculate on whether impairment of DCDC2-mediated function alters bile composition, making bile more damaging, or lowers cholangiocyte defences against normal bile. However, study of bile-mediated injury pathways could improve our understanding of NSC as well as of other early onset cholangiopathies, such as biliary atresia (in which indeed ciliary abnormalities are described)[19, 20]. We anticipate that study of DCDC2 function and dysfunction will provide insights into cholangiocyte biology and regulation of normal bile flow.

Acknowledgements

Funding for this project included NIH R01 DK094828 to L.N.B. and R.J.T., the UCSF-King's College Health Partners Faculty Fellowship Travel Grant (UCSF Academic Senate) to L.N.B., and NIH U01 DK062500 to P. Rosenthal, as well as a gift of funds from A.S. Knisely. WES was undertaken by the University of Washington Center for Mendelian Genomics (UW CMG) and was funded by the National Human Genome Research Institute and the National Heart, Lung and Blood Institute grant 1U54HG006493 to Drs. Debbie Nickerson, Jay Shendure, and Michael Bamshad.

REFERENCES

1. Amedee-Manesme O, Bernard O, Brunelle F, Hadchouel M, Polonovski C, Baudon JJ, Beguet P, et al. Sclerosing cholangitis with neonatal onset. *J Pediatr* 1987;111:225-229.
2. Baker AJ, Portmann B, Westaby D, Wilkinson M, Karani J, Mowat AP. Neonatal sclerosing cholangitis in two siblings: a category of progressive intrahepatic cholestasis. *J Pediatr Gastroenterol Nutr* 1993;17:317-322.
3. Bogert PT, LaRusso NF. Cholangiocyte biology. *Curr Opin Gastroenterol* 2007;23:299-305.
4. Mieli-Vergani G, Vergani D. Sclerosing cholangitis in the paediatric patient. *Best Pract Res Clin Gastroenterol* 2001;15:681-690.
5. de Vree JM, Jacquemin E, Sturm E, Cresteil D, Bosma PJ, Aten J, Deleuze JF, et al. Mutations in the MDR3 gene cause progressive familial intrahepatic cholestasis. *Proc Natl Acad Sci U S A* 1998;95:282-287.

6. Hadj-Rabia S, Baala L, Vabres P, Hamel-Teillac D, Jacquemin E, Fabre M, Lyonnet S, et al. Claudin-1 gene mutations in neonatal sclerosing cholangitis associated with ichthyosis: a tight junction disease. *Gastroenterology* 2004;127:1386-1390.
7. Ewart-Toland A, Enns GM, Cox VA, Mohan GC, Rosenthal P, Golabi M. Severe congenital anomalies requiring transplantation in children with Kabuki syndrome. *Am J Med Genet* 1998;80:362-367.
8. van Haelst MM, Brooks AS, Hoogeboom J, Wessels MW, Tibboel D, de Jongste JC, den Hollander JC, et al. Unexpected life-threatening complications in Kabuki syndrome. *Am J Med Genet* 2000;94:170-173.
9. Davenport M, Kerkar N, Mieli-Vergani G, Mowat AP, Howard ER. Biliary atresia: the King's College Hospital experience (1974-1995). *J Pediatr Surg* 1997;32:479-485.
10. Grati M, Chakchouk I, Ma Q, Bensaid M, Desmidt A, Turki N, Yan D, et al. A missense mutation in DCDC2 causes human recessive deafness DFNB66, likely by interfering with sensory hair cell and supporting cell cilia length regulation. *Hum Mol Genet* 2015.
11. Smith JD, Hing AV, Clarke CM, Johnson NM, Perez FA, Park SS, Horst JA, et al. Exome sequencing identifies a recurrent de novo ZSWIM6 mutation associated with acromelic frontonasal dysostosis. *Am J Hum Genet* 2014;95:235-240.
12. Paila U, Chapman BA, Kirchner R, Quinlan AR. GEMINI: integrative exploration of genetic variation and genome annotations. *PLoS Comput Biol* 2013;9:e1003153.
13. Sambrotta M, Strautnieks S, Papouli E, Rushton P, Clark BE, Parry DA, Logan CV, et al. Mutations in TJP2 cause progressive cholestatic liver disease. *Nat Genet* 2014;46:326-328.
14. Strautnieks SS, Bull LN, Knisely AS, Kocoshis SA, Dahl N, Arnell H, Sokal E, et al. A gene encoding a liver-specific ABC transporter is mutated in progressive familial intrahepatic cholestasis. *Nat Genet* 1998;20:233-238.
15. des Portes V, Francis F, Pinard JM, Desguerre I, Moutard ML, Snoeck I, Meiners LC, et al. doublecortin is the major gene causing X-linked subcortical laminar heterotopia (SCLH). *Hum Mol Genet* 1998;7:1063-1070.
16. Reiner O, Coquelle FM, Peter B, Levy T, Kaplan A, Sapir T, Orr I, et al. The evolving doublecortin (DCX) superfamily. *BMC Genomics* 2006;7:188.
17. Schueler M, Braun DA, Chandrasekar G, Gee HY, Klasson TD, Halbritter J, Bieder A, et al. DCDC2 Mutations Cause a Renal-Hepatic Ciliopathy by Disrupting Wnt Signaling. *Am J Hum Genet* 2015;96:81-92.
18. Truong DT, Che A, Rendall AR, Szalkowski CE, LoTurco JJ, Galaburda AM, Holly Fitch R. Mutation of Dcdc2 in mice leads to impairments in auditory processing and memory ability. *Genes Brain Behav* 2014;13:802-811.
19. Chu AS, Russo PA, Wells RG. Cholangiocyte cilia are abnormal in syndromic and non-syndromic biliary atresia. *Mod Pathol* 2012;25:751-757.
20. Karjoo S, Hand NJ, Loarca L, Russo PA, Friedman JR, Wells RG. Extrahepatic cholangiocyte cilia are abnormal in biliary atresia. *J Pediatr Gastroenterol Nutr* 2013;57:96-101.
21. Gunay-Aygun M. Liver and kidney disease in ciliopathies. *Am J Med Genet C Semin Med Genet* 2009;151C:296-306.
22. Satir P, Christensen ST. Overview of structure and function of mammalian cilia. *Annu Rev Physiol* 2007;69:377-400.
23. Grisham JW. Ciliated epithelial cells in normal murine intrahepatic bile ducts. *Proc Soc Exp Biol Med* 1963;114:318-320.
24. Larusso NF, Masyuk TV. The role of cilia in the regulation of bile flow. *Dig Dis* 2011;29:6-12.
25. Masyuk AI, Huang BQ, Ward CJ, Gradilone SA, Banales JM, Masyuk TV, Radtke B, et al. Biliary exosomes influence cholangiocyte regulatory mechanisms and proliferation

- through interaction with primary cilia. *Am J Physiol Gastrointest Liver Physiol* 2010;299:G990-999.
26. Gradilone SA, Masyuk AI, Splinter PL, Banales JM, Huang BQ, Tietz PS, Masyuk TV, et al. Cholangiocyte cilia express TRPV4 and detect changes in luminal tonicity inducing bicarbonate secretion. *Proc Natl Acad Sci U S A* 2007;104:19138-19143.
 27. Meng H, Smith SD, Hager K, Held M, Liu J, Olson RK, Pennington BF, et al. DCDC2 is associated with reading disability and modulates neuronal development in the brain. *Proc Natl Acad Sci U S A* 2005;102:17053-17058.
 28. Kim MH, Cierpicki T, Derewenda U, Krowarsch D, Feng Y, Devedjiev Y, Dauter Z, et al. The DCX-domain tandems of doublecortin and doublecortin-like kinase. *Nat Struct Biol* 2003;10:324-333.
 29. Massinen S, Hokkanen ME, Matsson H, Tammimies K, Tapia-Paez I, Dahlstrom-Heuser V, Kuja-Panula J, et al. Increased expression of the dyslexia candidate gene DCDC2 affects length and signaling of primary cilia in neurons. *PLoS One* 2011;6:e20580.
 30. Meng H, Powers NR, Tang L, Cope NA, Zhang PX, Fuleihan R, Gibson C, et al. A dyslexia-associated variant in DCDC2 changes gene expression. *Behav Genet* 2011;41:58-66.
 31. Scholey JM, Anderson KV. Intraflagellar transport and cilium-based signaling. *Cell* 2006;125:439-442.
 32. Delous M, Baala L, Salomon R, Laclef C, Vierkotten J, Tory K, Golzio C, et al. The ciliary gene RPGRIP1L is mutated in cerebello-oculo-renal syndrome (Joubert syndrome type B) and Meckel syndrome. *Nat Genet* 2007;39:875-881.
 33. Hildebrandt F, Otto E, Rensing C, Nothwang HG, Vollmer M, Adolphs J, Hanusch H, et al. A novel gene encoding an SH3 domain protein is mutated in nephronophthisis type 1. *Nat Genet* 1997;17:149-153.
 34. Olbrich H, Fliegau M, Hoefele J, Kispert A, Otto E, Volz A, Wolf MT, et al. Mutations in a novel gene, NPHP3, cause adolescent nephronophthisis, tapeto-retinal degeneration and hepatic fibrosis. *Nat Genet* 2003;34:455-459.
 35. Otto E, Hoefele J, Ruf R, Mueller AM, Hiller KS, Wolf MT, Schuermann MJ, et al. A gene mutated in nephronophthisis and retinitis pigmentosa encodes a novel protein, nephroretinin, conserved in evolution. *Am J Hum Genet* 2002;71:1161-1167.
 36. Otto EA, Loeys B, Khanna H, Hellemans J, Sudbrak R, Fan S, Muerb U, et al. Nephrocystin-5, a ciliary IQ domain protein, is mutated in Senior-Loken syndrome and interacts with RPGR and calmodulin. *Nat Genet* 2005;37:282-288.
 37. Otto EA, Trapp ML, Schultheiss UT, Helou J, Quarmby LM, Hildebrandt F. NEK8 mutations affect ciliary and centrosomal localization and may cause nephronophthisis. *J Am Soc Nephrol* 2008;19:587-592.
 38. Sayer JA, Otto EA, O'Toole JF, Nurnberg G, Kennedy MA, Becker C, Hennies HC, et al. The centrosomal protein nephrocystin-6 is mutated in Joubert syndrome and activates transcription factor ATF4. *Nat Genet* 2006;38:674-681.
 39. Valente EM, Silhavy JL, Brancati F, Barrano G, Krishnaswami SR, Castori M, Lancaster MA, et al. Mutations in CEP290, which encodes a centrosomal protein, cause pleiotropic forms of Joubert syndrome. *Nat Genet* 2006;38:623-625.
 40. Harris PC, Torres VE. Polycystic kidney disease. *Annu Rev Med* 2009;60:321-337.
 41. Zerres K, Rudnik-Schoneborn S, Deget F, Holtkamp U, Brodehl J, Geisert J, Scharer K. Autosomal recessive polycystic kidney disease in 115 children: clinical presentation, course and influence of gender. *Arbeitsgemeinschaft fur Padiatrische, Nephrologie. Acta Paediatr* 1996;85:437-445.
 42. Fraser FC, Lytwyn A. Spectrum of anomalies in the Meckel syndrome, or: "Maybe there is a malformation syndrome with at least one constant anomaly". *Am J Med Genet* 1981;9:67-73.

43. Huber C, Cormier-Daire V. Ciliary disorder of the skeleton. *Am J Med Genet C Semin Med Genet* 2012;160C:165-174.
44. Hurley RM, Dery P, Norady MB, Drummond KN. The renal lesion of the Laurence-Moon-Biedl syndrome. *J Pediatr* 1975;87:206-209.
45. Barisic I, Boban L, Loane M, Garne E, Wellesley D, Calzolari E, Dolk H, et al. Meckel-Gruber Syndrome: a population-based study on prevalence, prenatal diagnosis, clinical features, and survival in Europe. *Eur J Hum Genet* 2014.
46. Toriello HV. Are the oral-facial-digital syndromes ciliopathies? *Am J Med Genet A* 2009;149A:1089-1095.
47. Caroli J. Diseases of intrahepatic bile ducts. *Isr J Med Sci* 1968;4:21-35.
48. Caroli J. Intrahepatic bile duct diseases. *Rev Med Chir Mal Foie* 1968a;43:211-230.
49. Tahvanainen E, Tahvanainen P, Kaariainen H, Hockerstedt K. Polycystic liver and kidney diseases. *Ann Med* 2005;37:546-555.
50. Perugorria MJ, Masyuk TV, Marin JJ, Marzioni M, Bujanda L, LaRusso NF, Banales JM. Polycystic liver diseases: advanced insights into the molecular mechanisms. *Nat Rev Gastroenterol Hepatol* 2014;11:750-761.

Fig. 1. Liver biopsy histology and immunohistochemistry in NSC patients with and without mutations in *DCDC2*. Liver biopsy at 4 months from an NSC patient with *DCDC2* mutations (Patient 6) showing expansion of portal areas with ductal bile plugs (arrow) and ductular reaction ((A), H&E, magnification 100x. Calibration bar = 100 micrometres). Variable ectasia of peri-hilar bile ducts in a hepatectomy specimen from an NSC patient with *DCDC2* mutations ((B), Patient 4, H&E, magnification 20x. Calibration bar = 500 micrometres). In the periphery of a hepatectomy specimen from an NSC patient with *DCDC2* mutations, cytokeratin 7 (CK7) immunostaining demonstrates a ductular reaction, but no bile ducts are detected in portal areas broadened by fibrosis (arrow). Aberrant expression of CK7 is seen within the lobule, indicating chronic cholestasis ((C), Patient 4, magnification 40x. Calibration bar = 200 micrometres). *DCDC2* immunostaining in NSC patients with *DCDC2* mutations demonstrated lack of expression in large peri-hilar bile ducts as well as small interlobular bile ducts ((D), main image from Patient 4, absence of *DCDC2* immunostaining in peri-hilar bile ducts, magnification 20x. Calibration bar = 500 micrometres. Inset from Patient 5, liver biopsy at 9 weeks, absence of *DCDC2* immunostaining in interlobular bile ducts, magnification 100x. Calibration bar = 100 micrometres). A hepatectomy specimen from an NSC patient with no *DCDC2* mutations shows weak and focal *DCDC2* staining in large peri-hilar bile ducts (long arrow) and strong diffuse staining in neoductules (short arrow) ((E), Patient 12, magnification 40x. Calibration bar = 200 micrometres). Strong cytoplasmic and apical biliary epithelial expression of *DCDC2* is seen within interlobular bile ducts from an NSC patient without *DCDC2* mutations ((F), main image, Patient 17, liver biopsy at 35 weeks, *DCDC2* immunostaining, magnification 200x. Calibration bar = 50 micrometres). Multidrug resistance protein 3 immunostaining demonstrated canalicular expression in NSC patients with *DCDC2* mutations (inset, Patient 3, liver biopsy at 8 weeks, magnification 200x. Calibration bar = 50 micrometres).

Fig. 2. Magnetic resonance cholangiography image from patient 25, aged 10 months, demonstrating intrahepatic cholangiopathy with bile-duct irregularity and atypical smooth extrahepatic ductal dilatation.

Fig. 3. Ultrastructural studies and immunohistochemistry for ACALT in liver tissue in NSC patients with and without mutations in *DCDC2*. On ultrastructural study, cholangiocyte injury accompanies lack of identifiable primary cilia in patients with NSC and *DCDC2* mutation (A and B). Acetylated alpha-tubulin (ACALT) expression at cholangiocytes is lacking in such patients and is present in NSC patients without *DCDC2* mutation (C and D). (A). Transmission electron micrograph, interlobular bile duct, with luminal dilatation, loss of microvilli, intraluminal debris, and apical blebbing of cholangiocyte cytoplasm. No primary cilium is apparent. Liver biopsy, age 8 months, Patient 2. Osmium tetroxide / uranyl acetate / lead citrate, original magnification 2,600x; enlarged to facilitate comparison with principal image B (note similar dimensions of mitochondria in both). (B). Transmission electron micrograph, interlobular bile duct, with compact lumen, usual complement of microvilli, unremarkable cholangiocyte cytoplasm, and transversely sectioned primary cilia, with usual internal architecture (arrow; enlarged, also with indicating arrow, inset). Hepatectomy specimen, age 12 years, Wilson-disease patient without known cholangiopathy. Osmium tetroxide / uranyl acetate / lead citrate, original magnification, principal image, 9,200x. (C) ACALT immunostaining in *DCDC2* patients demonstrated absent or very focal expression (arrow, main image) in interlobular bile ducts (Patient 4, hepatectomy, magnification 400x, calibration bar = 20 micrometres). By contrast, NSC patients without *DCDC2* mutations demonstrated strong apical ACALT expression by cholangiocyte epithelium in bile ducts of all sizes (inset image C, interlobular bile duct in hepatectomy specimen, Patient 14, magnification 400x, calibration bar = 20 micrometres). (D) ACALT expression was not demonstrable in septal or peri-hilar bile ducts in NSC patients with *DCDC2* mutations (large septal bile duct from hepatectomy specimen, Patient 4, magnification 200x, calibration bar = 20 micrometres).

Patient	Gender/Origin/ Consanguinity	Age at presentation	Presenting symptoms	GGT (IU/L)	ERCP/MRCP (intrahepatic cholangiopathy)	Liver histology	LT/age at LT	Follow up
1	F/Asian/Yes	20 weeks	Jaundice, pale stools, abnormal LFTs	247	Yes/No (+)	N/a	No/listed	Died at 16 years
2	F/Caucasian (GR)/No	21 weeks	Jaundice, GI bleeding, ascites, splenomegaly	447	Yes	Liver biopsy at 8 months. Porto- portal bridging fibrosis. Ductular reaction with ductal bile plugs. Giant cell change of hepatocytes is not a significant feature. Hepatectomy specimen at 10 years: Biliary pattern cirrhosis. Peripheral ductopaenia. Cholestasis. Copper binding protein deposition.	Yes 10 years	12 years
3	M/Arabic/Yes	6 weeks	Jaundice, GI bleeding	711	N/a	Liver biopsy at 8 weeks. Ductal plate malformation. Small calibre portal vein radicles. Ductal bile plugs. Hepatocellular cholestasis. Giant cell change of hepatocytes is not a significant feature. Hepatectomy specimen at 14 years: Biliary pattern cirrhosis. Peripheral ductopaenia. Cholestasis. Copper binding protein deposition.	Yes 14 years	16 years
4	F/Caucasian (GR)/No	4 weeks	Jaundice, splenomegaly	210	Yes	Hepatectomy at 15 years. Porto- portal bridging fibrosis and partial nodularity. Peripheral ductopaenia. Ectasia and cystic dilatation of perihilar bile ducts.	Yes 15 years	Died at 17 years
5	M/Caucasian (GR)/No	6 weeks	Jaundice, splenomegaly	962	Yes	Liver biopsy at 9 weeks: Porto- portal bridging fibrosis. Ductular proliferation with cholangiopathic features. Canalicular and hepatocellular cholestasis. Giant cell change of hepatocytes is not a significant feature. Liver biopsy at 6 years. Mild fibrosis of portal tracts. Focal interlobular bile duct loss and cholangiopathic features in remaining bile ducts. Features of chronic cholestasis.	No	6 years
6	M/Caucasian (GR)/No	7 weeks	Jaundice, pale stools, hepatomegaly, splenomegaly	365	Yes/No (+)	Liver biopsy at 4 months. Porto- portal bridging fibrosis. Ductular proliferation and ductal bile plugs. Canalicular cholestasis. Giant cell change of hepatocytes is not a significant feature. Hepatectomy: Biliary pattern cirrhosis. Peripheral ductopaenia. Ectasia and cystic dilatation of perihilar bile ducts. Cholestasis. Abundant copper binding protein deposition.	Yes 15 years	18 years

Patient	Gender/Origin/ Consanguinity	Age at presentation	Presenting symptoms	GGT (IU/L)	ERCP/MRCP (intrahepatic choangiopathy)	Liver histology	LT/age at LT	Follow up
7 (sibling of 4)	F/Caucasian (GR)/No	1 week	Jaundice	196	Yes	Liver biopsy at 10 weeks. Ductal plate malformation. Ductal bile plugs. Giant cell change of hepatocytes is not seen. Liver biopsy at 9 years of age. Mild portal fibrosis. Interlobular portal tract ductopaenia. Features of chronic cholestasis with rosette formation in lobules. Hepatectomy at 14 years. Biliary pattern cirrhosis with peripheral ductopaenia. Ectasia and cystic dilatation of perihilar bile ducts. Cholestasis. Abundant deposition of copper binding protein.	Yes 14 years	24 years

Table 1: Demographical, biochemical, radiological and histological data on NSC patients with *DCDC2* mutations. MDR3/MRP2 immunostaining was present in liver tissue, where available. M, male; F, female; ERCP, Endoscopic retrograde cholangiopancreatography; MRCP, Magnetic resonance cholangiopancreatography; GI, gastrointestinal; GGT, γ -Glutamyltransferase; GR, Greek; MDR3, multi drug resistance protein 3; MRP2, multidrug resistance associated protein 2; LT, liver transplantation; NSC, neonatal sclerosing cholangitis; LFTs, liver function tests.

Patient number	Exon Number	Zygosity	Nucleotide change	Amino acid change
1	Exon 5	Homozygous	c.649A>T	p.(Lys217*)
2	Exon 7	Homozygous	c.890T>A	p.(Leu297*)
3	Exon 6	Homozygous	c.757insG	p.(Ser253Argfs*4)
4 and 7	Exon 4	Heterozygous	c.529dupA	p.(Ile177Asnfs*20)
	Exon 7	Heterozygous	c.890T>A	p.(Leu297*)
5	Exon 1	Heterozygous	c.123_124delGT	p.(Ser42Glnfs*72)
	Exon 7	Heterozygous	c.890T>A	p.(Leu297*)
6	Exon 1	Homozygous	c.123_124delGT	p.(Ser42Glnfs*72)

Table 2: Mutations in DCDC2 identified by WES and confirmed by Sanger sequencing. Mutations are described based on NM_001195610

Figure 1A

ACCEPTED MANUSCRIPT

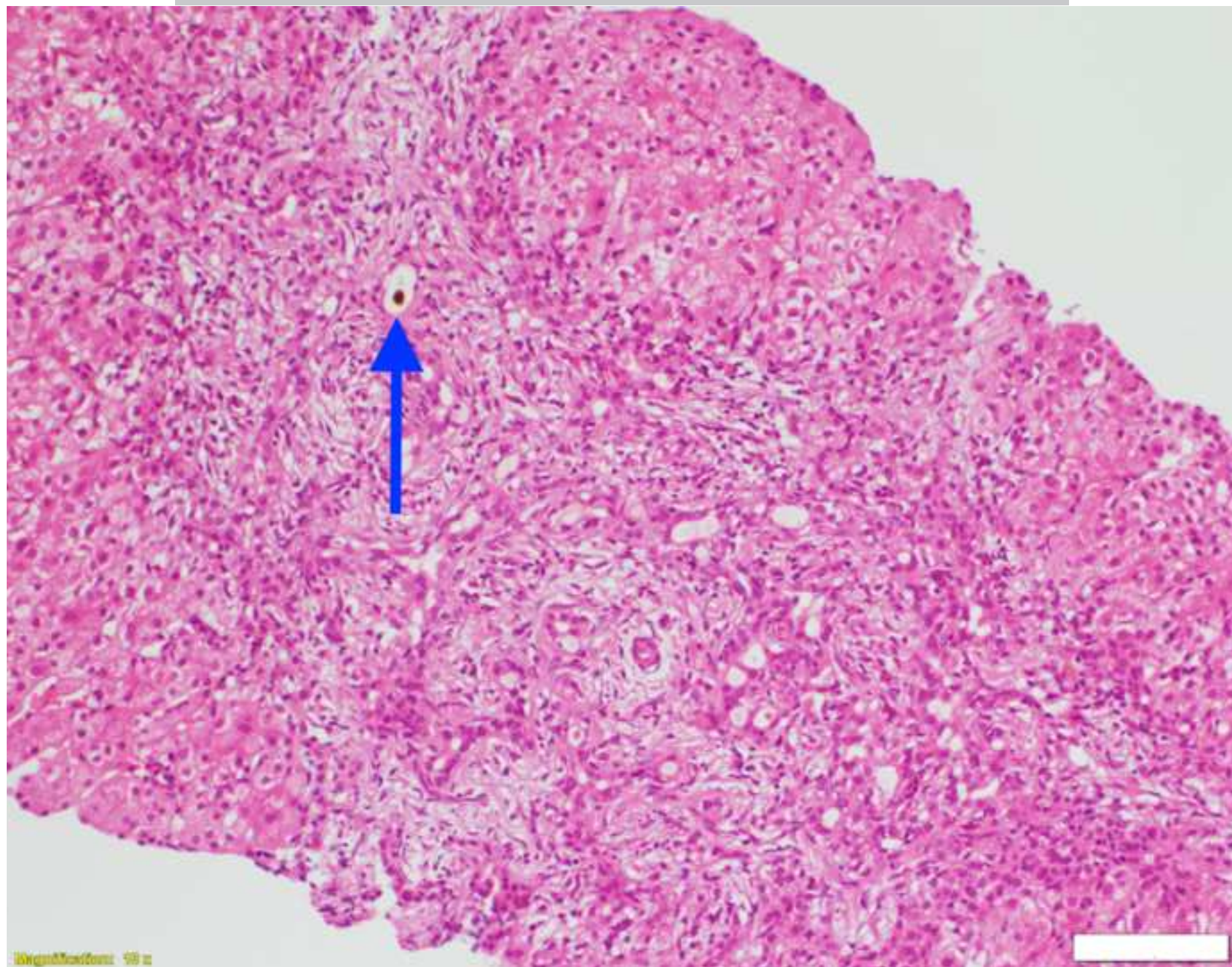

Figure 1B

ACCEPTED MANUSCRIPT

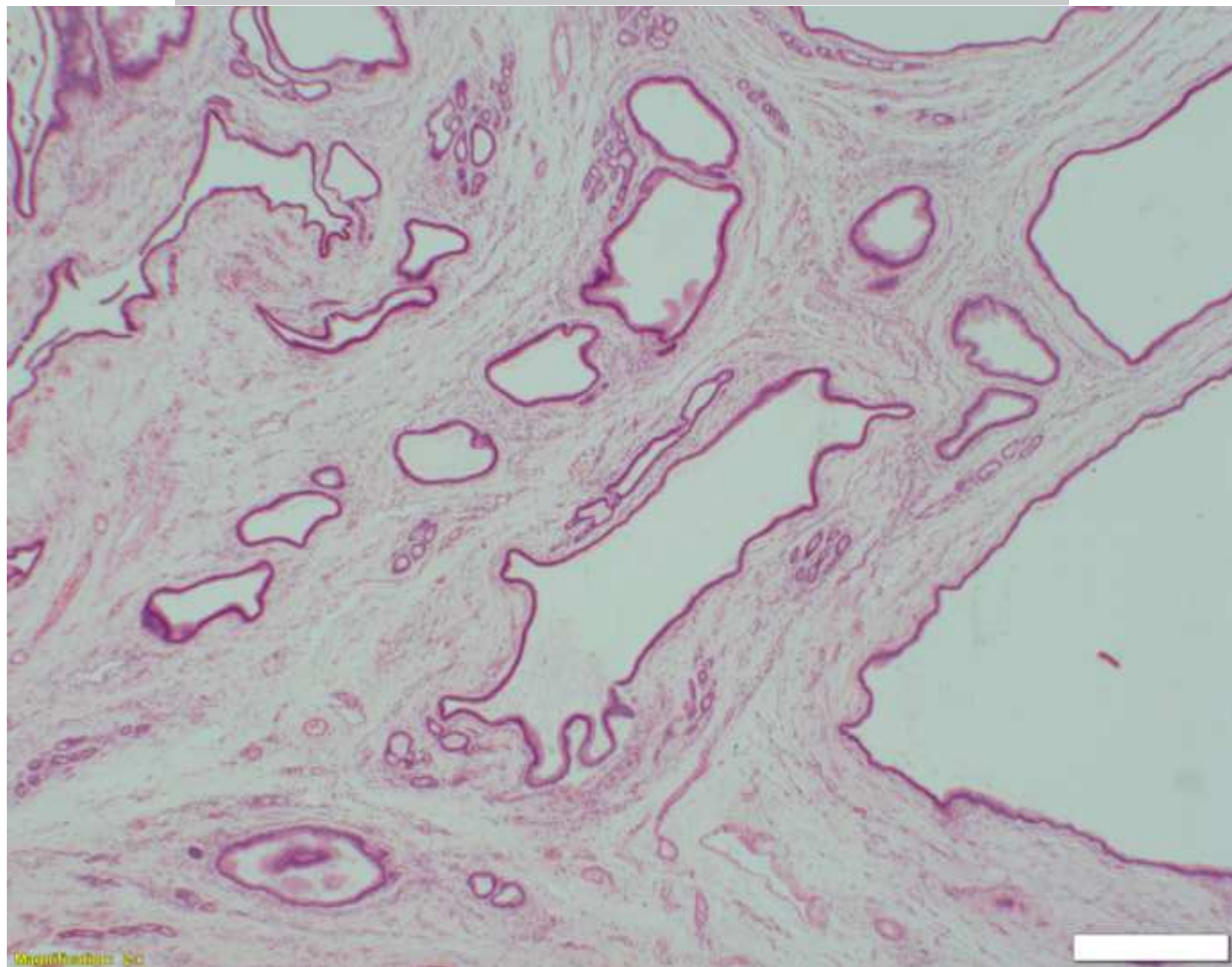

Figure 1C

ACCEPTED MANUSCRIPT

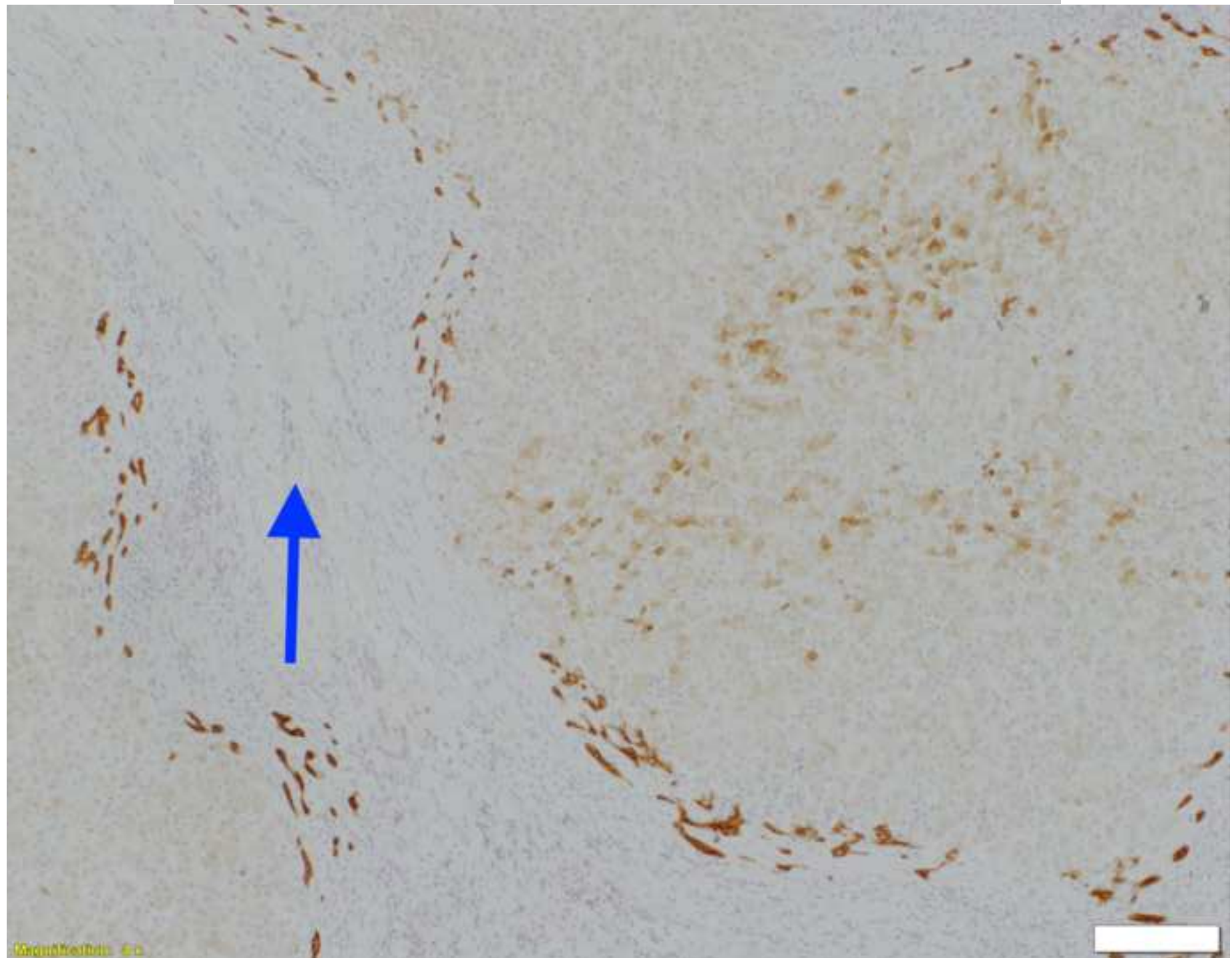

Figure 1D

ACCEPTED MANUSCRIPT

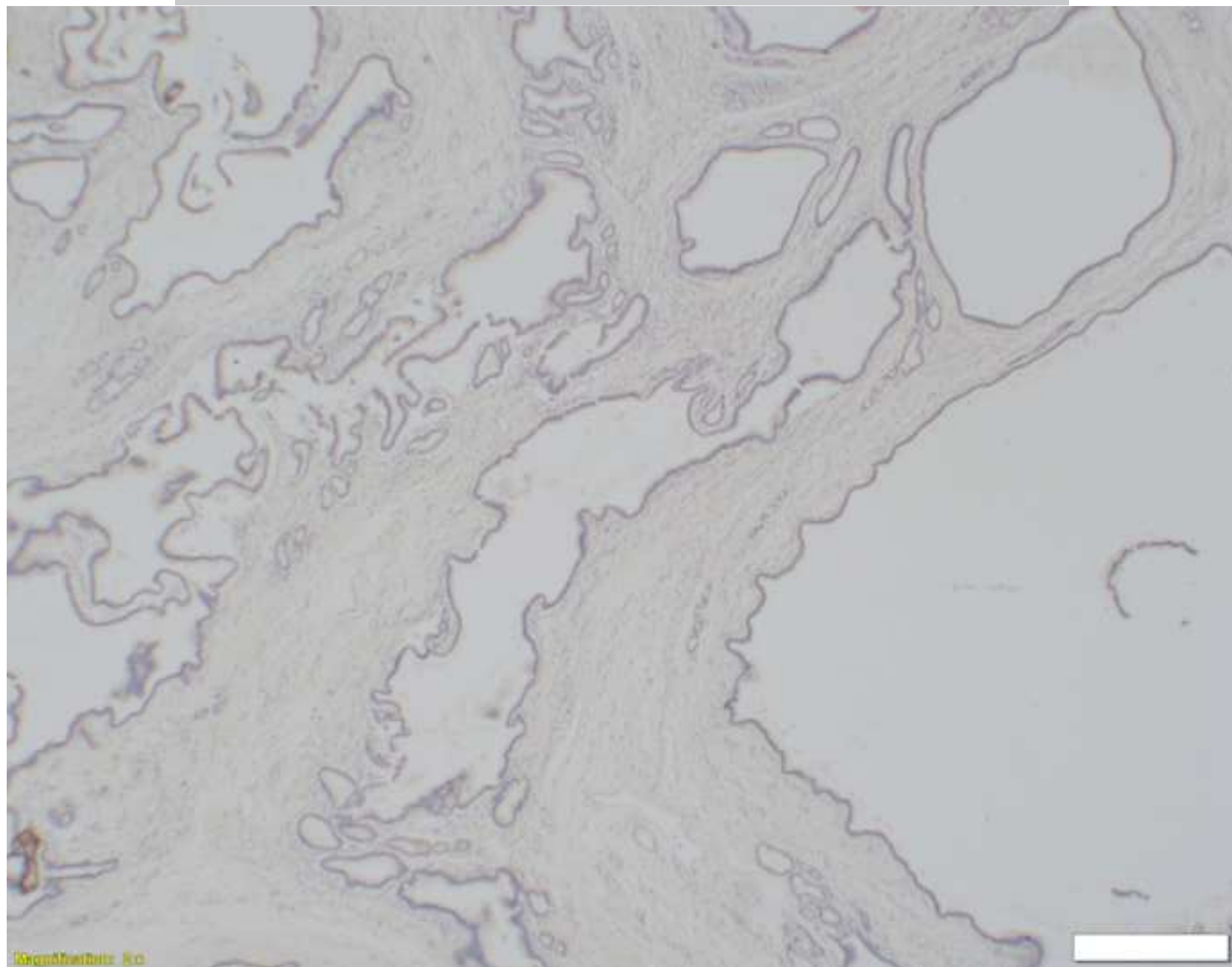

Figure 1D INSET

ACCEPTED MANUSCRIPT

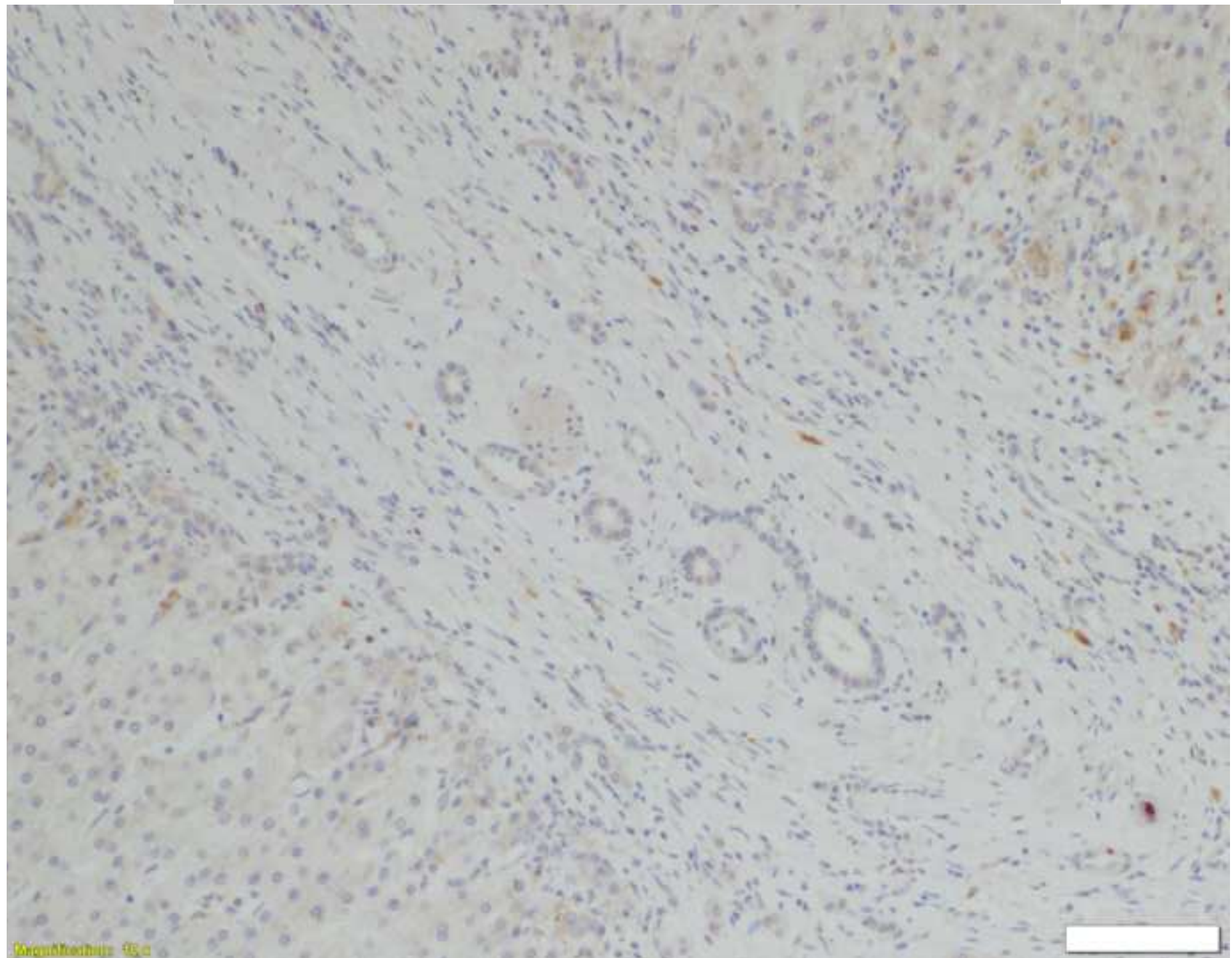

Figure 1E

ACCEPTED MANUSCRIPT

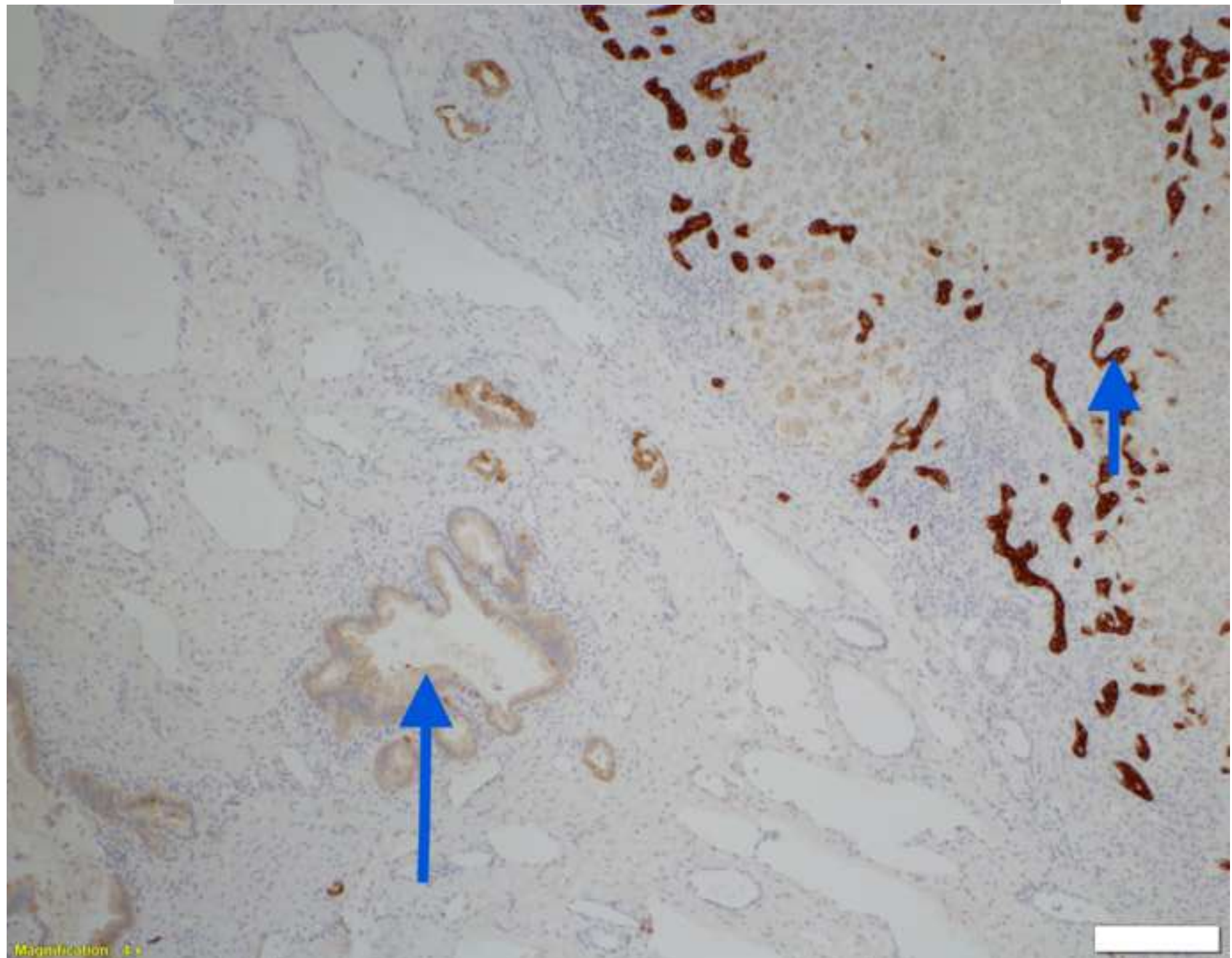

Figure 1F

ACCEPTED MANUSCRIPT

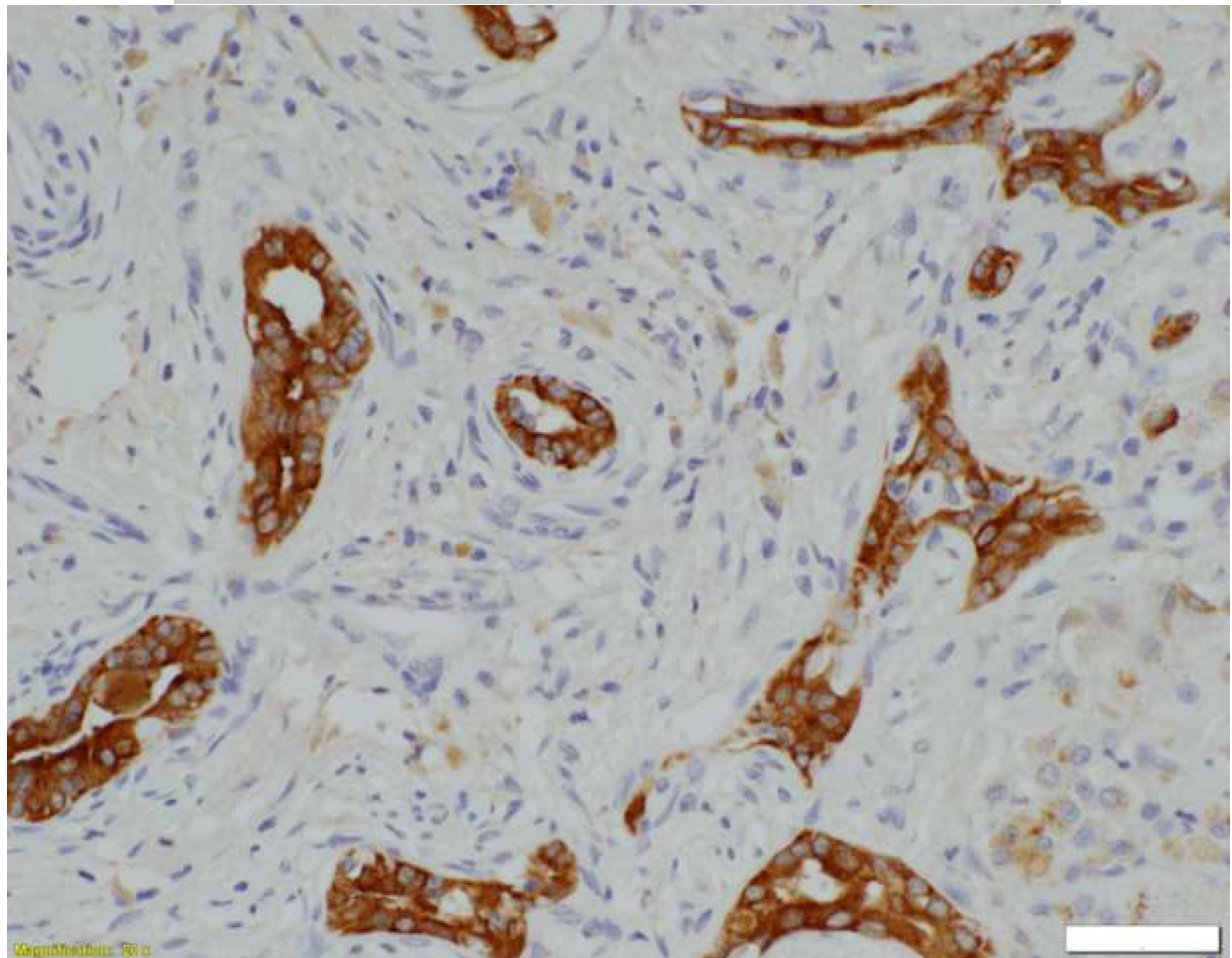

Figure 1F INSET

ACCEPTED MANUSCRIPT



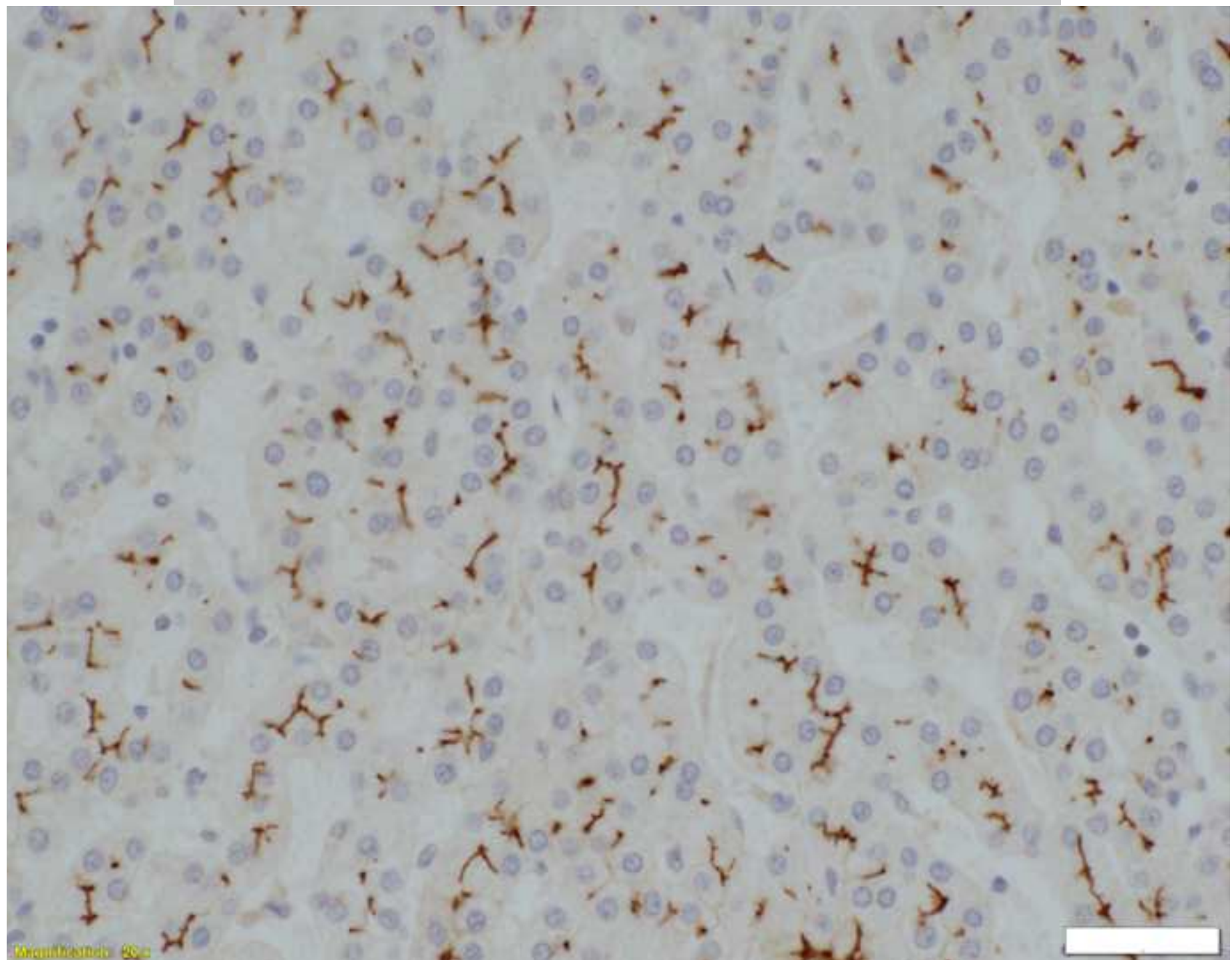

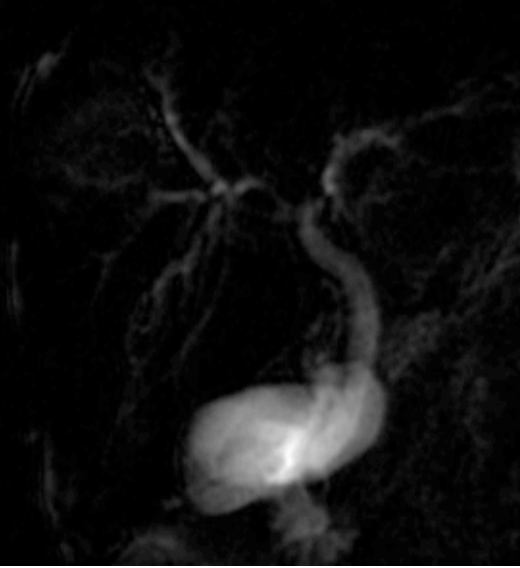

Figure 3A

ACCEPTED MANUSCRIPT

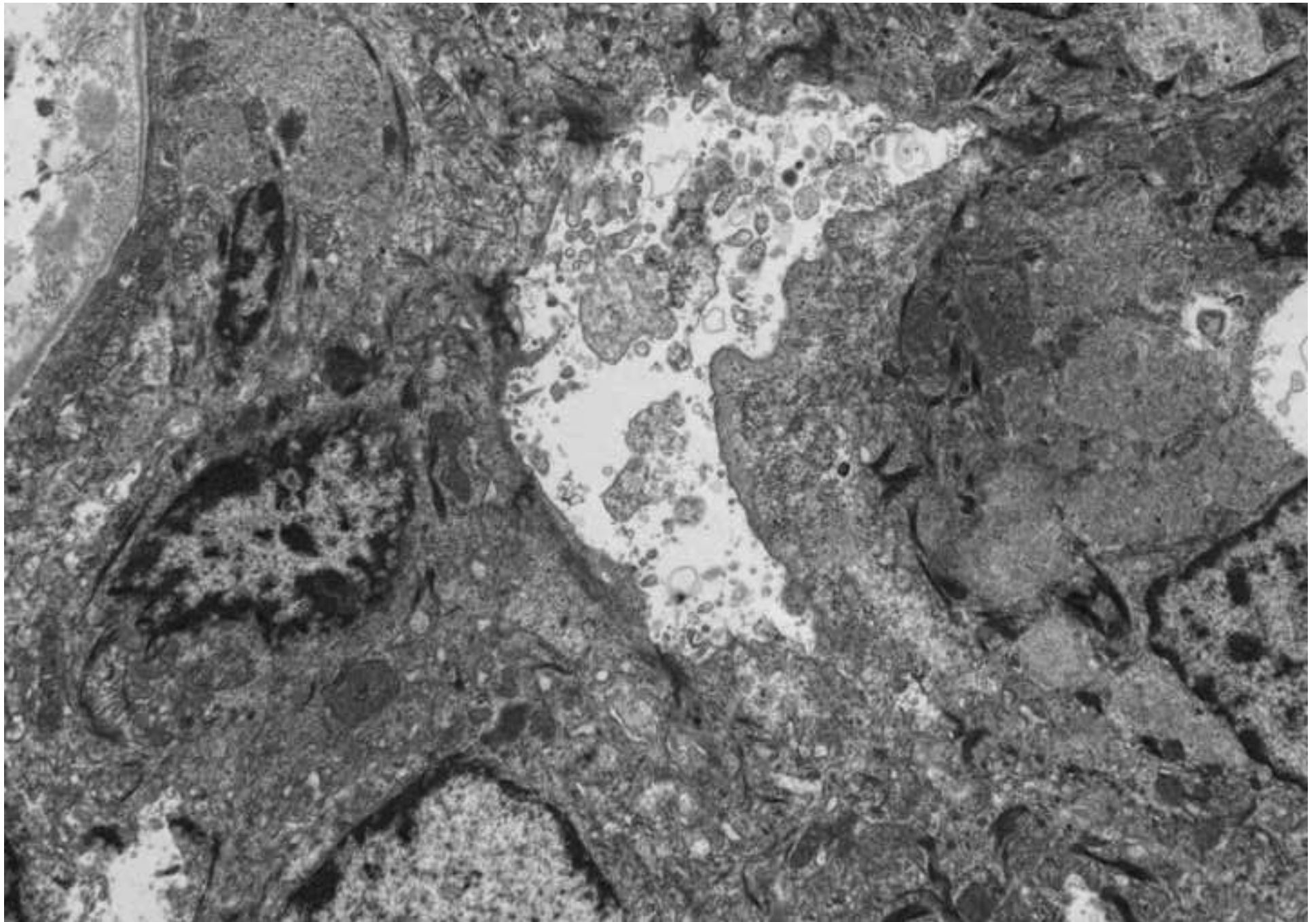

Figure 3B

ACCEPTED MANUSCRIPT



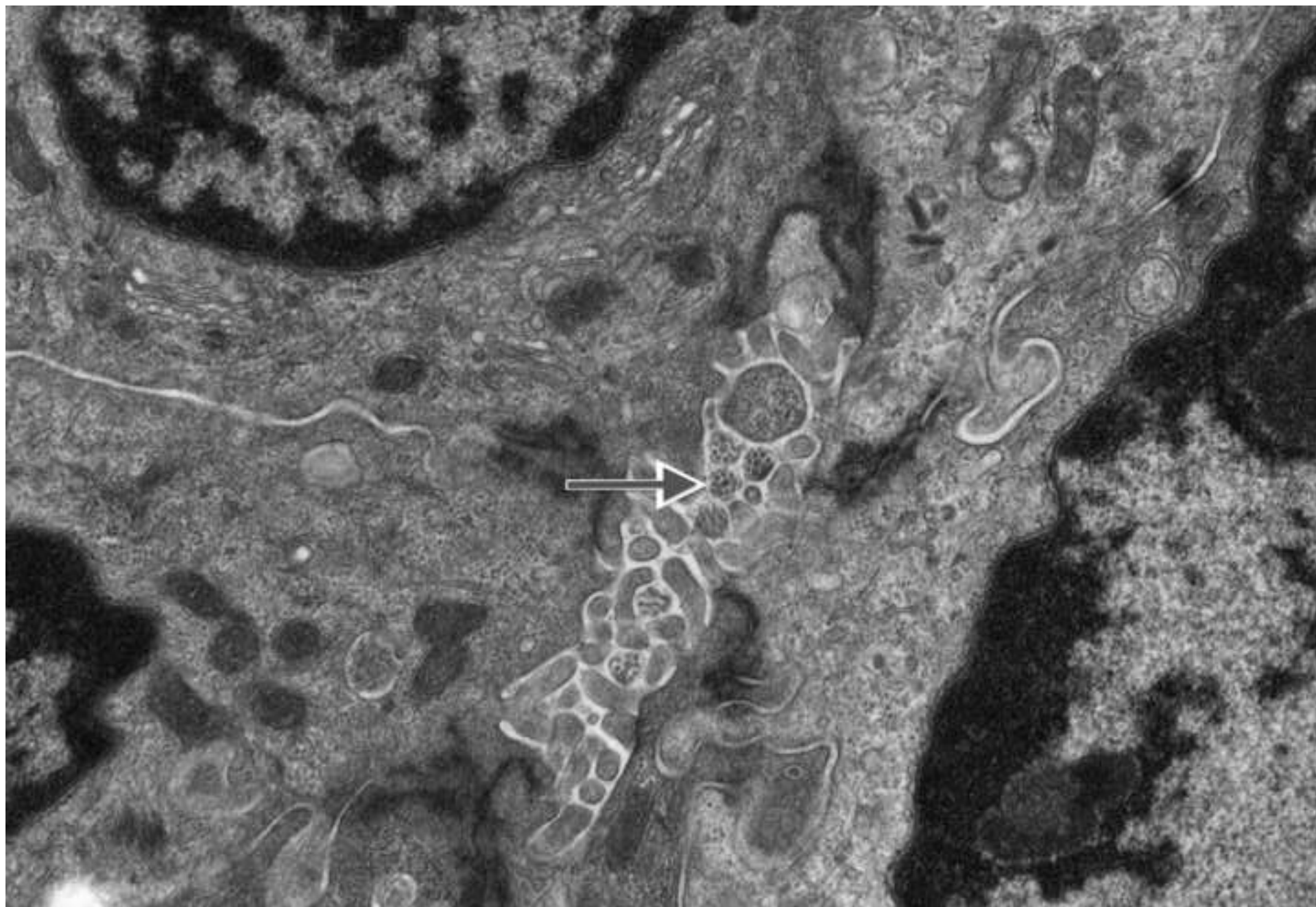

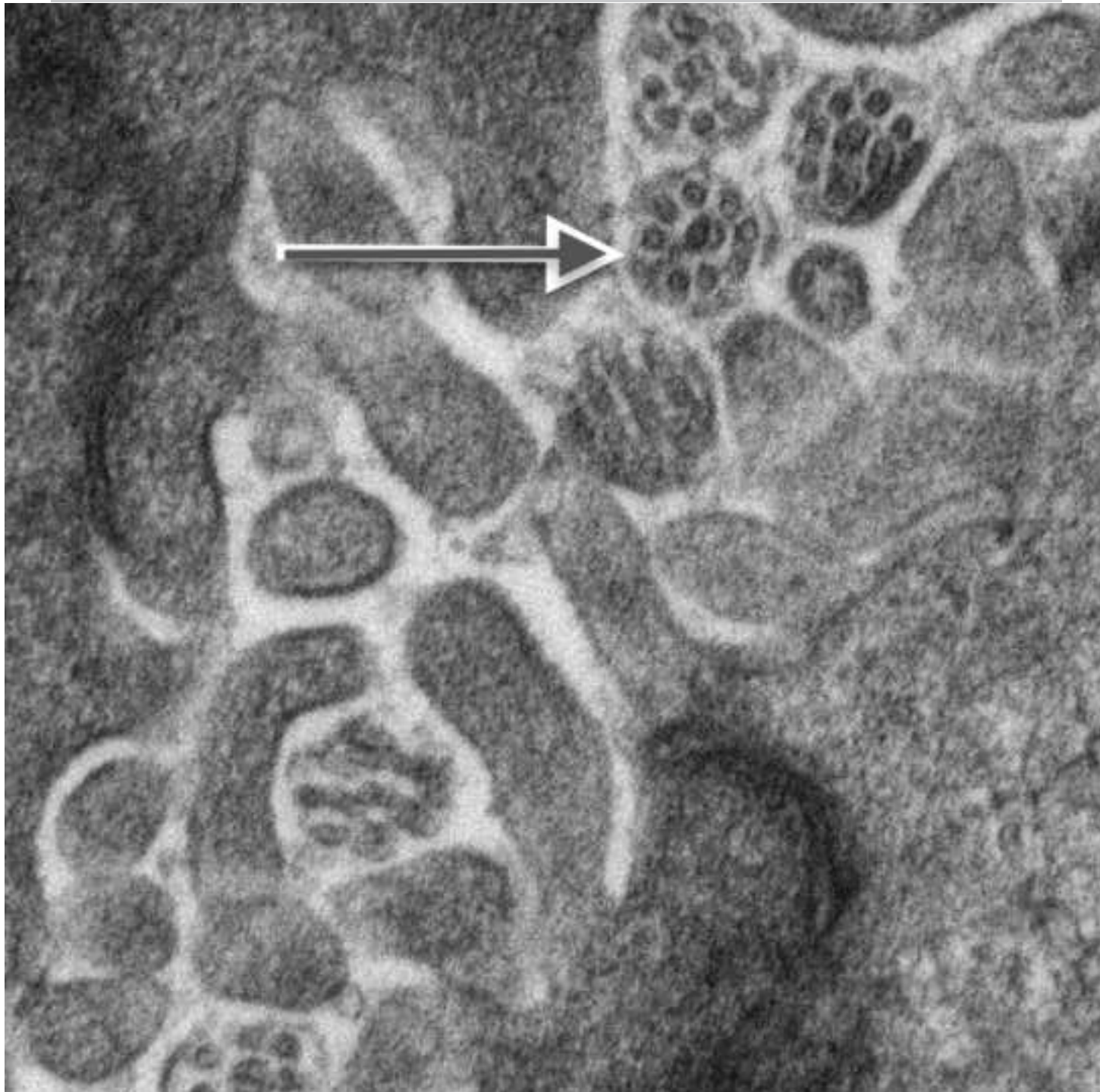

Figure 3C

ACCEPTED MANUSCRIPT

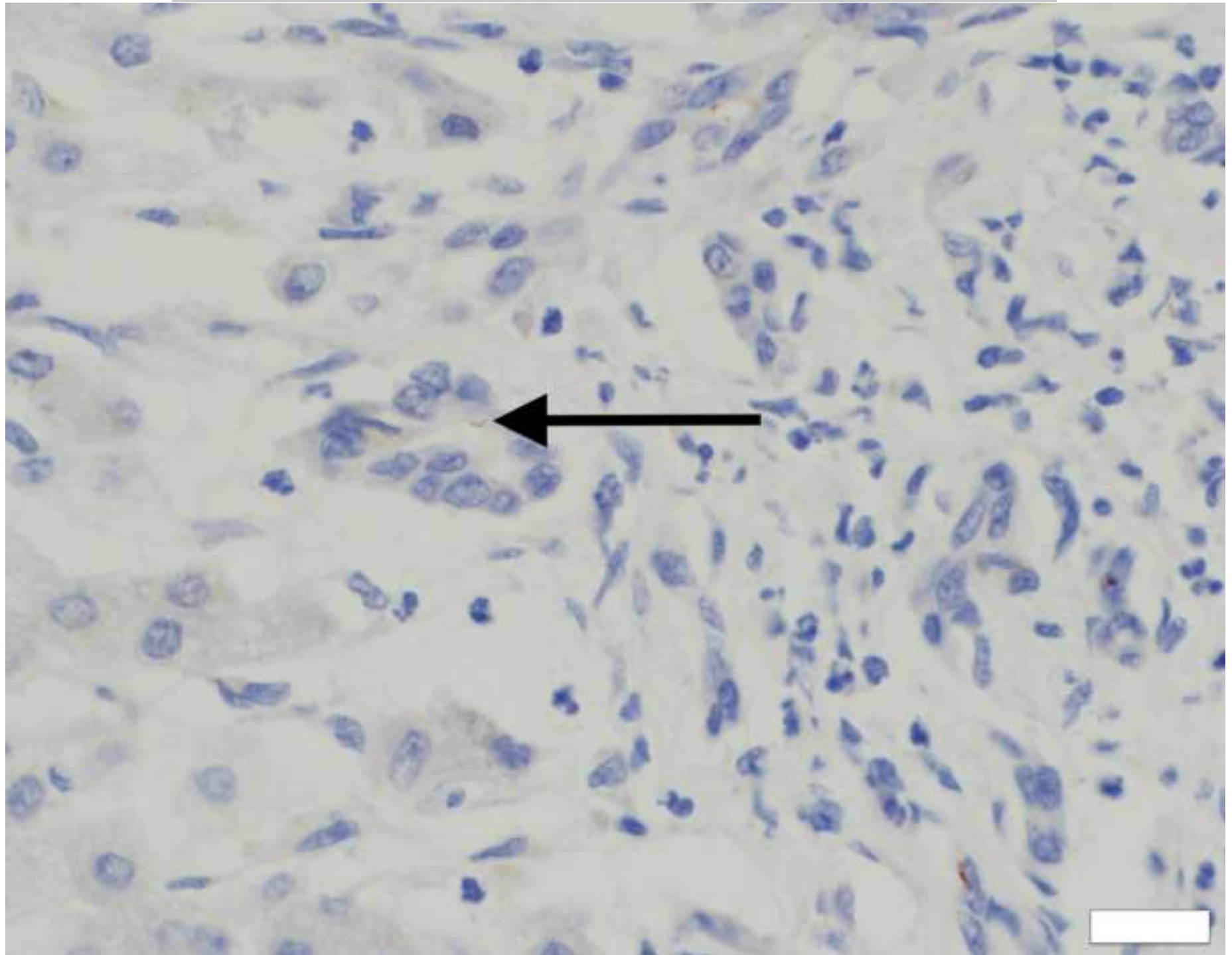

Figure 3C INSET

ACCEPTED MANUSCRIPT

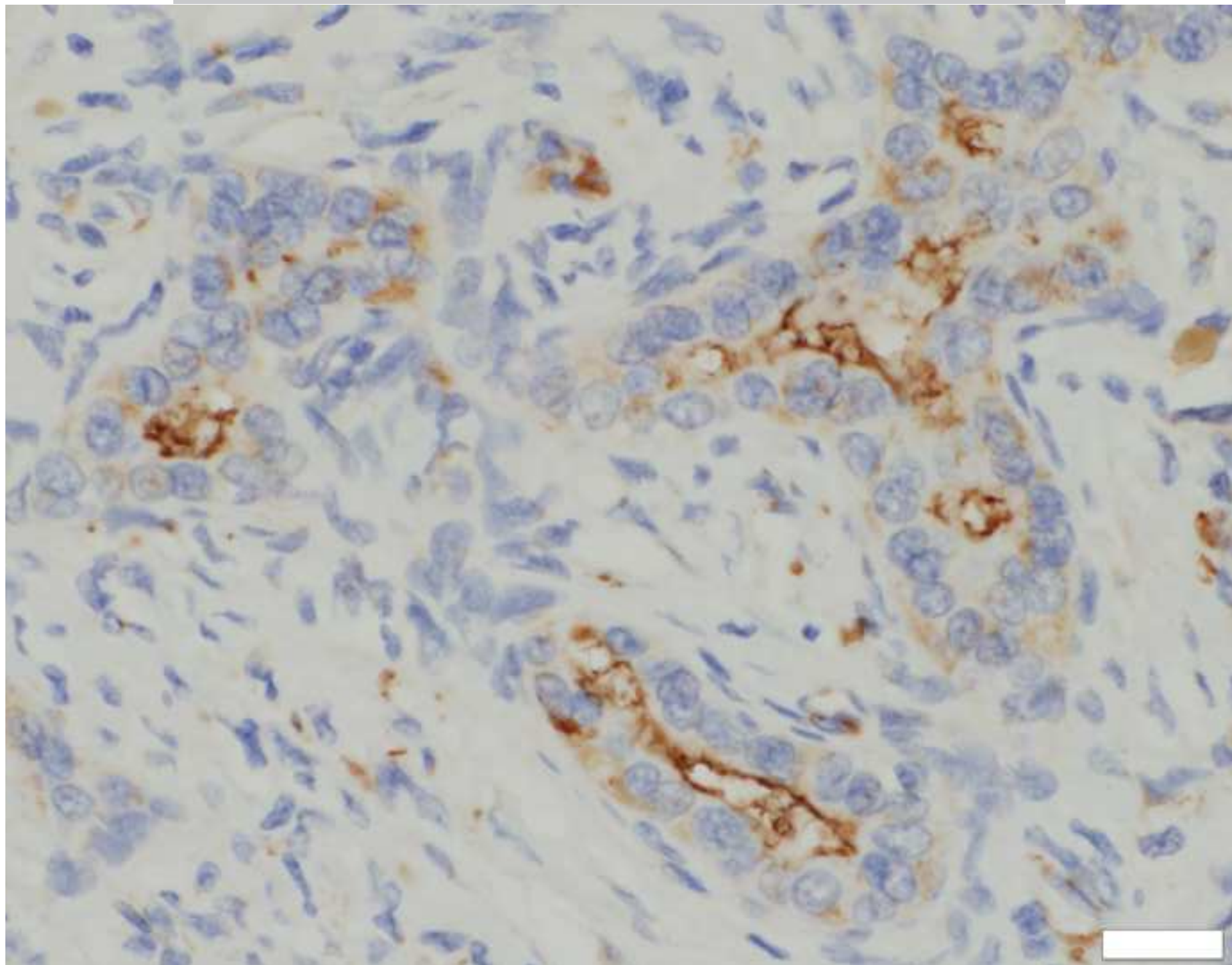

Figure 3D

ACCEPTED MANUSCRIPT





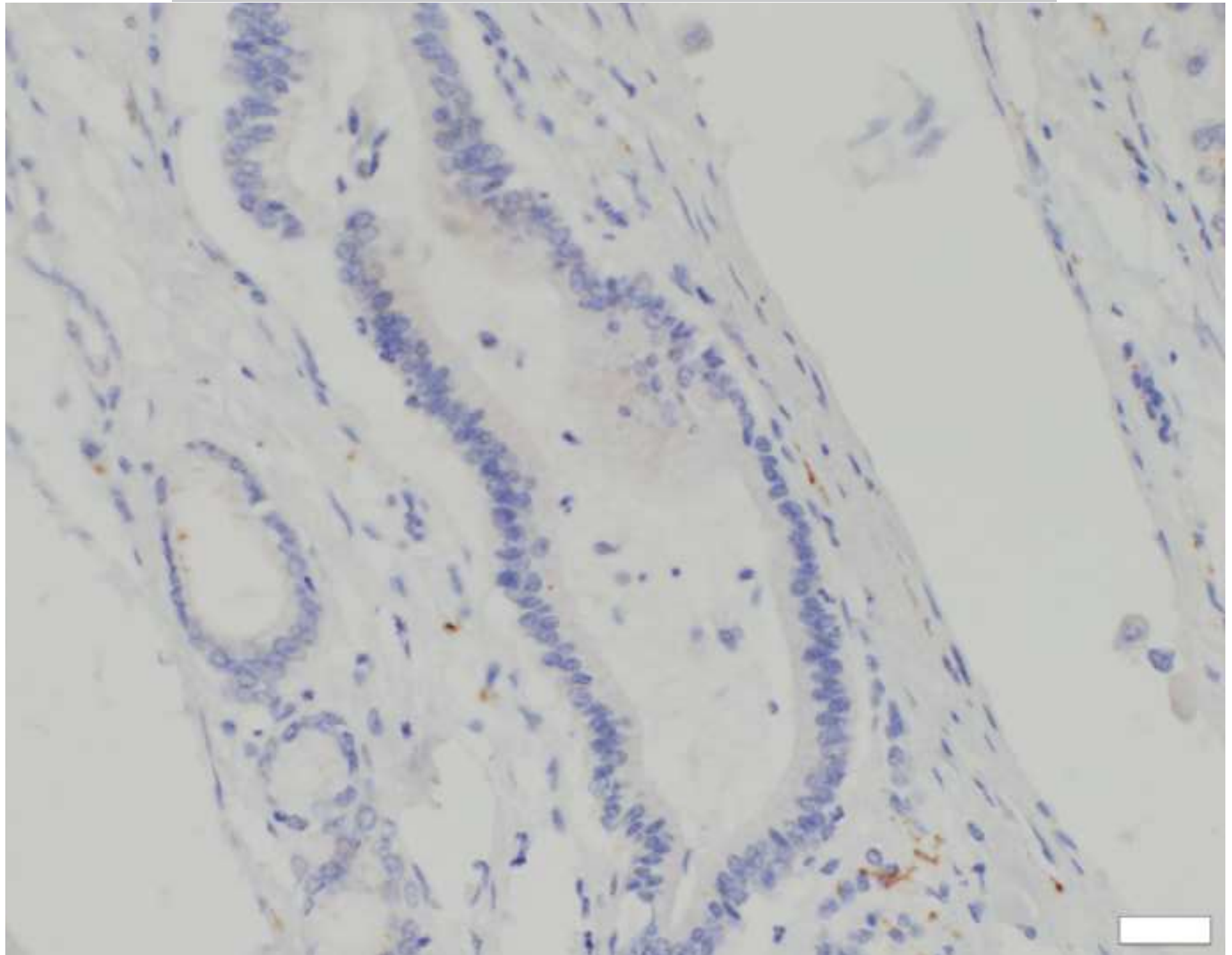

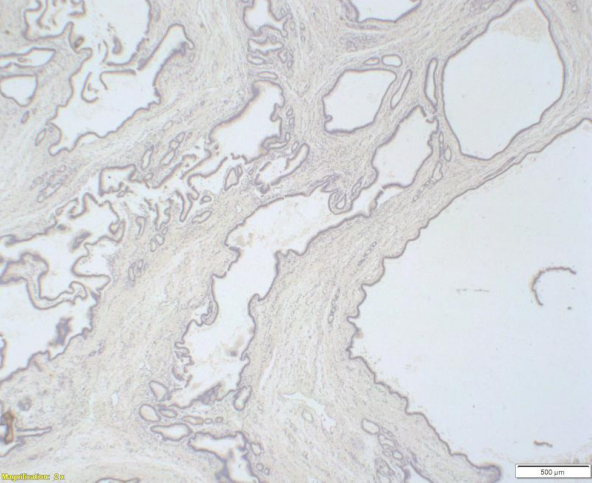

Mutations in doublecortin domain containing 2 (*DCDC2*) leading to absence of DCDC2 immunostaining in perihilar bile ducts

