



King's Research Portal

DOI:

[10.1016/j.jdermsci.2016.08.011](https://doi.org/10.1016/j.jdermsci.2016.08.011)

Document Version

Peer reviewed version

[Link to publication record in King's Research Portal](#)

Citation for published version (APA):

Hsu, C-K., Liu, L., Can, P. K., Kocatürk, E., McMillan, J. R., Güngör, ., Hürdoan, Ö., Sargan, A., Degirmentepe, E. N., Lee, J. Y. W., Simpson, M. A., & McGrath, J. A. (2016). Ectodermal dysplasia–skin fragility syndrome resulting from a new atypical homozygous cryptic acceptor splice site mutation in PKP1. *Journal of Dermatological Science*. <https://doi.org/10.1016/j.jdermsci.2016.08.011>

Citing this paper

Please note that where the full-text provided on King's Research Portal is the Author Accepted Manuscript or Post-Print version this may differ from the final Published version. If citing, it is advised that you check and use the publisher's definitive version for pagination, volume/issue, and date of publication details. And where the final published version is provided on the Research Portal, if citing you are again advised to check the publisher's website for any subsequent corrections.

General rights

Copyright and moral rights for the publications made accessible in the Research Portal are retained by the authors and/or other copyright owners and it is a condition of accessing publications that users recognize and abide by the legal requirements associated with these rights.

- Users may download and print one copy of any publication from the Research Portal for the purpose of private study or research.
- You may not further distribute the material or use it for any profit-making activity or commercial gain
- You may freely distribute the URL identifying the publication in the Research Portal

Take down policy

If you believe that this document breaches copyright please contact librarypure@kcl.ac.uk providing details, and we will remove access to the work immediately and investigate your claim.

Accepted Manuscript

Title: Ectodermal dysplasia–skin fragility syndrome resulting from a new atypical homozygous cryptic acceptor splice site mutation in *PKP1*

Author: Chao-Kai Hsu

PII: S0923-1811(16)30190-6
DOI: <http://dx.doi.org/doi:10.1016/j.jdermsci.2016.08.011>
Reference: DESC 3046

To appear in: *Journal of Dermatological Science*

Author: Lu Liu

PII: S0923-1811(16)30190-6
DOI: <http://dx.doi.org/doi:10.1016/j.jdermsci.2016.08.011>
Reference: DESC 3046

To appear in: *Journal of Dermatological Science*

Author: Pelin K. Can Emen Kocatürk

PII: S0923-1811(16)30190-6
DOI: <http://dx.doi.org/doi:10.1016/j.jdermsci.2016.08.011>
Reference: DESC 3046

To appear in: *Journal of Dermatological Science*

Author: James R. McMillan

PII: S0923-1811(16)30190-6
DOI: <http://dx.doi.org/doi:10.1016/j.jdermsci.2016.08.011>
Reference: DESC 3046

To appear in: *Journal of Dermatological Science*

Author: Şule Güngör

PII: S0923-1811(16)30190-6
DOI: <http://dx.doi.org/doi:10.1016/j.jdermsci.2016.08.011>
Reference: DESC 3046

To appear in: *Journal of Dermatological Science*

Author: Özge Hürdoğan

PII: S0923-1811(16)30190-6

DOI: <http://dx.doi.org/doi:10.1016/j.jdermsci.2016.08.011>

Reference: DESC 3046

To appear in: *Journal of Dermatological Science*

Author: Aytul Sargan

PII: S0923-1811(16)30190-6

DOI: <http://dx.doi.org/doi:10.1016/j.jdermsci.2016.08.011>

Reference: DESC 3046

To appear in: *Journal of Dermatological Science*

Author: Ece N. Degirmentepe

PII: S0923-1811(16)30190-6

DOI: <http://dx.doi.org/doi:10.1016/j.jdermsci.2016.08.011>

Reference: DESC 3046

To appear in: *Journal of Dermatological Science*

Author: John Y.W. Lee

PII: S0923-1811(16)30190-6

DOI: <http://dx.doi.org/doi:10.1016/j.jdermsci.2016.08.011>

Reference: DESC 3046

To appear in: *Journal of Dermatological Science*

Author: Michael A. Simpson

PII: S0923-1811(16)30190-6

DOI: <http://dx.doi.org/doi:10.1016/j.jdermsci.2016.08.011>

Reference: DESC 3046

To appear in: *Journal of Dermatological Science*

Author: John A. McGrath

PII: S0923-1811(16)30190-6
DOI: <http://dx.doi.org/doi:10.1016/j.jdermsci.2016.08.011>
Reference: DESC 3046

To appear in: *Journal of Dermatological Science*

Received date: 26-7-2016



Please cite this article as: McGrath John A. Ectodermal dysplasia—skin fragility syndrome resulting from a new atypical homozygous cryptic acceptor splice site mutation in PKP1. *Journal of Dermatological Science* <http://dx.doi.org/10.1016/j.jdermsci.2016.08.011>

This is a PDF file of an unedited manuscript that has been accepted for publication. As a service to our customers we are providing this early version of the manuscript. The manuscript will undergo copyediting, typesetting, and review of the resulting proof before it is published in its final form. Please note that during the production process errors may be discovered which could affect the content, and all legal disclaimers that apply to the journal pertain.

Letters to the Editor: Journal of Dermatological Science

JDS-16-406.R1

Ectodermal dysplasia–skin fragility syndrome resulting from a new atypical homozygous cryptic acceptor splice site mutation in *PKP1*

Chao-Kai Hsu,^{a,b,c} Lu Liu,^d Pelin K. Can,^e Emen Kocatürk,^e James R. McMillan,^d Şule Güngör,^e Özge Hürdoğan,^f Aytul Sargan,^g Ece N. Degirmentepe,^e John Y.W. Lee,^a Michael A. Simpson,^h John A. McGrath^a

^aSt John's Institute of Dermatology, King's College London, Guy's Hospital, London, UK

^bDepartment of Dermatology, National Cheng Kung University Hospital, College of Medicine, National Cheng Kung University, Tainan, Taiwan

^cInstitute of Clinical Medicine, College of Medicine, National Cheng Kung University, Tainan, Taiwan

^dViapath, St Thomas' Hospital, London, UK

^eOkmeydanı Training and Research Hospital, Dermatology, Istanbul, Turkey

^fIstanbul University Of Medicine, Histology and Embriology, Istanbul, Turkey

^gOkmeydanı Training and Research Hospital, Pathology, Istanbul, Turkey

^hDivision of Genetics and Molecular Medicine, King's College London, Guy's Hospital, London, UK

Corresponding Author: John McGrath, Dermatology Research Laboratories, Floor 9 Tower Wing, Guy's Hospital, Great Maze Pond, London SE1 9RT, UK. Tel: +44-20-71886409; Fax +44-20-71888050; E-mail: john.mcgrath@kcl.ac.uk

Abbreviations: ectodermal dysplasia–skin fragility (EDSF), Plakophilin-1 (PKP1), polymerase chain reaction (PCR), reverse transcriptase-polymerase chain reaction (RT-PCR)

Keywords: *PKP1*, Plakophilin-1, ectodermal dysplasia–skin fragility syndrome, splice site mutation

The authors have no conflict of interest to declare.

Word count: 995 words in main text, 9 references, 2 figures

Ectodermal dysplasia–skin fragility (EDSF) syndrome (MIM604536) is an autosomal recessive disorder associated with loss-of-function mutations in *PKP1*, encoding the desmosomal protein plakophilin-1 [1]. Clinically, EDSF syndrome is characterized by skin fragility with generalized superficial erosions, patches of scale crust on the trunk and limbs, perioral cracking and inflammation, hypotrichosis, palmoplantar keratoderma with painful fissuring, and other more variable ectodermal anomalies [2, 3]. Recognized as the first genetic disorder of desmosome junctions, EDSF syndrome is now classified as a specific suprabasal form of autosomal recessive epidermolysis bullosa simplex [3]. Following the first report of EDSF syndrome in 1997 [1], only 13 cases have been reported so far. Here, we present a new case caused by a novel homozygous *PKP1* splice site mutation. The molecular pathology in this case is particularly noteworthy as the mutation occurs 9-base pairs upstream from an acceptor splice yet leads to a cryptic acceptor splice site with frameshift, loss of PKP1 expression, and the classic features of EDSF syndrome.

A 27 year-old Turkish female, born to consanguineous parents, had a history of lifelong trauma-induced skin fragility. On examination, she had cheilitis with perioral fissuring (Fig. 1a), hypotrichosis and scalp erosions (Fig. 1b), absence of axillary hair (Fig. 1c), and scattered blisters, erosions and crusts over the face and limbs (Fig. 1d). In addition, the patient had thickened finger-nails (Fig. 1e) and toe-nails (Fig. 1f) with subungual hyperkeratosis, and plantar keratoderma with fissuring (Fig. 1g). She had no problems sweating or with her teeth. No other family members were affected.

Histopathological examination from perilesional skin (arm) revealed hyperkeratosis, acanthosis, and dissociation between keratinocytes (See supplementary Fig. 1Sa). Immunofluorescence microscopy staining for plakophilin 1 showed a complete absence of labeling, and more diffuse intracytoplasmic staining for desmoplakin in contrast to the keratinocyte cell membrane fluorescence in control skin (See supplementary Fig. 1Sb). Transmission electron microscopy showed widening of intercellular spaces between keratinocytes, a reduced number of desmosomes, and markedly condensed tonofilaments with peri-nuclear retraction (See supplementary Fig. 1Sc).

Following informed consent, and in accordance with the Declaration of Helsinki principles, we performed Sanger sequencing on all coding exons and flanking intronic regions of *PKP1* (GenBank NM_001005337.2) using genomic DNA extracted from peripheral blood. A homozygous single nucleotide transition within intron 8, IVS8-9G>A, was identified. Since this location is outside most disease-associated splice site mutations, we initially assumed it was a non-functional polymorphism, although sequencing of *PKP1* failed to

identify any other clear loss-of-function mutations that could be compatible with the absence of PKP1 expression seen on skin microscopy. Moreover, we also found that both parents were heterozygous carriers for this intron 8 single nucleotide transition, and that two unaffected siblings had wild-type sequence (Fig. 2a).

With regard to IVS8-9G>A, this particular variant has not been described before in the Human Gene Mutation Database, Single Nucleotide Database (<http://www.ncbi.nlm.nih.gov/projects/SNP/>), nor in the 1000 Genomes database (<http://www.1000genomes.org/>), nor in the Exome Aggregation Consortium (<http://exac.broadinstitute.org/>) files. Surprisingly, analysis using the *in silico* splicing prediction programs Human Splicing Finder and Fruitfly predicted a new cryptic acceptor splice site for IVS8-9G>A in *PKP1* [4, 5].

The consequences of this splice site mutation on *PKP1* expression were investigated by reverse transcriptase (RT)-PCR analysis using RNA extracted from unwounded patient skin. RNA extraction was performed using the RNeasy Plus Universal Mini kit (Qiagen, Manchester, UK) according to the manufacturer's instructions. The Super-Script™ III First-Strand Synthesis System for RT-PCR (Invitrogen, Carlsbad, CA, USA) was used to reverse-transcribe RNA to cDNA. The cDNA was amplified using primers (5'-ggtggaccctgaggtcttct-3' and 5'-cagggggcagtcatagttgt-3') to obtain a product covering exon 8-9 of *PKP1* cDNA. Sequencing of the RT-PCR fragment (using these primers) showed an insertion of 7 nucleotides before exon 9 (Fig. 2b), that leads to a frameshift and a downstream premature termination codon (p.Ser471Serfs*32; Fig. 2c). Thus the molecular basis of EDSF syndrome in this individual appears to be homozygosity for IVS8-9G>A in *PKP1*.

This aberrant splicing mutation in *PKP1* is unusual. Approximately 10% of disease-causing mutations are located within splice site sequences at exon-intron junctions, with most splice-site mutations occurring at the +1 or +2 positions for donor sites or the -1 or -2 positions for acceptor sites [6]. In EDSF syndrome, 14 different pathogenic mutations in *PKP1* have been reported, which comprise 3 nonsense, 3 frameshift, and 8 splice site mutations (Fig. 2c). The 8 splicing mutations are all intronic, including 3 located at the +1 donor, 2 at the -1 acceptor, and 3 in the -2 acceptor positions. A pathogenic mutation at the -9 position is therefore noteworthy, not only for *PKP1*. Intronic mutations that lead to cryptic splicing are not ultra rare in genetic diseases, although it is easy to initially dismiss a nucleotide change at the -9 position as being non-pathogenic. Thus, our case serves as an important reminder of the spectrum of the less obvious splice site mutations that can form the molecular basis of some diseases. For our *PKP1* mutation, cDNA sequencing indicates

that the mutation induces a cryptic acceptor splice site, leading to an addition of 7 base pairs to the coding sequence which causes a premature termination codon 32 amino acids downstream.

Our patient with EDSF syndrome has similar clinical manifestations and skin pathology to most of the other cases of this desmosomal genodermatosis. PKP1 has an important role in providing stable cohesion to keratinocytes throughout the spinous layer to resist mechanical stress [7], as well as contributing to tight junction biology with implications for the control of cell and tissue growth [8]. Moreover, PKP1 has dynamic roles in cell signaling, for example through interactions with proteins such as focal adhesion kinase [9]. Collectively, these recent observations – and other cell biology data – provide further insight into understanding the complex pathobiology of EDSF syndrome. From a molecular genetics perspective, however, it is important to appreciate that seemingly innocuous mutations outside consensus splice sites can have markedly deleterious effects on gene function that may only be fully appreciated by *in silico* analyses and assessment of gene expression.

Acknowledgement

The authors acknowledge financial support from the Department of Health via the UK National Institute for Health Research (NIHR) Comprehensive Biomedical Research Centre award to Guy's & St Thomas' NHS Foundation Trust in partnership with King's College London and King's College Hospital NHS Foundation Trust.

Conflicts of interest: None declared.

References

- [1] McGrath JA, McMillan JR, Shemanko CS, Runswick SK, Leigh IM, Lane EB, et al., Mutations in the plakophilin 1 gene result in ectodermal dysplasia/skin fragility syndrome, *Nat. Genet.* 17 (1997) 240-244.
- [2] McGrath JA, Hoeger PH, Christiano AM, McMillan JR, Mellerio JE, Ashton GH, et al., Skin fragility and hypohidrotic ectodermal dysplasia resulting from ablation of plakophilin 1, *Br. J. Dermatol.* 140 (1999) 297-307.
- [3] McGrath JA, Mellerio JE, Ectodermal dysplasia-skin fragility syndrome, *Dermatol. Clin.* 28 (2010) 125-129.
- [4] Jian X, Boerwinkle E, Liu X, In silico tools for splicing defect prediction: a survey from the viewpoint of end users, *Genet. Med.* 16 (2014) 497-503.
- [5] Xiong HY, Alipanahi B, Lee LJ, Bretschneider H, Merico D, Yuen RK, et al., RNA splicing. The human splicing code reveals new insights into the genetic determinants of disease, *Science.* 347 (2015) 1254806.
- [6] Krawczak M, Thomas NS, Hundrieser B, Mort M, Wittig M, Hampe J, et al., Single base-pair substitutions in exon-intron junctions of human genes: nature, distribution, and consequences for mRNA splicing, *Hum. Mutat.* 28 (2007) 150-158.
- [7] Keil R, Rietscher K, Hatzfeld M, Antagonistic regulation of intercellular cohesion by plakophilins 1 and 3, *J. Invest. Dermatol.* (2016). [Epub ahead of print]
- [8] Rietscher K, Wolf A, Hause G, Rother A, Keil R, Magin TM, et al., Growth retardation, loss of desmosomal adhesion, and impaired tight junction function identify a unique role of plakophilin 1 in vivo, *J. Invest. Dermatol.* 136 (2016) 1471-1478.
- [9] Masdeu Mdel M, Armendariz BG, Soriano E, Urena JM, Burgaya F, New partners and phosphorylation sites of focal adhesion kinase identified by mass spectrometry, *Biochim. Biophys. Acta.* 1860 (2016) 1388-1394.

Figure Legends**Fig 1. Clinical features of EDSF syndrome.**

The patient displays cheilitis with perioral fissuring (a), erosions and sparse scalp hair (b), absence of axillary hair (c), erosions and crusts over the elbow (d), thickened finger-nails (e) and toe-nails (f) with subungual hyperkeratosis, and plantar keratoderma with fissuring (g).



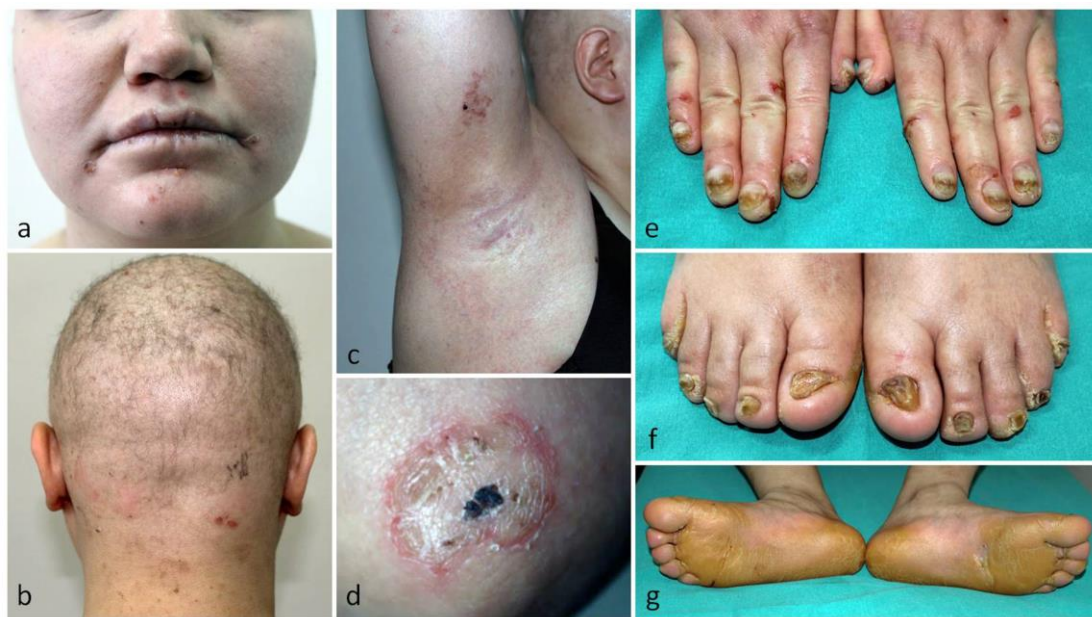

Fig 2. Molecular studies of the *PKP1* splicing mutation

(a) Sanger sequencing of *PKP1* reveals a homozygous mutation (IVS8-9G>A) in the proband's genomic DNA, while both parents are heterozygous carriers and two siblings are wild-type. (b) Sequencing of the cDNA across the exon8/9 border shows the insertion of 7 nucleotides before exon 9. (c) Schematic diagram of the splicing mutation (d) Database of mutations in *PKP1* in EDSF syndrome. Previously described gene mutations are indicated in black and the novel mutation in red. Double arrows indicate homozygous mutations; Joined arrows depict compound heterozygous mutations. Colored circled numbers 1 through 9 refer to the armadillo-domains of the PKP1 protein.

