



King's Research Portal

DOI:

[10.1007/s00429-016-1296-8](https://doi.org/10.1007/s00429-016-1296-8)

Document Version

Publisher's PDF, also known as Version of record

[Link to publication record in King's Research Portal](#)

Citation for published version (APA):

Pieterman, K., Batalle, D., Dudink, J., Tournier, J., Hughes, E. J., Barnett, M., Benders, M. J., Edwards, A. D., Hoebeek, F. E., & Counsell, S. J. (2016). Cerebello-cerebral connectivity in the developing brain. *Brain structure & function*. <https://doi.org/10.1007/s00429-016-1296-8>

Citing this paper

Please note that where the full-text provided on King's Research Portal is the Author Accepted Manuscript or Post-Print version this may differ from the final Published version. If citing, it is advised that you check and use the publisher's definitive version for pagination, volume/issue, and date of publication details. And where the final published version is provided on the Research Portal, if citing you are again advised to check the publisher's website for any subsequent corrections.

General rights

Copyright and moral rights for the publications made accessible in the Research Portal are retained by the authors and/or other copyright owners and it is a condition of accessing publications that users recognize and abide by the legal requirements associated with these rights.

- Users may download and print one copy of any publication from the Research Portal for the purpose of private study or research.
- You may not further distribute the material or use it for any profit-making activity or commercial gain
- You may freely distribute the URL identifying the publication in the Research Portal

Take down policy

If you believe that this document breaches copyright please contact librarypure@kcl.ac.uk providing details, and we will remove access to the work immediately and investigate your claim.

Cerebello-cerebral connectivity in the developing brain

Kay Pieterman^{1,2,3} · Dafnis Batalle¹ · Jeroen Dudink^{2,3,4} · J-Donald Tournier^{1,5} ·
Emer J. Hughes¹ · Madeleine Barnett¹ · Manon J. Benders⁶ · A. David Edwards¹ ·
Freek E. Hoebeek⁴ · Serena J. Counsell¹

Received: 18 November 2015 / Accepted: 22 August 2016
© The Author(s) 2016. This article is published with open access at Springerlink.com

Abstract Disrupted cerebellar development and injury is associated with impairments in both motor and non-motor domains. Methods to non-invasively characterize cerebellar afferent and efferent connections during early development are lacking. The aim of this study was to assess the feasibility of delineating cortico-ponto-cerebellar (CPC) and cerebello-thalamo-cortical (CTC) white matter tracts during brain development using high angular resolution diffusion imaging (HARDI). HARDI data were obtained in 24 infants born between 24⁺⁶ and 39 weeks gestational age (median 33⁺⁴ weeks) and scanned between 29⁺¹ and 44 weeks postmenstrual age (PMA) (median 37⁺¹ weeks).

Probabilistic tractography of CPC and CTC fibers was performed using constrained spherical deconvolution. Connections between cerebellum and contralateral cerebral hemisphere were identified in all infants studied. Fractional anisotropy (FA) values of CTC and CPC pathways increased with increasing PMA at scan ($p < 0.001$). The supratentorial regions connecting to contralateral cerebellum in most subjects, irrespective of PMA at scan, included the precentral cortex, superior frontal cortex, supplementary motor area, insula, postcentral cortex, precuneus, and paracentral lobule. This study demonstrates the feasibility of assessing CTC and CPC white matter connectivity in vivo during the early stages of development. The ability to assess cerebellar connectivity during this critical developmental period may help improve our understanding of the role of the cerebellum in a wide range of neuromotor and neurocognitive disorders.

K. Pieterman and D. Batalle contributed equally.

Electronic supplementary material The online version of this article (doi:10.1007/s00429-016-1296-8) contains supplementary material, which is available to authorized users.

✉ Freek E. Hoebeek
f.hoebeek@erasmusmc.nl

¹ Division of Imaging Sciences and Biomedical Engineering, Centre for the Developing Brain, King's College London, London SE1 7EH, UK

² Department of Neonatology, Erasmus Medical Centre, Sophia Children's Hospital, Rotterdam, The Netherlands

³ Department of Radiology, Erasmus Medical Centre, Rotterdam, The Netherlands

⁴ Department of Neuroscience, Erasmus Medical Centre, Rotterdam, The Netherlands

⁵ Division of Imaging Sciences and Biomedical Engineering, Department of Biomedical Engineering, King's College London, London SE1 7EH, UK

⁶ Department of Perinatology, Wilhelmina Children's Hospital and Brain Center Rudolf Magnus, University Medical Center Utrecht, Utrecht, The Netherlands

Keywords Infant · Brain · Cerebellum · Diffusion MRI · Tractography

Introduction

The cerebellum has traditionally been considered to be involved in motor coordination (Evarts and Thach 1969). However, the role of this structure in non-motor functions such as cognition, emotion and behavior has recently become evident (Buckner, 2013; Schmahmann and Caplan 2006; Schmahmann and Pandya 2008; Tavano et al. 2007; Timmann et al. 2010). In infants, cerebellar lesions may lead to impairments in non-motor as well as motor domains (Law et al. 2011; Limperopoulos et al. 2007, 2009; Tavano et al. 2007; Volpe 2009). The precise pathophysiological mechanisms underlying these deficits are unknown and it

remains unclear whether functional impairments in non-motor domains are a direct consequence of impaired cerebellar development and function, or emerge from disrupted cerebello-cerebral connectivity resulting in impaired cortical development.

Volumetric and epidemiological studies have provided evidence for a potential role of the latter mechanisms during early life (Limperopoulos et al. 2005c; Srinivasan et al. 2006), but a detailed characterization of white matter connectivity between cerebellum and cerebrum during the early stages of development is lacking. Using ex vivo high angular resolution diffusion imaging (HARDI), Takahashi and colleagues were recently able to identify coherent white matter pathways forming the inferior, middle and superior cerebellar peduncles in postmortem human cerebellar specimens ranging from 17 to 38 weeks gestational age (Takahashi et al. 2014). These findings indicate that, during the third trimester of pregnancy, the growth rate of the cerebellum is high (Chang et al. 2000; Volpe 2009), and of particular relevance here, that the cerebello-thalamo-cortical (CTC) and cerebro-ponto-cerebellar (CPC) tracts are maturing. These findings may be particularly important for infants born preterm, before 37 weeks of gestation, as lesions affecting the cerebellum are commonly observed during this critical period (Limperopoulos et al. 2005a; Steggerda et al. 2013; Zayek et al. 2012). In addition, abnormalities in the development of cerebro-cerebellar connections are implicated in autism spectrum disorders (ASD) (Marko et al. 2015; Wegiel et al. 2014) and attention deficit hyperactivity disorder (ADHD) (Tomasi and Volkow 2012; Wang et al. 2013). As such, there is a clear need for a tool that allows non-invasive assessment of cerebellar afferent and efferent maturation following preterm birth and in infants considered high-risk for neurocognitive and behavioral disorders.

Diffusion MRI (dMRI) allows white matter structure to be characterised by mapping water molecular motion in tissue. dMRI tractography delineates the trajectories of white matter fibres and enables tract-specific measures to be obtained, allowing comparison of corresponding fasciculi between individuals. The most commonly used approach to analyse dMRI data is the diffusion tensor (DT) model. However, DT approaches to study white matter are limited in their ability to resolve crossing fibres in the brain, which impacts on the reliability of fibre-tracking (Farquharson et al. 2013). A number of approaches based on HARDI, including the constrained spherical deconvolution (CSD) technique (Tournier et al. 2007), allow multiple fibre orientations to be resolved. In adults, CSD approaches provide improved accuracy of tract delineation compared to DT based methods (Farquharson et al. 2013) and are able to delineate pathways connecting cerebellar hemispheres with contralateral cerebral cortex (Palesi et al. 2015).

The aim of this study was to assess the performance of these methods (HARDI data analysed with CSD) in delineating the CTC and CPC pathways in infants between 29 and 44 weeks postmenstrual age (PMA), and to assess the maturation of these pathways over this age range.

Methods

Research Ethics Committee approval for MR imaging was granted by the West London National Research Ethics Committee (12/LO/1247) and written parental consent was obtained prior to MRI.

Subjects

Inclusion criteria for this study were MR imaging with HARDI performed ≤ 44 weeks PMA. Exclusion criteria were congenital malformations, evidence of focal lesions on MRI in the cerebrum or cerebellum, or motion corrupted images (>5 dMRI volumes). Nine infants had >5 corrupt dMRI volumes and two had focal lesions on MRI [haemorrhage in posterior periventricular white matter ($n = 1$) and extensive punctate lesions throughout the white matter ($n = 1$)], and were excluded from subsequent analysis. Our final study group included twenty-four infants [15 male; 22 infants born preterm, <37 weeks gestational age (GA), and two healthy term controls]. The median GA of the infants was 33^{+4} (range 24^{+6} – 39) weeks and the median PMA at scan was 37^{+1} (29^{+1} – 44) weeks. Perinatal clinical details of the infants are described in Table 1.

MR imaging

MR imaging was performed on a 3T Philips Achieva system (Best, The Netherlands) sited on the neonatal intensive care unit using a 32-channel head coil. 3D MPAGE [repetition time (TR) = 17 ms, echo time (TE) = 4.6 ms, flip angle 13° , voxel size:

Table 1 Perinatal clinical characteristics of the infants

Clinical characteristic	
GA at birth (median, range)	33^{+4} (24^{+6} – 39) weeks
PMA at scan (median, range)	37^{+1} (29^{+1} – 44) weeks
Days respiratory support (median, range) ^a	0 (0–134) days
Necrotising enterocolitis	4 infants
Small for gestational age ^b	8 infants

^a Total days requiring mechanical ventilation, continuous positive airways pressure and supplementary oxygen

^b Defined at <10 th birthweight centile

$0.82 \times 0.82 \times 0.8$ mm, scanning time of 7 minutes], T2 weighted fast spin echo (TR = 8670 ms, TE = 160 ms, flip angle 90° , slice thickness 2 mm with 1 mm overlapping slices, in-plane resolution 1.14×1.14 mm, scanning time of 4 minutes) and HARDI data were obtained. HARDI data were acquired in 64 non-collinear directions with b value of 2500 s/mm^2 , 4 non-diffusion weighted images (b0), resolution 2 mm isotropic, a SENSE factor of 2 and scanning time of 16 min. TR and TE were 9000 and 62 ms, respectively.

All examinations were supervised by a pediatrician experienced in MR imaging procedures. Pulse oximetry, temperature and electrocardiography data were monitored throughout. Ear protection was used, comprising earplugs moulded from a silicone-based putty (President Putty, Coltene Whaledent, Mahwah, NJ, USA) placed in the external auditory meatus and neonatal earmuffs (Mini-Muffs, Natus Medical Inc., San Carlos, CA, USA). Preterm infants at term equivalent age were sedated with oral chloral hydrate (25–50 mg/kg) prior to scanning. Term controls and preterm infants <37 weeks PMA at scanning were not sedated.

Data processing

All scans were visually inspected in three orthogonal planes prior to subsequent analysis and motion corrupted dMRI volumes were removed (only datasets with ≤ 5 motion-corrupted volumes were included). Diffusion data was corrected for eddy currents and motion using the eddy algorithm available within FSL 5.0 (Andersson and Sotiropoulos 2015a, b).

T2 images were anatomically parcellated in left and right cerebellar hemisphere and 90 supratentorial brain regions by a spatial non-rigid registration of the AAL neonatal brain atlas (Shi et al. 2011) using a consistent version (Tristan-Vega and Arribas 2007) of a block matching algorithm (Warfield et al. 2002). White and grey matter tissue segmentation was performed using a neonatal specific segmentation algorithm (Makropoulos et al. 2014). Following parcellation and segmentation, T2 weighted images were non-rigidly registered to the b0 image and anatomical labels were propagated onto the diffusion data.

Tractography

Fiber orientation distributions (FOD) were estimated by CSD (Tournier et al. 2007, 2008) at each voxel using a harmonic order (λ_{max}) of 8. Tractography was performed using seed, waypoint and target regions derived from the anatomical parcellations and manual delineation. Similar to previous studies (Palesi et al. 2015), to isolate the

contralateral pathway it was necessary to place contralateral targets for the CTC and CPC tracts (Figure S1). To delineate the CTC tract, manually drawn seed regions were placed in the superior cerebellar peduncle where it enters the brainstem, with target regions consisting the whole of the ipsilateral cerebellar gray matter and contralateral cerebral cortical grey matter. Waypoint regions were contralateral thalamus and a manually delineated mid-sagittal section through the mesencephalon. To delineate the CPC tract, a manually delineated seed region was placed in the cerebral peduncle and target regions were contralateral cerebellar gray matter and ipsilateral cerebral gray matter with an exclusion mask in the mid-sagittal mesencephalon, forcing fibres to cross at the level of the pons. In this case an exclusion region was also placed in the thalamus. For each tract, 1000 streamlines were generated using probabilistic tractography available in MRtrix (Tournier et al. 2012). In addition, the DT model was also obtained for each subject, and fractional anisotropy (FA) of each voxel was calculated.

To examine connections between the cerebellum and contra-lateral cortex in more detail, tractography streamlines were analysed to establish which regions in the cortex defined by the AAL atlas were connected to contralateral cerebellum in each subject. This way, we reported which connections (≥ 10 streamlines) were reconstructed in most infants ($\geq 75\%$ of cases) throughout this developmental period. The percentage of streamlines connecting each region was calculated by determining the ratio of streamlines connecting each AAL region over the total number of streamlines. The association between increasing PMA at scan and the average FA value and percentage of streamlines was calculated by means of partial Spearman's correlations using GA at birth as a co-variable. Multiple comparisons were controlled by means of a false discovery rate (FDR) procedure, controlling alpha error to 5% (Benjamini et al. 2006).

Statistical analysis was performed using SPSS 21.0 (SPSS, Chicago, IL) and MATLAB (2012b, The MathWorks Inc., Natick, MA). Computational algorithms were also implemented using MATLAB.

Results

Coherent white matter pathways between cerebellar and cerebral cortices were reconstructed in all infants studied, suggesting that extensive white matter connections between cerebellum and cerebrum are already established at 29 weeks gestational age. We identified pathways passing through the superior cerebellar peduncle, crossing at the mesencephalon (Fig. 1a) and connecting to the contralateral thalamus and cerebral cortex (CTC tracts).

Fig. 1 Reconstruction of cerebello-thalamo-cortical tract (CTC, red-yellow) and cortico-ponto-cerebellar tract (CPC, blue-green) in an infant born at 33 weeks and imaged at 40 weeks PMA with FOD plots overlaid on the diffusion data. **a** Crossing fibres of the CTC tract at the level of the mesencephalon. **b** Crossing fibres of the CPC tract at the level of the pons. **c** 3D reconstruction of both tracts



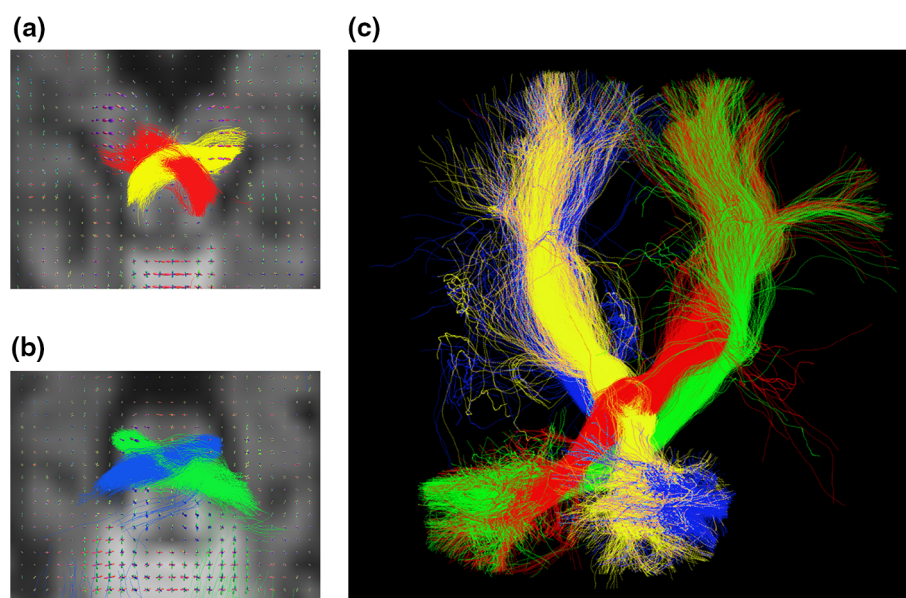

Delineating pathways passing through the cerebral peduncle and connecting to contralateral cerebellum enabled visualisation of the CPC pathways (Fig. 1b). Figure 1c shows CTC and CPC pathways in a representative subject. FA values across the whole CTC and CPC pathways increased significantly with increasing PMA at scan ($p < 0.001$) (Fig. 2).

Using cortical parcellation, we were able to highlight regionally specific development of cerebro-cerebellar connectivity between the early preterm period and term equivalent. A set of cerebellar pathways connecting with supratentorial regions was reconstructed consistently (≥ 10 streamlines) for most ($\geq 75\%$) subjects irrespectively of age at scan (Fig. 3a; Table 2). For the CPC tracts, those regions were: the precentral cortex bilaterally, superior frontal cortex bilaterally, supplementary motor area bilaterally, insula bilaterally, postcentral cortex bilaterally, left precuneus, and left paracentral lobule (Fig. 3b). For the CTC tracts these regions included: precentral cortex bilaterally, right superior frontal cortex, supplementary motor area bilaterally, postcentral cortex bilaterally, left precuneus, and paracentral lobule bilaterally (Fig. 3c). We assessed the characteristics (age at MRI and GA at birth) of the infants in whom a specific tract was not reconstructed and observed that lower age at MRI was associated with an inability to delineate connections between left supplementary motor area and the CPC tract ($p = 0.019$, uncorrected). There was no relationship between age at scan or GA at birth and the ability to delineate any of the other cerebral-cerebellar connections (Supplementary Table 1).

We also assessed the change in connectivity between 29 and 44 weeks PMA by assessing the correlation of the percentage of streamlines and average FA connecting

cerebellum with different cortical regions through CPC and CTC tracts. For the CPC tracts, the percentage of streamlines connecting to right supplementary motor area [Spearman's correlation coefficient (ρ) = 0.651, FDR-adjusted $p = 0.030$] increased significantly with PMA at scan. The average FA of the CPC tract connecting to the left postcentral gyrus ($\rho = 0.595$, FDR-adjusted $p = 0.033$) was positively correlated with PMA at scan.

For the CTC tracts, the percentage of streamlines connecting to the left supplementary motor area ($\rho = 0.588$, FDR-adjusted $p = 0.025$) was positively correlated with PMA at scan and the percentage of streamlines connecting to the right postcentral gyrus ($\rho = -0.580$, FDR-adjusted $p = 0.025$) was negatively correlated with PMA at scan.

Discussion

In this study we demonstrate the feasibility of delineating the CTC and CPC tracts in infants as young as 29 weeks gestational age in vivo. The CTC and CPC pathways are multi-synapse and characterized by a high degree of convergence and divergence (fanning) along their trajectory. Furthermore, between the cerebellar and cerebral cortex, tracts pass through micro structurally complex regions, including crossing axonal fascicles at the level of the brainstem (Arnts et al. 2014). Delineating connections between cerebellar and cerebral cortex using diffusion tractography is, therefore, challenging and to our knowledge there have been no previous studies in the developing brain in vivo. The CSD based probabilistic approach used here, in combination with HARDI data, was able to reconstruct pathways that corresponded well to anatomical

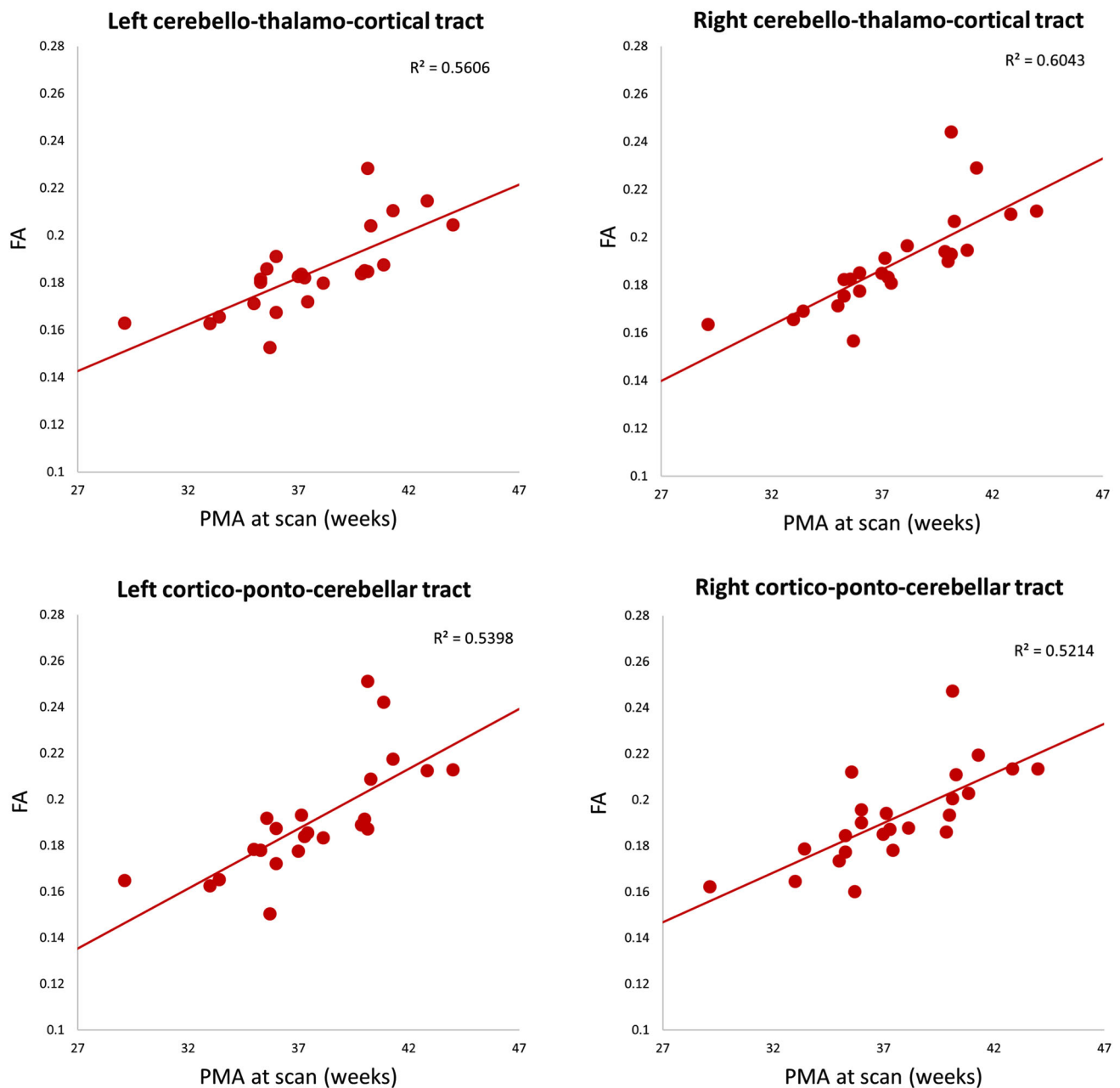

Fig. 2 Fractional anisotropy values of whole cerebello-thalamo cortical tract (CTC) and cortico-ponto-cerebellar tract (CPC), plotted against PMA at scan (*horizontal axis*) for each subject

dissections (Arnts et al. 2014; Naidich et al. 2008; Perrini et al. 2013) and tracer studies of these tracts (Angaut et al. 1985; Green and Wingate 2014; Martin et al. 1987; Sawyer et al. 1994; Teune et al. 2000).

We identified connections between the cerebellum and a wide range of supratentorial brain regions, including both motor and non-motor domains. Throughout this developmental period, connections were identified between the cerebellum and supratentorial brain regions thought to be mainly involved in motor coordination, including the primary motor cortex, supplementary motor area, precentral

gyrus and postcentral gyrus (Chouinard and Paus 2006; Hardwick et al. 2013; Potgieser et al. 2014). However, connections were also identified between the cerebellum and the superior frontal gyrus and insula. The superior frontal gyrus is considered to play a role in cognition, self-awareness, working memory, attention and language processing (Cutini et al. 2008; du Boisgueheneuc et al. 2006; Goldberg et al. 2006; Kamali et al. 2014a, b; Koenigs et al. 2009; Tully et al. 2014; Wang et al. 2015). The insular cortex is believed to play a major role in consciousness, emotion and perception of pain and auditory signals

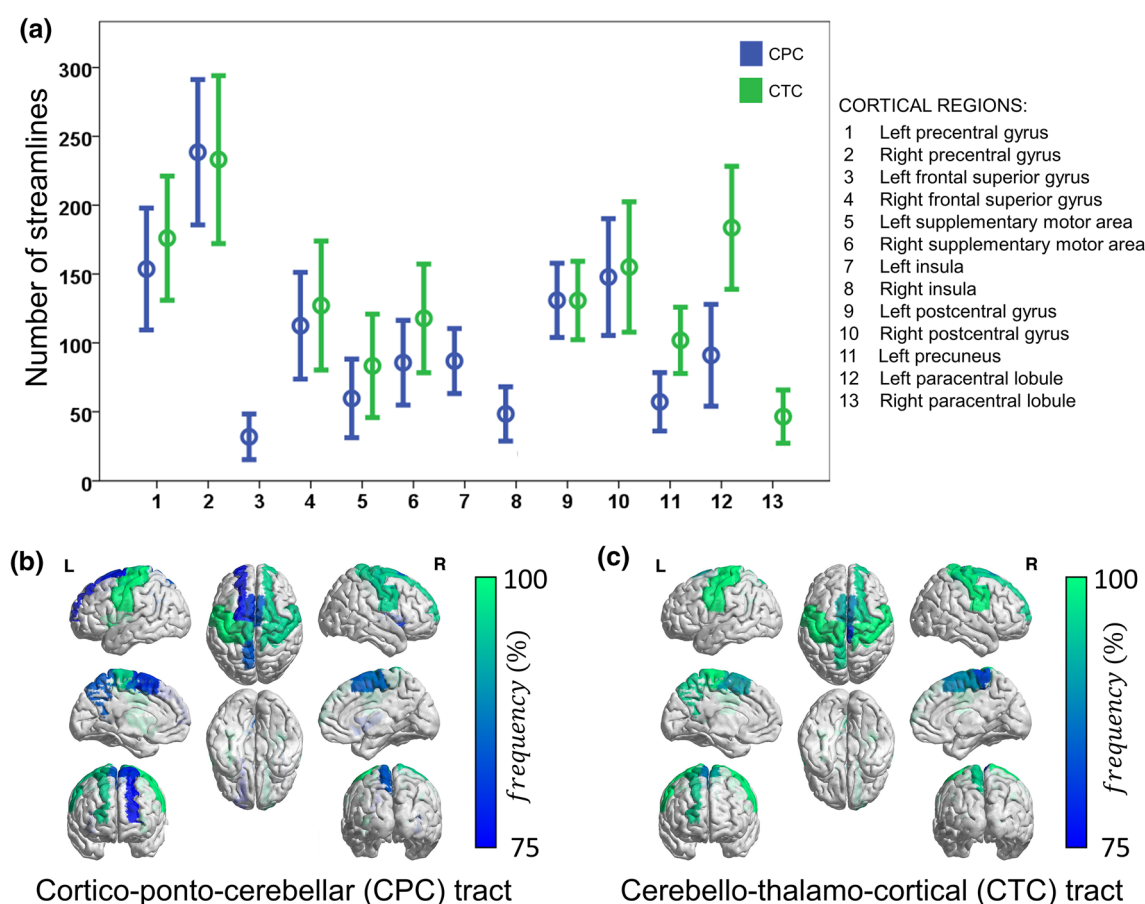

Fig. 3 **a** Number of streamlines (mean and 95 % CI) reconstructed connecting cortical regions to contralateral cerebellar regions for cerebello-thalamo-cortical tract (CTC) and cortico-ponto-cerebellar tract (CPC). Cortical regions connected to contralateral cerebellar

regions in at least 75 % of the subjects with more than ten streamlines through **b** CPC and **c** CTC tract. Color map shows frequency (%) of connections across the whole population

Table 2 Percentage of infants in whom cerebello-cortical pathways (≥ 10 streamlines) were identified

Cortical region	CTC (%)	CPC (%)
Left precentral gyrus	100	100
Right precentral gyrus	100	96
Left superior frontal lobe	67	75
Right superior frontal lobe	96	96
Left supplementary motor area	88	79
Right supplementary motor area	83	79
Left insula	67	100
Right insula	50	79
Left postcentral gyrus	100	100
Right postcentral gyrus	100	96
Left precuneus	96	79
Left paracentral lobe	100	96
Right paracentral lobe	75	67

(Bamiou et al. 2003; Brooks et al. 2005; Craig 2009; Sander and Scheich 2005; Steinbrink et al. 2009; Uddin 2015). These results are in line with the results of Palesi

et al. (2015), in which CSD-based tractography suggested prominent connectivity of CTC fibers to non-motor cortical areas in adults (Palesi et al. 2015).

Previous dMRI studies assessing the developing brain have shown increases in FA in supratentorial white matter in the period prior to normal term birth (Braga et al. 2015; Bui et al. 2006; Gao et al. 2009; Huppi et al. 1998; Kersbergen et al. 2014), consistent with increased fibre density. Elegant ex vivo studies from 17 weeks GA have shown similar findings in the white matter pathways of the cerebellum (Takahashi et al. 2014). We observed that FA values across the whole of the CPC and CTC pathways increased with increasing maturity. As these pathways pass through multi-synaptic nuclei, FA values in these grey matter regions will be included in the measured FA, but the proportion of voxels containing largely grey matter will be relatively small compared to voxels containing white matter fibres. Furthermore, we were able to depict changes in connectivity between 29 and 44 weeks PMA by assessing the percentage of fibres and average FA of streamlines to distinct cortical areas. Significant

correlations were observed with average FA of CPC streamlines connecting to left postcentral gyrus and with the percentage of streamlines connecting CPC and CTC tracts with right and left supplementary motor area, respectively, suggesting regional variation in microstructural changes during this period. The sample size in this study was relatively small, and we used stringent corrections for multiple comparisons. Further studies including more infants may identify significant maturational changes in additional CTC and CPC pathways. We are aware of limitations of assessing streamline count (Jones et al. 2013) and so chose to assess our results as a percentage of streamlines in the CTC and CPC pathways.

There are some limitations to our study, which are inherent to all studies using dMRI to characterise neuroanatomy and have been succinctly described recently (Palesi et al. 2015). Despite validation studies showing that diffusion characteristics correspond well with white matter alignment (Gao et al. 2013; Hubbard et al. 2015; Seehaus et al. 2013), the technique is not comparable to invasive axonal tracing and related techniques. Delineating multi-synaptic pathways, including the CPC and CTC, is challenging and the sharp turning-angle of the CPC at the level of the pontine nuclei is problematic for most tracking algorithms, which typically operate with an assumption of low streamline curvature. Indeed, as in previous studies (Palesi et al. 2015), both ipsi- and contra-lateral pathways were delineated when contralateral waypoints were not included in the protocol. We addressed this issue using a probabilistic tractography algorithm, in combination with strong constraints imposed on the tractography by placing ROIs based on prior anatomical knowledge to depict these pathways. The optimal b value and number of diffusion weighted gradients for robust estimation of multiple fibre directions in the neonatal brain have not been defined. Simulation studies using adult parameters suggest that b values between 2200 and 2800 s/mm² are optimal for fibre orientation estimation (Alexander and Barker 2005) and increasing b values beyond 3000 s/mm² does not improve angular contrast to noise ratio in vivo (Tournier et al. 2013). While a minimum of 45 independent gradient directions are required to fully characterize the diffusion weighted signal at this b value in adults, acquiring more than this minimum number is recommended to increase signal to noise ratio (Tournier et al. 2013). In this study we used a b value of 2500 s/mm² and 64 non-collinear directions; however, further work is required to determine the optimal b value and number of distinct directions required for HARDI in neonates.

Cerebellar dysmaturation and injury is associated with a wide range of neuromotor, neurocognitive and behavioral disorders including ASD (Wang et al. 2014; Wegiel et al. 2014), ADHD (Berquin et al. 1998; Tomasi and Volkow 2012; Wang et al. 2013) as well as with preterm birth. For

ASD, specific alterations in cerebellar anatomy have been identified (Carper and Courchesne 2000; Courchesne et al. 1988; D'Mello et al. 2015; Fatemi et al. 2012), and the presence of cerebellar injury at birth is suggested to be the largest single non-heritable risk factor for developing ASD (Wang et al. 2014). In infants diagnosed with ADHD, altered cerebellar activity (Kucyi et al. 2015; Wang et al. 2013) and connectivity (Takahashi et al. 2010; Tomasi and Volkow 2012; van Ewijk et al. 2012) patterns have been identified using resting state fMRI and dMRI, as well as anatomical cerebellar abnormalities (Berquin et al. 1998; Bledsoe et al. 2011; Stoodley 2014).

The pre- and early postnatal periods are considered crucial for morphogenesis, growth and differentiation (Volpe 2009) and the cerebellum is vulnerable to disrupted development during this critical timeframe (Limperopoulos et al. 2005a, 2009; Ranger et al. 2015; Volpe 2009; Zayek et al. 2012), putting preterm-born infants at risk for developing neurodevelopmental sequelae related to disrupted cerebellar microstructure (Haines et al. 2013; Limperopoulos et al. 2005b, 2007; Messerschmidt et al. 2008). Characterizing cerebellar microstructure and development during this developmental process may help clarify injurious mechanisms that give rise to disrupted cerebellar structure and function. The impact of aberrant cerebellar output on motor and non-motor functions, for example, remains to be elucidated. However, there is increasing evidence for crossed cerebellar diaschisis, that is impaired functional connectivity and cerebellar growth, in infants with unilateral supra-tentorial lesions (Limperopoulos et al. 2005c). In addition, MRI studies in preterm infants have highlighted impaired development of the contralateral cerebral hemisphere following cerebellar injury that is largely confined to cerebral regions activated by afferent pathways from the contralateral cerebellum (Limperopoulos et al. 2010). Of note, cerebellar injury in this population leads not only to impaired growth of remote cerebral cortical regions but also to domain-specific functional impairments (Limperopoulos et al. 2014). There is, therefore, a pressing need for approaches that are able to characterize non-invasively cortico-cerebellar and cerebello-cortical development.

In summary, in this study we have demonstrated the feasibility of delineating cortico-ponto-cerebellar and cerebello-thalamo-cortical tracts in vivo during the early stages of development, using HARDI in combination with the CSD based probabilistic tractography. The ability to assess normal and impaired cerebro-cerebellar connectivity during this critical period will help elucidate the impact of cerebellar lesions on connections to the cerebrum and improve our understating of the role of the cerebellum in a wide range of pervasive neuromotor and neurocognitive disorders.

Acknowledgments We thank the families who took part in the study and our colleagues in the Neonatal Intensive Care Unit at St Thomas' Hospital.

Compliance with ethical standards

Funding This work was supported by the Medical Research Council (UK) (Grant Nos.: MR/K006355/1 and MR/LO11530/1), and the Department of Health via the National Institute for Health Research (NIHR) Comprehensive Biomedical Research Centre award to Guy's and St Thomas' NHS Foundation Trust in partnership with King's College London and King's College Hospital NHS Foundation Trust. K. Pieterman was supported by the Royal Netherlands Academy of Arts and Sciences (Ter Meulen grant) and F. E. Hoebeek by The Netherlands organization for scientific research (NWO-VIDI 016.121.346, TOP-GO L.10.066).

Open Access This article is distributed under the terms of the Creative Commons Attribution 4.0 International License (<http://creativecommons.org/licenses/by/4.0/>), which permits unrestricted use, distribution, and reproduction in any medium, provided you give appropriate credit to the original author(s) and the source, provide a link to the Creative Commons license, and indicate if changes were made.

References

- Alexander DC, Barker GJ (2005) Optimal imaging parameters for fiber-orientation estimation in diffusion MRI. *Neuroimage* 27:357–367
- Andersson JLR, Sotiropoulos SN (2015a) An integrated approach to correction for off-resonance effects and subject movement in diffusion MR imaging. *Neuroimage*. doi:10.1016/j.neuroimage.2015.10.019 (Epub ahead of print)
- Andersson JLR, Sotiropoulos SN (2015b) Non-parametric representation and prediction of single- and multi-shell diffusion-weighted MRI data using Gaussian processes. *Neuroimage*. doi:10.1016/j.neuroimage.2015.07.067 (Epub ahead of print)
- Angaut P, Cicirata F, Serapide F (1985) Topographic organization of the cerebellothalamic projections in the rat. An autoradiographic study. *Neuroscience* 15:389–401
- Arnts H, Kleinnijenhuis M, Kooloos JG, Schepens-Franke AN, van Cappellen van Walsum AM (2014) Combining fiber dissection, plastination, and tractography for neuroanatomical education: revealing the cerebellar nuclei and their white matter connections. *Anat Sci Educ* 7:47–55
- Bamiou DE, Musiek FE, Luxon LM (2003) The insula (Island of Reil) and its role in auditory processing. Literature review. *Brain Res Brain Res Rev* 42:143–154
- Benjamini Y, Krieger AM, Yekutieli D (2006) Adaptive linear step-up procedures that control the false discovery rate. *Biometrika* 93:491–507
- Berquin PC, Giedd JN, Jacobsen LK, Hamburger SD, Krain AL, Rapoport JL, Castellanos FX (1998) Cerebellum in attention-deficit hyperactivity disorder: a morphometric MRI study. *Neurology* 50:1087–1093
- Bledsoe JC, Semrud-Clikeman M, Pliszka SR (2011) Neuroanatomical and neuropsychological correlates of the cerebellum in children with attention-deficit/hyperactivity disorder—combined type. *J Am Acad Child Adolesc Psychiatry* 50:593–601
- Braga RM, Roze E, Ball G, Merchant N, Tusor N, Arichi T, Edwards D, Rueckert D, Counsell SJ (2015) Development of the corticospinal and callosal tracts from extremely premature birth up to 2 years of age. *PLoS One* 10:e0125681
- Brooks JC, Zambreanu L, Godinez A, Craig AD, Tracey I (2005) Somatotopic organisation of the human insula to painful heat studied with high resolution functional imaging. *Neuroimage* 27:201–209
- Buckner RL (2013) The cerebellum and cognitive function: 25 years of insight from anatomy and neuroimaging. *Neuron* 80:807–815
- Bui T, Daire JL, Chalard F, Zaccaria I, Alberti C, Elmaleh M, Garel C, Luton D, Blanc N, Sebag G (2006) Microstructural development of human brain assessed in utero by diffusion tensor imaging. *Pediatr Radiol* 36:1133–1140
- Carper RA, Courchesne E (2000) Inverse correlation between frontal lobe and cerebellum sizes in children with autism. *Brain* 123(Pt 4):836–844
- Chang CH, Chang FM, Yu CH, Ko HC, Chen HY (2000) Assessment of fetal cerebellar volume using three-dimensional ultrasound. *Ultrasound Med Biol* 26:981–988
- Chouinard PA, Paus T (2006) The primary motor and premotor areas of the human cerebral cortex. *Neuroscientist* 12:143–152
- Courchesne E, Yeung-Courchesne R, Press GA, Hesselink JR, Jernigan TL (1988) Hypoplasia of cerebellar vermal lobules VI and VII in autism. *N Engl J Med* 318:1349–1354
- Craig AD (2009) How do you feel—now? The anterior insula and human awareness. *Nat Rev Neurosci* 10:59–70
- Cutini S, Scatturin P, Menon E, Bisiacchi PS, Gamberini L, Zorzi M, Dell'Acqua R (2008) Selective activation of the superior frontal gyrus in task-switching: an event-related fNIRS study. *Neuroimage* 42:945–955
- D'Mello AM, Crocetti D, Mostofsky SH, Stoodley CJ (2015) Cerebellar gray matter and lobular volumes correlate with core autism symptoms. *Neuroimage Clin* 7:631–639
- du Boisgueheneuc F, Levy R, Volle E, Seassau M, Duffau H, Kinkingnehun S, Samson Y, Zhang S, Dubois B (2006) Functions of the left superior frontal gyrus in humans: a lesion study. *Brain* 129:3315–3328
- Evarts EV, Thach WT (1969) Motor mechanisms of the CNS: cerebrotocerebellar interrelations. *Annu Rev Physiol* 31:451–498
- Farquharson S, Tournier JD, Calamante F, Fabinyi G, Schneider-Kolsky M, Jackson GD, Connelly A (2013) White matter fiber tractography: why we need to move beyond DTI. *J Neurosurg* 118:1367–1377
- Fatemi SH, Aldinger KA, Ashwood P, Bauman ML, Blaha CD, Blatt GJ, Chauhan A, Chauhan V, Dager SR, Dickson PE, Estes AM, Goldowitz D, Heck DH, Kemper TL, King BH, Martin LA, Millen KJ, Mittleman G, Mosconi MW, Persico AM, Sweeney JA, Webb SJ, Welsh JP (2012) Consensus paper: pathological role of the cerebellum in autism. *Cerebellum* 11:777–807
- Gao W, Lin W, Chen Y, Gerig G, Smith JK, Jewells V, Gilmore JH (2009) Temporal and spatial development of axonal maturation and myelination of white matter in the developing brain. *AJNR Am J Neuroradiol* 30:290–296
- Gao Y, Choe AS, Stepniewska I, Li X, Avison MJ, Anderson AW (2013) Validation of DTI tractography-based measures of primary motor area connectivity in the squirrel monkey brain. *PLoS One* 8:e75065
- Goldberg IL, Harel M, Malach R (2006) When the brain loses its self: prefrontal inactivation during sensorimotor processing. *Neuron* 50:329–339
- Green MJ, Wingate RJ (2014) Developmental origins of diversity in cerebellar output nuclei. *Neural Dev* 9:1
- Haines KM, Wang W, Pierson CR (2013) Cerebellar hemorrhagic injury in premature infants occurs during a vulnerable developmental period and is associated with wider neuropathology. *Acta Neuropathol Commun* 1:69

- Hardwick RM, Rottschy C, Miall RC, Eickhoff SB (2013) A quantitative meta-analysis and review of motor learning in the human brain. *Neuroimage* 67:283–297
- Hubbard PL, Zhou FL, Eichhorn SJ, Parker GJ (2015) Biomimetic phantom for the validation of diffusion magnetic resonance imaging. *Magn Reson Med* 73:299–305
- Huppi PS, Maier SE, Peled S, Zientara GP, Barnes PD, Jolesz FA, Volpe JJ (1998) Microstructural development of human newborn cerebral white matter assessed in vivo by diffusion tensor magnetic resonance imaging. *Pediatr Res* 44:584–590
- Jones DK, Knosche TR, Turner R (2013) White matter integrity, fiber count, and other fallacies: the do's and don'ts of diffusion MRI. *Neuroimage* 73:239–254
- Kamali A, Flanders AE, Brody J, Hunter JV, Hasan KM (2014a) Tracing superior longitudinal fasciculus connectivity in the human brain using high resolution diffusion tensor tractography. *Brain Struct Funct* 219:269–281
- Kamali A, Sair HI, Radmanesh A, Hasan KM (2014b) Decoding the superior parietal lobule connections of the superior longitudinal fasciculus/arcuate fasciculus in the human brain. *Neuroscience* 277:577–583
- Kersbergen KJ, Leemans A, Groenendaal F, van der Aa NE, Viergever MA, de Vries LS, Benders MJ (2014) Microstructural brain development between 30 and 40 weeks corrected age in a longitudinal cohort of extremely preterm infants. *Neuroimage* 103:214–224
- Koenigs M, Barbey AK, Postle BR, Grafman J (2009) Superior parietal cortex is critical for the manipulation of information in working memory. *J Neurosci* 29:14980–14986
- Kucyi A, Hove MJ, Biederman J, Van Dijk KR, Valera EM (2015) Disrupted functional connectivity of cerebellar default network areas in attention-deficit/hyperactivity disorder. *Hum Brain Mapp* 36:3373–3386
- Law N, Bouffet E, Laughlin S, Laperriere N, Briere ME, Strother D, McConnell D, Hukin J, Fryer C, Rockel C, Dickson J, Mabbott D (2011) Cerebello-thalamo-cerebral connections in pediatric brain tumor patients: impact on working memory. *Neuroimage* 56:2238–2248
- Limperopoulos C, Benson CB, Bassan H, Disalvo DN, Kinnamon DD, Moore M, Ringer SA, Volpe JJ, du Plessis AJ (2005a) Cerebellar hemorrhage in the preterm infant: ultrasonographic findings and risk factors. *Pediatrics* 116:717–724
- Limperopoulos C, Soul JS, Gauvreau K, Huppi PS, Warfield SK, Bassan H, Robertson RL, Volpe JJ, du Plessis AJ (2005b) Late gestation cerebellar growth is rapid and impeded by premature birth. *Pediatrics* 115:688–695
- Limperopoulos C, Soul JS, Haidar H, Huppi PS, Bassan H, Warfield SK, Robertson RL, Moore M, Akins P, Volpe JJ, du Plessis AJ (2005c) Impaired trophic interactions between the cerebellum and the cerebrum among preterm infants. *Pediatrics* 116:844–850
- Limperopoulos C, Bassan H, Gauvreau K, Robertson RL Jr, Sullivan NR, Benson CB, Avery L, Stewart J, Soul JS, Ringer SA, Volpe JJ, duPlessis AJ (2007) Does cerebellar injury in premature infants contribute to the high prevalence of long-term cognitive, learning, and behavioral disability in survivors? *Pediatrics* 120:584–593
- Limperopoulos C, Robertson RL, Sullivan NR, Bassan H, du Plessis AJ (2009) Cerebellar injury in term infants: clinical characteristics, magnetic resonance imaging findings, and outcome. *Pediatr Neurol* 41:1–8
- Limperopoulos C, Chilingaryan G, Guizard N, Robertson RL, Du Plessis AJ (2010) Cerebellar injury in the premature infant is associated with impaired growth of specific cerebral regions. *Pediatr Res* 68:145–150
- Limperopoulos C, Chilingaryan G, Sullivan N, Guizard N, Robertson RL, du Plessis AJ (2014) Injury to the premature cerebellum: outcome is related to remote cortical development. *Cereb Cortex* 24:728–736
- Makropoulos A, Gousias IS, Ledig C, Aljabar P, Serag A, Hajnal JV, Edwards AD, Counsell SJ, Rueckert D (2014) Automatic whole brain MRI segmentation of the developing neonatal brain. *IEEE Trans Med Imaging* 33:1818–1831
- Marko MK, Crocetti D, Hulst T, Donchin O, Shadmehr R, Mostofsky SH (2015) Behavioural and neural basis of anomalous motor learning in children with autism. *Brain* 138:784–797
- Martin GF, Cabana T, Hazlett JC, Ho R, Waltzer R (1987) Development of brainstem and cerebellar projections to the diencephalon with notes on thalamocortical projections: studies in the North American opossum. *J Comp Neurol* 260:186–200
- Messerschmidt A, Fuiko R, Prayer D, Brugger PC, Boltshauser E, Zoder G, Sterniste W, Weber M, Birnbacher R (2008) Disrupted cerebellar development in preterm infants is associated with impaired neurodevelopmental outcome. *Eur J Pediatr* 167:1141–1147
- Naidich TP, Duvernoy HM, Delman BN, Sorensen AG, Kollias SS, Haacke EM (2008) Duvernoy's atlas of the human brain stem and cerebellum. Springer, Berlin
- Palesi F, Tournier JD, Calamante F, Muhlert N, Castellazzi G, Chard D, D'Angelo E, Wheeler-Kingshott CA (2015) Contralateral cerebello-thalamo-cortical pathways with prominent involvement of associative areas in humans in vivo. *Brain Struct Funct* 220:3369–3384
- Perrini P, Tiezzi G, Castagna M, Vannozzi R (2013) Three-dimensional microsurgical anatomy of cerebellar peduncles. *Neurosurg Rev* 36:215–224 (**discussion 224–225**)
- Potgieser AR, de Jong BM, Wagemakers M, Hoving EW, Groen RJ (2014) Insights from the supplementary motor area syndrome in balancing movement initiation and inhibition. *Front Hum Neurosci* 8:960
- Ranger M, Zwicker JG, Chau CM, Park MT, Chakravarthy MM, Poskitt K, Miller SP, Bjornson BH, Tam EW, Chau V, Synnes AR, Grunau RE (2015) Neonatal pain and infection relate to smaller cerebellum in very preterm children at school age. *J Pediatr* 167:292–298
- Sander K, Scheich H (2005) Left auditory cortex and amygdala, but right insula dominance for human laughing and crying. *J Cogn Neurosci* 17:1519–1531
- Sawyer SF, Young SJ, Groves PM, Tepper JM (1994) Cerebellar-responsive neurons in the thalamic ventroanterior-ventrolateral complex of rats: in vivo electrophysiology. *Neuroscience* 63:711–724
- Schmahmann JD, Caplan D (2006) Cognition, emotion and the cerebellum. *Brain* 129:290–292
- Schmahmann JD, Pandya DN (2008) Disconnection syndromes of basal ganglia, thalamus, and cerebrocerebellar systems. *Cortex* 44:1037–1066
- Seehaus AK, Roebroek A, Chirry O, Kim DS, Ronen I, Bratzke H, Goebel R, Galuske RA (2013) Histological validation of DW-MRI tractography in human postmortem tissue. *Cereb Cortex* 23:442–450
- Shi F, Yap PT, Wu G, Jia H, Gilmore JH, Lin W, Shen D (2011) Infant brain atlases from neonates to 1- and 2-year-olds. *PLoS One* 6:e18746
- Srinivasan L, Allsop J, Counsell SJ, Boardman JP, Edwards AD, Rutherford M (2006) Smaller cerebellar volumes in very preterm infants at term-equivalent age are associated with the presence of supratentorial lesions. *AJNR Am J Neuroradiol* 27:573–579
- Steggerda SJ, De Bruine FT, van den Berg-Huysmans AA, Rijken M, Leijser LM, Walther FJ, van Wezel-Meijler G (2013) Small cerebellar hemorrhage in preterm infants: perinatal and postnatal factors and outcome. *Cerebellum* 12:794–801

- Steinbrink C, Ackermann H, Lachmann T, Riecker A (2009) Contribution of the anterior insula to temporal auditory processing deficits in developmental dyslexia. *Hum Brain Mapp* 30:2401–2411
- Stoodley CJ (2014) Distinct regions of the cerebellum show gray matter decreases in autism, ADHD, and developmental dyslexia. *Front Syst Neurosci* 8:92
- Takahashi M, Iwamoto K, Fukatsu H, Naganawa S, Iidaka T, Ozaki N (2010) White matter microstructure of the cingulum and cerebellar peduncle is related to sustained attention and working memory: a diffusion tensor imaging study. *Neurosci Lett* 477:72–76
- Takahashi E, Hayashi E, Schmahmann JD, Grant PE (2014) Development of cerebellar connectivity in human fetal brains revealed by high angular resolution diffusion tractography. *Neuroimage* 96:326–333
- Tavano A, Grasso R, Gagliardi C, Triulzi F, Bresolin N, Fabbro F, Borgatti R (2007) Disorders of cognitive and affective development in cerebellar malformations. *Brain* 130:2646–2660
- Teune TM, van der Burg J, van der Moer J, Voogd J, Ruigrok TJ (2000) Topography of cerebellar nuclear projections to the brain stem in the rat. *Prog Brain Res* 124:141–172
- Timmann D, Drepper J, Frings M, Maschke M, Richter S, Gerwig M, Kolb FP (2010) The human cerebellum contributes to motor, emotional and cognitive associative learning. A review. *Cortex* 46:845–857
- Tomasi D, Volkow ND (2012) Abnormal functional connectivity in children with attention-deficit/hyperactivity disorder. *Biol Psychiatry* 71:443–450
- Tournier JD, Calamante F, Connelly A (2007) Robust determination of the fibre orientation distribution in diffusion MRI: non-negativity constrained super-resolved spherical deconvolution. *Neuroimage* 35:1459–1472
- Tournier JD, Yeh CH, Calamante F, Cho KH, Connelly A, Lin CP (2008) Resolving crossing fibres using constrained spherical deconvolution: validation using diffusion-weighted imaging phantom data. *Neuroimage* 42:617–625
- Tournier JD, Calamante F, Connelly A (2012) MRtrix: diffusion tractography in crossing fiber regions. *Int J Imaging Syst Technol* 22:53–66
- Tournier JD, Calamante F, Connelly A (2013) Determination of the appropriate b value and number of gradient directions for high-angular-resolution diffusion-weighted imaging. *NMR Biomed* 26:1775–1786
- Tristan-Vega A, Arribas JJ (2007) A fast B-spline Pseudo-inversion algorithm for consistent image registration. In: Proceedings of the international conference on computer analysis images and patterns (CAIP), Vienna, Austria, pp 768–775
- Tully LM, Lincoln SH, Liyanage-Don N, Hooker CI (2014) Impaired cognitive control mediates the relationship between cortical thickness of the superior frontal gyrus and role functioning in schizophrenia. *Schizophr Res* 152:358–364
- Uddin LQ (2015) Salience processing and insular cortical function and dysfunction. *Nat Rev Neurosci* 16:55–61
- van Ewijk H, Heslenfeld DJ, Zwiers MP, Buitelaar JK, Oosterlaan J (2012) Diffusion tensor imaging in attention deficit/hyperactivity disorder: a systematic review and meta-analysis. *Neurosci Biobehav Rev* 36:1093–1106
- Volpe JJ (2009) Cerebellum of the premature infant: rapidly developing, vulnerable, clinically important. *J Child Neurol* 24:1085–1104
- Wang X, Jiao Y, Tang T, Wang H, Lu Z (2013) Altered regional homogeneity patterns in adults with attention-deficit hyperactivity disorder. *Eur J Radiol* 82:1552–1557
- Wang SS, Kloth AD, Badura A (2014) The cerebellum, sensitive periods, and autism. *Neuron* 83:518–532
- Wang J, Yang Y, Fan L, Xu J, Li C, Liu Y, Fox PT, Eickhoff SB, Yu C, Jiang T (2015) Convergent functional architecture of the superior parietal lobule unraveled with multimodal neuroimaging approaches. *Hum Brain Mapp* 36:238–257
- Warfield SK, Guimond A, Roche A, Bharatha A, Tei A, Talos F, Rexilius J, Ruiz-Alzola J, Westin C-F, Haker S, Angenent S, Tannenbaum A, Jolesz F, Kikinis R (2002) Advanced nonrigid registration algorithms for image fusion. In: Mazziotta AWTC (ed) *Brain mapping: the methods*, 2nd edn. Academic Press, San Diego, pp 661–690
- Wegiel J, Flory M, Kuchna I, Nowicki K, Ma SY, Imaki H, Wegiel J, Cohen IL, London E, Wisniewski T, Brown WT (2014) Stereological study of the neuronal number and volume of 38 brain subdivisions of subjects diagnosed with autism reveals significant alterations restricted to the striatum, amygdala and cerebellum. *Acta Neuropathol Commun* 2:141
- Zayek MM, Benjamin JT, Maertens P, Trimm RF, Lal CV, Eyal FG (2012) Cerebellar hemorrhage: a major morbidity in extremely preterm infants. *J Perinatol* 32:699–704