



King's Research Portal

DOI:

[10.7554/eLife.27814](https://doi.org/10.7554/eLife.27814)

Document Version

Publisher's PDF, also known as Version of record

[Link to publication record in King's Research Portal](#)

Citation for published version (APA):

Arichi, T., Whitehead, K., Barone, G., Pressler, R., Padormo, F., Edwards, A. D., & Fabrizi, L. (2017). Localization of spontaneous bursting neuronal activity in the preterm human brain with simultaneous EEG-fMRI. *eLife*, 6, 1-14. <https://doi.org/10.7554/eLife.27814>

Citing this paper

Please note that where the full-text provided on King's Research Portal is the Author Accepted Manuscript or Post-Print version this may differ from the final Published version. If citing, it is advised that you check and use the publisher's definitive version for pagination, volume/issue, and date of publication details. And where the final published version is provided on the Research Portal, if citing you are again advised to check the publisher's website for any subsequent corrections.

General rights

Copyright and moral rights for the publications made accessible in the Research Portal are retained by the authors and/or other copyright owners and it is a condition of accessing publications that users recognize and abide by the legal requirements associated with these rights.

- Users may download and print one copy of any publication from the Research Portal for the purpose of private study or research.
- You may not further distribute the material or use it for any profit-making activity or commercial gain
- You may freely distribute the URL identifying the publication in the Research Portal

Take down policy

If you believe that this document breaches copyright please contact librarypure@kcl.ac.uk providing details, and we will remove access to the work immediately and investigate your claim.

Localization of spontaneous bursting neuronal activity in the preterm human brain with simultaneous EEG-fMRI

Tomoki Arichi^{1,2}, Kimberley Whitehead³, Giovanni Barone^{1,4}, Ronit Pressler⁵, Francesco Padormo^{1,6}, A David Edwards^{1,2*}, Lorenzo Fabrizi^{3*}

¹Centre for the Developing Brain, Division of Imaging Sciences and Biomedical Engineering, King's College London, London, United Kingdom; ²Department of Bioengineering, Imperial College London, London, United Kingdom; ³Department of Neuroscience, Physiology and Pharmacology, University College London, London, United Kingdom; ⁴Department of Pediatrics, Catholic University of Sacred Heart, Rome, Italy; ⁵Clinical Neurosciences, UCL-Institute of Child Health, London, United Kingdom; ⁶Translational and Molecular Imaging Institute, Icahn School of Medicine at Mount Sinai, New York, United States

Abstract Electroencephalographic recordings from the developing human brain are characterized by spontaneous neuronal bursts, the most common of which is the delta brush. Although similar events in animal models are known to occur in areas of immature cortex and drive their development, their origin in humans has not yet been identified. Here, we use simultaneous EEG-fMRI to localise the source of delta brush events in 10 preterm infants aged 32–36 postmenstrual weeks. The most frequent patterns were left and right posterior-temporal delta brushes which were associated in the left hemisphere with ipsilateral BOLD activation in the insula only; and in the right hemisphere in both the insular and temporal cortices. This direct measure of neural and hemodynamic activity shows that the insula, one of the most densely connected hubs in the developing cortex, is a major source of the transient bursting events that are critical for brain maturation.

DOI: <https://doi.org/10.7554/eLife.27814.001>

*For correspondence: ad.edwards@kcl.ac.uk (ADE); l.fabrizi@ucl.ac.uk (LF)

Competing interests: The authors declare that no competing interests exist.

Funding: See page 9

Received: 15 April 2017

Accepted: 03 August 2017

Published: 12 September 2017

Reviewing editor: Sabine Kastner, Princeton University, United States

© Copyright Arichi et al. This article is distributed under the terms of the [Creative Commons Attribution License](#), which permits unrestricted use and redistribution provided that the original author and source are credited.

Introduction

In animal models, spontaneous bursts of synchronized neuronal activity (known as spindle bursts) play an instructive role in key developmental processes that set early cortical circuits, including neuronal differentiation and synaptogenesis (Hanganu-Opatz, 2010; Khazipov and Luhmann, 2006). Experimental disruption of the normal occurrence and propagation of this early spontaneous activity leads to permanent loss of healthy cortical organization, such as segregation into ocular dominance columns (Xu et al., 2011) and whisker barrels (Tolner et al., 2012) in the primary visual and somatosensory cortices respectively.

Neural activity recorded in human infants during the preterm period with electroencephalography (EEG) is also characterized by intermittent high amplitude bursts known as Spontaneous Activity Transients (SATs) (Khazipov and Luhmann, 2006; André et al., 2010; Tolonen et al., 2007). SATs appear to have a crucial role in early human brain development, as their occurrence is positively correlated to brain growth during the preterm period (Benders et al., 2015). The most common of these events is the delta brush, a transient pattern characterised by a slow delta wave (0.3–1.5 Hz) with superimposed fast frequency alpha-beta spindles (8–25 Hz) (André et al., 2010; Whitehead et al., 2017). Delta brushes appear from 28 to 30 weeks PMA (Boylan et al., 2008;

Lamblin et al., 1999; Niedermeyer, 2005; Vecchierini et al., 2007), have a peak incidence at 32–35 weeks PMA (*André et al., 2010; Boylan et al., 2008; Lamblin et al., 1999; D’Allest and Andre, 2002; Hahn and Tharp, 2005*) and disappear between 38–42 weeks PMA (*Boylan et al., 2008; Hahn and Tharp, 2005*). They initially have a diffuse or predominantly peri-central distribution in infants <32 weeks PMA (*Lamblin et al., 1999; Boylan, 2007; Volpe, 1995*), progressing to have a more temporal and occipital (but rarely frontal) topography in late preterm infants (*Tolonen et al., 2007; D’Allest and Andre, 2002; Hahn and Tharp, 2005; Volpe, 1995; Watanabe et al., 1999*). As with spindle bursts in animal models, delta brushes can also be elicited by external stimuli (*Chipaux et al., 2013; Colonnese et al., 2010; Fabrizi et al., 2011; Milh et al., 2007*) with their topographies coarsely overlying the primary sensory cortices of the relevant stimulus modality, suggesting that the activation of specific cortical regions appears on the scalp surface as different delta brush distributions.

As delta brushes are the hallmark of the preterm EEG, reviewing their incidence and morphology is an important part of the clinical neurophysiological assessment of hospitalised infants (*Whitehead et al., 2017*). Preterm infants with a greater incidence of delta brushes are more likely to develop normally (*Biagioni et al., 1994*), while diminished occurrence or atypical morphology is seen in infants with major brain lesions such as periventricular leukomalacia who later develop cerebral palsy (*André et al., 2010; Watanabe et al., 1999; Conde et al., 2005; Kidokoro et al., 2006; Okumura et al., 1999; Okumura et al., 2002; Tich et al., 2007*). As delta brushes should disappear at term equivalent age, the number of events can also be used to determine the severity of EEG dysmaturity, which is defined by the presence of patterns that are at least 2 weeks immature relative to an infant’s PMA (*André et al., 2010; Hahn and Tharp, 2005; Holmes and Lombroso, 1993; American Clinical Neurophysiology Society Critical Care Monitoring Committee et al., 2013*) and which is associated with adverse cognitive outcome if persistent over serial recordings (*Okumura et al., 2002; Holmes and Lombroso, 1993; Hayakawa et al., 1997; Lombroso, 1985*).

Despite their common occurrence, developmental importance and clinical significance, existing animal and human studies are insufficient to build a model of the role of these electrophysiological events in humans, in particular because of the lack of information about their neuro-anatomical source. Whilst delta brushes can be readily identified with EEG, the localization of their source within the brain cannot be easily inferred just from the electrical potentials recorded at the scalp surface (*Darvas et al., 2004*). To overcome this intrinsic limitation of EEG recording, we used simultaneous EEG-fMRI to combine the temporal sensitivity of EEG with the whole brain spatial specificity of functional Magnetic Resonance Imaging (fMRI). Here, we provide the first evidence that spontaneous patterns of delta brush activity in the period preceding normal birth are associated with significant hemodynamic activity clearly localized to distinct regions within the developing cortex. We show that the most common event in the late preterm period (posterior-temporal delta brushes) are reflective of activity in the insular cortices and temporal pole. These findings provide the first evidence of a direct link between spontaneous neural and hemodynamic activity in early human life and provide a new understanding of how they relate to regional cortical function during this critical period.

Results and discussion

Simultaneous EEG-fMRI data were successfully acquired in a group of 10 infants in their late preterm period (median PMA at data collection 35 + 1 weeks, range 32 + 2 to 36 + 2 weeks; five female) during natural sleep over a median of 7.5 min (range: 3.5–10.5 min). All the infants in the study sample were clinically well at the time of study and were reported as having normal brain appearances on their structural MR images. An optimized pre-processing and analysis pipeline which incorporated an age-specific hemodynamic response function (HRF) and template brain was used for the fMRI data (detailed in the supplementary methods) (*Allievi et al., 2016; Arichi et al., 2012; Arichi et al., 2010; Serag et al., 2012*). Due to the confounding effects of head motion on both EEG and fMRI data, several additional steps were also taken to specifically address this issue in both the initial pre-processing and analysis phase (see supplementary methods).

In line with the literature (*André et al., 2010; Whitehead et al., 2017*), delta brushes occurred frequently (median: 4.4/minute; range: 1.9–6.7) and with varying scalp distributions (23 in total; **Figure 1** and **Supplementary file 2**). Nevertheless, right and left posterior-temporal delta brushes were

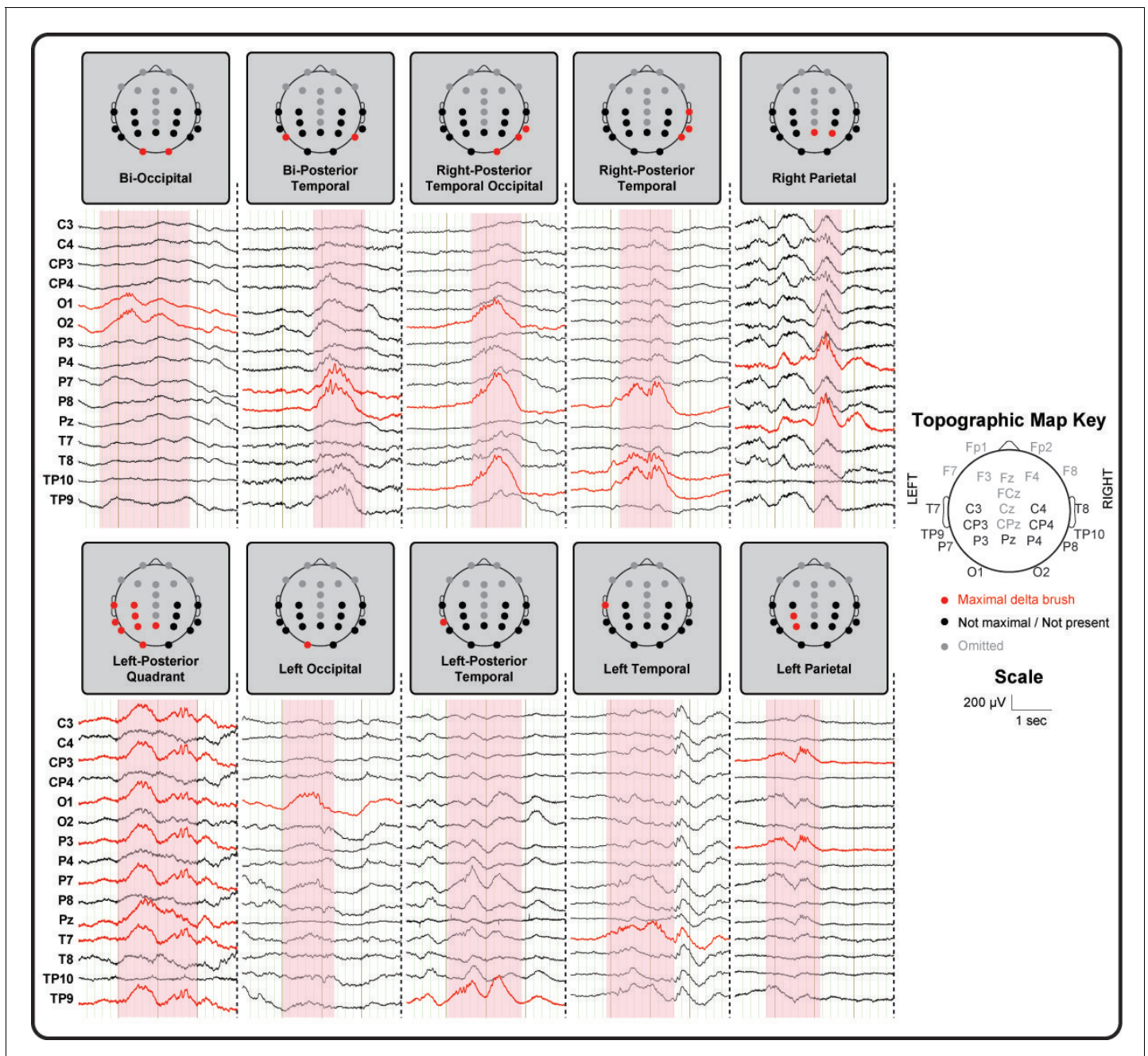

Figure 1. Delta brushes occur with distinct topographies. Segments of EEG recordings showing individual examples of delta brushes with the most common topographical distributions (occurred at least three times in a given subject). These rarely involved frontal and midline electrodes which are therefore omitted for illustration clarity. Right and left posterior-temporal delta brushes occurred in 10/10 and 9/10 subjects respectively, while other delta brushes were recorded in no more than two subjects. EEG traces and recording electrodes where delta brush activity was maximal are marked in red. Shaded areas represent the time of occurrence of each event.

DOI: <https://doi.org/10.7554/eLife.27814.002>

consistently present in 10/10 and in 9/10 subjects respectively and could be associated with significant clusters of positive BOLD activity ($p < 0.05$ with family wise error correction) in the ipsilateral insular cortex (**Figure 2** and **Figure 2—figure supplement 1**). This result provides the first evidence that the insulae represent major locations of occurrence for these developmentally required neuronal events during our specific study window in the late preterm period. Although there are rapid changes occurring across the whole brain in human preterm development, the timing and trajectory

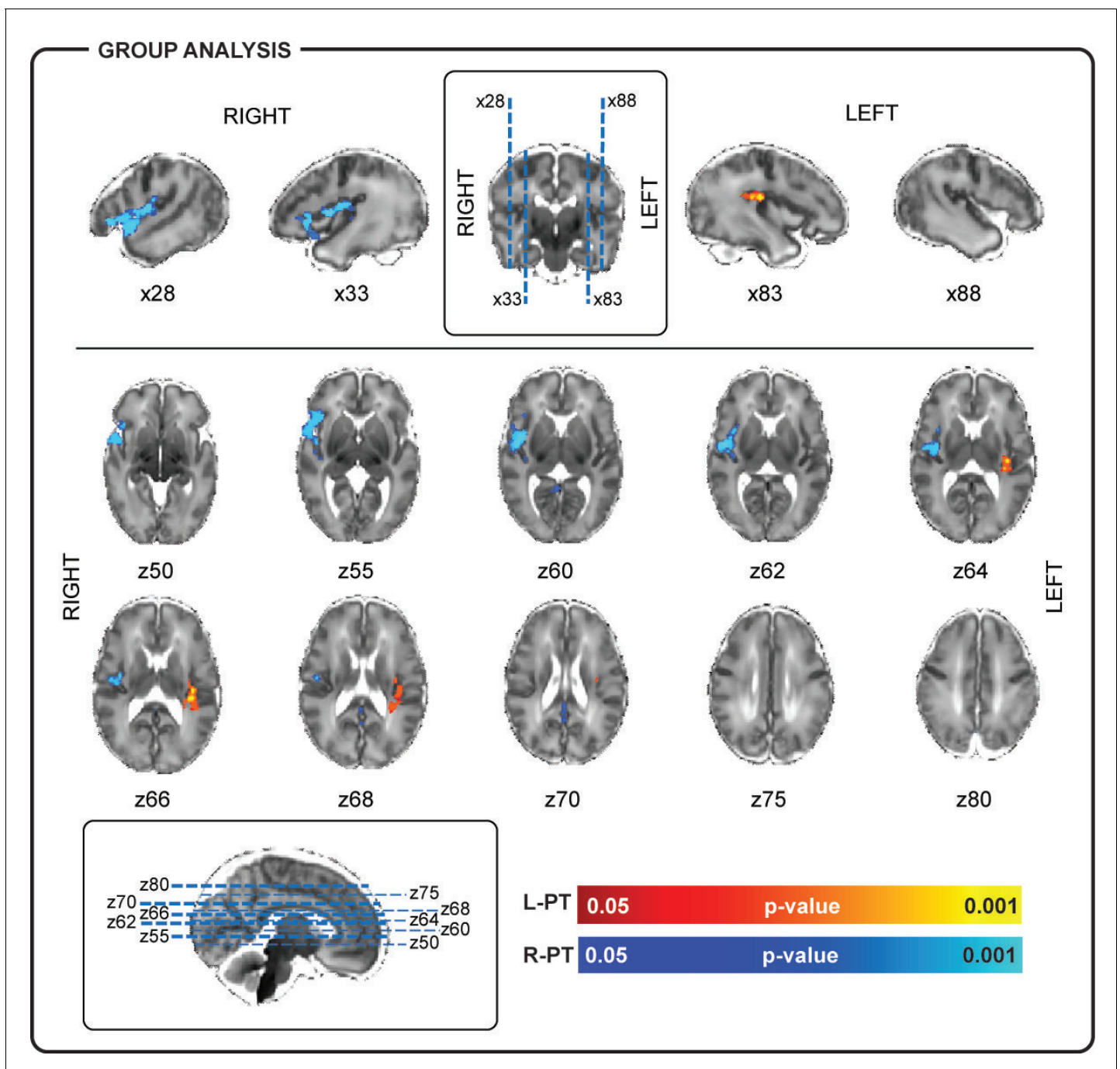

Figure 2. Localization of posterior-temporal delta brushes. In a group of 10 preterm infants (35 ± 0 weeks PMA, range 32 ± 2 to 36 ± 2 weeks), right posterior-temporal delta brush activity (blue) was significantly associated with BOLD clusters in the right temporal pole (z50, z55), right superior temporal lobe (x28), and the right insular cortex (z60, z62, z64, z66). Left posterior-temporal delta brush activity (red-yellow) was significantly associated with BOLD clusters in the left posterior insula (z64, z66) and left parietal operculum (z66, z68). Images show the results of a one-sample t-test ($p < 0.05$) performed using permutation testing and corrected for family-wise error overlaid on an age-specific T2-weighted brain atlas (Serag et al., 2012).

DOI: <https://doi.org/10.7554/eLife.27814.003>

The following figure supplements are available for figure 2:

Figure supplement 1. Example of subject level analysis.

DOI: <https://doi.org/10.7554/eLife.27814.004>

Figure supplement 2. T2-weighted MR images from two infants in our study sample imaged at 32 ± 2 weeks PMA (top row) and 35 ± 2 weeks PMA (bottom row).

Figure 2 continued on next page

Figure 2 continued

DOI: <https://doi.org/10.7554/eLife.27814.005>

of maturation has been shown to differ between regions (**Makropoulos et al., 2016**). In agreement with the idea that bursting neural activity is directly linked to brain maturation, the insular cortices in humans enter a crucial phase of their development during our study period (32–36 weeks PMA): (i) their volumetric growth trajectories (and those of the adjacent temporal lobes) accelerate (**Makropoulos et al., 2016**) and (ii) they establish an early pattern of dense functional and structural connectivity, which allows them to assume a prominent role as cortical hubs during infancy (**Ball et al., 2014; Gao et al., 2011**). As a result, the mature insulae have connections to almost all other regions of the brain, enabling them to play a versatile role in a wide range of functions including sensory and pain perception, multi-sensory integration, emotion, and cognition (**Nieuwenhuis, 2012**). Similarly, in primates and rodents, the insulae have a dense network of connections and play a key integrative function in sensory and behavioural processes (**Butti and Hof, 2010; Mars et al., 2013; Miranda-Dominguez et al., 2014; Zingg et al., 2014**). Their anatomical maturity is also more advanced in comparison to the surrounding cortex in early life (**Huang et al., 2008; Kroenke et al., 2007**). However, there are currently no animal developmental studies that directly address the relationship between bursting activity and maturation of this particular brain region.

The importance of the preterm period for insular development in humans is further emphasized by studies showing that the degree of prematurity at birth, recreational drug use in pregnancy and late onset intra-uterine growth restriction adversely affects both insular volume and thalamo-insular connectivity at term equivalent age (**Ball et al., 2012; Batalle et al., 2016; Egaña-Ugrinovic et al., 2014; Grewen et al., 2015; Salzwedel et al., 2015**), with the latter being significantly correlated with cognitive outcome at 2 years of age (**Ball et al., 2015**). Furthermore, insular dysfunction and poor growth have been implicated in a range of psychiatric conditions, including neurodevelopmental difficulties such as autism spectrum and attention deficit hyperactivity disorders which have greater prevalence in preterm born children (**Hatton et al., 2012; Johnson and Marlow, 2011**).

In addition to the insulae, right-sided posterior-temporal delta brushes were associated with significant clusters of hemodynamic activity in the right superior temporal lobe and pole (**Figure 2**). This finding is of particular significance as these are regions where the subplate, a transient structure which is thought to play a fundamental role in the generation of spindle burst activity in animals (**Tolner et al., 2012**), can be qualitatively appreciated on high resolution MR images and histology (**Figure 2—figure supplement 2**) (**Kostović et al., 2014**). In human development, the subplate follows a similar trajectory to delta brush activity, reaching maximal thickness in the middle of the third trimester before disappearing in most of the brain by term equivalent age (**Kostović et al., 2014**). The present results therefore support a link between these functional and structural developmental features in humans.

Source localizing spontaneous delta brushes to the insulae and temporal pole does not necessarily imply that this activity starts here. Spindle bursts in animals are recorded from the cortical plate (**Yang et al., 2013**), but are thought to be driven by spontaneous activity from the periphery (whisker pad [**Yang et al., 2009**], spinal cord [**Inácio et al., 2016**], retina [**Hanganu et al., 2006**] and cochlea [**Johnson et al., 2011**]); as well as from central pattern generators (CPGs) such as the primary motor cortex, brainstem and thalamus within the somatomotor system (for review see [**Luhmann et al., 2016**]). It is therefore possible that other neuronal events in these centers may also precede the occurrence of delta brushes in humans, but cannot be detected with EEG and fMRI. In this instance, activity would then be amplified by the subplate resulting in measurable electrical-hemodynamic events in the cortex. Nevertheless, it is unlikely that the insular activation we observed here resulted directly from activity in the sensory periphery as the insulae are not involved in the primary processing of visual (**Lee et al., 2012**), auditory (**Baldoli et al., 2015**) or somatosensory stimuli (**Allievi et al., 2016; Arichi et al., 2010**).

Bilateral and unilateral parietal, occipital and mid-temporal, but rarely frontal, delta brushes were also sporadically recorded in individual subjects, suggesting the presence of other less active sources of spontaneous activity at this developmental stage (**Figure 3** and **Supplementary file 2**). In addition to the ipsilateral primary clusters, other areas of BOLD activity were also frequently seen in the

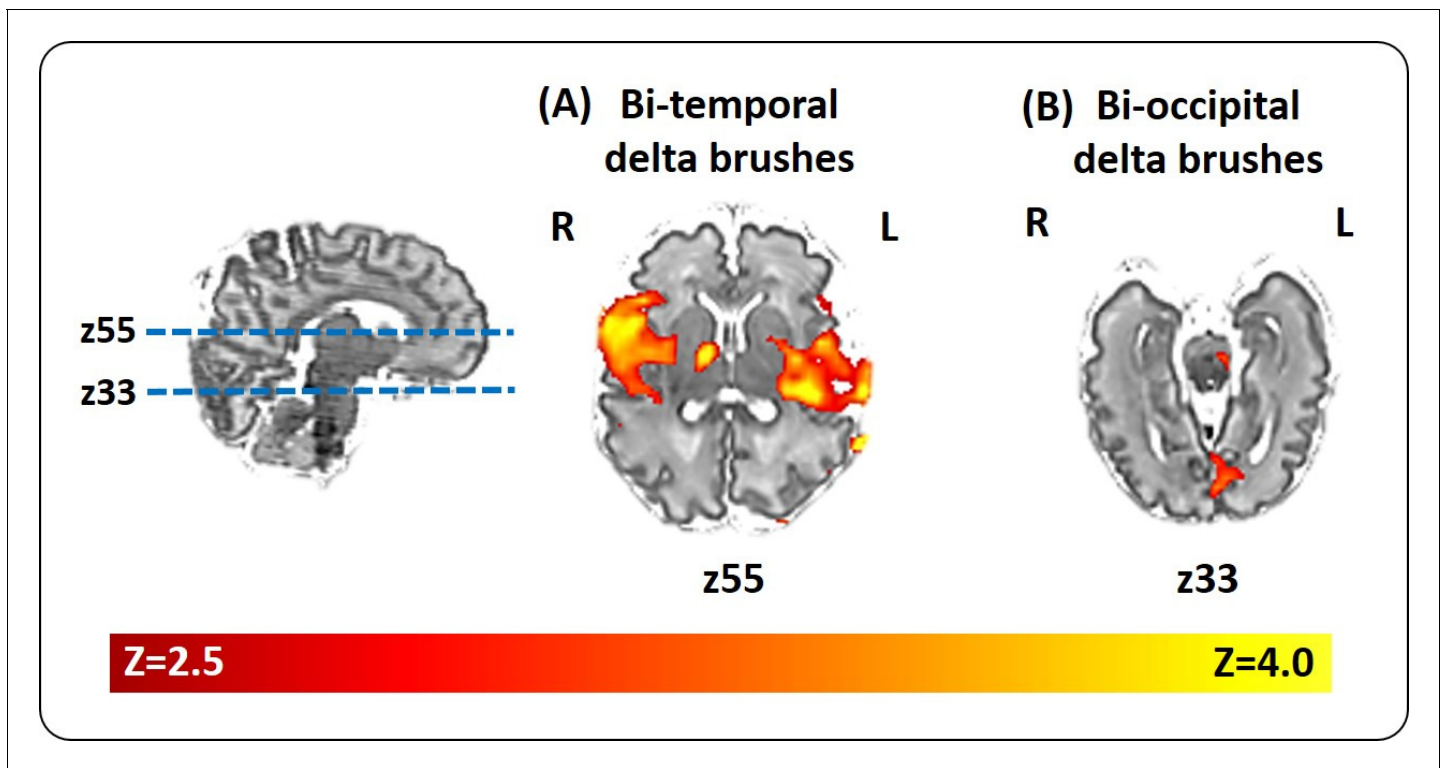

Figure 3. Localization of delta brush events in a single preterm infant. Example of the significant hemodynamic activity correlated to less frequent delta brushes in a single preterm subject at 35 + 6 weeks PMA. (a) The occurrence of bilateral posterior-temporal delta brushes was significantly associated with well localized clusters of BOLD activity (red-yellow) in the bilateral superior temporal lobe and insulae (z55); while (b) bilateral occipital delta brushes were associated with a cluster in the medial occipital region (z33). Images show the thresholded z-statistical map with a corrected cluster significance of $p < 0.05$ overlaid on the subject's T2-weighted image.

DOI: <https://doi.org/10.7554/eLife.27814.006>

anatomical homologue in the opposite hemisphere and occasionally in association areas of the cortex (supplementary motor area (SMA), anterior cingulate, precuneus) or deeper structures of the brain (thalamus and basal ganglia) (*Supplementary file 3*). Delta brushes with topographies other than posterior-temporal are more frequent earlier on in development compared to the age window studied here (Lamblin et al., 1999; Boylan, 2007; Volpe, 1995) and may represent activity from other developing brain regions which follow a different maturational trajectory. However precise localization of the sources of these events and others that were not recorded in our study group will require further work in a larger study population which spans other age ranges when these regions may be more active. Such longitudinal work may also allow an exploration of whether key features of spindle burst activity in animals are also present in humans during maturation, such as increasing propagation of neuronal activity in local and neighbouring networks (Yang et al., 2013) and regional differences in oscillatory patterns (Yang et al., 2009), as well as association of these events to the presence of the transient subplate layer.

Despite the apparent absence of a tight neurovascular coupling in perinatal rodent models (Kozberg et al., 2016; Zehendner et al., 2013), we demonstrated for the first time in human infants, a clear association between a direct measure of neural (EEG) and positive functional hemodynamic activity (fMRI). Whilst in rodents, neurovascular coupling matures postnatally together with the development of long-range connectivity patterns (Kozberg et al., 2016), in humans this connectivity can be readily identified by the late preterm period, thus suggesting that neuronal and hemodynamic activity are already closely linked by this time (Allievi et al., 2016; Doria et al., 2010; White et al., 2012). This relationship is developmentally regulated across the neonatal period resulting in changing hemodynamic responses (Arichi et al., 2012) and is validated by the presence of localised positive BOLD activation in the primary auditory and somatosensory cortices following

sound and passive motor stimulation respectively (Allievi et al., 2016; Arichi et al., 2010; Baldoli et al., 2015; Erberich et al., 2003).

Spontaneous activity is a fundamental feature of developing neural circuits well before the establishment of cortical layers (Luhmann et al., 2016) and refinement through experience dependent mechanisms (Khazipov and Luhmann, 2006). Our findings provide the first evidence that the most common of these neuronal events in the late preterm period are seen in the posterior temporal regions and are largely generated by the insulae and subplate. As these events are known to have an instructive function in cortical maturation in rodents (Hanganu-Opatz, 2010; Khazipov and Luhmann, 2006; Rakic and Komuro, 1995), our results suggest that these structures may play a key developmental role as a major location of these bursting events in early human life.

Materials and methods

Participants

Thirteen preterm infants (five females; studied between 32–36 weeks post-menstrual age, PMA) 5–55 days old (23 ± 17 , mean \pm SD) were recruited for this study from the Neonatal Unit at St Thomas' Hospital, London (patient demographic information is detailed in **Supplementary file 1**). Informed written parental consent was obtained prior to each study. The research methods conformed to the standards set by the Declaration of Helsinki and were approved by the National Research Ethics Committee.

Medical case notes were reviewed and infants were assessed as clinically stable by an experienced pediatrician at the time of study. Infants were excluded if they required any respiratory support during scanning or if they were known to have a history of severe brain pathology such as extensive intraventricular hemorrhage (grade 3 with ventricular dilatation; grade 4 with parenchymal extension), birth asphyxia, focal intracerebral lesions affecting the parenchyma or white matter (such as infarction, overt hemorrhage, or multiple punctate white matter lesions), severe hydrocephalus, or congenital brain malformations.

EEG-fMRI acquisition

MR images were collected following feeding and during natural sleep on a 3-Tesla Philips Achieva scanner (Best, Netherlands) located on the Neonatal Unit. Each infant was fitted with ear protection (moulded dental putty and adhesive earmuffs (Minimuffs, Natus Medical Inc, San Carlos CA, USA)) and immobilized using a vacuum cushion (Med-Vac, CFI Medical Solutions, Fenton, MI, USA). An appropriately sized, custom-made cap containing 26–32 scalp electrodes (EasyCAP GmbH, DE) was fitted on the head of each infant prior to scanning and connected to an MR-compatible EEG system (Brain Products GmbH, DE, RRID:SCR_009443). Blood Oxygen Level Dependent (BOLD) functional MRI data (299–499 volumes) were collected using a T2*-weighted single-shot gradient echo echo-planar imaging (GRE-EPI) sequence (resolution: $2.5 \times 2.5 \times 3.25$ mm; 21 slices; TE: 30–45 msec; TR: 1500 msec, FA: 60–90 degrees; SENSE factor 2). Exact synchronization between the two recording modalities was achieved by marking each MR volume acquisition on the EEG using a TTL trigger generated by the MR scanner. High resolution MPRAGE (Magnetization-prepared Rapid Gradient Echo) T1- and TSE (Turbo Spin Echo) T2-weighted MRI scans were also acquired in the same study session for registration purposes and to allow more precise anatomical localization of the identified BOLD signal changes (Merchant et al., 2009). All high resolution structural images were formally reported by a Neonatal Neuroradiologist as showing normal appearances for age. As reported in the literature, the subplate layer could be qualitatively appreciated in all of our study subjects as an area of high signal on T2 images lying just below the cortex, which was most prominently seen in the temporal poles bilaterally (Kostovic and Rakic, 1990) (**Figure 2—figure supplement 2**).

EEG pre-processing and analysis

Gradient artefacts caused by the MR image acquisition were filtered from the EEG data using a commercially available EEG processing software package (Analyzer 2; Brain Products, DE). EEG cardio-ballistic artefacts, which are typically observed in adults (Allen et al., 1998), were not present in our neonatal recordings. Three independent trained observers (KW, GB, LF) reviewed the EEG recordings and marked the occurrence of delta brush events. Delta brushes were defined as bursts of fast

frequency ripples of 8–25 Hz superimposed on a slow wave of 0.3–1.5 Hz (*Khazipov and Luhmann, 2006; André et al., 2010; Milh et al., 2007*). Inter-rater reliability was assessed using Fleiss' Kappa analysis (*Fleiss, 1971*) and resulted in a substantial agreement (median Fleiss' Kappa 0.65 (range 0.25–0.76)). Consensus on delta brush occurrence was then reached amongst the three reviewers for each event and confirmed by a Consultant Pediatric Clinical Neurophysiologist (RP). Events were then labelled based on their field distribution as having unilateral (right – R or left – L), midline (M) or bilateral (B) frontal (F), central (C), temporal (T), parietal (Pa), posterior-temporal (PT), occipital (O), posterior-temporal occipital (PTO) or posterior quadrant (PQ) topography (*Supplementary file 2*). Different topographical distributions were then used as separate Explanatory Variables (EVs) in the general linear model (GLM) of the fMRI analysis (see below). Only EVs containing at least 3 events were used for analysis. Two data sets were discarded because of insufficient EEG quality (due to bridging electrodes or unsuccessful artifact removal) which made them unsuitable for reliable delta brush detection.

fMRI data pre-processing and subject level analysis

fMRI data pre-processing and analysis were performed with an optimized pipeline for studying data acquired from neonatal subjects using tools implemented in FSL (FMRIB's software library, www.fmrib.ox.ac.uk/fsl, RRID:SCR_002823) (*Allievi et al., 2016; Arichi et al., 2012; Arichi et al., 2010; Arichi et al., 2014; Arichi et al., 2013; Smith et al., 2004*). Each dataset was visually reviewed to check for data quality and for overt motion artifact. BOLD contrast time-series were then truncated to exclude excessive motion signal artifact (based on the root mean square intensity difference to the center reference volume) at the beginning or at the end of the recordings. One data set was discarded as the remaining data segment did not contain more than 3 delta brushes with the same topography (i.e. belonging to the same EV).

The remaining 10 subject datasets were then processed using an optimized pre-processing pipeline which was implemented in FEAT (fMRI Expert Analysis Tool, v5.98), including rigid-body head motion correction (using MCFLIRT), slice-timing correction, non-brain tissue removal (using BET), spatial smoothing (Gaussian filter of full-width half-maximum [FWHM] 5 mm), global intensity normalization, and high-pass temporal filtering (cut-off 50 s) (*Smith et al., 2004; Woolrich et al., 2001*). As motion artifact is known to represent a key source of bias in fMRI data, residual motion and physiological noise (such as those associated with vascular or respiratory effects) were removed by performing data-denoising with MELODIC (Model-free fMRI analysis using Probabilistic Independent Component Analysis [PICA, v3.0]) (*Beckmann and Smith, 2004*).

Statistical analysis in FEAT was done with FMRIB's improved linear model (FILM) with local autocorrelation correction (*Woolrich et al., 2001*). A general linear model (GLM) was used to perform a univariate (voxel-wise) fitting of the observed data to a linear combination of our explanatory variables (EVs). These included: (i) one EV for each delta brush topography (e.g. one EV for right posterior-temporal delta brushes, another one for left posterior-temporal delta brushes, etc.) representing the occurrence of each event convolved with a set of basis functions optimised for the preterm hemodynamic response (*Arichi et al., 2012*) and (ii) to further ensure that motion artifact did not affect our results, binary confound regressors to exclude each volume affected by motion (and identified as a signal outlier in the timeseries based on the root mean square intensity difference to the reference center volume) despite MELODIC denoising. The calculated t-statistical image was then converted to a z-statistical image and a threshold of 2.3 with a corrected cluster significance level of $p < 0.05$ was then used to generate spatial maps of activated voxels on an individual subject level (*Figure 2—figure supplement 1*). Activation maps were then registered to the individual subject's high-resolution structural T2-weighted image using a 6 DOF rigid-body registration (FLIRT v5.5) (*Jenkinson and Smith, 2001*). The spatial distribution of significant clusters of BOLD activity for each subject are summarised in *Supplementary file 3*.

fMRI group level analysis

Individual subject activation maps corresponding to homologous delta brush topographical distribution were co-aligned to an age-specific spatio-temporal neonatal atlas using FSL's nonlinear image registration tool (FNIRT v2.0) (*Serag et al., 2012*). Group average functional clusters at a significance of $p < 0.05$ were then identified using permutation testing as implemented in FSL Randomise (v2.1)

(*Nichols and Holmes, 2002*). A non-parametric single-group t-test with threshold-free cluster enhancement (TFCE) with family-wise error correction (FWE) to correct for multiple comparisons was then used to identify study population clusters associated with left and right posterior temporal delta brush activity (*Smith and Nichols, 2009*).

Acknowledgements

The authors acknowledge support from the Department of Health via the National Institute for Health Research (NIHR) comprehensive Biomedical Research Centre award to Guy's and St Thomas' NHS Foundation Trust in partnership with King's College London and King's College Hospital NHS Foundation Trust. TA was supported by an Academic Clinical Lectureship from the NIHR, a Starter Grant from the Academy of Medical Sciences (AMS) and a Medical Research Council (MRC) Clinician Scientist Fellowship (MR/P008712/1). LF and KW were supported by a MRC Career Development Award (MR/L019248/1). The authors also thank Professor Maria Fitzgerald, Professor Jo Hajnal, and Dr Robert Störmer for invaluable discussion and technical support throughout the study. We are also extremely grateful to the patients and families who participated in the study.

Additional information

Funding

Funder	Grant reference number	Author
Medical Research Council	MR/L019248/1	Kimberley Whitehead Lorenzo Fabrizi
National Institute for Health Research		Tomoki Arichi
Academy of Medical Sciences		Tomoki Arichi
Medical Research Council	MR/P008712/1	Tomoki Arichi

The funders had no role in study design, data collection and interpretation, or the decision to submit the work for publication.

Author contributions

Tomoki Arichi, Lorenzo Fabrizi, Conceptualization, Data curation, Formal analysis, Funding acquisition, Investigation, Visualization, Methodology, Writing—original draft, Project administration, Writing—review and editing, Data acquisition; Kimberley Whitehead, Formal analysis, Writing—review and editing, Data acquisition; Giovanni Barone, Formal analysis, Writing—review and editing, Data acquisition; Ronit Pressler, Formal analysis, Writing—review and editing; Francesco Padormo, Methodology, Writing—review and editing; A David Edwards, Conceptualization, Resources, Funding acquisition, Writing—review and editing

Author ORCIDs

Tomoki Arichi,  <http://orcid.org/0000-0002-3550-1644>

A David Edwards,  <http://orcid.org/0000-0003-4801-7066>

Lorenzo Fabrizi,  <http://orcid.org/0000-0002-9582-0727>

Ethics

Human subjects: Informed consent, and consent to publish, was obtained from the parents of all subjects enrolled in the study. National Research Ethics Committee approval was obtained from the West London REC (12/LO/1247). All of the research methods conformed to the standard set by the Declaration of Helsinki.

Decision letter and Author response

Decision letter <https://doi.org/10.7554/eLife.27814.011>

Author response <https://doi.org/10.7554/eLife.27814.012>

Additional files

Supplementary files

- Supplementary file 1. Demographic information of the study sample.

DOI: <https://doi.org/10.7554/eLife.27814.007>

- Supplementary file 2. Delta brush topographical distributions. In bold are topographical distributions that occurred at least three times for a given subject and were therefore used in the fMRI first level (individual subject) analysis. Delta brushes were unilateral (right – R or left – L), midline (M) or bilateral (B) frontal (F), central (C), temporal (T), parietal (Pa), posterior-temporal (PT), occipital (O), posterior-temporal occipital (PTO) or involving the posterior quadrant (PQ).

DOI: <https://doi.org/10.7554/eLife.27814.008>

- Supplementary file 3. First level fMRI analysis results. Summary of the spatial location of significant clusters identified in the first level analysis of the EEG-fMRI data for each subject with respect to the explanatory variables included in the model (delta brush topography).

DOI: <https://doi.org/10.7554/eLife.27814.009>

- Transparent reporting form

DOI: <https://doi.org/10.7554/eLife.27814.010>

References

- Allen PJ**, Polizzi G, Krakow K, Fish DR, Lemieux L. 1998. Identification of EEG events in the MR scanner: the problem of pulse artifact and a method for its subtraction. *NeuroImage* **8**:229–239. DOI: <https://doi.org/10.1006/nimg.1998.0361>, PMID: 9758737
- Allievi AG**, Arichi T, Tusor N, Kimpton J, Arulkumaran S, Counsell SJ, Edwards AD, Burdet E. 2016. Maturation of Sensori-Motor Functional Responses in the Preterm Brain. *Cerebral Cortex* **26**:402–413. DOI: <https://doi.org/10.1093/cercor/bhv203>, PMID: 26491066
- American Clinical Neurophysiology Society Critical Care Monitoring Committee**, Tsuchida TN, Wusthoff CJ, Shellhaas RA, Abend NS, Hahn CD, Sullivan JE, Nguyen S, Weinstein S, Scher MS, Riviello JJ, Clancy RR. 2013. American clinical neurophysiology society standardized EEG terminology and categorization for the description of continuous EEG monitoring in neonates: report of the American Clinical Neurophysiology Society critical care monitoring committee. *Journal of Clinical Neurophysiology : Official Publication of the American Electroencephalographic Society* **30**:161–173. DOI: <https://doi.org/10.1097/WNP.0b013e3182872b24>, PMID: 23545767
- André M**, Lamblin MD, d'Allest AM, Curzi-Dascalova L, Moussalli-Salefranque F, S Nguyen The T, Vecchierini-Blineau MF, Wallois F, Walls-Esquivel E, Plouin P. 2010. Electroencephalography in premature and full-term infants. Developmental features and glossary. *Neurophysiologie Clinique/Clinical Neurophysiology* **40**:59–124. DOI: <https://doi.org/10.1016/j.neucli.2010.02.002>, PMID: 20510792
- Arichi T**, Moraux A, Melendez A, Doria V, Groppo M, Merchant N, Combs S, Burdet E, Larkman DJ, Counsell SJ, Beckmann CF, Edwards AD. 2010. Somatosensory cortical activation identified by functional MRI in preterm and term infants. *NeuroImage* **49**:2063–2071. DOI: <https://doi.org/10.1016/j.neuroimage.2009.10.038>, PMID: 19854281
- Arichi T**, Fagiolo G, Varela M, Melendez-Calderon A, Allievi A, Merchant N, Tusor N, Counsell SJ, Burdet E, Beckmann CF, Edwards AD. 2012. Development of BOLD signal hemodynamic responses in the human brain. *NeuroImage* **63**:663–673. DOI: <https://doi.org/10.1016/j.neuroimage.2012.06.054>, PMID: 22776460
- Arichi T**, Gordon-Williams R, Allievi A, Groves AM, Burdet E, Edwards AD. 2013. Computer-controlled stimulation for functional magnetic resonance imaging studies of the neonatal olfactory system. *Acta Paediatrica* **102**:868–875. DOI: <https://doi.org/10.1111/apa.12327>, PMID: 23789919
- Arichi T**, Counsell SJ, Allievi AG, Chew AT, Martinez-Biarge M, Mondì V, Tusor N, Merchant N, Burdet E, Cowan FM, Edwards AD. 2014. The effects of hemorrhagic parenchymal infarction on the establishment of sensori-motor structural and functional connectivity in early infancy. *Neuroradiology* **56**:985–994. DOI: <https://doi.org/10.1007/s00234-014-1412-5>, PMID: 25119253
- Baldoli C**, Scola E, Della Rosa PA, Pontesilli S, Longaretti R, Poloniato A, Scotti R, Blasi V, Cirillo S, Iadanza A, Rovelli R, Barera G, Scifo P. 2015. Maturation of preterm newborn brains: a fMRI-DTI study of auditory processing of linguistic stimuli and white matter development. *Brain Structure and Function* **220**:3733–3751. DOI: <https://doi.org/10.1007/s00429-014-0887-5>, PMID: 25244942
- Ball G**, Boardman JP, Rueckert D, Aljabar P, Arichi T, Merchant N, Gousias IS, Edwards AD, Counsell SJ. 2012. The effect of preterm birth on thalamic and cortical development. *Cerebral Cortex* **22**:1016–1024. DOI: <https://doi.org/10.1093/cercor/bhr176>, PMID: 21772018

- Ball G**, Aljabar P, Zebari S, Tusor N, Arichi T, Merchant N, Robinson EC, Ogundipe E, Rueckert D, Edwards AD, Counsell SJ. 2014. Rich-club organization of the newborn human brain. *PNAS* **111**:7456–7461. DOI: <https://doi.org/10.1073/pnas.1324118111>, PMID: 24799693
- Ball G**, Pazderova L, Chew A, Tusor N, Merchant N, Arichi T, Allsop JM, Cowan FM, Edwards AD, Counsell SJ. 2015. Thalamocortical Connectivity Predicts Cognition in Children Born Preterm. *Cerebral Cortex* **25**:4310–4318. DOI: <https://doi.org/10.1093/cercor/bhu331>, PMID: 25596587
- Batalle D**, Muñoz-Moreno E, Tornador C, Bargallo N, Deco G, Eixarch E, Gratacos E. 2016. Altered resting-state whole-brain functional networks of neonates with intrauterine growth restriction. *Cortex* **77**:119–131. DOI: <https://doi.org/10.1016/j.cortex.2016.01.012>, PMID: 26927726
- Beckmann CF**, Smith SM. 2004. Probabilistic independent component analysis for functional magnetic resonance imaging. *IEEE Transactions on Medical Imaging* **23**:137–152. DOI: <https://doi.org/10.1109/TMI.2003.822821>, PMID: 14964560
- Benders MJ**, Palmu K, Menache C, Borradori-Tolsa C, Lazeyras F, Sizonenko S, Dubois J, Vanhatalo S, Hüppi PS. 2015. Early Brain Activity Relates to Subsequent Brain Growth in Premature Infants. *Cerebral Cortex* **25**:3014–3024. DOI: <https://doi.org/10.1093/cercor/bhu097>, PMID: 24867393
- Biagioni E**, Bartalena L, Boldrini A, Cioni G, Giancola S, Ipata AE. 1994. Background EEG activity in preterm infants: correlation of outcome with selected maturational features. *Electroencephalography and Clinical Neurophysiology* **91**:154–162. DOI: [https://doi.org/10.1016/0013-4694\(94\)90065-5](https://doi.org/10.1016/0013-4694(94)90065-5), PMID: 7522144
- Boylan GB**. 2007. Neurophysiology of the neonatal period. In: Pressler R, Binnie C. D, Cooper R, Robinson R (Eds). *Neonatal and Paediatric Clinical Neurophysiology*. Churchill Livingstone Elsevier.
- Boylan GB**, Murray D, Rennie J. 2008. The normal EEG and aEEG. In: Rennie J, Hagmann C, Robertson N. J (Eds). *Neonatal Cerebral Investigation*. 2nd Edition. Cambridge University Press.
- Butti C**, Hof PR. 2010. The insular cortex: a comparative perspective. *Brain Structure and Function* **214**:477–493. DOI: <https://doi.org/10.1007/s00429-010-0264-y>, PMID: 20512368
- Chippaux M**, Colonnese MT, Mauguén A, Fellous L, Mokhtari M, Lezcano O, Milh M, Dulac O, Chiron C, Khazipov R, Kaminska A. 2013. Auditory stimuli mimicking ambient sounds drive temporal "delta-brushes" in premature infants. *PLoS One* **8**:e79028. DOI: <https://doi.org/10.1371/journal.pone.0079028>, PMID: 24244408
- Colonnese MT**, Kaminska A, Minlebaev M, Milh M, Bloem B, Lescure S, Moriette G, Chiron C, Ben-Ari Y, Khazipov R. 2010. A conserved switch in sensory processing prepares developing neocortex for vision. *Neuron* **67**:480–498. DOI: <https://doi.org/10.1016/j.neuron.2010.07.015>, PMID: 20696384
- Conde JR**, de Hoyos AL, Martínez ED, Campo CG, Pérez AM, Borges AA. 2005. Extrauterine life duration and ontogenic EEG parameters in preterm newborns with and without major ultrasound brain lesions. *Clinical Neurophysiology* **116**:2796–2809. DOI: <https://doi.org/10.1016/j.clinph.2005.08.020>, PMID: 16253552
- D'Allest AM**, Andre M. 2002. Electroencephalography. In: Lagercrantz H, Hanson M. G, Evrard P, Rodeck C (Eds). *The Newborn Brain: Neuroscience and Clinical Applications*. 1st Edition. Cambridge University Press.
- Darvas F**, Pantazis D, Kucukaltun-Yildirim E, Leahy RM. 2004. Mapping human brain function with MEG and EEG: methods and validation. *NeuroImage* **23 Suppl 1**:S289–S299. DOI: <https://doi.org/10.1016/j.neuroimage.2004.07.014>, PMID: 15501098
- Doria V**, Beckmann CF, Arichi T, Merchant N, Groppo M, Turkheimer FE, Counsell SJ, Murgasova M, Aljabar P, Nunes RG, Larkman DJ, Rees G, Edwards AD. 2010. Emergence of resting state networks in the preterm human brain. *PNAS* **107**:20015–20020. DOI: <https://doi.org/10.1073/pnas.1007921107>, PMID: 21041625
- Egaña-Ugrinovic G**, Sanz-Cortes M, Figueras F, Couve-Perez C, Gratacós E. 2014. Fetal MRI insular cortical morphometry and its association with neurobehavior in late-onset small-for-gestational-age fetuses. *Ultrasound in Obstetrics & Gynecology* **44**:322–329. DOI: <https://doi.org/10.1002/uog.13360>, PMID: 24616027
- Erberich SG**, Friedlich P, Seri I, Nelson MD, Blüml S. 2003. Functional MRI in neonates using neonatal head coil and MR compatible incubator. *NeuroImage* **20**:683–692. DOI: [https://doi.org/10.1016/S1053-8119\(03\)00370-7](https://doi.org/10.1016/S1053-8119(03)00370-7), PMID: 14568444
- Fabrizi L**, Slater R, Worley A, Meek J, Boyd S, Olhede S, Fitzgerald M. 2011. A shift in sensory processing that enables the developing human brain to discriminate touch from pain. *Current Biology* **21**:1552–1558. DOI: <https://doi.org/10.1016/j.cub.2011.08.010>, PMID: 21906948
- Fleiss JL**. 1971. Measuring nominal scale agreement among many raters. *Psychological Bulletin* **76**:378–382. DOI: <https://doi.org/10.1037/h0031619>
- Gao W**, Gilmore JH, Giovanello KS, Smith JK, Shen D, Zhu H, Lin W. 2011. Temporal and spatial evolution of brain network topology during the first two years of life. *PLoS One* **6**:e25278. DOI: <https://doi.org/10.1371/journal.pone.0025278>, PMID: 21966479
- Grewen K**, Salzwedel AP, Gao W. 2015. Functional Connectivity Disruption in Neonates with Prenatal Marijuana Exposure. *Frontiers in Human Neuroscience* **9**:601. DOI: <https://doi.org/10.3389/fnhum.2015.00601>, PMID: 26582983
- Hahn JS**, Sharp BR. 2005. Neonatal and paediatric encephalography. In: Aminoff M. J (Ed). *Electrodiagnosis in Clinical Neurology*. 5th Edition. Elsevier.
- Hanganu IL**, Ben-Ari Y, Khazipov R. 2006. Retinal waves trigger spindle bursts in the neonatal rat visual cortex. *Journal of Neuroscience* **26**:6728–6736. DOI: <https://doi.org/10.1523/JNEUROSCI.0752-06.2006>, PMID: 16793880
- Hanganu-Opatz IL**. 2010. Between molecules and experience: role of early patterns of coordinated activity for the development of cortical maps and sensory abilities. *Brain Research Reviews* **64**:160–176. DOI: <https://doi.org/10.1016/j.brainresrev.2010.03.005>, PMID: 20381527

- Hatton SN**, Lagopoulos J, Hermens DF, Naismith SL, Bennett MR, Hickie IB. 2012. Correlating anterior insula gray matter volume changes in young people with clinical and neurocognitive outcomes: an MRI study. *BMC Psychiatry* **12**:45. DOI: <https://doi.org/10.1186/1471-244X-12-45>, PMID: 22607202
- Hayakawa F**, Okumura A, Kato T, Kuno K, Watanabe K. 1997. Dysmature EEG pattern in EEGs of preterm infants with cognitive impairment: maturation arrest caused by prolonged mild CNS depression. *Brain and Development* **19**:122–125. DOI: [https://doi.org/10.1016/S0387-7604\(96\)00491-3](https://doi.org/10.1016/S0387-7604(96)00491-3), PMID: 9105658
- Holmes GL**, Lombroso CT. 1993. Prognostic value of background patterns in the neonatal EEG. *Journal of Clinical Neurophysiology* **10**:323–352. DOI: <https://doi.org/10.1097/00004691-199307000-00008>, PMID: 8408599
- Huang H**, Yamamoto A, Hossain MA, Younes L, Mori S. 2008. Quantitative cortical mapping of fractional anisotropy in developing rat brains. *Journal of Neuroscience* **28**:1427–1433. DOI: <https://doi.org/10.1523/JNEUROSCI.3194-07.2008>, PMID: 18256263
- Inácio AR**, Nasretudinov A, Lebedeva J, Khazipov R. 2016. Sensory feedback synchronizes motor and sensory neuronal networks in the neonatal rat spinal cord. *Nature Communications* **7**:13060. DOI: <https://doi.org/10.1038/ncomms13060>, PMID: 27713428
- Jenkinson M**, Smith S. 2001. A global optimisation method for robust affine registration of brain images. *Medical Image Analysis* **5**:143–156. DOI: [https://doi.org/10.1016/S1361-8415\(01\)00036-6](https://doi.org/10.1016/S1361-8415(01)00036-6), PMID: 11516708
- Johnson S**, Marlow N. 2011. Preterm birth and childhood psychiatric disorders. *Pediatric Research* **69**:11R–18. DOI: <https://doi.org/10.1203/PDR.0b013e318212faa0>, PMID: 21289534
- Johnson SL**, Eckrich T, Kuhn S, Zampini V, Franz C, Ranatunga KM, Roberts TP, Masetto S, Knipper M, Kros CJ, Marcotti W. 2011. Position-dependent patterning of spontaneous action potentials in immature cochlear inner hair cells. *Nature Neuroscience* **14**:711–717. DOI: <https://doi.org/10.1038/nn.2803>, PMID: 21572434
- Khazipov R**, Luhmann HJ. 2006. Early patterns of electrical activity in the developing cerebral cortex of humans and rodents. *Trends in Neurosciences* **29**:414–418. DOI: <https://doi.org/10.1016/j.tins.2006.05.007>, PMID: 16713634
- Kidokoro H**, Okumura A, Watanabe K. 2006. Abnormal brushes in preterm infants with periventricular leukomalacia. *Neuropediatrics* **37**:265–268. DOI: <https://doi.org/10.1055/s-2006-924614>, PMID: 17236104
- Kostovic I**, Rakic P. 1990. Developmental history of the transient subplate zone in the visual and somatosensory cortex of the macaque monkey and human brain. *The Journal of Comparative Neurology* **297**:441–470. DOI: <https://doi.org/10.1002/cne.902970309>, PMID: 2398142
- Kostović I**, Jovanov-Milošević N, Radoš M, Sedmak G, Benjak V, Kostović-Srzić M, Vasung L, Čuljat M, Radoš M, Hüppi P, Judaš M. 2014. Perinatal and early postnatal reorganization of the subplate and related cellular compartments in the human cerebral wall as revealed by histological and MRI approaches. *Brain Structure and Function* **219**:231–253. DOI: <https://doi.org/10.1007/s00429-012-0496-0>, PMID: 23250390
- Kozberg MG**, Ma Y, Shaik MA, Kim SH, Hillman EM. 2016. Rapid Postnatal Expansion of Neural Networks Occurs in an Environment of Altered Neurovascular and Neurometabolic Coupling. *Journal of Neuroscience* **36**:6704–6717. DOI: <https://doi.org/10.1523/JNEUROSCI.2363-15.2016>, PMID: 27335402
- Kroenke CD**, Van Essen DC, Inder TE, Rees S, Bretthorst GL, Neil JJ. 2007. Microstructural changes of the baboon cerebral cortex during gestational development reflected in magnetic resonance imaging diffusion anisotropy. *Journal of Neuroscience* **27**:12506–12515. DOI: <https://doi.org/10.1523/JNEUROSCI.3063-07.2007>, PMID: 18003829
- Lamblin MD**, André M, Challengel MJ, Curzi-Dascalova L, d'Allest AM, De Giovanni E, Moussalli-Salefranque F, Navelet Y, Plouin P, Radvanyi-Bouvet MF, Samson-Dollfus D, Vecchierini-Bliveau MF. 1999. [Electroencephalography of the premature and term newborn. Maturation aspects and glossary]. *Neurophysiologie Clinique = Clinical Neurophysiology* **29**:123–219. PMID: 10367287
- Lee W**, Donner EJ, Nossin-Manor R, Whyte HE, Sled JG, Taylor MJ. 2012. Visual functional magnetic resonance imaging of preterm infants. *Developmental Medicine & Child Neurology* **54**:724–729. DOI: <https://doi.org/10.1111/j.1469-8749.2012.04342.x>, PMID: 22715952
- Lombroso CT**. 1985. Neonatal polygraphy in full-term and premature infants: a review of normal and abnormal findings. *Journal of Clinical Neurophysiology : Official Publication of the American Electroencephalographic Society* **2**:105–155. PMID: 3916839
- Luhmann HJ**, Sinning A, Yang JW, Reyes-Puerta V, Stüttgen MC, Kirischuk S, Kilb W. 2016. Spontaneous Neuronal Activity in Developing Neocortical Networks: From Single Cells to Large-Scale Interactions. *Frontiers in Neural Circuits* **10**:40. DOI: <https://doi.org/10.3389/fncir.2016.00040>, PMID: 27252626
- Makropoulos A**, Aljabar P, Wright R, Hüning B, Merchant N, Arichi T, Tusor N, Hajnal JV, Edwards AD, Counsell SJ, Rueckert D. 2016. Regional growth and atlasing of the developing human brain. *NeuroImage* **125**:456–478. DOI: <https://doi.org/10.1016/j.neuroimage.2015.10.047>, PMID: 26499811
- Mars RB**, Sallet J, Neubert FX, Rushworth MF. 2013. Connectivity profiles reveal the relationship between brain areas for social cognition in human and monkey temporoparietal cortex. *PNAS* **110**:10806–10811. DOI: <https://doi.org/10.1073/pnas.1302956110>, PMID: 23754406
- Merchant N**, Groves A, Larkman DJ, Counsell SJ, Thomson MA, Doria V, Groppo M, Arichi T, Foreman S, Herlihy DJ, Hajnal JV, Srinivasan L, Foran A, Rutherford M, Edwards AD, Boardman JP. 2009. A patient care system for early 3.0 Tesla magnetic resonance imaging of very low birth weight infants. *Early Human Development* **85**:779–783. DOI: <https://doi.org/10.1016/j.earlhumdev.2009.10.007>, PMID: 19926413
- Milh M**, Kaminska A, Huon C, Lapillonne A, Ben-Ari Y, Khazipov R. 2007. Rapid cortical oscillations and early motor activity in premature human neonate. *Cerebral Cortex* **17**:1582–1594. DOI: <https://doi.org/10.1093/cercor/bhl069>, PMID: 16950867

- Miranda-Dominguez O**, Mills BD, Grayson D, Woodall A, Grant KA, Kroenke CD, Fair DA. 2014. Bridging the gap between the human and macaque connectome: a quantitative comparison of global interspecies structure-function relationships and network topology. *Journal of Neuroscience* **34**:5552–5563. DOI: <https://doi.org/10.1523/JNEUROSCI.4229-13.2014>, PMID: 24741045
- Nichols TE**, Holmes AP. 2002. Nonparametric permutation tests for functional neuroimaging: a primer with examples. *Human Brain Mapping* **15**:1–25. DOI: <https://doi.org/10.1002/hbm.1058>, PMID: 11747097
- Niedermeyer E**. 2005. Maturation of the EEG: development of waking and sleep patterns. In: Niedermeyer E, Da Silva F. L (Eds). *Electroencephalography: Basic Principles, Clinical Applications and Related Fields*. Philadelphia: Lippincott Williams & Wilkins.
- Nieuwenhuys R**. 2012. The insular cortex: a review. *Progress in brain research* **195**:123–163. DOI: <https://doi.org/10.1016/B978-0-444-53860-4.00007-6>, PMID: 22230626
- Okumura A**, Hayakawa F, Kato T, Kuno K, Watanabe K. 1999. Positive rolandic sharp waves in preterm infants with periventricular leukomalacia: their relation to background electroencephalographic abnormalities. *Neuropediatrics* **30**:278–282. DOI: <https://doi.org/10.1055/s-2007-973505>, PMID: 10706020
- Okumura A**, Hayakawa F, Kato T, Kuno K, Watanabe K. 2002. Developmental outcome and types of chronic-stage EEG abnormalities in preterm infants. *Developmental Medicine & Child Neurology* **44**:729–734. DOI: <https://doi.org/10.1111/j.1469-8749.2002.tb00278.x>, PMID: 12418612
- Rakic P**, Komuro H. 1995. The role of receptor/channel activity in neuronal cell migration. *Journal of Neurobiology* **26**:299–315. DOI: <https://doi.org/10.1002/neu.480260303>, PMID: 7775964
- Salzwedel AP**, Grewen KM, Vachet C, Gerig G, Lin W, Gao W. 2015. Prenatal drug exposure affects neonatal brain functional connectivity. *Journal of Neuroscience* **35**:5860–5869. DOI: <https://doi.org/10.1523/JNEUROSCI.4333-14.2015>, PMID: 25855194
- Serag A**, Aljabar P, Ball G, Counsell SJ, Boardman JP, Rutherford MA, Edwards AD, Hajnal JV, Rueckert D. 2012. Construction of a consistent high-definition spatio-temporal atlas of the developing brain using adaptive kernel regression. *NeuroImage* **59**:2255–2265. DOI: <https://doi.org/10.1016/j.neuroimage.2011.09.062>, PMID: 21985910
- Smith SM**, Jenkinson M, Woolrich MW, Beckmann CF, Behrens TE, Johansen-Berg H, Bannister PR, De Luca M, Drobnjak I, Flitney DE, Niazy RK, Saunders J, Vickers J, Zhang Y, De Stefano N, Brady JM, Matthews PM. 2004. Advances in functional and structural MR image analysis and implementation as FSL. *NeuroImage* **23 Suppl 1**: S208–S219. DOI: <https://doi.org/10.1016/j.neuroimage.2004.07.051>, PMID: 15501092
- Smith SM**, Nichols TE. 2009. Threshold-free cluster enhancement: addressing problems of smoothing, threshold dependence and localisation in cluster inference. *NeuroImage* **44**:83–98. DOI: <https://doi.org/10.1016/j.neuroimage.2008.03.061>, PMID: 18501637
- Tich SN**, d'Allest AM, Villepin AT, de Belliscize J, Walls-Esquivel E, Salefranque F, Lamblin MD. 2007. Pathological features of neonatal EEG in preterm babies born before 30 weeks of gestational age. *Neurophysiologie Clinique/Clinical Neurophysiology* **37**:325–370. DOI: <https://doi.org/10.1016/j.neucli.2007.10.001>, PMID: 18063234
- Tolner EA**, Sheikh A, Yukin AY, Kaila K, Kanold PO. 2012. Subplate neurons promote spindle bursts and thalamocortical patterning in the neonatal rat somatosensory cortex. *Journal of Neuroscience* **32**:692–702. DOI: <https://doi.org/10.1523/JNEUROSCI.1538-11.2012>, PMID: 22238105
- Tolonen M**, Palva JM, Andersson S, Vanhatalo S. 2007. Development of the spontaneous activity transients and ongoing cortical activity in human preterm babies. *Neuroscience* **145**:997–1006. DOI: <https://doi.org/10.1016/j.neuroscience.2006.12.070>, PMID: 17307296
- Vecchierini MF**, André M, d'Allest AM. 2007. Normal EEG of premature infants born between 24 and 30 weeks gestational age: terminology, definitions and maturation aspects. *Neurophysiologie Clinique/Clinical Neurophysiology* **37**:311–323. DOI: <https://doi.org/10.1016/j.neucli.2007.10.008>, PMID: 18063233
- Volpe JJ**. 1995. 5th Edition. *Specialised studies in the neurological evaluation*. Saunders Elsevier.
- Watanabe K**, Hayakawa F, Okumura A. 1999. Neonatal EEG: a powerful tool in the assessment of brain damage in preterm infants. *Brain and Development* **21**:361–372. DOI: [https://doi.org/10.1016/S0387-7604\(99\)00034-0](https://doi.org/10.1016/S0387-7604(99)00034-0), PMID: 10487468
- White BR**, Liao SM, Ferradal SL, Inder TE, Culver JP. 2012. Bedside optical imaging of occipital resting-state functional connectivity in neonates. *NeuroImage* **59**:2529–2538. DOI: <https://doi.org/10.1016/j.neuroimage.2011.08.094>, PMID: 21925609
- Whitehead K**, Pressler R, Fabrizi L. 2017. Characteristics and clinical significance of delta brushes in the EEG of premature infants. *Clinical Neurophysiology Practice* **2**:12–18. DOI: <https://doi.org/10.1016/j.cnp.2016.11.002>
- Woolrich MW**, Ripley BD, Brady M, Smith SM. 2001. Temporal autocorrelation in univariate linear modeling of fMRI data. *NeuroImage* **14**:1370–1386. DOI: <https://doi.org/10.1006/nimg.2001.0931>, PMID: 11707093
- Xu HP**, Furman M, Mineur YS, Chen H, King SL, Zenisek D, Zhou ZJ, Butts DA, Tian N, Picciotto MR, Crair MC. 2011. An instructive role for patterned spontaneous retinal activity in mouse visual map development. *Neuron* **70**:1115–1127. DOI: <https://doi.org/10.1016/j.neuron.2011.04.028>, PMID: 21689598
- Yang JW**, Hanganu-Opatz IL, Sun JJ, Luhmann HJ. 2009. Three patterns of oscillatory activity differentially synchronize developing neocortical networks in vivo. *Journal of Neuroscience* **29**:9011–9025. DOI: <https://doi.org/10.1523/JNEUROSCI.5646-08.2009>, PMID: 19605639
- Yang JW**, An S, Sun JJ, Reyes-Puerta V, Kindler J, Berger T, Kilb W, Luhmann HJ. 2013. Thalamic network oscillations synchronize ontogenetic columns in the newborn rat barrel cortex. *Cerebral Cortex* **23**:1299–1316. DOI: <https://doi.org/10.1093/cercor/bhs103>, PMID: 22593243

- Zehendner CM**, Tsohataridis S, Luhmann HJ, Yang JW. 2013. Developmental switch in neurovascular coupling in the immature rodent barrel cortex. *PLoS One* **8**:e80749. DOI: <https://doi.org/10.1371/journal.pone.0080749>, PMID: 24224059
- Zingg B**, Hintiryan H, Gou L, Song MY, Bay M, Bienkowski MS, Foster NN, Yamashita S, Bowman I, Toga AW, Dong HW. 2014. Neural networks of the mouse neocortex. *Cell* **156**:1096–1111. DOI: <https://doi.org/10.1016/j.cell.2014.02.023>, PMID: 24581503