

King's Research Portal

DOI:

[10.1007/s00401-018-1830-2](https://doi.org/10.1007/s00401-018-1830-2)

Document Version

Publisher's PDF, also known as Version of record

[Link to publication record in King's Research Portal](#)

Citation for published version (APA):

Apps, J. R., Carreno, G., Gonzalez-meljem, J. M., Haston, S., Guiho, R., Cooper, J. E., Manshaei, S., Jani, N., Hölsken, A., Pettorini, B., Beynon, R. J., Simpson, D. M., Fraser, H. C., Hong, Y., Hallang, S., Stone, T. J., Virasami, A., Donson, A. M., Jones, D., ... Martinez-Barbera, J. P. (2018). Tumour compartment transcriptomics demonstrates the activation of inflammatory and odontogenic programmes in human adamantinomatous craniopharyngioma and identifies the MAPK/ERK pathway as a novel therapeutic target. *Acta Neuropathologica*, 135(5), 757-777. <https://doi.org/10.1007/s00401-018-1830-2>

Citing this paper

Please note that where the full-text provided on King's Research Portal is the Author Accepted Manuscript or Post-Print version this may differ from the final Published version. If citing, it is advised that you check and use the publisher's definitive version for pagination, volume/issue, and date of publication details. And where the final published version is provided on the Research Portal, if citing you are again advised to check the publisher's website for any subsequent corrections.

General rights

Copyright and moral rights for the publications made accessible in the Research Portal are retained by the authors and/or other copyright owners and it is a condition of accessing publications that users recognize and abide by the legal requirements associated with these rights.

- Users may download and print one copy of any publication from the Research Portal for the purpose of private study or research.
- You may not further distribute the material or use it for any profit-making activity or commercial gain
- You may freely distribute the URL identifying the publication in the Research Portal

Take down policy

If you believe that this document breaches copyright please contact librarypure@kcl.ac.uk providing details, and we will remove access to the work immediately and investigate your claim.



Tumour compartment transcriptomics demonstrates the activation of inflammatory and odontogenic programmes in human adamantinomatous craniopharyngioma and identifies the MAPK/ERK pathway as a novel therapeutic target

John R. Apps^{1,2} · Gabriela Carreno¹ · Jose Mario Gonzalez-Meljem^{1,3} · Scott Haston¹ · Romain Guiho¹ · Julie E. Cooper¹ · Saba Manshaei¹ · Nital Jani⁴ · Annett Hölsken⁵ · Benedetta Pettorini⁶ · Robert J. Beynon⁷ · Deborah M. Simpson⁷ · Helen C. Fraser¹ · Ying Hong⁸ · Shirleen Hallang⁹ · Thomas J. Stone^{1,2} · Alex Virasami² · Andrew M. Donson¹⁰ · David Jones¹¹ · Kristian Aquilina¹² · Helen Spoudeas¹³ · Abhijit R. Joshi¹⁴ · Richard Grundy¹⁵ · Lisa C. D. Storer¹⁵ · Márta Korbonits¹⁶ · David A. Hilton¹⁷ · Kyoko Tossell¹⁸ · Selvam Thavaraj¹⁹ · Mark A. Ungless¹⁸ · Jesus Gil¹⁸ · Rolf Buslei^{5,20} · Todd Hankinson¹⁰ · Darren Hargrave²¹ · Colin Goding²² · Cynthia L. Andoniadou^{23,24} · Paul Brogan^{8,25} · Thomas S. Jacques^{1,2} · Hywel J. Williams⁴ · Juan Pedro Martinez-Barbera¹

Received: 16 October 2017 / Revised: 20 February 2018 / Accepted: 2 March 2018
© The Author(s) 2018

Abstract

Adamantinomatous craniopharyngiomas (ACPs) are clinically challenging tumours, the majority of which have activating mutations in *CTNNB1*. They are histologically complex, showing cystic and solid components, the latter comprised of different morphological cell types (e.g. β -catenin-accumulating cluster cells and palisading epithelium), surrounded by a florid glial reaction with immune cells. Here, we have carried out RNA sequencing on 18 ACP samples and integrated these data with an existing ACP transcriptomic dataset. No studies so far have examined the patterns of gene expression within the different cellular compartments of the tumour. To achieve this goal, we have combined laser capture microdissection with computational analyses to reveal groups of genes that are associated with either epithelial tumour cells (clusters and palisading epithelium), glial tissue or immune infiltrate. We use these human ACP molecular signatures and RNA-Seq data from two ACP mouse models to reveal that cell clusters are molecularly analogous to the enamel knot, a critical signalling centre controlling normal tooth morphogenesis. Supporting this finding, we show that human cluster cells express high levels of several members of the FGF, TGFB and BMP families of secreted factors, which signal to neighbouring cells as evidenced by immunostaining against the phosphorylated proteins pERK1/2, pSMAD3 and pSMAD1/5/9 in both human and mouse ACP. We reveal that inhibiting the MAPK/ERK pathway with trametinib, a clinically approved MEK inhibitor, results in reduced proliferation and increased apoptosis in explant cultures of human and mouse ACP. Finally, we analyse a prominent molecular signature in the glial reactive tissue to characterise the inflammatory microenvironment and uncover the activation of inflammasomes in human ACP. We validate these results by immunostaining against immune cell markers, cytokine ELISA and proteome analysis in both solid tumour and cystic fluid from ACP patients. Our data support a new molecular paradigm for understanding ACP tumorigenesis as an aberrant mimic of natural tooth development and opens new therapeutic opportunities by revealing the activation of the MAPK/ERK and inflammasome pathways in human ACP.

Keywords Craniopharyngioma · Odontogenesis · Inflammasome · IL1- β · MAPK/ERK pathway · Trametinib · Paracrine signalling

Electronic supplementary material The online version of this article (<https://doi.org/10.1007/s00401-018-1830-2>) contains supplementary material, which is available to authorized users.

Extended author information available on the last page of the article

Introduction

Adamantinomatous craniopharyngioma (ACP) is the most common tumour of the sellar region in children [39]. Despite being cytologically benign, ACPs display

clinically aggressive behaviour such as destruction of the pituitary gland and invasion of the hypothalamus and visual pathways, altogether leading to chronic severe morbidity and increased mortality during long-term follow-up [41, 43].

ACPs are histologically complex tumours with variable cystic, calcified and solid components. They frequently invade adjacent tissues with infiltrating finger-like structures surrounded by a florid glial and inflammatory reactive tissue [39]. A pathognomonic feature of ACP is the presence of anuclear ghost cells, also known as “wet keratin”, while other common features include calcification and cholesterol clefts [35, 39]. The majority of ACPs have somatic activating mutations in *CTNNB1*, the gene encoding β -catenin [8, 10, 31, 35, 50]. However, nucleo-cytoplasmic accumulation of β -catenin is limited to only a small proportion of cells, often correlating with epithelial whorl-like structures (referred to as β -catenin-accumulating cell clusters), or in single cells throughout the tumour [8, 23, 25, 31, 41]. As expected, these regions correlate with WNT pathway activation, evidenced by the expression of pathway target genes (e.g. *AXIN2* and *LEF1*) [25, 51]. In contrast, in other histological compartments such as the palisading epithelium or stellate reticulum, β -catenin expression is limited to the cell membrane and activation of the WNT pathway is less pronounced [25]. The similarities between ACP and both normal tooth development and odontogenic tumours have been recognised for decades, on the basis of their comparable histopathology and co-expression of enamel proteins, proteinases and some keratins, as well as the occasional identification of fully formed teeth in ACP [6, 42, 49]. However, the molecular mechanisms underlying these commonalities are not well understood [7, 10, 19, 29, 32, 42, 45, 51, 54].

Insight into the functional significance of the β -catenin-accumulating cell clusters has been provided by studies conducted in murine ACP models, where a degradation-resistant (activated) form of β -catenin is expressed in either Rathke’s pouch derivatives (*Hesx1*^{Cre/+}/*Ctnnb1*^{lox(ex3)/+} mouse line; ACP embryonic model) or Sox2-expressing adult pituitary stem cells (*Sox2*^{CreERT2/+}/*Ctnnb1*^{lox(ex3)/+} mouse line; ACP inducible model). Evidence gathered from both models suggests these clusters act in a paracrine manner, driving tumour growth and/or invasion into surrounding tissues through the secretion of a wide range of factors (e.g. SHH, FGFs, BMPs, TGF β 1; as well as pro-inflammatory mediators such IL1, IL6 and other CXC and CC chemokines) [1, 2, 14, 17, 41, 53]. This hypothesis is consistent with their location at the leading edge of tissue invasion in human tumours [3, 9, 53]. These findings have raised interest in discovering therapeutic approaches targeting these clusters and highlighted a need to better understand the pathways and cellular processes active both within clusters and the responding tissues.

Two recent publications have analysed mRNA expression microarray profiles of ACPs, comparing either with other tumour types and control tissues, or with the *BRAF* mutation-driven papillary craniopharyngioma (PCP) subtype. These studies have highlighted the differences between ACP and PCP and identified a number of potential therapeutic targets using differential expression analysis, many of these previously anticipated by studies using the murine models [21, 26]. However, correlation between dysregulated gene pathways in human ACP and tumour architecture has been limited to the analyses of specific proteins by immunostaining. Revealing which pathways are dysregulated in specific tumour cellular compartments is important to increase our understanding of the pathogenesis of human ACP. Additionally, it is a necessary step to determine which cells are likely to be susceptible to specific targeted therapies, helping predict possible outcomes. For instance, pancreatic ductal cell carcinoma (PDCA) epithelial cells secrete SHH and activate the pathway in the tumours, but its targeted inhibition in mouse models and patients causes disruption of the host-derived stroma with little effect on the cancer epithelial cells, resulting in rapid disease progression and increased aggressiveness [36, 46].

In this manuscript, we have performed a comprehensive gene expression study of 18 human ACPs combining whole-tumour RNA-Seq with transcriptomics of laser capture microdissected tumour cellular components to reveal the molecular signatures of specific tumour cell compartments. We complement this gene expression study with proteome analysis and ELISA of both tumour and cystic fluid from ACP patients. Our data provide a molecular rationale for the resemblance of ACP and tooth development and highlight a complex signalling cascade orchestrated by the cluster cells. Of clinical relevance, we identify the MAPK/ERK pathway and inflammasome signalling as potentially targetable pathways and provide preclinical evidence supporting the use of MEK inhibitors against human ACP.

Materials and methods

Human tumour and pituitary samples

Anonymised archival frozen and formalin-fixed paraffin-embedded (FFPE) specimens of ACP and non-functioning pituitary adenoma (NFPA) were identified in the local pathology archive, through the Childhood’s Cancer and Leukaemia Group Tissue Bank, Brain UK and from collaborators. Fetal pituitary tissue (19 weeks corrected gestational age) was accessed through the Human Developmental

Biology Resource (HDBR). Further details can be found in Suppl. Materials and Methods (Online Resource 1).

Laser capture microdissection (LCM)

Two cases (JA004, JA029) were used for LCM because they contained easily definable histological features (clusters, palisading epithelium and glial reaction) and cryopreserved tissue of sufficient quality was available. Further details can be found in Suppl. Materials and Methods (Online Resource 1).

RNA sequencing

For human ACP samples sequencing was performed by UCL Genomics. Murine ACP samples were sequenced by the Oxford Wellcome Trust Centre for Human Genetics. Further details can be found in Suppl. Materials and Methods (Online Resource 1).

Immunostaining of histological sections

Immunohistochemistry and immunofluorescence staining was performed as previously described [1, 14, 26]. Antibody details can be found in Suppl. Materials and Methods (Online Resource 1).

Ex vivo culture of mouse and human tumours

Ex vivo culture of neoplastic pituitaries was performed as described [17] in the presence of either trametinib at 2 or 20 nM (Mekinist) or DMSO (vehicle control). Histological analysis was performed after 18 h. Small pieces of human ACP (around 1–2 mm³) were cultured in identical conditions. The proportion of Ki67 positive and cleaved caspase-3 cells in the ex vivo culture experiments was calculated as an index out of the total DAPI-stained nuclei. Over 150,000 DAPI nuclei were counted from six histological sections per pituitary in a total of six neoplastic pituitaries. Three human tumours were used in the ex vivo experiments and the Ki-67 and cleaved caspase-3 index calculated as described above from four histological sections per tumour (over 192,000 cells counted).

Cytokine multiplex ELISA

Levels of TNF- α , IFN- γ , IL-1 β , IL-6, IL-8, IL-10 and IL-18 were measured in ACP tumour and ACP cystic fluid using a Meso Scale Discovery (MSD) multiplex kit (Meso Scale Diagnostics) as per the manufacturer's instructions. For solid tumours, protein lysates were extracted from pieces of fresh frozen ACP. Briefly, 6- to 28-mg samples were placed in 250 μ l of lysis buffer (150 mM NaCl, 20 mM Tris pH 7.5, 1 mM EDTA, 1 mM EGTA,

1% Triton, with Protease Inhibitor (Roche), 1 mM sodium orthovanadate and 25 mM sodium fluoride). Samples were sonicated on ice and left for 30 min at 4 °C, followed by centrifugation at 20,000g for 10 min and collection of supernatant. Protein concentrations were quantified by Bradford assay. Cytokine levels were normalised against total protein added to the ELISA.

Results

Samples and RNA sequencing data analysis

A total of 18 primary ACP samples and six control tissues (three fetal pituitaries and three non-functioning pituitary adenomas, NFPA) were analysed by RNA-Seq. We chose fetal pituitaries as control sample because ACP is thought to derive from remnants of Rathke's pouch, the primordium of the anterior pituitary. RNA quality from post-mortem normal adult pituitaries was inadequate for RNA sequencing. As NFPA are tumours containing cells similar to the normal adult pituitary and are known to cluster with normal pituitary tissue on expression analysis [21], these were also used as controls. Activating mutations in exon 3 of *CTNNB1* were identified in all of the ACP cases, except for JA011 and JA005, with a mutation allele frequency ranging between 6% and 48% [Suppl. Table 1 (Online Resource 2)]. Targeted DNA sequencing of an adjacent frozen sample of case JA011 revealed a *CTNNB1* p.Gly34Arg mutation with a variant allele frequency of 4.7% [Suppl. Table 1 (Online Resource 2)]. There was insufficient material to perform targeted sequencing on JA005. Immunohistochemistry against β -catenin in case JA005 failed to identify cells, which accumulated the protein and analysis of RNA data did not reveal mutations in other *CTNNB1* exons [Suppl. Table 1 (Online Resource 2)]. The allelic frequencies of mutant *CTNNB1* significantly correlated with the estimated histological tumour content ($r=0.88$, $p=6.61 \times 10^{-8}$) and were consistent with the presence of a heterozygous mutation within all tumour cells [Suppl. Table 1 (Online Resource 2); Fig. 1b]. Principal component analysis (PCA) and clustering confirmed the separation of tumours (including JA005 and JA011) from controls [Fig. 1c; Suppl. Fig. 1a (Online Resource 3)]. Differential gene expression revealed that a total of 6099 genes were significantly expressed at higher levels in tumours versus controls, while 5211 genes were higher in controls versus tumours (adjusted p value <0.1) [Suppl. Table 2a (Online Resource 4)]. The genes and ontology pathways found to be dysregulated in our dataset are consistent with published RNA and immunohistochemical expression studies and demonstrate that these results are robust and biologically meaningful [Fig. 1d; Suppl. Table 2a, b (Online

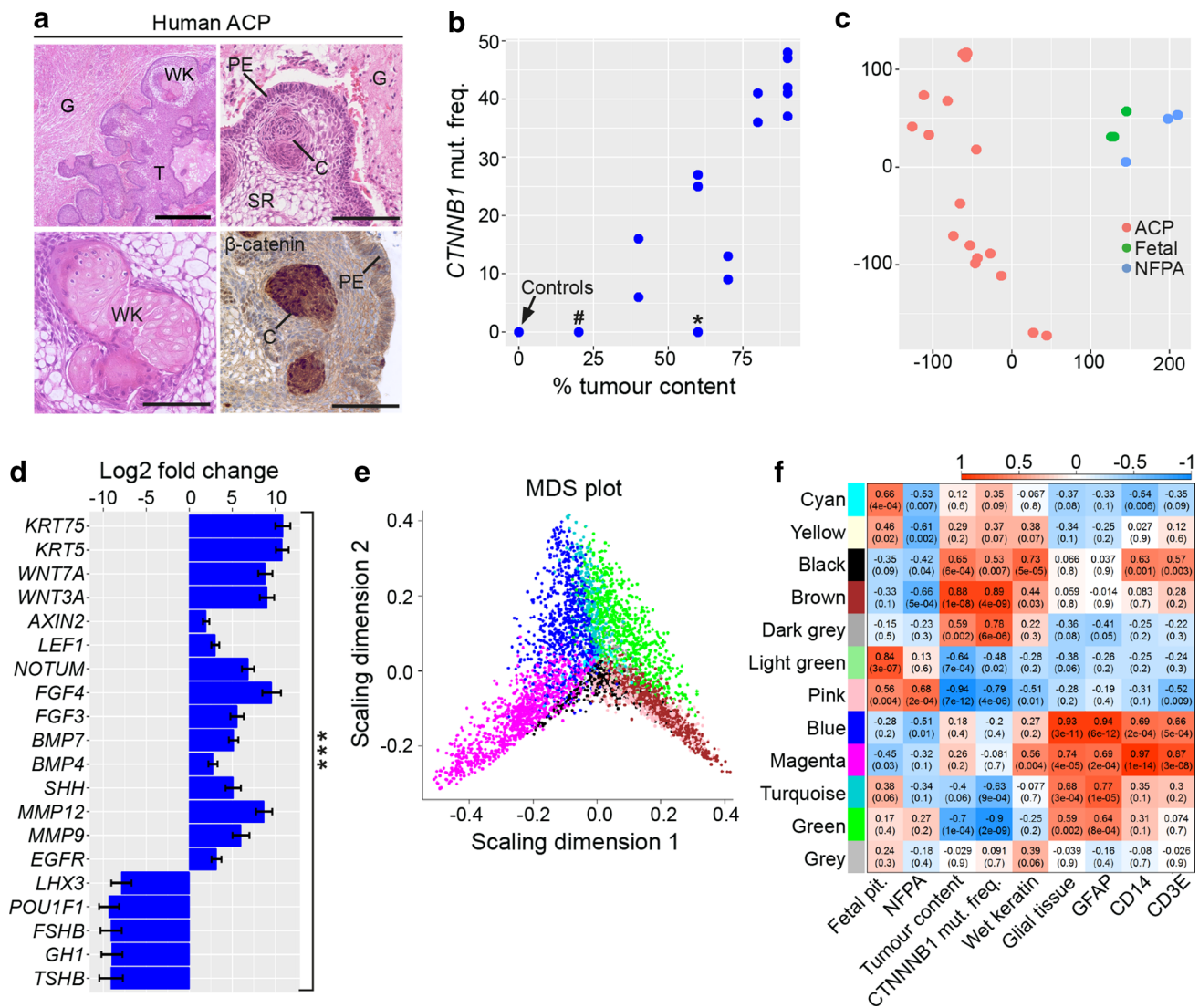

Fig. 1 Bioinformatics analysis of gene expression profiling of human ACP whole tumours identifies modules of genes potentially associated with specific tumour cell compartments. **a** Representative histology of ACP samples showing areas of tumour (T), reactive glial tissue (G), wet keratin/ghost cells (WK), epithelial whorls (C) (epithelial whorls referred to in this paper as clusters), palisading epithelium (PE) and stellate reticulum (SR). Immunohistochemistry using antibodies against β -catenin (β -cat) on case JA029 showing clusters of cells with nuclear-cytoplasmic accumulation. Scale bars 400 μ m (top left panel), 100 μ m (other three panels). **b** Scatterplot revealing a significant correlation between *CTNNB1* mutation frequency and histologically assessed tumour content. # case JA011; * case JA005; controls: fetal pituitaries and NFPA tissues. See Suppl. Table 1 (Online Resource 2) for sample details. **c** Principal component analysis plot showing the separation between adamantinomatous craniopharyngioma (ACP), non-functioning pituitary adenoma (NFPA) and control fetal pituitary tissues (fetal). **d** Bar plot of selected statistically significant and differentially expressed genes, as assessed by DESeq2, in ACP tumours compared with control fetal tissue. Higher

than 0 means higher expression in ACP and lower than 0 means higher in control tissue. The most up-regulated genes in ACP tumours are keratins. Other up-regulated genes include *WNTs* and *WNT* pathway targets (e.g. *NOTUM*, *AXIN2*, *LEF1*), genes known to be expressed in ACP (e.g. *FGFs*, *BMPs*) and previously suggested therapeutic targets (*SHH*, *MMP12*, *MMP9*, *EGFR*). Pituitary transcription factors (*LHX3*, *POU1F1*) and pituitary hormones (e.g. *FSHB*, *GH1*, *TSHB*) are up-regulated in controls. See Suppl. Table 3 (Online Resource 5) for details. Error bars = 1 standard error, *** adjusted p value $< 1 \times 10^{-9}$. **e** Multidimensional scaling plot of expression patterns of the 5000 most differentially expressed genes included in the weighted gene co-expression network analysis (WGCNA) analysis. The colour of each gene indicates its membership to a co-expressed gene expression module. **f** Heatmap of correlations between each module's gene expression profile and phenotypic information. Scale bar indicate r value -1 to $+1$. For instance, the brown module shows a strong correlation with tumour content and mutational frequency, whilst the blue module correlates with the presence of glial reactive tissue and GFAP.

Resource 4) and Suppl. Table 3 (Online Resource 5)] [1, 2, 10, 16, 21, 24].

Computational modular analysis and transcriptomics of laser capture microdissected tumour cells reveal the molecular signatures of specific cellular compartments

Next, we aimed to further dissect the molecular signatures obtained from the RNA-Seq data and establish if these correlated with particular tumour characteristics including diagnosis, percentage of tumour content, *CTNNB1* mutation allele frequency and the presence of specific histological features. Weighted gene co-expression network analysis (WGCNA) was used to describe the correlation patterns among genes across samples, resulting in the identification of 12 distinct patterns of gene expression (modules), which were assigned a colour identifier (Fig. 1e). Three major distinct patterns of gene expression across the samples were determined: (1) the brown module, consisting of genes relating to epithelial differentiation and whose expression correlated with percentage tumour content and *CTNNB1* mutation allele frequency [Fig. 1f; Suppl. Table 4a, e (Online Resource 6); Suppl. Fig. 2a (Online Resource 3)]; (2) the blue and turquoise modules, containing genes involved in nervous system development, whose expression correlated with the presence of reactive glial tissue [Fig. 1f; Suppl. Table 4a, j, l (Online Resource 6); Suppl. Fig. 3a, b (Online Resource 3)]; (3) the magenta module, including inflammation-related genes whose expression correlated with immune cell markers such as CD14 [Fig. 1f; Suppl. Table 4a, k (online Resource 6); Suppl. Fig. 2d (Online Resource 3)]. Further details of other identified modules are presented in Suppl. Results (Online Resource 1), Suppl. Figs. 2–4 (Online Resource 3) and Suppl. Table 4 (Online Resource 6). WGCNA of the human ACP microarray data published by Gump et al. [21] also showed moderate preservation of the major modules with our datasets [Suppl. Results (Online Resource 1)], suggesting that the molecular signatures of the main cellular types within ACP samples (i.e. tumour epithelium, reactive glial tissue and inflammatory infiltrate) may be contained in specific modules.

To validate the WGCNA results, we profiled specific cellular compartments of human ACP, through the isolation of cluster cells, palisading epithelium and reactive glial tissue by laser capture microdissection (LCM) (Fig. 2a, b). As a result of the rarity of suitable tissue, we performed this experiment using only two human ACP tumours, nonetheless RNA-Seq data was robust and representative of the isolated cell compartments. For instance, gene set enrichment analysis (GSEA) confirmed the enrichment of a WNT signalling expression signature in tumour tissue (i.e. clusters plus palisading epithelium, PE) when compared with glial

reactive tissue (normalised enrichment score (NES)=1.52, false discovery rate (FDR)=0.106), whilst an inflammatory response signature was associated with the glial reactive tissue (NES=−1.87, FDR=0.03) (Fig. 2c). Enrichment for WNT signalling was stronger in the clusters relative to both PE (NES=1.81, FDR=0.013) and glial tissue (NES=1.82, FDR=0.004), in agreement with the higher expression of WNT target genes in cluster cells (e.g. *AXIN2*, *LEF1* and *NOTUM*) (Fig. 2c) [14]. A full list of the differentially expressed genes between clusters, palisading epithelium and reactive glia is shown in Suppl. Table 2c–e (Online Resource 4).

By systematically comparing the molecular signatures obtained from these profiling experiments with the modules previously described, we confirmed that the brown module genes were enriched in the signature of tumour cell compartments (i.e. cluster cells and palisading epithelium) (NES=2.24, FDR<0.001) (Fig. 2d). In contrast, both the blue and turquoise module genes were predominantly expressed by reactive glia (blue, NES=−3.36; turquoise, NES=−3.06; FDR<0.001) (Fig. 2d). Supporting the notion that these modules represent specific signatures, genes known to be expressed in tumour epithelium, such as WNT targets (e.g. *AXIN2*, *NOTUM*), *FGF3* and *BMP4* were contained in the brown module [Suppl. Table 4a (Online Resource 6)]. Likewise, genes known to be expressed in the glial reactive tissue, such as *GFAP*, *S100B* and *NKX2.2* were contained in the blue and turquoise modules [Suppl. Table 4a (Online Resource 6)]. Of interest, the three genes with the strongest brown module membership score (a measure of the degree of co-expression) were *TP63*, *APCDD1L* and *BCL11B* [Suppl. Table 3a (Online Resource 6)]. *TP63* has previously been shown to be expressed in the tumour cells in human ACP [11], but *APCDD1L* and *BCL11B* have not been implicated in ACP. Consistently, immunofluorescence of ACP histological sections revealed the expression of *BCL11B* and *TP63* exclusively in tumour cell compartments, including clusters, palisading epithelium and stellate reticulum, but not within surrounding reactive tissue (Fig. 2e). Similarly, immunofluorescence revealed expression of *APCDD1L* mostly in the cluster cells with no expression in the vast majority of the glial tissue except for cells adjacent to the tumour cells [Suppl. Fig. 5 (Online Resource 3)]. This is in agreement with the differential expression analysis of the laser capture microdissection dataset showing that *APCDD1L* is highly expressed in the clusters versus glial reactive tissue [40.46-fold, adjusted *p* value=0.12; Suppl. Table 2e (Online Resource 4)]. Plotting of normalised expression levels confirmed the relationship of these brown module genes with *CTNNB1* mutation allele frequency, further supporting that expression of these genes is enriched within the tumour cells ($r=0.83, 0.95, 0.96$ respectively for each gene, $p<1\times10^{-5}$) [Suppl. Fig. 6 (Online Resource 3)].

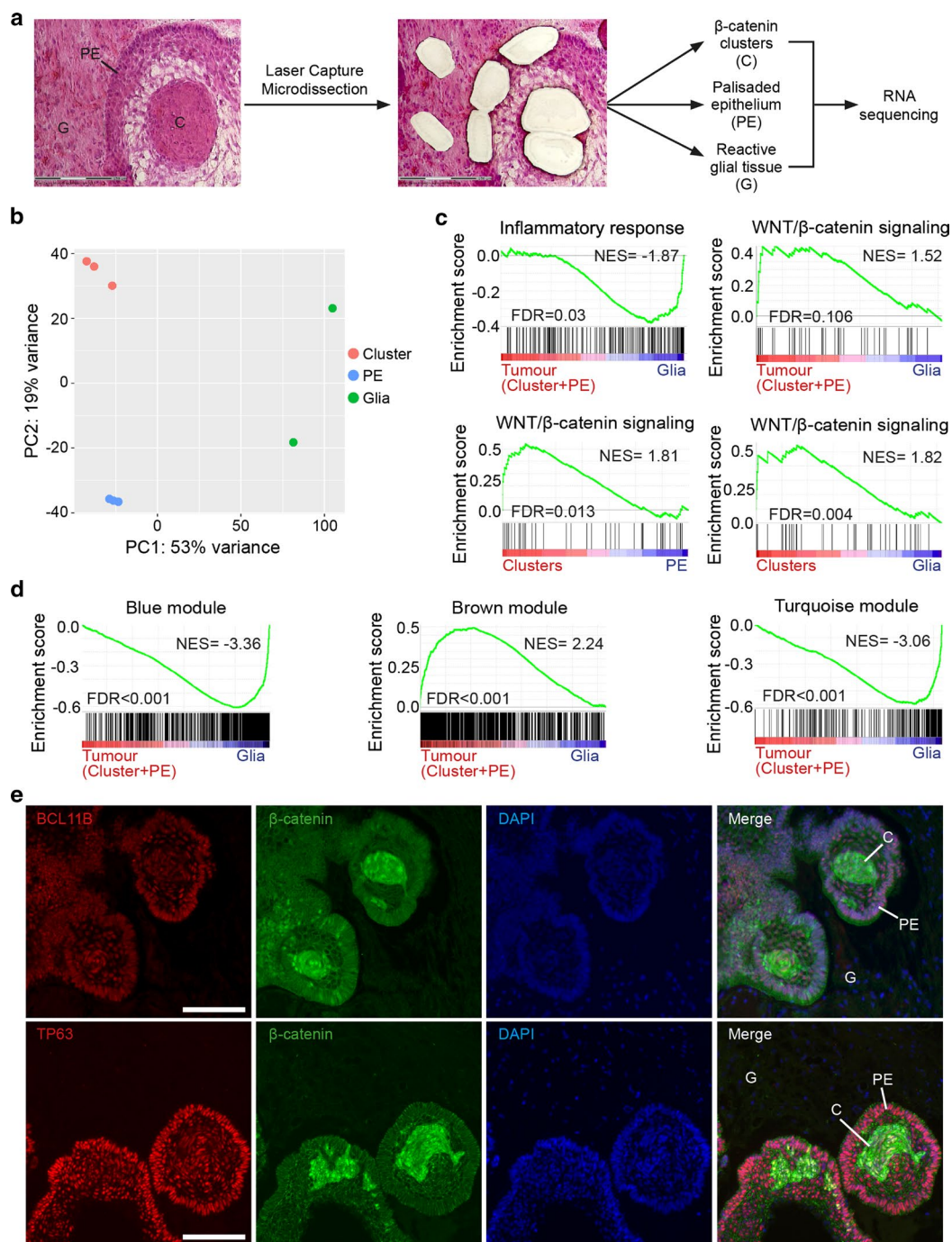

Fig. 2 Gene profiling of laser capture microdissected tumour cells confirms the WGCNA, identifying modules associated with tumour cell compartments and revealing novel ACP genes. **a** Scheme of the experimental approach. Histological sections of tumour samples JA004 and JA029 were subjected to laser capture microdissection (LCM) to isolate β -catenin-accumulating cell clusters (C), palisading epithelium (PE) and glial reactive tissue (G). Biological duplicates were performed for clusters and palisading epithelium in case JA004. RNA was purified from each of these tumour cell compartments, amplified and sequenced. **b** Principal component analysis reveals grouping of the data from laser capture microdissected samples. **c** Gene set enrichment analysis revealing the enrichment of an inflammatory signature in microdissected glial reactive tissue relative

to tumour tissue (i.e. genes included in clusters plus palisading epithelium), whilst a WNT signalling expression signature is associated with the microdissected tumour tissue. Enrichment for WNT signalling was stronger in the clusters relative to both PE and glial tissue. **d** Gene set enrichment analysis showing the enrichment of the brown module genes with a signature of tumour cell compartments (i.e. genes including in cluster cells plus palisading epithelium). In contrast, both the blue and turquoise module genes are predominantly expressed by reactive glia. **e** Double immunofluorescence staining revealing the expression of BCL11B and TP63 in the epithelial components of the tumour, including palisading epithelium (PE) and β -catenin accumulating clusters (C), but not in reactive glial tissue (G). NES normalised enrichment score, FDR false discovery rate. Scale bars 100 μ m

These datasets represent a useful resource for the identification of novel genes specifically expressed or highly enriched within particular human ACP cell compartments. Together, these studies have revealed the molecular signatures of the tumour epithelium (i.e. cluster cells and palisading epithelium) and glial reactive tissue (astrocytes and immune cells).

Human ACP clusters are molecularly analogous to the enamel knot and activate a transcriptional programme resembling odontogenesis

We then used the RNA data from profiling whole tumours and compartment-specific molecular signatures obtained by LCM to explore the relationship between ACP and odontogenesis at a molecular level. The brown module genes, enriched in the signature of tumour cell compartments, contained genes related to odontogenesis [Suppl. Table 4a, e (Online Resource 6)]. GSEA was performed using sets of genes experimentally confirmed to be expressed in specific cell types during tooth development in human and other species [30]. These studies revealed that, compared to control tissues (fetal pituitary and NFPA), human ACP tumours (based on whole-tumour RNA datasets) were enriched for genes expressed in both ameloblasts (NES = 2.57, FDR < 0.001) and their precursors, the inner enamel epithelium (NES = 2.79, FDR < 0.001; dataset from all stages of inner epithelium development (Fig. 3a) [30]. The expression of ameloblast transcription factors (e.g. *BCL11B*, *MSX2*), enamel genes (*ENAM*, *AMELX*, *AMELY*, *AMBN*) and proteinases (*MMP20*, *KLK4*) was significantly higher in human ACP compared with control tissues [Fig. 3b; Suppl. Table 5 (Online Resource 7)]. In contrast, genes specifically expressed in dental mesenchyme-derived odontoblasts were not up-regulated in human ACP (e.g. *MSX1*, *DSPP*) [Fig. 3b; Suppl. Table 5 (Online Resource 7)].

By comparing the molecular signatures of specific tumour compartments obtained by LCM with curated gene sets derived from distinct cell types present during tooth development [30], we identified molecular similarities between the ACP β -catenin-accumulating cell clusters and the enamel knot, a critical signalling centre within the developing tooth [28, 55]. Gene set enrichment analysis revealed a significant enrichment of the enamel knot gene signature in human cluster cells when compared with either palisading epithelium (NES = 1.90, FDR = 0.004) or to reactive glial tissue (NES = 1.79, FDR = 0.01) (Fig. 3c). Enamel knot signals act on the inner enamel epithelium at the cap stage of tooth development to control proliferation and tooth morphogenesis, and we identified a strong enrichment between palisading epithelium and cap-stage enamel epithelium [30], suggesting that palisading and enamel epithelium may be equivalent structures (NES = -1.69, FDR = 0.008) (Fig. 3c).

We validated these findings further by immunofluorescence against p21/CDKN1A, a marker of the enamel knot, which showed specific signal mostly restricted to human ACP clusters ($n = 8$ tumour samples; Fig. 3d), consistent with previous reports [10, 17]. In addition, the ectodysplasin receptor (EDAR), whose signalling pathway has been strongly implicated in enamel knot formation but not previously studied in ACP [55, 56], was highly expressed in ACP tumours compared with controls (467.88-fold; adjusted p value = $1.37\text{E}-29$) and in β -catenin clusters relative to palisading epithelium (10.85-fold; adjusted p value = 0.0001) or glial reactive tissue (357.05-fold; adjusted p value = $9.77\text{E}-05$) [Suppl. Table 2a, d, e (Online Resource 4)]. Immunofluorescence confirmed the expression of EDAR in human cluster cells and its absence in the glial reactive tissue, further confirming similarities between ACP clusters and the enamel knot ($n = 5$ human tumours; Fig. 3d).

To test further these findings, we performed RNA-Seq on three *Hesx1*^{Cre/+}/*Ctnnb1*^{lox(ex3)/+} neoplastic and three control pituitaries at postnatal day 1 (P1). As in human ACP, GSEA also confirmed greater expression of inner enamel epithelium (cap stage) (NES = 2.61, FDR < 0.001) and ameloblast (NES = 2.38, FDR < 0.001) genes in *Hesx1*^{Cre/+}/*Ctnnb1*^{lox(ex3)/+} neoplastic pituitaries at P1 compared with wild-type controls, further highlighting the molecular relationship between mouse ACP and tooth development [Fig. 3e; Suppl. Table 2f (Online Resource 4)]. Mouse ACP also contains β -catenin-accumulating cell clusters, and we have previously characterised their expression profiles in both the *Hesx1*^{Cre/+}/*Ctnnb1*^{lox(ex3)/+} embryonic and the *Sox2*^{CreERT2/+}/*Ctnnb1*^{lox(ex3)/+} inducible mouse models of ACP [1, 17]. GSEA revealed a molecular signature of the enamel knot in the clusters from both of these mouse models (embryonic model, NES = 1.90, FDR = 0.003; inducible model NES = 2.44, FDR < 0.001) (Fig. 3f). Expression of p21 has recently been reported to be enriched in the clusters in mouse ACP [17], but EDAR immunostaining was inconclusive, possibly because the antibody does not recognise mouse EDAR. Together, these results reveal molecular analogies shared between ACP β -catenin-accumulating clusters with the enamel knot and the palisading epithelium with the inner enamel epithelium.

Cell clusters orchestrate paracrine signalling within human and murine ACP

The molecular similarities between human clusters and the enamel knot prompted us to explore further whether the clusters may also act as signalling centres in human ACP tumours. In agreement with this notion, our RNA profiling revealed that human ACP clusters expressed high levels of members of the FGF, BMP and WNT families of secreted

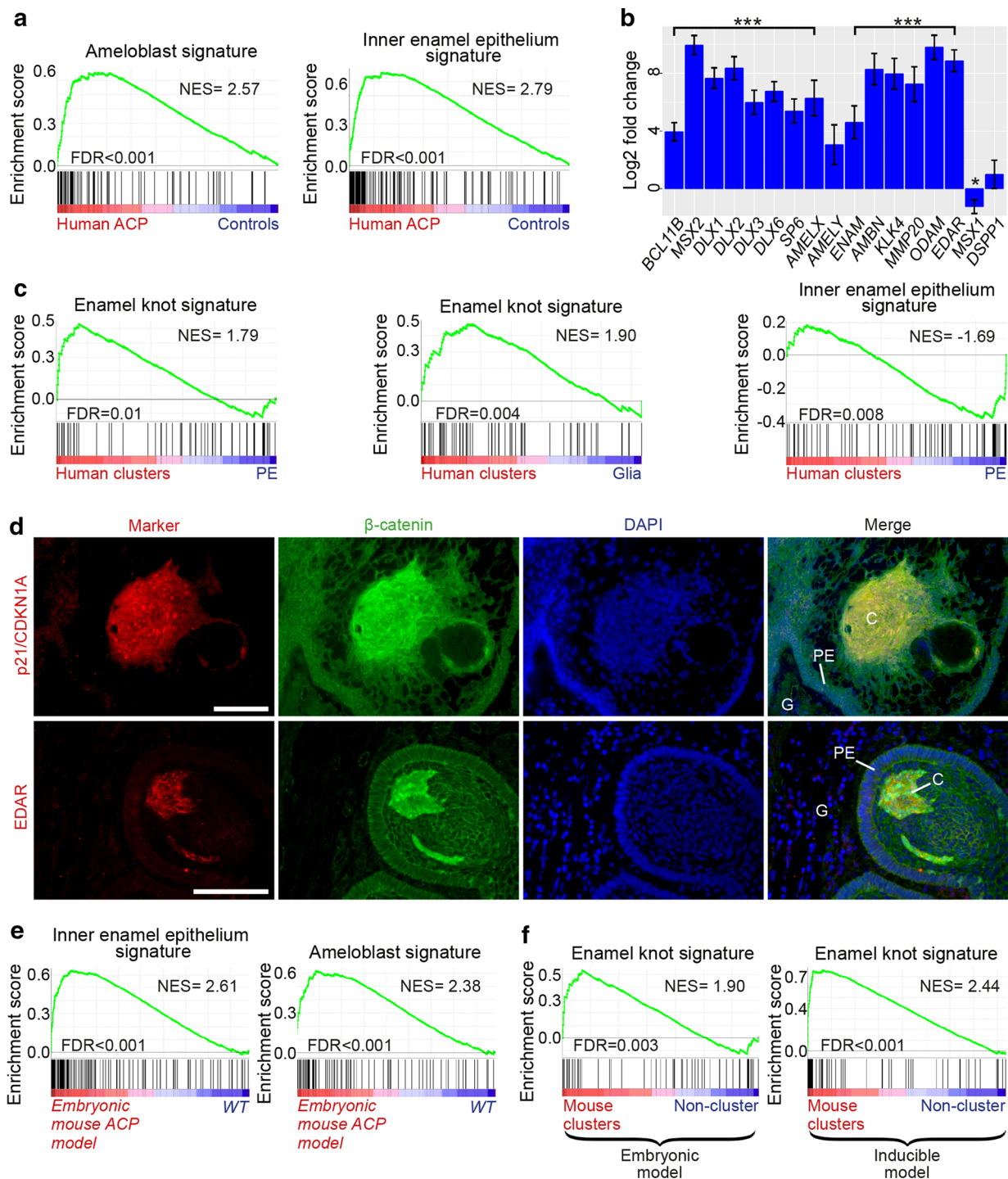

Fig. 3 ACP and developing mammalian tooth share common molecular signatures. **a** Gene set enrichment plots showing that ACP tumours are enriched for genes expressed by ameloblasts and inner enamel epithelium. Results obtained from using the RNA dataset from profiling whole ACP tumours. **b** Expression of relevant ameloblast-related genes is significantly expressed at higher levels in whole ACP tumours compared with control tissues (fetal pituitary and NFPA). See Suppl. Table 5 (Online Resource 7) for details (***) adjusted p value $< 1 \times 10^{-7}$, * adjusted p value = 0.028). **c** Gene set enrichment plots showing that the cluster cells are enriched for genes expressed in the enamel knot whilst palisading epithelium shows a signature of

inner enamel epithelia at cap stage. Results obtained from using the RNA dataset from profiling microdissected ACP compartments. **d** Double immunofluorescent staining reveals the co-expression of p21/CDKN1A and EDAR, two enamel knot markers, in the β -catenin-accumulating clusters. **e** Gene set enrichment analysis showing that both the inner enamel epithelium and ameloblast gene signatures are enriched in the embryonic mouse ACP model compared with wild-type controls (WT). **f** Enrichment plots confirming that mouse clusters from both the embryonic and inducible ACP mouse models show a molecular signature of the enamel knot. NES normalised enrichment score, FDR false discovery rate. Scale bars 100 μ m

factors compared with either palisading epithelium or reactive glia [Suppl. Fig. 7 (Online Resource 3); Suppl. Table 2d, e (Online Resource 4)]. *SHH* was also highly expressed by the cluster cells (Suppl. Fig. 7a), as previously shown [1]. The activation of the WNT pathway in human ACP has been well documented, and we identified the expression of several WNT ligands (e.g. *WNT4*, *WNT5A*, *WNT6*, *WNT7A*, *WNT10A*, *WNT10B* and *WNT16*) in the clusters relative to the palisading epithelium or glial reactive tissue [Suppl. Fig. 7b (Online Resource 3); Suppl. Table 2d, e (Online Resource 4); adjusted p value ≤ 0.03]. To reveal the cells responding to FGF, TGF β and BMP factors, we analysed the expression of the ligands and their receptors in our human RNA-Seq datasets and performed immunofluorescence against downstream signalling effectors indicating pathway activation.

FGFR1–3 were broadly expressed across tumour and glial cells and not differentially expressed between compartments [Suppl. Fig. 7b (Online Resource 3); Suppl. Table 2d, e (Online Resource 4)]. The ligands *FGF3*, *FGF4*, *FGF9*, *FGF12*, *FGF13*, *FGF18* and *FGF19* were highly expressed in the clusters relative to the palisading epithelium or the glial reactive tissue [adjusted p value ≤ 0.1 ; Suppl. Fig. 7a, b (Online Resource 3); Suppl. Table 2d, e (Online Resource 4)]. Downstream activation of the MAPK/ERK pathway, as evidenced by phosphorylation of ERK1/2, was identified by immunohistochemistry and immunofluorescence within the palisading epithelium around the clusters and neighbouring reactive tissue, but no positive signal was observed in the clusters themselves (Fig. 4a, b, d). Particularly prominent staining was detected at the leading edge of tissue invasion (Fig. 4a). Areas of palisading epithelium around the clusters were often enriched for the proliferation marker Ki67 (Fig. 4c), concurrent with elevated pERK1/2+ve staining (Fig. 4b). Double immunofluorescence of three human ACP samples revealed a variable degree of co-localisation between Ki67 and pERK1/2 expression (Fig. 4d) (tumour 1: 80%, 45 co-expressing cells out of 56 Ki67+ve cells; tumour 2: 44%, 26 co-expressing/59 Ki67+ve cells; tumour 3: 15%, 5 co-expressing/33 Ki67+ve cells).

BMP4 and *BMP8A* were highly expressed by clusters (adjusted p value ≤ 0.001) and *BMPR1A* and *BMPR2* were expressed across all cell types, whilst *BMPR1B* was highly expressed in the glial reactive tissue (adjusted p value = 0.00011) [Suppl. Fig. 7b (Online Resource 3); Suppl. Table 2d, e (Online Resource 4)]. Activation of the pathway, as evidenced by immunofluorescence staining against phosphorylated SMAD1/5/9 was widely present in tumour cells, particularly in proximity to the clusters, but was absent from the palisading epithelium (Fig. 4f). Other members of the TGF superfamily of secreted factors, such as *TGFBI-3*, as well as their receptors were broadly expressed across all tumour compartments, although *TGFBI*

appeared non-significantly elevated in clusters relative to both PE (4.9-fold, unadjusted p value = 0.08; adjusted p value not assessed because of inadequate read numbers) and glial tissue (9.5-fold, adjusted p value = 0.37) [Suppl. Fig. 7a, b (Online Resource 3); Suppl. Table 2d, e (Online Resource 4)]. Double immunofluorescence against β -catenin and phospho-SMAD3 revealed the activation of the TGF β pathway in tumour cells and reactive tissue. Increased signal was apparent within areas of reactive tissue closest to tumour cells (Fig. 4e).

We have previously shown that murine clusters in the *Hesx1^{Cre/+}/Ctnnb1^{lox(ex3)/+}* embryonic model of ACP also express several genes of the FGF, TGF β and BMP families [1], but the activation of these pathways has not been demonstrated so far. Immunofluorescent staining revealed strong expression of p-ERK1/2 in cells directly surrounding the β -catenin-accumulating clusters, which displayed no positive staining themselves (Fig. 5a). p-SMAD3 and p-SMAD1/5/9 staining was mostly observed in cells near the clusters, with some cluster cells showing weak staining (Fig. 5b, c). These analyses are consistent with the hypothesis that human and murine clusters act as signalling centres through the expression of multiple ligands that activate the SHH, WNT, MAPK/ERK, TGF β and BMP signalling pathways in neighbouring cells.

Preclinical studies provide support for an important role of the MAPK/ERK pathway in the pathogenesis of both human and mouse ACP

To further understand the role of the MAPK/ERK pathway in human ACP and to test its potential as a therapeutic target, we targeted this pathway using trametinib, a specific MEK inhibitor that has shown promising results in MAPK/ERK-driven solid tumours [34, 48] and currently being trialled in children and adolescents with a variety of solid tumours (NIH-NCI clinical trial: NCT02124772).

The neoplastic pituitaries of the *Hesx1^{Cre/+}/Ctnnb1^{lox(ex3)/+}* mice at postnatal day 1 (P1) contain well-defined β -catenin-accumulating clusters. To test the effects of trametinib in the mouse model, we cultured neoplastic pituitaries at P1 in the presence or absence of 2 and 20 nM trametinib for 18 h ($n = 6$ pituitaries). P1 neoplastic pituitaries resemble human ACP more closely than older stages of murine tumour development at both the histological and molecular levels [4, 17, 40]. Immunofluorescence revealed an obvious decrease in p-ERK1/2 immunofluorescence within the neoplastic pituitaries upon trametinib treatment with both concentrations, which was more apparent at 20 nM, demonstrating the successful inhibition of the MAPK/ERK pathway (Fig. 6a). Assessment of proliferation revealed a significant reduction in the Ki67 proliferation index between the 20 nM trametinib-treated and vehicle control groups

Human ACP

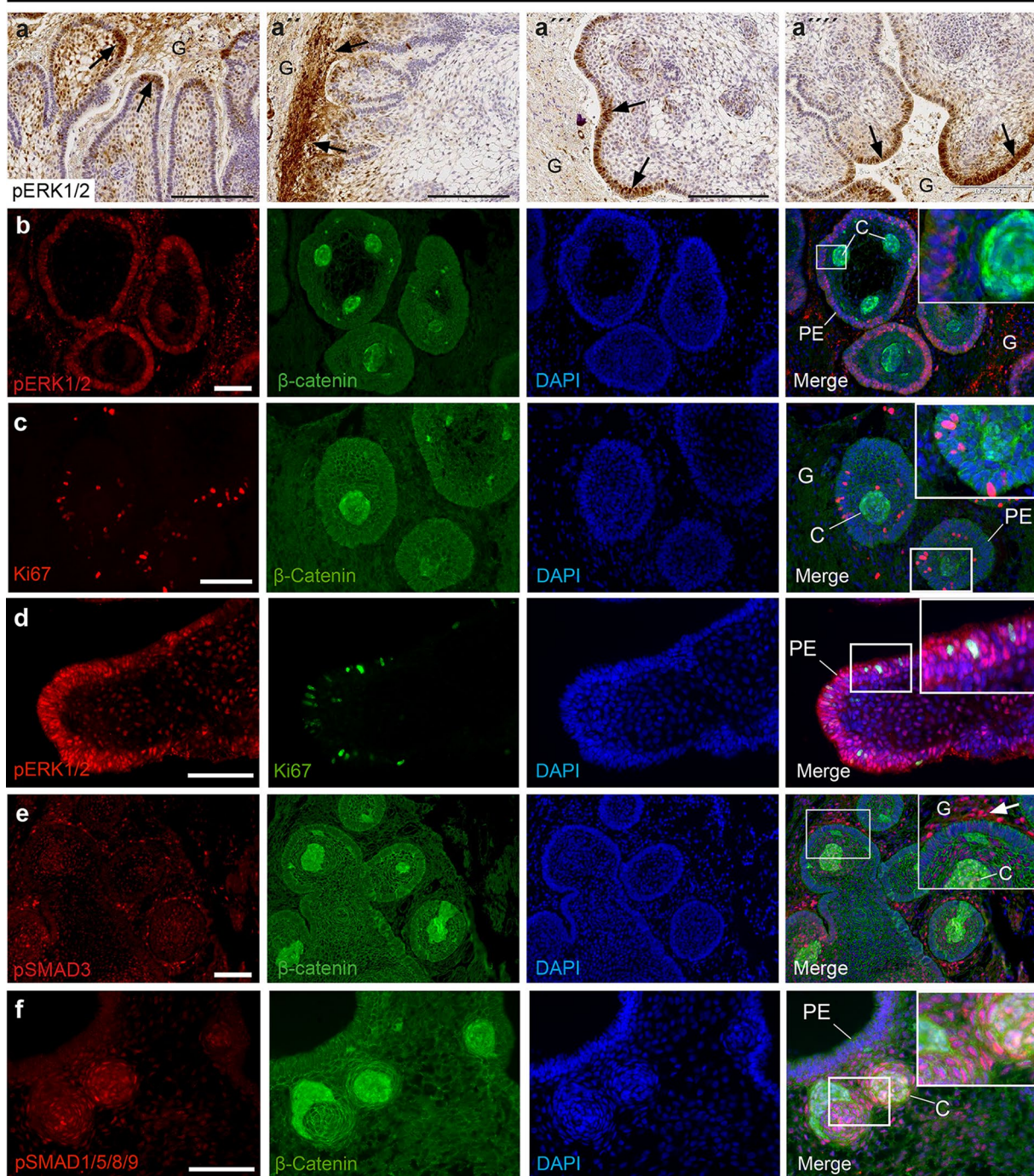

Fig. 4 Identification of the activation of the MAPK/ERK, TGF β and BMP signalling pathways in human ACP. **a** Immunohistochemistry revealing the expression of phosphorylated ERK1/2 (pERK1/2), a read out of active MAPK/ERK pathway, at the tips of the invading tumour epithelium (palisading epithelium, arrows in **a**, **a'''** and **a''''**) and within reactive glial tissue (G; arrows in **a''**). **b** Double immunofluorescent staining showing pERK1/2 expression in the palisading epithelium (PE) around the β -catenin accumulating clusters (C), which express several activating ligands of the MAPK/ERK pathway (see main text for details). Note that cells within the reactive glial tissue (G) are also pERK1/2 positive. **c** Double immunofluo-

rescence revealing abundant Ki67+ve cells in the palisading epithelium close to clusters. **d** Double immunofluorescence showing Ki67 and pERK1/2 co-expression within the palisading epithelium (PE). **e** Double immunofluorescence showing pSMAD3 staining, indicating activation of TGF β signalling, in both tumour and reactive glia, with strongest signal in reactive tissue adjacent to tumour epithelia (arrowhead). Double immunofluorescence reveals pSMAD1/5/9 staining, indicating BMP signalling in cells within and adjacent to the β -catenin-accumulating clusters (C). Note the absence of staining in the palisading epithelium (PE). Scale bars: **a**–**a'''** 200 μ m; **b**–**f** 100 μ m

(vehicle, $11.6\% \pm 1.10$; 2 nM trametinib, $10.7\% \pm 1.34$; 20 nM trametinib, $9.17\% \pm 1.27$; mean \pm standard deviation; Kruskal–Wallis test followed by Dunn’s multiple comparison test; vehicle vs 2 nM $p=0.2438$; vehicle vs 20 nM $p=0.00018$) (Fig. 6b). Likewise, both trametinib treatments resulted in a dose-dependent significant increase in active caspase-3 immunofluorescence, a marker of apoptosis (vehicle, $2.88\% \pm 1.08$; 2 nM trametinib, $5.15\% \pm 2.23$; 20 nM trametinib, $10.7\% \pm 2.35$; mean \pm standard deviation; Kruskal–Wallis test followed by Dunn’s multiple comparison test; vehicle vs 2 nM $p=0.00756$; vehicle vs 20 nM $p=0.000002$) (Fig. 6c).

Next, we performed similar ex vivo culture experiments using small pieces of human ACP tumours, which were cultured with and without trametinib ($n=3$ ACP tumours; 2 and 20 nM trametinib or vehicle control) for 18 h. Inhibition of the MAPK/ERK pathway was revealed by a reduction of p-ERK1/2 immunofluorescence in trametinib-treated tumours relative to vehicle-treated controls, which was more accentuated at 20 nM (Fig. 7a). Immunohistochemistry revealed a dose-dependent, significant decrease in the Ki67 proliferation index upon treatment with trametinib (vehicle, $0.950\% \pm 0.140$; 2 nM trametinib, $0.614\% \pm 0.240$; 20 nM trametinib, $0.551\% \pm 0.168$; mean \pm standard deviation; Kruskal–Wallis test followed by Dunn’s multiple comparison test; vehicle vs 2 nM $p=0.0028$; vehicle vs 20 nM $p=0.00030$). Similarly, assessment of apoptosis uncovered a dose-dependent increase in apoptosis, which reached significance at 20 nM (vehicle, $1.43\% \pm 0.404$; 2 nM trametinib, $1.99\% \pm 0.514$; 20 nM trametinib, $3.44\% \pm 1.56$; mean \pm standard deviation; Kruskal–Wallis test followed by Dunn’s multiple comparison test; vehicle vs 2 nM $p=0.07033$; vehicle vs 20 nM $p=0.000052$). Combined together, these preclinical studies provide preliminary evidence for a potential anti-tumoural effect of trametinib on ACP. Specifically, we show that trametinib treatment significantly reduces proliferation and increases apoptosis in both human and mouse ACP in vitro.

Cytokine profiling of tumour and cystic fluid suggests activation of the inflammasomes in human ACP

Our transcriptional analysis of whole ACP tumours exposed another major pattern of gene expression, the magenta module, which correlated with immune cell markers and was enriched for immune system genes [Fig. 1f; Suppl. Table 4a, k (Online Resource 6); Suppl. Fig. 2d (Online Resource 3)]. Supporting this finding, immunohistochemistry against CD68 and CD3 revealed myeloid-derived (CD68+ve) and lymphoid-derived (CD3+ve) cells variably infiltrating the reactive glial and tumour epithelial compartments within

human ACP (Fig. 8a). Of note, myeloid cells, as evidenced by immunohistochemistry for CD68 or IBA1, were frequently observed in close association with the cholesterol clefts (Fig. 8a).

In addition, cytokine-encoding genes were highly up-regulated in ACP whole tumours compared with controls [Suppl. Table 6 (Online Resource 8)]. The expression of *IL1B*, *IL18* and *IL10* correlated significantly with the immune infiltrate and inflammatory cell markers, particularly CD14 and CD68 ($r>0.73$, $p<1 \times 10^{-5}$), as opposed to *CTNNB1* mutation allele frequency [Fig. 8b; Suppl. Table 6 (Online Resource 8)]. This suggests that cytokine expression predominantly derived from immune rather than tumour cells. The presence of cytokines in the ACP tumours was also assessed by multiplex ELISA against IL1B, IL6, IL8 (CXCL8), IL10, IL18, TNF (TNF α) and IFNG (IFN γ), which revealed the expression of all of these but IFNG in protein lysates from eight human ACPs (Fig. 8c). This is in line with recent findings [13]. Immunohistochemistry against IL1B, IL6 and IL8 did not yield reliable results in our hands using different antibodies.

The cystic fluid of ACP has been shown to contain inflammatory modulators [13, 59]. To explore the protein composition in greater detail, comprehensive proteome analysis was completed on cystic fluid from six ACP patients [Suppl. Materials and Methods (Online Resource 1)]. To obtain greater depth in the proteome coverage, samples of fluid were first subjected to a combinatorial peptide bead equalisation [Suppl. Fig. 8a (Online Resource 3)]. In total, 461 proteins were identified in all samples, using an FDR of 1% and requiring at least two unique peptides for each protein [Suppl. Table 7 (Online Resource 9)]. The overall proteome profile of all six cystic fluid samples was similar [Suppl. Fig. 8b (Online Resource 3)], covering an excess of five orders of magnitude. The most abundant proteins included albumin and several inflammation-associated proteins such as apolipoproteins, particularly APOA1 and APOA2, complement system proteins and immunoglobulins [Suppl. Fig. 8c (Online Resource 3)]. Ontology analysis revealed an enrichment for terms related to immune/defence response, inflammation and sterol metabolism [Suppl. Fig. 8d (Online Resource 3)]. Cytokines were not detected in the proteome analysis, almost certainly attributable to their very low concentrations. We used multiplex ELISA to demonstrate the presence of IL1B, IL6, IL8, IL10, IL18, TNF and IFNG in the cystic fluid and whole ACP tumour protein lysates (Fig. 8c).

The cytokine profile identified in the ACP RNA-Seq dataset, in particular the significantly higher expression of *IL1A* (18.1-fold), *IL18* (14.8-fold), *TNF* (10.4-fold) and *IL1B* (7-fold) in human ACP tumours relative to controls, was suggestive of inflammasome activation [Suppl.

Mouse embryonic ACP model at P1

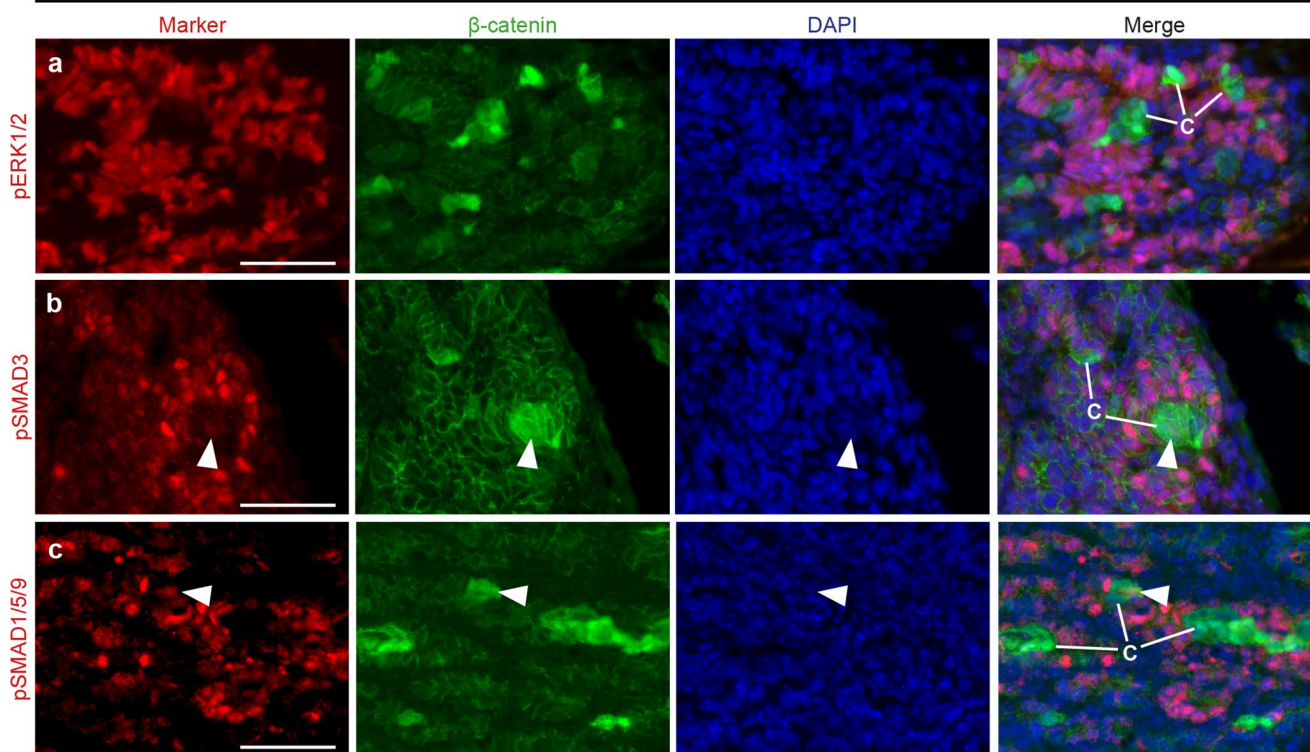

Fig. 5 Identification of the activation of the MAPK/ERK, TGF β and BMP signalling pathways in the ACP embryonic mouse model. Double immunofluorescent staining on histological sections of neoplastic pituitaries of the ACP embryonic mouse model at postnatal day 1 (P1). Note the widespread expression of pERK1/2 in cells around

the β -catenin-accumulating cell clusters, which show no expression of this marker. pSMAD3 and pSMAD1/5/9 staining is also predominant in cells surrounding the clusters, but occasionally weak staining is observed in some cluster cells (arrowheads). Scale bars 50 μ m

Table 6 (Online Resource 8)]. Inflammasomes are innate danger-associated pattern recognition protein complexes that activate and up-regulate IL1 family members, particularly IL1 β and IL18. This subsequently drives a pro-inflammatory response through secondary expression of pro-inflammatory cytokines including IL6, IL8, TNF and chemokines (e.g. CCL2) [5, 22, 37]. Several genes encoding core inflammasome components were all significantly expressed at higher levels in ACP tumours compared with control tissues, including *NLRP1* (6.4-fold), *NLRP3* (4.8-fold), *NLRC4* (4.8-fold), *CASP1* (5-fold) and *PYCARD* (4-fold) [Suppl. Table 2a (Online Resource 4)]. Moreover, GSEA highlighted a significant enrichment of the IL1 β response signature in ACP tumours using three independent datasets of genes up-regulated upon IL1 β treatment (NES = 1.79, 2.25, 2.66, respectively; FDRs < 0.001) (Fig. 9a). Complementing the mRNA expression data, protein levels of the downstream cytokines IL6, IL8 and TNF correlated with the protein levels of IL1 β in ACP cystic fluid, supporting a role of IL1 β in activating the inflammasomes (IL6, $r = 0.91$, $p = 0.0002$; IL8, $r = 0.95$, $p = 2.4 \times 10^{-5}$; TNF α , $r = 0.96$, $p = 1.41 \times 10^{-5}$) (Fig. 9c).

Having shown an expression profile, at both the mRNA and protein levels, supportive of the activation of inflammasomes in human ACP, we sought to explore the similarities of this molecular signature with that caused by other inflammasome activators. Cholesterol and other crystals (e.g. uric acid crystals) are established activators of inflammasomes, which mediate inflammation and are implicated in the pathogenesis of atherosclerosis and arthropathies (e.g. gout) [22, 33]. The ACP inflammatory cytokine profile was similar to that seen in gout, specifically regarding the high levels of IL1 β , IL6 and IL18 [12]. Interestingly, we observed strong expression of the inflammasome-induced chemokine CCL2 in association with cholesterol clefts (Fig. 8a), while GSEA revealed a significant enrichment of an atherosclerotic plaque gene signature in ACP tumours relative to control tissues (NES = 2.12, FDR < 0.001) (Fig. 9b). Together, these results suggest an activation of the inflammasomes in human ACP and identify cholesterol as a possible activator.

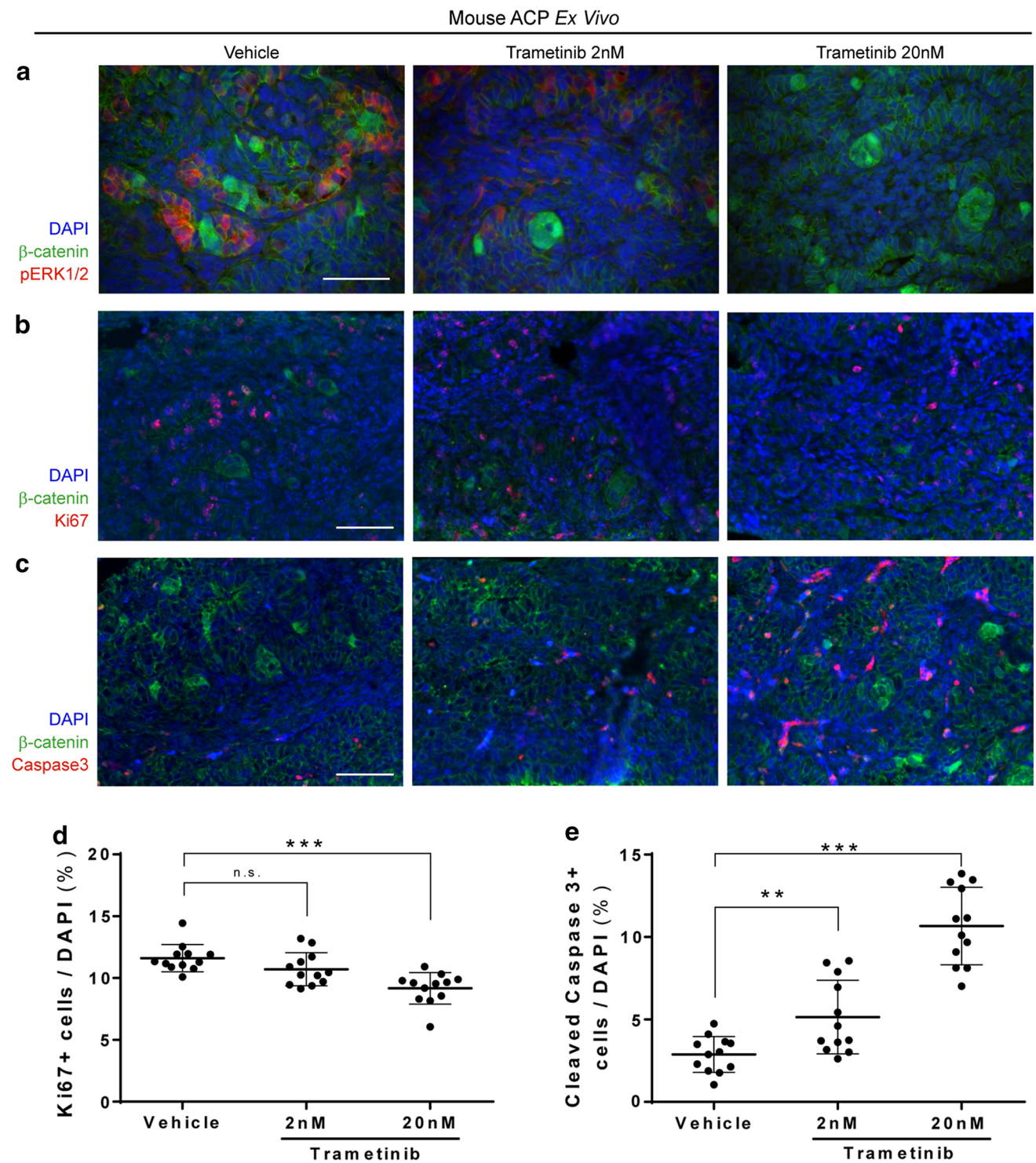

Fig. 6 Ex vivo inhibition of the MAPK/ERK pathway in mouse ACP results in decreased proliferation and increased apoptosis of tumour cells. Neoplastic pituitaries of the ACP embryonic mouse model were cultured in the presence of the MEK inhibitor trametinib (2 or 20 nM) or the vehicle control (DMSO) for 18 h. Following histological processing, sections were immunostained against β-catenin and pERK1/2 (readout of active MAPK/ERK pathway; **a**), Ki-67 (proliferation

marker; **b**) and cleaved caspase-3 (apoptosis marker; **c**). Quantitative analysis showing a significant dose-dependent reduction in Ki-67 proliferative index (**d**; 20 nM) and an increase in apoptosis (**e**; 2 and 20 nM) in trametinib-treated relative to vehicle-treated control. Kruskal–Wallis with Dunn’s post-test ** $p < 0.01$; *** $p < 0.001$. Mean of 4.1×10^3 nuclei for each point. Scale bars 50 μm

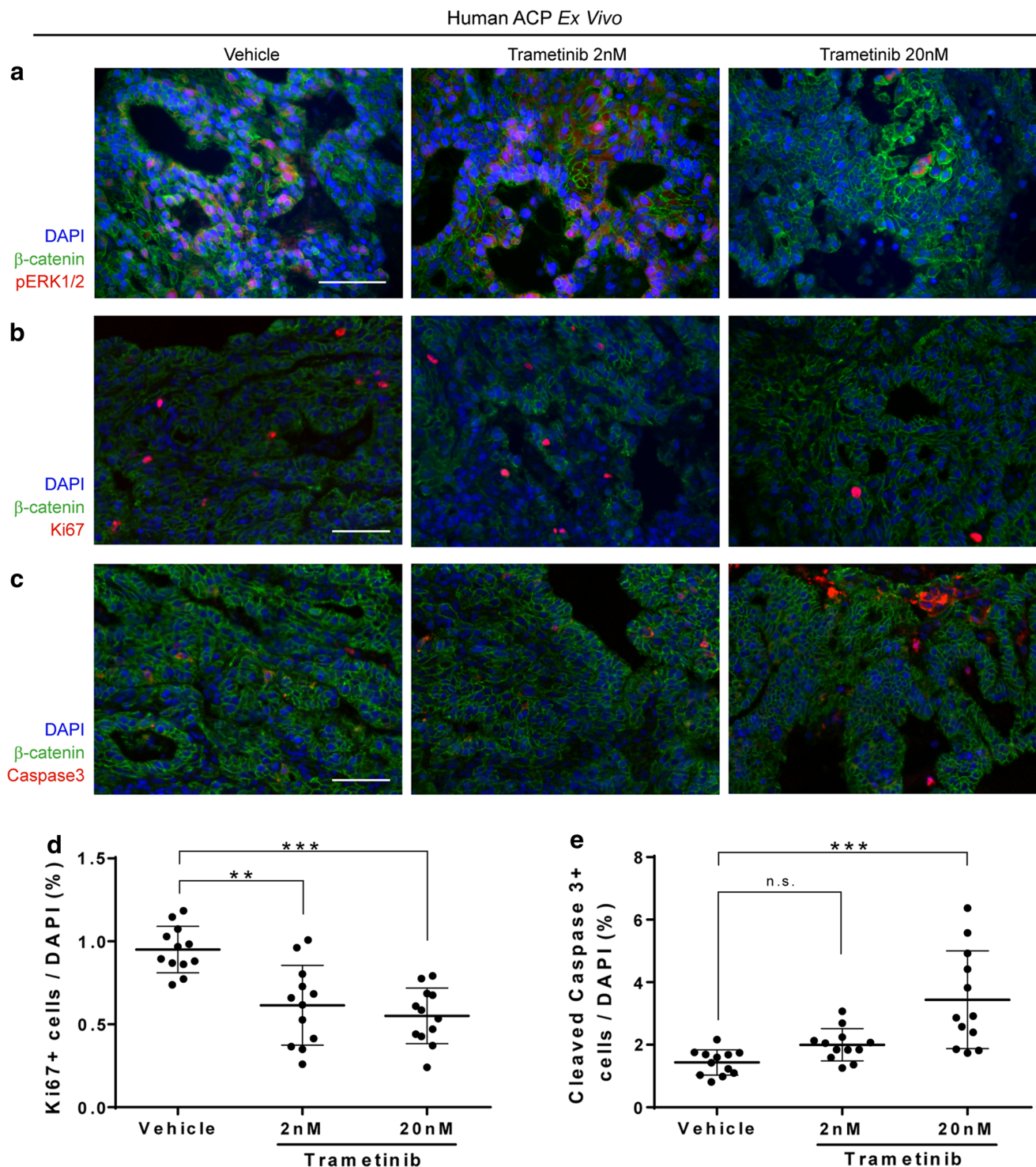

Fig. 7 Ex vivo inhibition of the MAPK/ERK pathway in human ACP results in decreased proliferation and increased apoptosis of tumour cells. Small pieces of three human ACP tumours were cultured in the presence of the MEK inhibitor trametinib (2 or 20 nM) or the vehicle control (DMSO) for 18 h. Following histological processing, sections were immunostained against β-catenin and pERK1/2 (readout of active MAPK/ERK pathway; **a**), Ki-67 (proliferation marker; **b**)

and cleaved caspase-3 (apoptosis marker; **c**). Quantitative analysis showing a significant dose-dependent reduction in Ki-67 proliferative index (**d**; 2 and 20 nM) and an increase in apoptosis (**e**; 20 nM) in trametinib-treated relative to vehicle-treated control. Kruskal–Wallis with Dunn’s post-test $**p < 0.01$; $***p < 0.001$. Mean of 1.6×10^4 nuclei for each point. Scale bars 50 μm

Fig. 8 Characterisation of the immune microenvironment in the solid component and cystic fluid of human ACP. **a** Immunohistochemistry showing infiltration of myeloid (CD68+ve) and lymphoid (CD3+ve) within human ACP tumour (T) and reactive glial tissue (G). CD68+ve and IBA1+ve immunostaining is observed in close association with the cholesterol clefts (arrows). Likewise, immunohistochemistry against the chemokine CCL2 is detected near the cholesterol clefts. **b** The expression of the cytokines *IL18*, *IL1B* and *IL10* correlate significantly with *CD14* expression, a marker preferentially expressed in monocytes/macrophages, in the 24 samples (ACP tumours and control tissues) profiled by RNA-Seq. **c** Multiplex ELISA quantification of cytokine protein expression within the solid tumour ($n=8$ tumours; left) and cystic fluid ($n=10$ samples; right). *IL8*, *IL18*, *IL6* and *IL1B* are the highest expressed cytokines in the solid tumour. In the cystic fluid, levels of *IL6* and *IL8* are the highest, but all the other cytokines are also detected. For solid tumour values were normalised against total protein and for cystic fluid samples against volume. The blue dots represent the value obtained of each cytokine for each sample and the red dots represent the median. Scale bars 100 μm



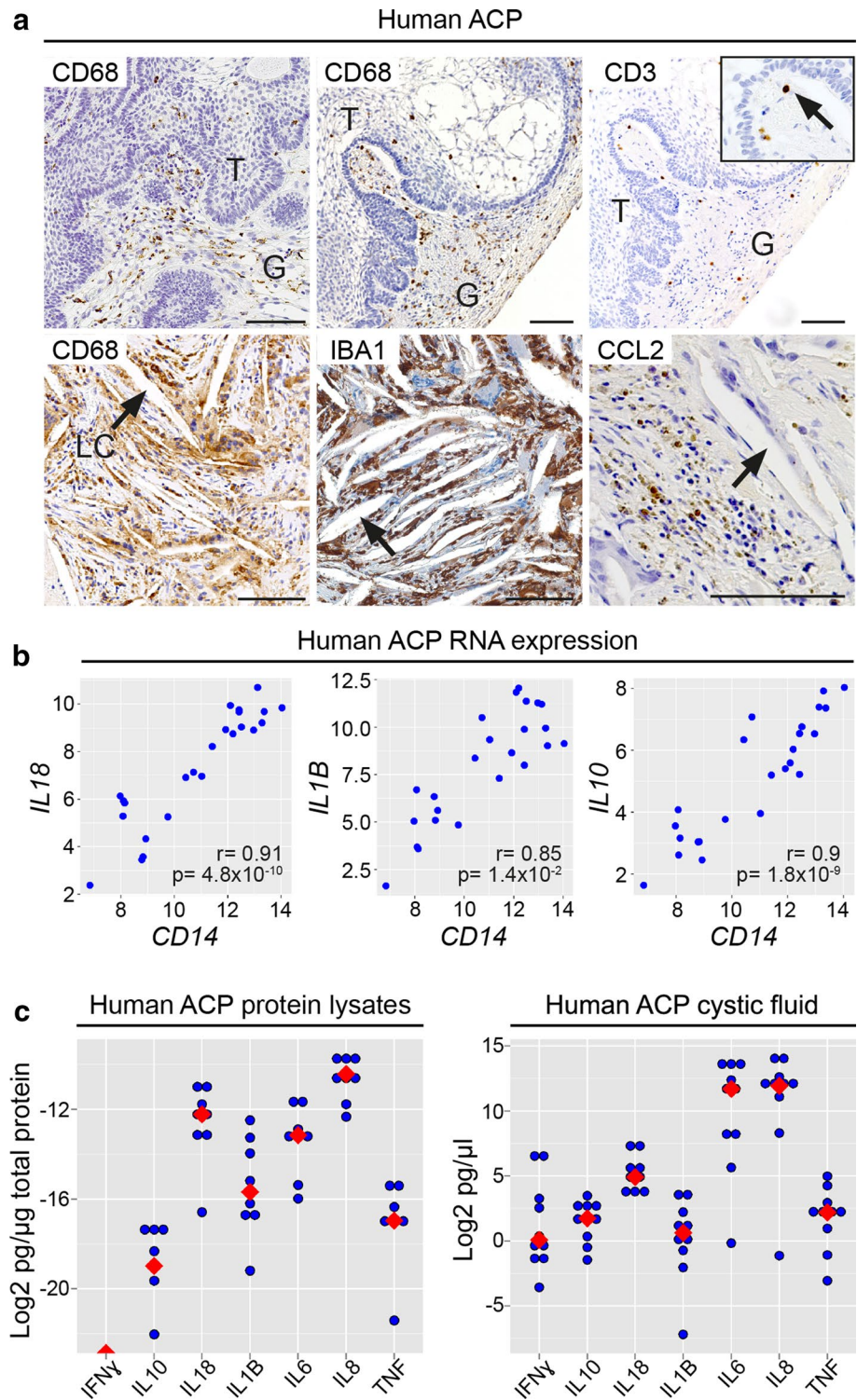

Discussion

In this study, we have revealed the molecular signatures of different compartments in human ACP, including the β -catenin-accumulating cell clusters, palisading epithelium, glial tissue and the immune microenvironment.

Through these analyses, we have identified and validated the expression of novel ACP genes, demonstrated the molecular similarities between human ACP and tooth development, revealed the MAPK/ERK pathway and inflammasome signalling as two novel targetable pathways and importantly, provided preliminary data supporting

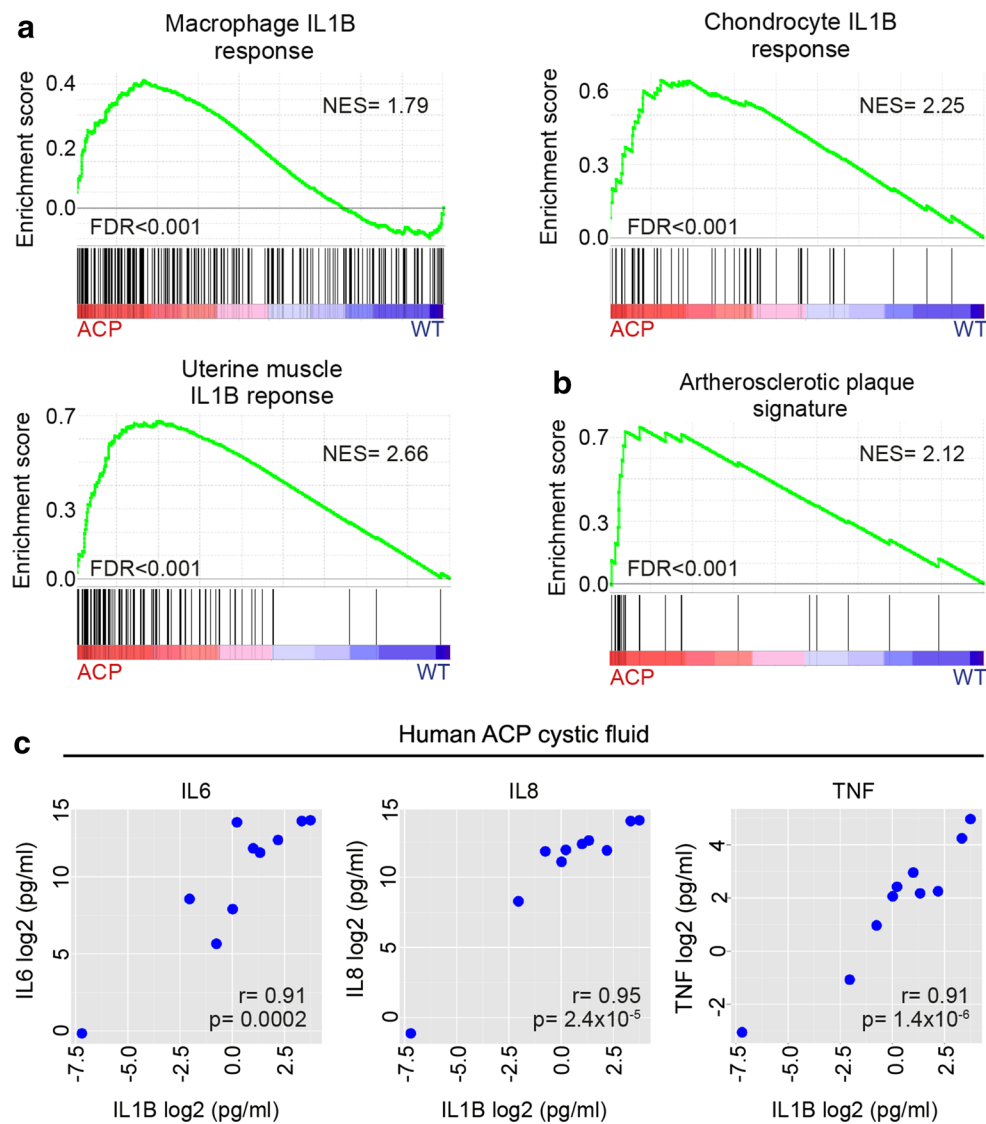

Fig. 9 Activation of the inflammasomes underlies the ACP inflammatory response. **a** Gene set enrichment plots showing that human ACP tumours are enriched for genes expressed by macrophages, chondrocytes and uterine muscle cells exposed to IL1B in culture conditions. **b** Gene set enrichment plots reveal a molecular signature of atherosclerotic plaques in human ACP. Results are based on data obtained

from RNA-Seq profiles from whole ACP tumours and control tissues (fetal pituitaries and NFPA). **c** The levels of IL6, IL8 and TNF α protein correlate with levels of IL1B in human ACP cystic fluid ($n=10$ cystic fluid samples; determined by ELISA). NES normalised enrichment score, FDR false discovery rate

the use of MEK inhibitors against human ACP. A schematic summary of the findings of this research is shown in Fig. 10.

We provide a rationale that explains the long-standing observation of the histological similarities of ACP tumours with tooth development and odontogenic tumours. We show that ACP β -catenin-accumulating clusters and the enamel knots of developing teeth are molecularly analogous structures, as are ACP palisading epithelium and dental inner enamel epithelium. These pairs share a molecular signature and activate similar genetic programmes. Through the use of mouse models of ACP, we show that

the expression of oncogenic β -catenin leading to the activation of the WNT pathway is sufficient to induce enamel epithelial/ameloblast-like gene expression and enamel knot-like cluster formation in Rathke's pouch derivatives. Importantly, when the same degradation-resistant form of *Ctnnb1* (*Ctnnb1*^{lox(ex3)}) is activated in the enamel epithelia under the control of the *Krt14* or *Sox2* promoters, the result is continuous tooth formation, with the presence of multiple enamel knots and with morphological similarities to ACP [27, 58]. Of note, fully formed teeth including dentin are occasionally seen in human ACP [6, 42, 49].

Analogous to the developing tooth, we highlight a complex system of paracrine signalling occurring between tissue compartments, centred on ACP clusters. We characterise the FGF, MAPK/ERK, TGF β , BMP and EDAR signalling pathways in ACP. The importance for many of these genes and pathways has been functionally explored in the developing tooth, where their manipulation alters the number of teeth and/or their morphogenesis [20, 28, 38, 55, 57]. As the consequences of gene inactivation have been more extensively studied in the tooth development field, it is plausible to speculate that this knowledge may inform on the genes/pathways that may be more relevant in the pathogenesis of human ACP.

Illustrating this concept, we show that ex vivo MEK inhibition with trametinib results in decreased proliferation increased apoptosis in both mouse and human ACP. Likewise, individuals with Costello syndrome, a condition that results from germline activating mutations in *HRAS* leading to the over-activation of the MAPK/ERK pathway, show defective enamel mineralisation with increased number, proliferation and irregular orientation of ameloblasts [18]. This phenotype can be rescued by MEK inhibition in murine models of Costello syndrome [18]. We show that MAPK/ERK pathway inhibition ex vivo using trametinib is associated with decreased proliferation and increased apoptosis in both mouse and human ACP, suggesting that

other pathways of importance during tooth development may also be relevant in the context of ACP pathogenesis. Future preclinical studies in both genetic and patient-derived xenograft mouse models of ACP will assess the effects of trametinib treatment in tumour development.

Finally, we highlight that inflammasome activation may underlie the inflammation observed in human ACP, and identify that cholesterol crystals may be a potential inflammasome activator (Fig. 10). This finding could have important therapeutic consequences. Prevention of inflammasome activation by the use of IL1R inhibitors (e.g. anakinra) has been remarkably effective in several autoinflammatory diseases, most notably in cryopyrin-associated periodic syndromes (CAPS), gout and atherosclerotic disease [15, 44, 47, 52]. Inhibitors such as anakinra are used in routine clinical practice, including in paediatrics, and are known to cross the blood brain barrier and improve neuroinflammation in patients with severe CAPS [15, 44]. The ability to measure downstream cytokines e.g. IL6 and IL8 within cystic fluid offers an opportunity to develop biomarkers of therapy response to anakinra and other similar drugs. In summary, we reveal a detailed molecular rationale underpinning the resemblance of ACP to tooth development and odontogenic tumours, and additionally, we provide evidence from preclinical testing of the use

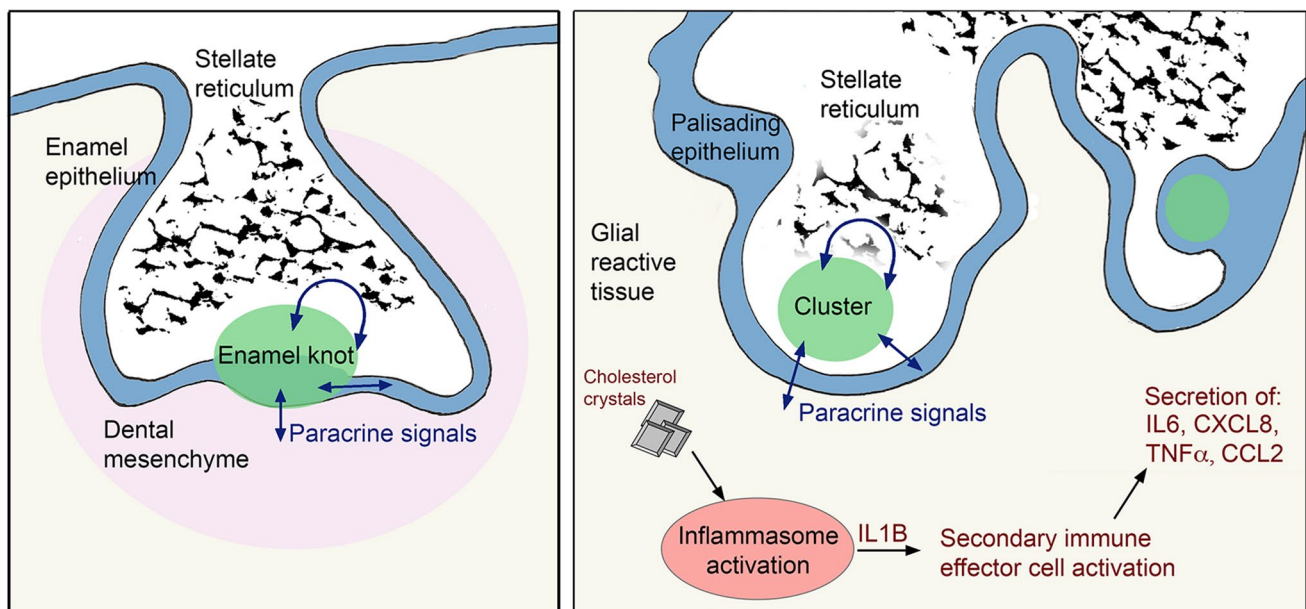

Fig. 10 Schematic summary of the findings. Molecular and histological relationships between ACP pathogenesis and tooth development. The enamel knot and the β -catenin-accumulating clusters, which both have similar expression profiles and comparable histology, act as signalling hubs through the secretion of a several growth factors acting in an autocrine and/or paracrine manner on the surrounding cells, i.e. the enamel epithelium/dental mesenchyme in the forming tooth or

the palisading epithelium, stellate reticulum and glial reactive tissue in ACP. Reciprocal signalling from surrounding tissues to the enamel knot and clusters is indicated by double-headed arrows. In the glial reactive tissue, cholesterol crystals activate the inflammasomes resulting in the secretion of IL1 β , which in turn acts on the local immune effector cells to drive an inflammatory response

of novel targeted therapies in ACP, opening the door for biologically driven studies in human patients.

Acknowledgements We thank Martyn Cobourne for fruitful discussions on tooth development. We are grateful to Gita Mistry (CCLG Tissue Bank manager) for help identify ACP samples. We are grateful to Dr. Dale Moulding for invaluable help in microscopy. We would like to thank the patients, their families and clinicians who have donated tissues to research. We thank the Childhood Cancer and Leukaemia Group (CCLG) Tissue Bank for access to samples, and contributing CCLG Centres, including members of the ECMC Paediatric network. The CCLG Tissue Bank is funded by Cancer Research UK and CCLG. The human embryonic and fetal material was provided by the Joint MRC/Wellcome Trust (Grant # 099175/Z/12/Z) Human Developmental Biology Resource (<http://www.hdbp.org>). Tissue samples were also obtained from Plymouth Hospitals NHS Trust as part of the UK Brain Archive Information Network (BRAIN UK), which is funded by the Medical Research Council and *brainstrust*.

Funding J.R.A. is a Cancer Research UK Clinical Research Training Fellow. Funding for this research was provided by Cancer Research UK, the Children's Cancer and Leukaemia Group, Children with Cancer UK (15/190), MRC (MR/M125/1), the Brain Tumour Charity (SIGNAL and EVEREST), Great Ormond Street Hospital Children's Charity and the National Institute of Health Research Biomedical Research Centre at Great Ormond Street Hospital for Children NHS Foundation Trust and University College London. S.H. is supported by a Wellcome Trust PhD Fellowship. J.R.A. is supported by a Cancer Research UK Clinical Research Training Fellowship. J.P.M.-B. is a Great Ormond Street Hospital for Children's Charity Principal Investigator.

Compliance with ethical standards

Conflict of interest P.B. has received institutional grants from SOBI, Roche and Novartis; consultancy fees from Roche; and lecturing fees from SOBI and Novartis. The other authors declare that they have no conflict of interest.

Open Access This article is distributed under the terms of the Creative Commons Attribution 4.0 International License (<http://creativecommons.org/licenses/by/4.0/>), which permits unrestricted use, distribution, and reproduction in any medium, provided you give appropriate credit to the original author(s) and the source, provide a link to the Creative Commons license, and indicate if changes were made.


References

- Andoniadou CL, Gaston-Massuet C, Reddy R, Schneider RP, Blasco MA, Le Tissier P, Jacques TS, Pevny LH, Dattani MT, Martinez-Barbera JP (2012) Identification of novel pathways involved in the pathogenesis of human adamantinomatous craniopharyngioma. *Acta Neuropathol* 124:259–271. <https://doi.org/10.1007/s00401-012-0957-9>
- Andoniadou CL, Matsushima D, Mousavy Gharavy SN, Signore M, Mackintosh AI, Schaeffer M, Gaston-Massuet C, Mollard P, Jacques TS, Le Tissier P et al (2013) Sox2(+) stem/progenitor cells in the adult mouse pituitary support organ homeostasis and have tumor-inducing potential. *Cell Stem Cell* 13:433–445. <https://doi.org/10.1016/j.stem.2013.07.004>
- Apps JR, Hutchinson JC, Arthurs OJ, Virasami A, Joshi A, Zeller-Plumhoff B, Moulding D, Jacques TS, Sebire NJ, Martinez-Barbera JP (2016) Imaging invasion: micro-CT imaging of adamantinomatous craniopharyngioma highlights cell type specific spatial relationships of tissue invasion. *Acta Neuropathol Commun* 4:57. <https://doi.org/10.1186/s40478-016-0321-8>
- Apps JR, Martinez-Barbera JP (2017) Genetically engineered mouse models of craniopharyngioma: an opportunity for therapy development and understanding of tumor biology. *Brain Pathol* 27:364–369. <https://doi.org/10.1111/bpa.12501>
- Apte RN, Voronov E (2008) Is interleukin-1 a good or bad 'guy' in tumor immunobiology and immunotherapy? *Immunol Rev* 222:222–241. <https://doi.org/10.1111/j.1600-065X.2008.00615.x>
- Beatty NB, Ahn E (2014) Images in clinical medicine. Adamantinomatous craniopharyngioma containing teeth. *N Engl J Med* 370:860. <https://doi.org/10.1056/NEJMicm1308260>
- Bernstein ML, Buchino JJ (1983) The histologic similarity between craniopharyngioma and odontogenic lesions: a reappraisal. *Oral Surg Oral Med Oral Pathol* 56:502–511
- Brastianos PK, Taylor-Weiner A, Manley PE, Jones RT, Dias-Santagata D, Thorner AR, Lawrence MS, Rodriguez FJ, Bernardo LA, Schubert L et al (2014) Exome sequencing identifies BRAF mutations in papillary craniopharyngiomas. *Nat Genet* 46:161–165. <https://doi.org/10.1038/ng.2868>
- Burghaus S, Holsken A, Buchfelder M, Fahlbusch R, Riederer BM, Hans V, Blumcke I, Buslei R (2010) A tumor-specific cellular environment at the brain invasion border of adamantinomatous craniopharyngiomas. *Virchows Arch* 456:287–300. <https://doi.org/10.1007/s00428-009-0873-0>
- Buslei R, Holsken A, Hofmann B, Kreutzer J, Siebzehnrubl F, Hans V, Oppel F, Buchfelder M, Fahlbusch R, Blumcke I (2007) Nuclear beta-catenin accumulation associates with epithelial morphogenesis in craniopharyngiomas. *Acta Neuropathol* 113:585–590. <https://doi.org/10.1007/s00401-006-0184-3>
- Cao J, Lin JP, Yang LX, Chen K, Huang ZS (2010) Expression of aberrant beta-catenin and impaired p63 in craniopharyngiomas. *Br J Neurosurg* 24:249–256. <https://doi.org/10.3109/02688690903576237>
- Cavalcanti NG, Marques CD, Lins ELTU, Pereira MC, Rego MJ, Duarte AL, Pitta Ida R, Pitta MG (2016) Cytokine profile in gout: inflammation driven by IL-6 and IL-18? *Immunol Invest* 45:383–395. <https://doi.org/10.3109/08820139.2016.1153651>
- Donson A, Apps JR, Greisinger AM, Amani V, Witt DA, Anderson RC, Niazi TN, Grant G, Souweidane M, Johnson JM et al (2017) Molecular analyses reveal inflammatory mediators in the solid component and cyst fluid of human adamantinomatous craniopharyngioma. *J Neuropathol Exp Neurol*. <https://doi.org/10.1093/jnen/nlx061>
- Gaston-Massuet C, Andoniadou CL, Signore M, Jayakody SA, Charolidi N, Kyeyune R, Vernay B, Jacques TS, Taketo MM, Le Tissier P et al (2011) Increased wntless (Wnt) signaling in pituitary progenitor/stem cells gives rise to pituitary tumors in mice and humans. *Proc Natl Acad Sci USA* 108:11482–11487. <https://doi.org/10.1073/pnas.1101553108>
- Goldbach-Mansky R (2011) Current status of understanding the pathogenesis and management of patients with NOMID/CINCA. *Curr Rheumatol Rep* 13:123–131. <https://doi.org/10.1007/s11926-011-0165-y>
- Gomes DC, Jamra SA, Leal LF, Colli LM, Campanini ML, Oliveira RS, Martinelli CE Jr, Elias PC, Moreira AC, Machado HR et al (2015) Sonic Hedgehog pathway is upregulated in adamantinomatous craniopharyngiomas. *Eur J Endocrinol* 172:603–608. <https://doi.org/10.1530/eje-14-0934>
- Gonzalez-Meljem JM, Haston S, Carreno G, Apps JR, Pozzi S, Stache C, Kaushal G, Virasami A, Panousopoulos L, Mousavy-Gharavy NS et al (2017) Stem cell senescence drives age-attenuated induction of pituitary tumours in mouse models of paediatric craniopharyngioma. *Nat Commun* 8:1819. <https://doi.org/10.1038/s41467-017-01992-5>

18. Goodwin AF, Tidyman WE, Jheon AH, Sharir A, Zheng X, Charles C, Fagin JA, McMahon M, Diekwisch TG, Ganss B et al (2014) Abnormal Ras signaling in Costello syndrome (CS) negatively regulates enamel formation. *Hum Mol Genet* 23:682–692. <https://doi.org/10.1093/hmg/ddt455>
19. Gorlin RJ, Chaudhry AP (1959) The ameloblastoma and the craniopharyngioma; their similarities and differences. *Oral Surg Oral Med Oral Pathol* 12:199–205
20. Gritli-Linde A, Bei M, Maas R, Zhang XM, Linde A, McMahon AP (2002) Shh signaling within the dental epithelium is necessary for cell proliferation, growth and polarization. *Development* 129:5323–5337
21. Gump JM, Donson AM, Birks DK, Amani VM, Rao KK, Griesinger AM, Kleinschmidt-DeMasters BK, Johnston JM, Anderson RC, Rosenfeld A et al (2015) Identification of targets for rational pharmacological therapy in childhood craniopharyngioma. *Acta Neuropathol Commun* 3:30. <https://doi.org/10.1186/s40478-015-0211-5>
22. Guo H, Callaway JB, Ting JP (2015) Inflammasomes: mechanism of action, role in disease, and therapeutics. *Nat Med* 21:677–687. <https://doi.org/10.1038/nm.3893>
23. Hassanein AM, Glanz SM, Kessler HP, Eskin TA, Liu C (2003) beta-Catenin is expressed aberrantly in tumors expressing shadow cells. Pilomatricoma, craniopharyngioma, and calcifying odontogenic cyst. *Am J Clin Pathol* 120:732–736. <https://doi.org/10.1309/EALE-G7LD-6W71-67PX>
24. Holsken A, Gebhardt M, Buchfelder M, Fahlbusch R, Blumcke I, Buslei R (2011) EGFR signaling regulates tumor cell migration in craniopharyngiomas. *Clin Cancer Res* 17:4367–4377. <https://doi.org/10.1158/1078-0432.ccr-10-2811>
25. Holsken A, Kreutzer J, Hofmann BM, Hans V, Oppel F, Buchfelder M, Fahlbusch R, Blumcke I, Buslei R (2009) Target gene activation of the Wnt signaling pathway in nuclear beta-catenin accumulating cells of adamantinomatous craniopharyngiomas. *Brain Pathol* 19:357–364. <https://doi.org/10.1111/j.1750-3639.2008.00180.x>
26. Holsken A, Sill M, Merkle J, Schweizer L, Buchfelder M, Flitsch J, Fahlbusch R, Metzler M, Kool M, Pfister SM et al (2016) Adamantinomatous and papillary craniopharyngiomas are characterized by distinct epigenomic as well as mutational and transcriptomic profiles. *Acta Neuropathol Commun* 4:20. <https://doi.org/10.1186/s40478-016-0287-6>
27. Jarvinen E, Salazar-Ciudad I, Birchmeier W, Taketo MM, Jernvall J, Thesleff I (2006) Continuous tooth generation in mouse is induced by activated epithelial Wnt/beta-catenin signaling. *Proc Natl Acad Sci USA* 103:18627–18632. <https://doi.org/10.1073/pnas.0607289103>
28. Jussila M, Thesleff I (2012) Signaling networks regulating tooth organogenesis and regeneration, and the specification of dental mesenchymal and epithelial cell lineages. *Cold Spring Harb Perspect Biol* 4:a008425. <https://doi.org/10.1101/cshperspect.a008425>
29. Kalnins V (1971) Calcification and amelogenesis in craniopharyngiomas. *Oral Surg Oral Med Oral Pathol* 31:366–379
30. Kaski M, Nieminen P, Sahlberg C, Aberg T, Thesleff I (1996–2007) Developmental biology programme of the University of Helsinki. Gene expression in tooth. <http://bite-it.helsinki.fi>
31. Kato K, Nakatani Y, Kanno H, Inayama Y, Ijiri R, Nagahara N, Miyake T, Tanaka M, Ito Y, Aida N et al (2004) Possible linkage between specific histological structures and aberrant reactivation of the Wnt pathway in adamantinomatous craniopharyngioma. *J Pathol* 203:814–821. <https://doi.org/10.1002/path.1562>
32. Kikuchi K, Ito S, Inoue H, Gonzalez-Alva P, Miyazaki Y, Sakashita H, Yoshino A, Katayama Y, Terui T, Ide F et al (2012) Immunohistochemical expression of podoplanin in so-called hard alpha-keratin-expressing tumors, including calcifying cystic odontogenic tumor, craniopharyngioma, and pilomatricoma. *J Oral Sci* 54:165–175
33. Kingsbury SR, Conaghan PG, McDermott MF (2011) The role of the NLRP3 inflammasome in gout. *J Inflamm Res* 4:39–49. <https://doi.org/10.2147/JIR.S11330>
34. Kinsler VA, O'Hare P, Jacques T, Hargrave D, Slater O (2017) MEK inhibition appears to improve symptom control in primary NRAS-driven CNS melanoma in children. *Br J Cancer* 116:990–993. <https://doi.org/10.1038/bjc.2017.49>
35. Larkin SJ, Ansorge O (2013) Pathology and pathogenesis of craniopharyngiomas. *Pituitary* 16:9–17. <https://doi.org/10.1007/s11102-012-0418-4>
36. Lee JJ, Perera RM, Wang H, Wu DC, Liu XS, Han S, Fitamant J, Jones PD, Ghanta KS, Kawano S et al (2014) Stromal response to Hedgehog signaling restrains pancreatic cancer progression. *Proc Natl Acad Sci USA* 111:E3091–E3100. <https://doi.org/10.1073/pnas.1411679111>
37. Lewis AM, Varghese S, Xu H, Alexander HR (2006) Interleukin-1 and cancer progression: the emerging role of interleukin-1 receptor antagonist as a novel therapeutic agent in cancer treatment. *J Transl Med* 4:48. <https://doi.org/10.1186/1479-5876-4-48>
38. Liu F, Dangaria S, Andl T, Zhang Y, Wright AC, Damek-Poprawa M, Piccolo S, Nagy A, Taketo MM, Diekwisch TG et al (2010) beta-Catenin initiates tooth neogenesis in adult rodent incisors. *J Dent Res* 89:909–914. <https://doi.org/10.1177/0022034510370090>
39. Louis DN, Ohgaki H, Wiestler OD, Cavenee WK (2016) World Health Organisation histological classification of tumours of the central nervous system. International Agency for Research on Cancer, Lyon
40. Martinez-Barbera JP (2015) Molecular and cellular pathogenesis of adamantinomatous craniopharyngioma. *Neuropathol Appl Neurobiol*. <https://doi.org/10.1111/nan.12226>
41. Martinez-Barbera JP, Buslei R (2015) Adamantinomatous craniopharyngioma: pathology, molecular genetics and mouse models. *J Pediatr Endocrinol Metab* 28:7–17. <https://doi.org/10.1515/jpem-2014-0442>
42. Muller C, Adroos N, Lockhat Z, Slavik T, Kruger H (2011) Tooth craniopharyngioma: a literature review and case report of craniopharyngioma with extensive odontogenic differentiation and tooth formation. *Childs Nerv Syst* 27:323–326. <https://doi.org/10.1007/s00381-010-1296-6>
43. Muller HL, Merchant TE, Puget S, Martinez-Barbera JP (2017) New outlook on the diagnosis, treatment and follow-up of childhood-onset craniopharyngioma. *Nat Rev Endocrinol*. <https://doi.org/10.1038/nrendo.2016.217>
44. Neven B, Marvillet I, Terrada C, Ferster A, Boddaert N, Couloignier V, Pinto G, Pagnier A, Bodemer C, Bodaghi B et al (2010) Long-term efficacy of the interleukin-1 receptor antagonist anakinra in ten patients with neonatal-onset multisystem inflammatory disease/chronic infantile neurologic, cutaneous, articular syndrome. *Arthritis Rheum* 62:258–267. <https://doi.org/10.1002/art.25057>
45. Paulus W, Stockel C, Krauss J, Sorensen N, Roggendorf W (1997) Odontogenic classification of craniopharyngiomas: a clinicopathological study of 54 cases. *Histopathology* 30:172–176
46. Rhim AD, Oberstein PE, Thomas DH, Mirek ET, Palermo CF, Sastra SA, Dekleva EN, Saunders T, Becerra CP, Tattersall IW et al (2014) Stromal elements act to restrain, rather than support, pancreatic ductal adenocarcinoma. *Cancer Cell* 25:735–747. <https://doi.org/10.1016/j.ccr.2014.04.021>
47. Ridker PM, Everett BM, Thuren T, MacFadyen JG, Chang WH, Ballantyne C, Fonseca F, Nicolau J, Koenig W, Anker SD et al (2017) Antiinflammatory therapy with canakinumab for atherosclerotic disease. *N Engl J Med* 377:1119–1131. <https://doi.org/10.1056/NEJMoa1707914>

48. Robert C, Flaherty KT, Hersey P, Nathan PD, Garbe C, Milhem MM, Deminor LV, Hassel JC, Rutkowski P, Mohr P et al (2012) METRIC phase III study: efficacy of trametinib (T), a potent and selective MEK inhibitor (MEKi), in progression-free survival (PFS) and overall survival (OS), compared with chemotherapy (C) in patients (pts) with BRAFV600E/K mutant advanced or metastatic melanoma (MM). *J Clin Oncol* 30:LBA8509–LBA8509
49. Seemayer TA, Blundell JS, Wiglesworth FW (1972) Pituitary craniopharyngioma with tooth formation. *Cancer* 29:423–430
50. Sekine S, Sato S, Takata T, Fukuda Y, Ishida T, Kishino M, Shibata T, Kanai Y, Hirohashi S (2003) Beta-catenin mutations are frequent in calcifying odontogenic cysts, but rare in ameloblastomas. *Am J Pathol* 163:1707–1712
51. Sekine S, Takata T, Shibata T, Mori M, Morishita Y, Noguchi M, Uchida T, Kanai Y, Hirohashi S (2004) Expression of enamel proteins and LEF1 in adamantinomatous craniopharyngioma: evidence for its odontogenic epithelial differentiation. *Histopathology* 45:573–579. <https://doi.org/10.1111/j.1365-2559.2004.02029.x>
52. So A, De Smedt T, Revaz S, Tschopp J (2007) A pilot study of IL-1 inhibition by anakinra in acute gout. *Arthritis Res Ther* 9:R28. <https://doi.org/10.1186/ar2143>
53. Stache C, Holsken A, Schlaffer SM, Hess A, Metzler M, Frey B, Fahlbusch R, Flitsch J, Buchfelder M, Buslei R (2015) Insights into the infiltrative behavior of adamantinomatous craniopharyngioma in a new xenotransplant mouse model. *Brain Pathol* 25:1–10. <https://doi.org/10.1111/bpa.12148>
54. Tena-Suck ML, Salinas-Lara C, Arce-Arellano RI, Rembao-Bojorquez D, Morales-Espinosa D, Sotelo J, Arrieta O (2006) Clinico-pathological and immunohistochemical characteristics associated to recurrence/regrowth of craniopharyngiomas. *Clin Neurol Neurosurg* 108:661–669. <https://doi.org/10.1016/j.clineuro.2006.01.007>
55. Tucker A, Sharpe P (2004) The cutting-edge of mammalian development; how the embryo makes teeth. *Nat Rev Genet* 5:499–508. <https://doi.org/10.1038/nrg1380>
56. Tucker AS, Headon DJ, Schneider P, Ferguson BM, Overbeek P, Tschopp J, Sharpe PT (2000) Edar/Eda interactions regulate enamel knot formation in tooth morphogenesis. *Development* 127:4691–4700
57. Wang Y, Li L, Zheng Y, Yuan G, Yang G, He F, Chen Y (2012) BMP activity is required for tooth development from the lamina to bud stage. *J Dent Res* 91:690–695. <https://doi.org/10.1177/0022034512448660>
58. Xavier GM, Patist AL, Healy C, Pagrut A, Carreno G, Sharpe PT, Martinez-Barbera JP, Thavaraj S, Cobourne MT, Andoniadou CL (2015) Activated WNT signaling in postnatal SOX2-positive dental stem cells can drive odontoma formation. *Sci Rep* 5:14479. <https://doi.org/10.1038/srep14479>
59. Zhou J, Zhang C, Pan J, Chen L, Qi ST (2017) Interleukin-6 induces an epithelial-mesenchymal transition phenotype in human adamantinomatous craniopharyngioma cells and promotes tumor cell migration. *Mol Med Rep* 15:4123–4131. <https://doi.org/10.3892/mmr.2017.6538>

Affiliations

John R. Apps^{1,2} · Gabriela Carreno¹ · Jose Mario Gonzalez-Meljem^{1,3} · Scott Haston¹ · Romain Guiho¹ · Julie E. Cooper¹ · Saba Manshaei¹ · Nital Jani⁴ · Annett Hölsken⁵ · Benedetta Pettorini⁶ · Robert J. Beynon⁷ · Deborah M. Simpson⁷ · Helen C. Fraser¹ · Ying Hong⁸ · Shirleen Hallang⁹ · Thomas J. Stone^{1,2} · Alex Virasami² · Andrew M. Donson¹⁰ · David Jones¹¹ · Kristian Aquilina¹² · Helen Spoudeas¹³ · Abhijit R. Joshi¹⁴ · Richard Grundy¹⁵ · Lisa C. D. Storer¹⁵ · Márta Korbonits¹⁶ · David A. Hilton¹⁷ · Kyoko Tossell¹⁸ · Selvam Thavaraj¹⁹ · Mark A. Ungless¹⁸ · Jesus Gil¹⁸ · Rolf Buslei^{5,20} · Todd Hankinson¹⁰ · Darren Hargrave²¹ · Colin Goding²² · Cynthia L. Andoniadou^{23,24} · Paul Brogan^{8,25} · Thomas S. Jacques^{1,2} · Hywel J. Williams⁴ · Juan Pedro Martinez-Barbera¹ 

✉ John R. Apps
j.apps@ucl.ac.uk

✉ Juan Pedro Martinez-Barbera
j.martinez-barbera@ucl.ac.uk

¹ Developmental Biology and Cancer Programme, Birth Defects Research Centre, UCL Great Ormond Street Institute of Child Health, University College London, London, UK

² Histopathology Department, Great Ormond Street Hospital NHS Trust, London, UK

³ Basic Research Department, National Institute of Geriatrics, Mexico City, Mexico

⁴ Centre for Translational Omics-GOSgene, Genetics and Genomic Medicine Programme, UCL Institute of Child Health, University College London, London, UK

⁵ Department of Neuropathology, Friedrich-Alexander University Erlangen-Nürnberg (FAU), Erlangen, Germany

⁶ Alder Hey Children's Hospital NHS Foundation Trust, Liverpool, UK

⁷ Centre for Proteome Research, Institute of Integrative Biology, University of Liverpool, Liverpool, UK

⁸ Infection, Immunity and Inflammation Programme, UCL Great Ormond Street Institute of Child Health, University College London, London, UK

⁹ Centre for Craniofacial and Regenerative Biology, King's College London, London, UK

¹⁰ Department of Pediatrics, University of Colorado Anschutz Medical Campus, Aurora, CO, USA

¹¹ German Cancer Research Center (DKFZ), Heidelberg, Germany

¹² Neurosurgery Department, Great Ormond Street Hospital NHS Trust, London, UK

¹³ Endocrinology Department, Great Ormond Street Hospital NHS Trust, London, UK

¹⁴ Laboratory Medicine, Royal Victoria Infirmary, Newcastle, UK

¹⁵ Children's Brain Tumour Research Centre, University of Nottingham, Nottingham, UK

- ¹⁶ William Harvey Research Institute, Barts and the London School of Medicine and Dentistry, Queen Mary University, London, UK
- ¹⁷ Pathology Department, Plymouth Hospitals NHS Trust, Plymouth, UK
- ¹⁸ MRC London Institute of Medical Sciences, Imperial College London, London, UK
- ¹⁹ Head and Neck Pathology, Dental Institute, King's College London, London, UK
- ²⁰ Institute of Pathology, Klinikum Sozialstiftung Bamberg, Bamberg, Germany
- ²¹ Haematology and Oncology Department, Great Ormond Street Hospital NHS Trust, London, UK
- ²² Ludwig Institute for Cancer Research, Oxford University, Old Road Campus, Headington, Oxford, UK
- ²³ Centre for Craniofacial and Regenerative Biology, King's College London, Guy's Hospital, Floor 27 Tower Wing, London, UK
- ²⁴ Department of Internal Medicine III, Technische Universität Dresden, Fetscherstraße 74, 01307 Dresden, Germany
- ²⁵ Rheumatology Department, Great Ormond Street Hospital NHS Trust, London, UK