



King's Research Portal

DOI:

[10.1038/s41398-017-0003-8](https://doi.org/10.1038/s41398-017-0003-8)

Document Version

Publisher's PDF, also known as Version of record

[Link to publication record in King's Research Portal](#)

Citation for published version (APA):

Fusté, M., Pauls, A., Worker, A., Reinders, A. A. T. S., Simmons, A., Williams, S. C. R., Haro, J. M., Hazelgrove, K., Pawlby, S., Conroy, S., Vecchio, C., Seneviratne, G., Pariante, C. M., Mehta, M. A., & Dazzan, P. (2017). Brain structure in women at risk of postpartum psychosis: an MRI study. *Translational psychiatry*, 7(12), [1286]. <https://doi.org/10.1038/s41398-017-0003-8>

Citing this paper

Please note that where the full-text provided on King's Research Portal is the Author Accepted Manuscript or Post-Print version this may differ from the final Published version. If citing, it is advised that you check and use the publisher's definitive version for pagination, volume/issue, and date of publication details. And where the final published version is provided on the Research Portal, if citing you are again advised to check the publisher's website for any subsequent corrections.

General rights

Copyright and moral rights for the publications made accessible in the Research Portal are retained by the authors and/or other copyright owners and it is a condition of accessing publications that users recognize and abide by the legal requirements associated with these rights.

- Users may download and print one copy of any publication from the Research Portal for the purpose of private study or research.
- You may not further distribute the material or use it for any profit-making activity or commercial gain
- You may freely distribute the URL identifying the publication in the Research Portal

Take down policy

If you believe that this document breaches copyright please contact librarypure@kcl.ac.uk providing details, and we will remove access to the work immediately and investigate your claim.

ARTICLE

Open Access

Brain structure in women at risk of postpartum psychosis: an MRI study

Montserrat Fusté^{1,2}, Astrid Pauls¹, Amanda Worker³, Antje A. T. S. Reinders¹, Andrew Simmons^{3,4}, Steven C. R. Williams^{3,4}, Josep M. Haro², Kate Hazelgrove¹, Susan Pawlby⁵, Susan Conroy⁵, Costanza Vecchio⁵, Gertrude Seneviratne⁵, Carmine M. Pariante^{4,5}, Mitul A. Mehta³ and Paola Dazzan^{1,4}

Abstract

Postpartum psychosis (PP) is the most severe psychiatric disorder associated with childbirth. The risk of PP is very high in women with a history of bipolar affective disorder or schizoaffective disorder. However, the neurobiological basis of PP remains poorly understood and no study has evaluated brain structure in women at risk of, or with, PP. We performed a cross-sectional study of 256 women at risk of PP and 21 healthy controls (HC) in the same postpartum period. Among women at risk, 11 who developed a recent episode of PP (PPE) ($n = 2$ with lifetime bipolar disorder; $n = 9$ psychotic disorder not otherwise specified) and 15 at risk women who did not develop an episode of PP (NPPE) ($n = 10$ with lifetime bipolar disorder; $n = 1$ with schizoaffective disorder; $n = 1$ with a history of PP in first-degree family member; $n = 3$ with previous PP). We obtained T1-weighted MRI scans at 3T and examined regional gray matter volumes with voxel-based morphometry and cortical thickness and surface area with Freesurfer. Women with PPE showed smaller anterior cingulate gyrus, superior temporal gyrus and parahippocampal gyrus compared to NPPE women. These regions also showed decreased surface area. Moreover, the NPPE group showed a larger superior and inferior frontal gyrus volume than the HC. These results should be interpreted with caution, as there were between-group differences in terms of duration of illness and interval between delivery and MRI acquisition. Nevertheless, these are the first findings to suggest that MRI can provide information on brain morphology that characterize those women at risk of PP more likely to develop an episode after childbirth.

Introduction

Puerperal (or postpartum) psychosis (PP) typically occurs within the first 6 weeks after delivery. PP is the most severe psychiatric disorder associated with childbirth¹, and is highly predictable: the risk has been reported to range between 25 and 50% in women with schizoaffective disorder or bipolar affective disorder^{2–4} and up to 50–70% in women with a previous history of PP⁵ or both bipolar disorder and family history of PP.³

Most studies conducted to date in women at risk of, or with PP, have focused on clinical presentation, treatment

or genetic factors. In contrast, there have been no studies on brain structure in these women. This is surprising considering that structural magnetic resonance imaging (MRI) has been extensively used to study the brain in patients with affective and non-affective psychosis unrelated to the puerperium, and in individuals at risk of developing a psychotic disorder because of genetic or clinical factors.

Only one study has evaluated brain volumes in women with PP, using computerized tomography and reporting an enlargement of ventricular and superior cerebellar cistern volumes in women with PP compared to women with bipolar disorder or other psychotic illness and healthy women⁶. More recent studies have used MRI in individuals with, or at risk of, psychoses unrelated to the puerperium. Studies in patients with bipolar disorder have reported smaller volumes of the anterior cingulate cortex

Correspondence: Montserrat Fusté (Montserrat.fuste_boadella@kcl.ac.uk)

¹Department of Psychosis Studies, Institute of Psychiatry, Psychology & Neurosciences, King's College London, De Crespigny Park, London, UKSE5 8AF

²CIBERSAM, Centro de Investigación Biomédica en Red de Salud Mental, Madrid, Spain

Full list of author information is available at the end of the article

© The Author(s) 2017



Open Access This article is licensed under a Creative Commons Attribution 4.0 International License, which permits use, sharing, adaptation, distribution and reproduction in any medium or format, as long as you give appropriate credit to the original author(s) and the source, provide a link to the Creative Commons license, and indicate if changes were made. The images or other third party material in this article are included in the article's Creative Commons license, unless indicated otherwise in a credit line to the material. If material is not included in the article's Creative Commons license and your intended use is not permitted by statutory regulation or exceeds the permitted use, you will need to obtain permission directly from the copyright holder. To view a copy of this license, visit <http://creativecommons.org/licenses/by/4.0/>.

(ACC)^{7–9} and of paralimbic regions, areas implicated in emotional processing^{10–12}, in affected individuals. Moreover, when evaluating subtypes of bipolar affective disorder, patients with bipolar disorder I and bipolar disorder II displayed not only reductions in volume but also a decrease in cortical thickness and surface area in frontal brain regions relative to healthy controls (HC). Importantly, they differed in temporal and medial prefrontal regions, where only bipolar disorder I patients showed lower cortical volume and thickness, but not surface area abnormalities, suggesting diagnosis-related cortical difference¹³.

Studies in patients with schizophrenia and other non-affective psychoses have found more extensive gray matter reductions in frontal, limbic and neocortical structures, including hippocampus and superior temporal gyrus (STG) as well as larger ventricular volumes^{14–16}. Work from our group and others have shown that some of these alterations are already present in individuals without psychosis but at high risk of developing an episode. These include reductions in volume in the hippocampus, STG, insula and cingulate gyrus^{17, 18}. At risk individuals who convert to psychosis have also shown steeper rates of thinning in prefrontal cortex¹⁹. Furthermore, some of these changes seem specific to the subsequent type of psychosis, with those individuals who later develop an affective psychosis showing smaller subgenual cingulate volume, a region implicated in emotional processing and in generating affective symptoms^{20,21}, than those who develop schizophrenia^{22,23}. Interestingly, this region has also been found to be smaller in other at risk groups, such as first-degree relatives of patients with bipolar disorder²⁴. Likewise, a recent study evaluated cortical thickness (CTh) and cortical surface area (CSA) in the offspring of patients with schizophrenia and of patients with bipolar disorder²⁵. The authors found that the offspring of patients with schizophrenia had smaller global, parietal and occipital lobe surface area compared with the offspring of HC, and also of the occipital lobe compared with the offspring of patients with bipolar disorder. There were however no differences between the groups in cortical thickness.

Relevant to our study, PP remains debated as a diagnostic entity, possibly because of its polymorphic clinical symptoms, its various risk factors and the abrupt onset occurring when hormonal changes take place²⁶. Since its clinical presentation shares similarity with that of affective psychoses, and considering the risk is higher in those women with bipolar disorder, it could be hypothesized that brain structural abnormalities in women at risk of developing PP would overlap, at least in part, with those of individuals with a vulnerability for, or an established, affective psychosis.

Here, we used MRI for the first time to examine whether women who develop a PP episode (PPE) differ in brain cortical volume and morphology from women who are at risk of PP but do not develop PP episodes (NPPE), and from women without mental illness in the same postpartum period. We estimated voxel-based morphometry and surface-based cortical volumes. Cortical volumes are the product of CSA and CTh, which represent distinct aspects of cortical architecture and could follow different developmental trajectories²⁷. Using both approaches allows an evaluation of whether differences in cortical morphology, such as regionally increased or decreased thickness or area, are consistent with those observed with voxel-based morphometry, providing further insight into any observed morphological change.

We predicted that: (1) compared to healthy women, those at risk of developing PP would present an imaging profile similar to that observed in both affective psychosis and non-affective psychoses—primarily volume reductions in frontal and temporal regions; and (2) those at risk women who developed PP would present reductions of areas particularly involved in affective psychoses, such as ACC and hippocampus. In addition, we explored differences in CTh and CSA measures in those regions with cortical volume changes.

Methods and materials

Sample

Women at risk of PP were recruited from perinatal psychiatric services in London. Women were considered at risk if they had a diagnosis of bipolar disorder, schizoaffective disorder, had suffered a previous episode of PP or had a history of PP in a first-degree relative. Women were identified in pregnancy or within the first year postpartum and were scanned within 10 months from childbirth. Women gave written consent and the study was approved by the local Research Ethics Committee (10/H0807/14).

We recruited 26 women at risk: $n = 11$ had a recent episode of PP (PPE) and $n = 15$ had not developed an episode of PP in the postpartum period (NPPE). In the PPE group, $n = 2$ women had a DSM-IV diagnosis of bipolar disorder; $n = 5$ psychotic disorder not otherwise specified; $n = 4$ first PPE. In the NPPE group, $n = 10$ had bipolar disorder; $n = 1$ schizoaffective disorder; $n = 1$ first-degree family history of PP; and $n = 3$ PP in previous pregnancy but not in the most recent pregnancy. We also recruited $n = 21$ HC from local obstetric services, matched to the at risk group according to age, parity and ethnicity. Inclusion criteria for all women were: age 18–45 years, ability to communicate in English, no severe obstetric complications in most recent pregnancy; no MRI contraindications. Additional inclusion criteria for the HC were no personal history of bipolar disorder,

Table 1 Sociodemographic and clinical data

	HC (n = 21)	Women at risk (n = 26)		
		NPPE (n = 15)	PPE (n = 11)	Statistic (df, N)
Sociodemographic variables				
Age (mean years ± SD)	35.4 ± 4.4	32.8 ± 5.4	32.4 ± 3.5	F (2, 47) = 2.08; p = 0.136
Ethnicity (Caucasian %; n)	76% (16)	60% (9)	45.5% (5)	χ ² (2, 47) = 3.09; p = 0.211
Weeks after delivery (± SD)	14.4 ± 10	12.3 ± 6	24.8 ± 13	F (2, 47) = 4.2; p = 0.02
Parity (primiparity %; n)	67% (14)	47% (7)	70% (7)	χ ² (6, 46) = 4.94; p = 0.6
Right Handedness (%; n)	85% (17)	100% (12)	91% (10)	χ ² (2, 46) = 2.43; p = 0.29
Clinical characteristics				
Age of onset (mean years ± SD)	N/A	22 ± 6.4	27.8 ± 3.9	t = −2.68; p = 0.01
Time between MRI and onset illness (years)	N/A	10.9 ± 6.8	3.9 ± 5.2	t = 2.78; p = 0.01
Medication (yes %; n)	N/A	50% (5)	75% (9)	χ ² (2, 26) = 3.56; p = 0.16
Antipsychotic daily dose (mg chlorpromazine equivalents)	N/A	285.2 ± 231	359 ± 243	t = −0.55; p = 0.59
PANSS Total score	31 ± 2.0	37 ± 7.9	40 ± 6.6	K (2, 47) = 18.4; p < 0.001
YMRS Total score	0.5 ± 0.8	1.6 ± 2.4	2.1 ± 1.4	K (2, 47) = 10.5; p = 0.002
HDRS Total score	2.1 ± 3.0	7.3 ± 6.3	6.5 ± 4.6	K (2, 47) = 13.6; p = 0.004

Note: HDRS Hamilton Depression Rating Scale, MRI magnetic resonance imaging, PANSS Positive and Negative Syndrome Scale, YMRS Young Mania Rating Scale. Post-hoc analysis for weeks after delivery showed the differences were among the NPPE and PPE groups (p = 0.028). Post-hoc analyses for the total PANSS Score, YMRS and HDRS showed no differences between the NPPE and PPE groups (p = 0.287), (p = 1.000) and (p = 0.894), respectively

schizophrenia or schizoaffective disorder, no personal or family history of PP and no medication at the time of assessment. Sociodemographic and clinical data are shown in Table 1. Women in the PPE group had a later age of onset (27 ± 6.4 years vs 22 ± 6.4 ; p = 0.01), shorter duration of illness (3.9 ± 5.2 vs 10.9 ± 6.8 years; p = 0.01) and the MRI scan considering weeks after delivery was performed later (24.8 ± 13 vs 11 ± 4 weeks) than women in the NPPE group.

Clinical assessments

Current and Lifetime diagnoses were evaluated with the Structural Clinical Interview for the Diagnostic and Statistical Manual of Mental Disorders, Fourth Edition (SCID) (DSM-IV)^{25, 28}. Symptom severity was assessed with the Positive and Negative Syndrome Scale (PANSS)²⁹, the Young Mania Rating Scale (YMRS)³⁰ and the Hamilton Depression Rating Scale (HDRS)³¹. The dose of antipsychotic medications on the day of the scanning session was converted into chlorpromazine equivalents³².

Structural MRI

Women were scanned on a General Electric Signa HDx 3 Tesla scanner at the Centre for Neuroimaging Sciences, South London and Maudsley NHS Foundation Trust, with the body coil used for RF transmission and an eight-

channel head coil for RF reception. A high-resolution T1-weighted inversion recovery prepared SPGR scan was acquired (TR = 6.988 ms, TE = 2.812 ms, TI = 400 ms 196 coronal slices, voxel dimensions $1.09 \times 1.09 \times 1.1$ mm, matrix size 256×256).

Image analysis

Voxel-based morphometry

Imaging data were transferred and processed on a Microsoft Windows platform using MATLAB R2008b (The MathWorks Inc., Natick, MA, USA) and Statistical Parametric Mapping software (SPM8; The Wellcome Department of Imaging Neuroscience, London, UK; see www.fil.ion.ucl.ac.uk/spm). Following inspection for image artefacts,³³ T1-weighted images were aligned manually along the Anterior–Posterior Commissure followed by segmentation to extract the data into gray matter, white matter and cerebrospinal fluid compartments. A Diffeomorphic Anatomical Registration using Exponentiated Lie algebra (DARTEL) segmentation was implemented. Resulting gray matter images were smoothed with a 10mm isotropic Gaussian kernel in order to compensate for the inexact nature of spatial normalization and to maximize the chances that regional effects are expressed at a spatial scale where homologies in structural anatomy exist over subjects.

Table 2 Differences in gray matter volume of regions of interest between women with postpartum psychosis episode (PPE), women with No Postpartum Psychosis Episode (NPPE) and Healthy Controls (HC), after applying Small Volume Correction

Cortical region	MNI coordinates (x, y, z)	Size in voxels	Z-score	p-value
A priori MRI ROI analysis				
NPPE > PPE				
Anterior cingulate cortex	4, -1, 36	94	3.34	0.040 after FWE correction
Left parahippocampal gyrus	-21, -37, -12	105	3.61	0.017 after FWE correction
Left superior temporal gyrus	-57, -34, 15	293	3.56	0.017 after FWE correction
Postcentral gyrus	6, -39, 78	20	3.43	0.076 after FWE correction
Left superior frontal gyrus	-26, 29, 34	20	3.04	0.070 after FEW correction
Left inferior frontal gyrus	-44, 35, 13	163	3.43	0.061 after FEW correction
NPPE > HC				
Left superior frontal gyrus	-26, 29, 34	92	4.09	0.010 after FWE correction
Left inferior frontal gyrus	-45, 17, 19	124	4.03	0.007 after FWE correction

Note: One patient was excluded in NPPE group ($n = 14$) due to different acquisition parameters for the analysis

Cortical thickness and Cortical surface area

Surface-based analyses were performed using FreeSurfer version 5.1.0 (Massachusetts General Hospital, Harvard Medical School; <http://surfer.nmr.mgh.harvard.edu>). This includes removal of non-brain tissue³⁴, Talairach transformation, segmentation of subcortical structures³⁵, intensity normalization³⁶, tessellation of GM/WM boundary, automated topology correction³⁴ and surface deformation by following the intensity gradients to demarcate the GM/WM and GM/cerebrospinal fluid borders at the locations where the greatest shift intensity occurred³⁷. The cerebral cortex is then parcellated into units based on gyral and sulcal structure allowing local curvature and CSA measures to be computed.

Statistical analysis

We estimated between-group differences for continuous variables using one-way ANOVA or *t*-test as appropriate, and Mann–Whitney, Kruskal–Wallis or Chi-square tests for non-parametric data. Post-hoc analyses were carried out when the three-group comparison was statistically significant. Significance was set at a *p*-value <0.05; all *p*-values were two-tailed. Statistical analyses of demographic and clinical data were performed with the Statistical Package for the Social Sciences (SPSS version 21).

Brain-wide between-group comparisons were performed voxel-wise following the principles of the general linear model, with total GM Volume (TGMV) as nuisance covariate. We first performed a voxel-wise comparisons between PPE, NPPE and HC, using ANOVA, and a two sample *t*-test to directly compare the two experimental

subgroups, NPPE and PPE. In addition, we performed a series of region of interest analyses. More specifically, we created anatomical masks of anterior cingulate gyrus (ACC), each hippocampus and parahippocampal gyrus, bilateral STG, superior and inferior gyrus and postcentral gyrus, with the WFU PickAtlas toolbox using the AAL atlas³⁸. We subsequently applied Small Volume Correction procedures and age as a covariate. Significance level was set at $p < 0.05$ after family-wise error correction for multiple comparisons. We conducted CTh and CSA analyses using the Desikan atlas³⁹ to further explore the between-group differences identified by the voxel-based morphometry analysis. We ran a general linear model including age as covariate for each region, reporting CTh and CSA values separately.

Our analyses examined voxel-wise volumetric differences between PPE and NPPE women, and HC; and then explored volume differences in hippocampi and parahippocampal gyrus, anterior cingulate gyrus, STG, postcentral, superior and inferior frontal gyrus, as areas affected in individuals at risk of psychotic spectrum disorders. Finally, we assessed CTh and CSA of regions of interest that significantly differed between groups.

Results

Voxel-based morphometry analysis

Voxel-wise comparisons were initially restricted to our a priori regions of interest: ACC, postcentral gyrus, bilateral inferior and frontal gyrus, STG, hippocampus and parahippocampal gyrus.

Women with PPE, compared to NPPE women, had smaller volume of ACC, left parahippocampal gyrus, left



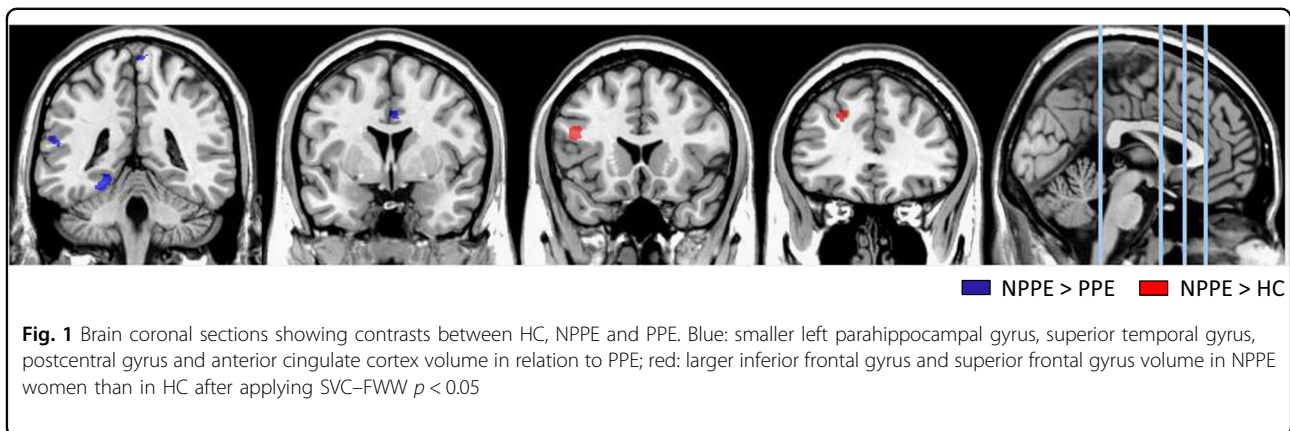

STG, and at a trend level postcentral gyrus (Table 2 and Fig. 1). There were no differences between women with PPE and HC in these regions.

In contrast, women with NPPE had larger left superior and inferior frontal gyrus than HC and, at trend level, also of PPE (Table 2 and Fig. 1). Differences between the NPPE and PPE groups remained even when we covaried for daily antipsychotic dose, PANSS, YMRS and HDRS symptom severity.

Whole brain voxel brain-wise comparison of gray matter volumes showed no differences between PPE, NPPE and HC after applying family-wise error correction for multiple comparisons.

Cortical thickness and surface area region of interest analysis

We subsequently investigated CTh and CSA in the regions that differed in volume between groups. Women with PPE showed smaller CSA than women with NPPE in left parahippocampal gyrus, ACC, postcentral gyrus and left STG. However, the post-hoc analysis in left STG and postcentral area did not show significant differences between the groups (Table 3 and Fig. 2). We did not find any significant difference in CTh for any of these areas. There were also no significant differences between NPPE and HC in either CTh or CSA of superior or inferior frontal gyrus.

Discussion

This is the first study examining brain structure in women at risk of developing PP. Our main finding is that women who developed a recent PP episode, compared with at risk women who did not develop a PP episode, have a reduction in volume of parahippocampal gyrus, ACC, postcentral gyrus and STG. These areas are implicated in the pathophysiology of psychosis, and these alterations may indicate a general vulnerability to developing these symptoms. Remarkably, our results revealed that differences in cortical volume in these regions might

be driven by surface area changes rather than changes in cortical thickness. In addition, we found that women at risk who do not develop PP episodes have larger volumes of superior and inferior frontal gyri when compared with HC, suggesting a different cortical phenotype across the three groups.

Our finding of a smaller parahippocampal gyrus in women with PPE is consistent with evidence from studies in individuals with other psychoses^{40–42}, and most interestingly in individuals at risk of psychosis^{43–45} who go on to develop psychosis (unrelated to the puerperium). This volumetric reduction may represent a predictive marker of illness progression. Our data also show that the STG is smaller in women with PPE compared to those at risk who do not suffer NPPE. This region contains several important structures, including the primary auditory cortex⁴⁶, an area relevant to language, that has been described to contribute to the development of hallucinations^{47, 48}. Our results show a smaller ACC in women with PPE compared to those with NPPE. This is consistent with findings from other groups with, or at risk of, affective psychosis^{7,16,18, 49}. Remarkably, the reduction we observed was centered in the dorsal part of the ACC, rather than in the subgenual area, as previously reported for affective disorders^{7,23,49,50}. Nevertheless, smaller volumes of dorsal and posterior ACC⁵¹ have been associated with psychotic disorders⁵² and poorer clinical outcome and social functioning in patients with bipolar disorder^{52, 53}.

Women at risk of PP who did not develop PPE showed larger superior frontal gyrus and inferior frontal gyrus than HC and of PPE albeit at a trend level. Abnormalities in frontal regions are consistent with evidence of morphological changes in these areas in psychosis. Still, frontal regions have more often been reported to be smaller^{23, 43}, rather than larger⁵³, in individuals at risk of psychosis and with established psychosis not related to the puerperium^{23,46, 54–56}. Although our findings confirm that these could be areas of vulnerability, the difference in

direction raises the issue as to whether these plastic changes occur specifically in the perinatal period, in relation to delivery, hydration, illness stage or medication usage. To this end, Kim et al.⁵⁷ recently studied healthy women in the early postpartum period and found larger gray matter volume in the prefrontal cortex, parietal lobe and midbrain areas, suggesting that the first months of motherhood are accompanied by significant changes in brain structure. It may be that those changes in women at risk of psychosis reflect a protective effect or a reduced vulnerability to PP episodes.

Longitudinal studies have shown that patients with affective psychosis, but not those with schizophrenia, show enlargement of frontal and temporal areas after the first psychotic episode⁵⁸. This, however, might reflect a medication-driven effect, not necessarily associated with a

specific clinical phenotype⁵⁹. Interestingly, our at risk NPPE group included a large number of women with bipolar disorder (67% vs 18%), but there were no differences in antipsychotic dose between the NPPE and PPE groups and only one participant was on lithium at the time of the MRI (Table 1). Nonetheless, it is worth noting that the NPPE group had been exposed to medication for longer than the PPE, possibly because of their longer duration of illness.

We also found smaller postcentral gyrus volume in women with PPE relative to NPPE although only at trend level. Indeed, parietal areas have been reported to be smaller in patients at the early stages of a psychotic illness⁶⁰ and also in individuals at risk who later develop psychosis^{14,16, 42}.

Finally, when we evaluated CTh and CSA in the regions that differed between groups, we found that between-group differences in ACC and parahippocampal gyrus were driven by reductions in CSA and not in CTh, in line with the stronger relationship previously reported between volume and CSA in healthy volunteers⁶¹. CTh growth and CSA expansion result from increases in dendritic arborization, axonal elongation, thickening, synaptogenesis and glial proliferation. These two measures are both highly heritable but not collinear^{62, 63}. While thickness growth is complete at 2 years of age, CSA expansion continues into adulthood, with the addition of minicolumns within the cortical surface^{64, 65}. Recent evidence shows reductions in frontal areas in cortical thickness, area and volume in patients with bipolar

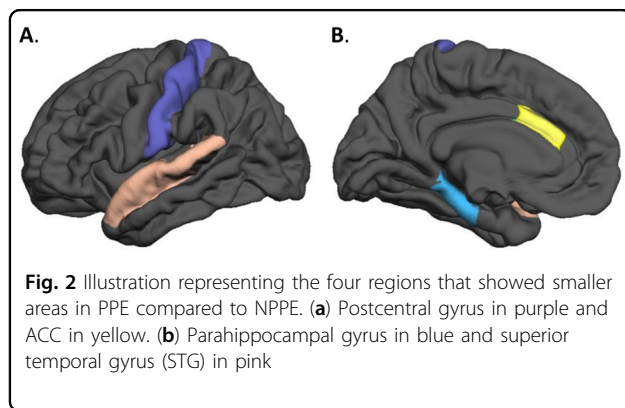

Fig. 2 Illustration representing the four regions that showed smaller areas in PPE compared to NPPE. **(a)** Postcentral gyrus in purple and ACC in yellow. **(b)** Parahippocampal gyrus in blue and superior temporal gyrus (STG) in pink

Table 3 Differences in cortical thickness (CTh) and cortical surface area (CSA)

CTh	HC	NPPE	PPE	Statistics (df, N)
Caudal anterior cingulate gyrus	2.6 ± 0.35	2.6 ± 0.22	2.7 ± 0.31	F(2, 46) = 0.29; <i>p</i> = 0.74
Left parahippocampal gyrus	3.2 ± 0.28	3.1 ± 0.25	3.3 ± 0.30	F(2, 46) = 1.17; <i>p</i> = 0.188
Left superior temporal gyrus	2.7 ± 0.18	2.9 ± 0.15	2.7 ± 0.11	F(2, 46) = 1.81; <i>p</i> = 0.175
Postcentral gyrus	2.2 ± 0.16	2.1 ± 0.15	2.2 ± 0.16	F(2, 46) = 1.12; <i>p</i> = 0.33
Left inferior frontal gyrus	2.2 ± 0.16	2.2 ± 0.13	2.2 ± 0.16	F(2, 46) = 0.56; <i>p</i> = 0.94
Left superior frontal gyrus	2.8 ± 0.17	2.9 ± 0.15	2.8 ± 0.11	F(2, 46) = 1.68; <i>p</i> = 0.19
CSA	HC	NPPE	PPE	Statistics (df, N)
Caudal anterior cingulate area	689.6 ± 155.5	693.7 ± 192.8	539.8 ± 90.2	F(2, 46) = 3.91; <i>p</i> = 0.04
Left parahippocampal area	673 ± 79.7	791.5 ± 164.7	672.4 ± 136.7	F(2, 46) = 4.33; <i>p</i> = 0.01
Left superior temporal area	3288 ± 363.9	3514.3 ± 455.1	3139.1 ± 354.8	F(2, 46) = 3.19; <i>p</i> = 0.05
Postcentral area	3749.4 ± 395.7	3861.5 ± 400.6	3417.1 ± 477.8	F (2, 46) = 3.63; <i>p</i> = 0.04
Left inferior frontal area	3853.9 ± 555.7	4147.1 ± 440.7	3927.6 ± 454.1	F (2, 46) = 2.06; <i>p</i> = 0.13
Left superior frontal area	6361. ± 713.5	6695.1 ± 863.4	6020.8 ± 887.9	F(2, 46) = 2.72; <i>p</i> = 0.07

Note: One patient was excluded in NPPE group (*n* = 14) due to different acquisition parameters for the analysis

Post-hoc analysis for caudal anterior cingulate area showed that the significant differences were between HC and PPE (*p* = 0.042); for the left parahippocampal area, significant differences were evident between HC vs NPPE (*p* = 0.014) and NPPE vs PPE (*p* = 0.040); for the left superior temporal and for postcentral area there were no significant differences between groups

disorder in comparison to HC¹³. However, Rimol et al.⁶⁶ have suggested that cortical structural differences between patients with schizophrenia and those with bipolar disorder may be driven by CSA, while differences between patients with schizophrenia and HC are mostly related to CTh. It is possible that differences in findings are related to the population characteristics, such as medication exposure or age at onset. For example, a study in patients with adolescent-onset (rather than adult) schizophrenia found that the smaller volumes shown in frontal and temporal areas in these patients when compared to controls were mostly attributable to smaller local surface area⁶⁷. In our study, we found smaller parahippocampal and STG CSA (although STG did not survive post-hoc comparison) in the PPE group than in the NPPE group, which had a greater proportion of non-affective psychosis. The fact that CTh and CSA may represent disorder- and time-specific trajectories suggests that genetic, environmental and experience-dependent processes may contribute to the differential development of these cortical volume components. CTh and CSA should therefore be evaluated separately, as they can provide further insight into the neurobiological mechanisms associated with brain structural changes.

Our study provides novel findings for PP research. Women at risk of PP constitute a valuable model of vulnerability to psychosis, since the population is homogeneous in terms of gender, risk and illness onset, which is related to a unique biological event, childbirth. Therefore, comparing women at risk who do not develop psychosis and women at risk who do allows the identification of markers specific to the lifetime occurrence of PP. Moreover, using an HC group in the same postpartum period is crucial to reduce the likelihood of identifying differences that could be due to hormonal or hemodynamic changes.

There are important limitations that need to be acknowledged. Although this is the first neuroimaging study of women at risk of PP, the sample size is relatively small. In addition, the women in our cohort were not drug naïve, with 76% taking antipsychotic treatment at the time of MRI. This is an important factor to consider, since exposure to antipsychotic drugs has been found to be associated with changes in brain volumes in both cortical and subcortical areas⁶⁸. Unfortunately, we were not able to fully explore the potential role of medications as we did not have full details of previous pharmacological treatment and length of exposure. Nevertheless, when we controlled for daily antipsychotic dosage this did not change the results, suggesting that an effect of medications is unlikely to fully explain the differences we identified. Another factor that has been associated with cortical volume in psychosis studies is duration of illness⁶⁹. In our sample, duration of illness was shorter in women in the PPE group. Therefore, we explored whether

duration of illness was associated with the volumes of the regions we evaluated, but found no correlation with any of the areas (supplementary Table 1). Similarly, in women with PPE there was a longer interval between delivery and acquisition of the MRI, and we cannot exclude that this could have played a role in the morphological differences we observed, as it is unclear for how long any brain change observed may last after delivery⁷⁰. Future work should include longitudinal studies to measure the trajectory of brain structural changes associated with psychosis and motherhood.

In conclusion, we provide first, preliminary evidence that reductions in superior and medial temporal regions and in the anterior cingulate could represent risk markers of vulnerability to PP episodes in women at risk. These findings should be validated in larger samples of women at risk, as the presence of these markers could potentially help identify those women at risk who are more likely to develop an episode of illness in the postpartum period.

Acknowledgements

The research was supported by a NARSAD Independent Investigator Award to Dr P. Dazzan. The research was also in part financially supported by the UK Medical Research Council, Medical Research Foundation, the Psychiatry Research Trust and the National Institute for Health Research (NIHR) Mental Health Biomedical Research Centre at South London and Maudsley NHS Foundation Trust and King's College London. The views expressed are those of the author(s) and not necessarily those of the NHS, the NIHR or the Department of Health. For this work M.F. research was mainly supported by a Rio Hortega Spanish Fellowship and more recently by NIHR Clinical Lectureship. A.A.T.S. Reinders received support from the Netherlands Organization for Scientific Research (www.nwo.nl), NWO-VENI grant no. 451-07-009. We thank the Perinatal Research Team and most of all the women who shared their early lives as mothers with us.

Author details

¹Department of Psychosis Studies, Institute of Psychiatry, Psychology & Neurosciences, King's College London, De Crespigny Park, London, UKSE5 8AF. ²CIBERSAM, Centro de Investigación Biomédica en Red de Salud Mental, Madrid, Spain. ³Department of Neuroimaging, Institute of Psychiatry, Psychology & Neurosciences, King's College of London, De Crespigny Park, London, UK. ⁴National Institute for Health Research (NIHR) Mental Health Biomedical Research Centre at South London and Maudsley NHS Foundation Trust and King's College London, London, UK. ⁵Section of Stress, Psychiatry and Immunology and Perinatal Psychiatry, Department of Psychological Medicine, Institute of Psychiatry, Psychology & Neurosciences, King's College London, London, UK

Competing interests

The authors declare that they have no competing financial interests.

Publisher's note: Springer Nature remains neutral with regard to jurisdictional claims in published maps and institutional affiliations.

Supplementary Information

The online version of this article (<https://doi.org/10.1038/s41398-017-0003-8>) contains supplementary material.

Received: 4 January 2017 Revised: 11 August 2017 Accepted: 20 August 2017

Published online: 18 December 2017

References

- Kendell, R. E., Chalmers, J. C. & Platz, C. Epidemiology of puerperal psychoses. *Br. J. Psychiatry* **150**, 662–673 (1987).
- IF B. Motherhood and Mental Health (Oxford University Press, 1996).
- Jones, I. & Craddock, N. Familiality of the puerperal trigger in bipolar disorder: results of a family study. *Am. J. Psychiatry* **158**, 913–917 (2001).
- Wesseloo, R. et al. Risk of postpartum relapse in bipolar disorder and postpartum psychosis: a systematic review and meta-analysis. *Am. J. Psychiatry* **173**, 117–127 (2016).
- Blackmore, E. R. et al. Reproductive outcomes and risk of subsequent illness in women diagnosed with postpartum psychosis. *Bipolar Disord.* **15**, 394–404 (2013).
- Lanczik, M. et al. Ventricular abnormality in patients with postpartum psychoses. *Arch. Womens Ment. Health* **1**, 45–47 (1998).
- Haldane, M. & Frangou, S. New insights help define the pathophysiology of bipolar affective disorder: neuroimaging and neuropathology findings. *Prog. Neuropsychopharmacol. Biol. Psychiatry* **28**, 943–960 (2004).
- Sassi, R. B. et al. Reduced left anterior cingulate volumes in untreated bipolar patients. *Biol. Psychiatry* **56**, 467–475 (2004).
- Wise, T., Radua, J., Via, E., Cardoner, N., Abe, O., Adams, T. M. et al. Common and distinct patterns of grey-matter volume alteration in major depression and bipolar disorder: evidence from voxel-based meta-analysis. *Mol. Psychiatry* (2016). [10.1038/mp.2016.72](https://doi.org/10.1038/mp.2016.72).
- Kober, H. et al. Functional grouping and cortical-subcortical interactions in emotion: a meta-analysis of neuroimaging studies. *Neuroimage* **42**, 998–1031 (2008).
- Wang, F. et al. Olfactocentric paralimbic cortex morphology in adolescents with bipolar disorder. *Brain* **134**, 2005–2012 (2011).
- Selvaraj, S. et al. Grey matter differences in bipolar disorder: a meta-analysis of voxel-based morphometry studies. *Bipolar Disord.* **14**, 135–145 (2012).
- Abé, C. et al. Cortical thickness, volume and surface area in patients with bipolar disorder types I and II. *J. Psychiatry Neurosci.* **41**, 150093 (2015).
- Honea, R. et al. Reviews and overviews regional deficits in brain volume in Schizophrenia: a meta-analysis of voxel-based morphometry studies. *Am. J. Psychiatry* **162**, 2233–2245 (2000).
- Lawrie, S. M. & Abukmeil, S. S. Brain abnormality in schizophrenia. A systematic and quantitative review of volumetric magnetic resonance imaging studies. *Br. J. Psychiatry* **172**, 110–120 (1998).
- Ellison-Wright, I. & Bullmore, E. Anatomy of bipolar disorder and schizophrenia: a meta-analysis. *Schizophr. Res.* **117**, 1–12 (2010).
- Pantelis, C. et al. Neuroanatomical abnormalities before and after onset of psychosis: a cross-sectional and longitudinal MRI comparison. *Lancet* **361**, 281–288 (2003).
- Job, D. E. et al. Voxel-based morphometry of grey matter densities in subjects at high risk of schizophrenia. *Schizophr. Res.* **64**, 1–13 (2003).
- Cannon, T. D. et al. Progressive reduction in cortical thickness as psychosis develops: a multisite longitudinal neuroimaging study of youth at elevated clinical risk. *Biol. Psychiatry* **77**, 147–157 (2015).
- Fischer, H., Fransson, P., Wright, C. I. & Bäckman, L. Enhanced occipital and anterior cingulate activation in men but not in women during exposure to angry and fearful male faces. *Cogn. Affect. Behav. Neurosci.* **4**, 326–334 (2004).
- Mayberg, H. S. et al. Reciprocal limbic-cortical function and negative mood: converging PET findings in depression and normal sadness. *Am. J. Psychiatry* **156**, 675–682 (1999).
- Morgan, K. D. et al. Grey matter abnormalities in first-episode schizophrenia and affective psychosis. *Br. J. Psychiatry Suppl.* **51**, s111–6 (2007).
- Dazzan, P. et al. Volumetric abnormalities predating the onset of schizophrenia and affective psychoses: An MRI study in subjects at ultrahigh risk of psychosis. *Schizophr. Bull.* **38**, 1083–1091 (2011).
- McDonald, C. et al. Association of genetic risks for schizophrenia and bipolar disorder with specific and generic brain structural endophenotypes. *Arch. Gen. Psychiatry* **61**, 974–984 (2004).
- Sugranyes, G. et al. Cortical morphology characteristics of young offspring of patients with schizophrenia or bipolar disorder. *J. Am. Acad. Child. Adolesc. Psychiatry* **56**, 79–88 (2016).
- McGorry, P. & Connell, S. The nosology and prognosis of puerperal psychosis: a review. *Compr. Psychiatry* **31**, 519–534 (1990).
- Geschwind, D. H. & Rakic, P. Cortical evolution: judge the brain by its cover. *Neuron* **80**, 633–647 (2013).
- First, M. B., Spitzer, R. L., Gibbon, M. & Williams, J. B. W. Structured Clinical Interview for DSM-IV-TR Axis I Disorders, Research Version, (SCID-I/P) New York: Biometrics Research, New York State Psychiatric Institute, November 2002.
- Kay, S. R., Fiszbein, A. & Opler, L. A. The positive and negative syndrome scale (PANSS) for schizophrenia. *Schizophr. Bull.* **13**, 261–276 (1987).
- Young, R. C., Biggs, J. T., Ziegler, V. E. & Meyer, D. A. A rating scale for mania: reliability, validity and sensitivity. *Br. J. Psychiatry* **133**, 429–435 (1978).
- HAMILTON, M. A rating scale for depression. *J. Neurol. Neurosurg. Psychiatry* **23**, 56–62 (1960).
- Woods, S. W. et al. Best practices: racial and ethnic effects on antipsychotic prescribing practices in a community mental health center. *Psychiatr. Serv.* **54**, 177–179 (2003).
- Simmons, A. et al. The AddNeuroMed framework for multi-centre MRI assessment of Alzheimer's disease: experience from the first 24 months. *Int. J. Geriatr. Psychiatry* **26**, 75–82 (2011).
- Segonne, F., Pacheco, J. & Fischl, B. Geometrically accurate topology-correction of Cortical surfaces using nonseparating loops. *IEEE Trans. Med. Imaging* **26**, 518–529 (2007).
- Fischl, B. Automatically parcellating the human cerebral cortex. *Cereb. Cortex* **14**, 11–22 (2004).
- Sled, J. G., Zijdenbos, A. P. & Evans, A. C. A nonparametric method for automatic correction of intensity nonuniformity in MRI data. *IEEE Trans. Med. Imaging* **17**, 87–97 (1998).
- Dale, A. M., Fischl, B. & Sereno, M. I. Cortical surface-based analysis: I. Segmentation and surface reconstruction. *Neuroimage* **9**, 179–194 (1999).
- Maldjian, J. A., Laurienti, P. J., Kraft, R. A. & Burdette, J. H. An automated method for neuroanatomic and cytoarchitectonic atlas-based interrogation of fMRI data sets. *Neuroimage* **19**, 1233–1239 (2003).
- Desikan, R. S. et al. An automated labeling system for subdividing the human cerebral cortex on MRI scans into gyral based regions of interest. *Neuroimage* **31**, 968–980 (2006).
- Vita, A., De Peri, L. & Sacchetti, E. Review article: Intracranial volumes in first-episode bipolar disorder: a meta-analysis of magnetic resonance imaging studies. *Bipolar Disord.* **5**, 807–814 (2009).
- Shenton, M. E., Dickey, C. C., Frumin, M. & McCarley, R. W. A review of MRI findings in schizophrenia. *Schizophr. Res.* **49**, 1–52 (2001).
- Fusar-Poli, P. et al. Neuroanatomy of vulnerability to psychosis: a voxel-based meta-analysis. *Neurosci. Biobehav. Rev.* **3**, 1175–1185 (2011).
- Pantelis, C. et al. Neuroanatomical abnormalities before and after onset of psychosis: a cross-sectional and longitudinal MRI comparison. *Lancet* **361**, 281–288 (2003).
- Mechelli, A. et al. Neuroanatomical abnormalities that predate the onset of psychosis. *Arch. Gen. Psychiatry* **68**, 489 (2011).
- Tognin, S. et al. Reduced parahippocampal cortical thickness in subjects at ultra-high risk for psychosis. *Psychol. Med.* **44**, 489–498 (2014).
- Sun, D. et al. Progressive brain structural changes mapped as psychosis develops in “at risk” individuals. *Schizophr. Res.* **108**, 85–92 (2009).
- Allen, N. C. et al. Systematic meta-analyses and field synopsis of genetic association studies in schizophrenia: the SzGene database. *Nat. Genet.* **40**, 827–834 (2008).
- Yamasaki, S. et al. Reduced planum temporale volume and delusional behaviour in patients with schizophrenia. *Eur. Arch. Psychiatry Clin. Neurosci.* **257**, 318–324 (2007).
- Drevets, W. C., Savitz, J. & Trimble, M. The subgenual anterior cingulate cortex in mood disorders. *CNS Spectr.* **13**, 663–681 (2008).
- Modinos, G. et al. Are we really mapping psychosis risk? Neuroanatomical signature of affective disorders in subjects at ultra high risk. *Psychol. Med.* **30**, 1–11 (2014).
- Vogt, B., Finch, D. M. & Olson, C. R. Functional heterogeneity in cingulate cortex: the anterior executive and posterior evaluative regions. *Cereb. Cortex* **2**, 435–443 (1992).
- Fornito, A., Yücel, M., Dean, B., Wood, S. J. & Pantelis, C. Anatomical abnormalities of the anterior cingulate cortex in schizophrenia: bridging the gap between neuroimaging and neuropathology. *Schizophr. Bull.* **35**, 973–993 (2009).
- Borgwardt, S. et al. Distinguishing prodromal from first-episode psychosis using neuroanatomical single-subject pattern recognition. *Schizophr. Bull.* **39**, 1105–1114 (2013).
- Honea, R. et al. Is gray matter volume an intermediate phenotype for schizophrenia? A voxel-based morphometry study of patients with schizophrenia and their healthy siblings. *Biol. Psychiatry* **63**, 465–474 (2008).

55. Borgwardt, S. J. et al. Reductions in frontal, temporal and parietal volume associated with the onset of psychosis. *Schizophr. Res.* **106**, 108–114 (2008).
56. Meisenzahl, E. M. et al. Structural brain alterations in subjects at high-risk of psychosis: a voxel-based morphometric study. *Schizophr. Res.* **102**, 150–162 (2008).
57. Kim, P. et al. The plasticity of human maternal brain: longitudinal changes in brain anatomy during the early postpartum period. *Behav. Neurosci.* **124**, 695–700 (2010).
58. Nakamura, M. et al. Neocortical gray matter volume in first-episode schizophrenia and first-episode affective psychosis: a cross-sectional and longitudinal MRI study. *Biol. Psychiatry* **62**, 773–783 (2007).
59. Cousins, D. A., Aribisala, B., Nicol Ferrier, I. & Blamire, A. M. Lithium, gray matter, and magnetic resonance imaging signal. *Biol. Psychiatry* **73**, 652–657 (2013).
60. Dazzan, P. et al. Volumetric abnormalities predating the onset of schizophrenia and affective psychoses: an MRI study in subjects at ultrahigh risk of psychosis. *Schizophr. Bull.* **38**, 1083–1091 (2012).
61. Winkler, A. M. et al. Cortical thickness or grey matter volume? The importance of selecting the phenotype for imaging genetics studies. *Neuroimage* **53**, 1135–1146 (2010).
62. Panizzon, M. S. et al. Distinct genetic influences on cortical surface area and cortical thickness. *Cereb. Cortex* **19**, 2728–2735 (2009).
63. Janssen, J. et al. Cortical morphology of adolescents with bipolar disorder and with schizophrenia. *Schizophr. Res.* **158**, 91–99 (2014).
64. Buxhoeveden, D. P. & Casanova, M. F. The minicolumn hypothesis in neuroscience. *Brain* **125**, 935–51 (2002).
65. Rakic, P. Evolution of the neocortex: a perspective from developmental biology. *Nat. Rev. Neurosci.* **10**, 724–735 (2009). NIH Public Access.
66. Rimol, L. M. et al. Cortical volume, surface area, and thickness in schizophrenia and bipolar disorder. *Biol. Psychiatry* **71**, 552–560 (2012).
67. Voets, N. L. et al. Evidence for abnormalities of cortical development in adolescent-onset schizophrenia. *Neuroimage* **43**, 665–675 (2008).
68. Dazzan, P. et al. Different effects of typical and atypical antipsychotics on grey matter in first episode psychosis: the AESOP study. *Neuropsychopharmacology* **30**, 765–774 (2005).
69. Job, D. E., Whalley, H. C., Johnstone, E. C. & Lawrie, S. M. Grey matter changes over time in high risk subjects developing schizophrenia. *Neuroimage* **25**, 1023–1030 (2005).
70. Hoekzema, E. et al. Pregnancy leads to long-lasting changes in human brain structure. *Nat. Neurosci.* **20**, 287–296 (2016).