



King's Research Portal

DOI:

[10.1371/journal.pone.0176528](https://doi.org/10.1371/journal.pone.0176528)

Document Version

Publisher's PDF, also known as Version of record

[Link to publication record in King's Research Portal](#)

Citation for published version (APA):

Booth, T. C., Larkin, T. J., Yuan, Y., Kettunen, M. I., Dawson, S. N., Scoffings, D., Canuto, H. C., Vowler, S. L., Kirschenlohr, H., Hobson, M. P., Markowitz, F., Jefferies, S., & Brindle, K. M. (2017). Analysis of heterogeneity in T₂-weighted MR images can differentiate pseudoprogression from progression in glioblastoma. *PloS one*, 12(5), e0176528. <https://doi.org/10.1371/journal.pone.0176528>

Citing this paper

Please note that where the full-text provided on King's Research Portal is the Author Accepted Manuscript or Post-Print version this may differ from the final Published version. If citing, it is advised that you check and use the publisher's definitive version for pagination, volume/issue, and date of publication details. And where the final published version is provided on the Research Portal, if citing you are again advised to check the publisher's website for any subsequent corrections.

General rights

Copyright and moral rights for the publications made accessible in the Research Portal are retained by the authors and/or other copyright owners and it is a condition of accessing publications that users recognize and abide by the legal requirements associated with these rights.

- Users may download and print one copy of any publication from the Research Portal for the purpose of private study or research.
- You may not further distribute the material or use it for any profit-making activity or commercial gain
- You may freely distribute the URL identifying the publication in the Research Portal

Take down policy

If you believe that this document breaches copyright please contact librarypure@kcl.ac.uk providing details, and we will remove access to the work immediately and investigate your claim.

RESEARCH ARTICLE

Analysis of heterogeneity in T_2 -weighted MR images can differentiate pseudoprogression from progression in glioblastoma

Thomas C. Booth^{1,2}, Timothy J. Larkin^{1,2}, Yinyin Yuan², Mikko I. Kettunen^{1,2}, Sarah N. Dawson³, Daniel Scoffings⁴, Holly C. Canuto^{1,2}, Sarah L. Vowler², Heide Kirschenlohr¹, Michael P. Hobson⁵, Florian Markowitz², Sarah Jefferies⁶, Kevin M. Brindle^{1,2*}

1 Department of Biochemistry, University of Cambridge, Cambridge, United Kingdom, **2** Cancer Research UK Cambridge Institute, University of Cambridge, Li Ka Shing Centre, Cambridge, United Kingdom, **3** Cambridge Clinical Trials Unit, Cambridge University Hospitals NHS Foundation Trust, Cambridge, United Kingdom, **4** Department of Radiology, Addenbrooke's Hospital, Cambridge, United Kingdom, **5** Battock Centre for Experimental Astrophysics, Cavendish Laboratory, University of Cambridge, Cambridge, United Kingdom, **6** Department of Oncology, Addenbrooke's Hospital, Cambridge, United Kingdom

* kmb1001@cam.ac.uk



OPEN ACCESS

Citation: Booth TC, Larkin TJ, Yuan Y, Kettunen MI, Dawson SN, Scoffings D, et al. (2017) Analysis of heterogeneity in T_2 -weighted MR images can differentiate pseudoprogression from progression in glioblastoma. PLoS ONE 12(5): e0176528. <https://doi.org/10.1371/journal.pone.0176528>

Editor: Jonathan H Sherman, George Washington University, UNITED STATES

Received: December 13, 2016

Accepted: April 12, 2017

Published: May 17, 2017

Copyright: © 2017 Booth et al. This is an open access article distributed under the terms of the [Creative Commons Attribution License](https://creativecommons.org/licenses/by/4.0/), which permits unrestricted use, distribution, and reproduction in any medium, provided the original author and source are credited.

Data Availability Statement: Data are available from Addenbrooke's Hospital (after Ethics Committee approval) for researchers who meet the criteria for access to confidential data. Queries may be sent to contactcentre@addenbrookes.nhs.uk. The UK National Research Ethics Service did not provide permission to make the minimal data set publicly available. Thomas C Booth or Kevin M Brindle may be contacted for readers to request the data; there is confirmation that data will be available upon request to all interested researchers provided the UK National Research Ethics Service

Abstract

Purpose

To develop an image analysis technique that distinguishes pseudoprogression from true progression by analyzing tumour heterogeneity in T_2 -weighted images using topological descriptors of image heterogeneity called Minkowski functionals (MFs).

Methods

Using a retrospective patient cohort ($n = 50$), and blinded to treatment response outcome, unsupervised feature estimation was performed to investigate MFs for the presence of outliers, potential confounders, and sensitivity to treatment response. The progression and pseudoprogression groups were then unblinded and supervised feature selection was performed using MFs, size and signal intensity features. A support vector machine model was obtained and evaluated using a prospective test cohort.

Results

The model gave a classification accuracy, using a combination of MFs and size features, of more than 85% in both retrospective and prospective datasets. A different feature selection method (Random Forest) and classifier (Lasso) gave the same results. Although not apparent to the reporting radiologist, the T_2 -weighted hyperintensity phenotype of those patients with progression was heterogeneous, large and frond-like when compared to those with pseudoprogression.

Conclusion

Analysis of heterogeneity, in T_2 -weighted MR images, which are acquired routinely in the clinic, has the potential to detect an earlier treatment response allowing an early

give permission. Interested researchers may contact this agency at HRA.Queries@nhs.net.

Funding: Funded by Medical Research Council/ Royal College of Radiologists (UK) Clinical Research Fellowship (G1000265); Cancer Research UK Clinical Research Fellowship; Addenbrookes Charitable Trust Award to TCB. Cancer Research UK Programme grant (C197/A3514) to KMB. www.mrc.ac.uk; www.cancerresearchuk.org/; <http://www.act4addenbrookes.org.uk>. The funders had no role in study design, data collection and analysis, decision to publish, or preparation of the manuscript.

Competing interests: The authors have declared that no competing interests exist.

change in treatment strategy. Prospective validation of this technique in larger datasets is required.

Introduction

The commonest primary malignant brain tumour, glioblastoma, is a devastating disease with a progression free-survival of 15% at 1 year.[1] Maximal debulking surgery and radiotherapy, with concomitant and adjuvant temozolomide, is the standard of care[2] but is associated with pseudoprogression. This describes false-positive progressive disease within 6 months of chemoradiotherapy, typically determined by changes in contrast enhancement on T_1 -weighted MR images, representing non-specific blood-brain barrier disruption.[3] Pseudoprogression confounds response assessment and may affect clinical management. An imaging technique that reliably differentiates responders from non-responders would allow an early change in treatment strategy with prompt termination of ineffective treatment and the option of implementing novel therapies.[4] To achieve this, we describe a method that is simple to implement, requires little computational effort, is intuitive to interpret[5] and only requires T_2 -weighted images that are acquired routinely during patient follow-up and which more accurately detect glioblastoma infiltration than contrast-enhanced T_1 -weighted images.[6;7] This is because glioblastoma cell infiltration, which can cause hyperintensity in T_2 -weighted images, does not necessarily result in the blood-brain barrier disruption required for detection in contrast-enhanced T_1 -weighted images. Analysis of T_2 -weighted images to determine treatment response is therefore now routine in the clinic, although the detail of how to determine response from these images is a topic of ongoing research.[2;8–11] Our approach exploits the fact that tissue morphology can be a sensitive marker of underlying tissue biology[12] and that morphological information can be extracted from an MR image[13] using image descriptors called Minkowski functionals (MFs). MFs can be used to parameterize the heterogeneous distribution of hyper- and hypointense foci in T_2 -weighted tumour images and have been shown recently to be capable of detecting treatment response through changes in the size and distribution of these foci in pre-clinical MR images, including T_2 -weighted images.[13;14] Previously applied to describe the complex morphology of galaxies,[15] MFs can capture underlying tumour heterogeneity not apparent to the reporting radiologist. The purpose of this study was to extend the use of MFs to clinical MRI data and develop an imaging technique that can distinguish pseudoprogression from true progression by analysing heterogeneity in T_2 -weighted MR images.

Methods

Participants

The UK National Research Ethics Service approved the retrospective and prospective arms of the study (written or verbal informed consent to participate in this study, which used de-identified data, was not a requirement by the UK National Research Ethics Service). Eligible patients (S1 Table) were those with recently diagnosed glioblastoma who underwent chemoradiotherapy according to the Stupp regimen on an intention-to-treat basis.[2] All patients completed a 6 week radiotherapy course of 60 Gy in 30 fractions, following institutional protocol, [16] except for one patient who received 60 Gy to the planning target volume and 80 Gy to the gross tumour volume. Patients entered into drug trials were excluded and bevacuzimab was not prescribed in keeping with European recommendations.[17] T_2 -weighted images were

obtained at baseline (post-surgical in the week preceding chemoradiotherapy) as well as at 4 weeks, 4 months and 7 months following completion of chemoradiotherapy.

MR acquisition and image processing

Axial T_2 -weighted images were acquired on General Electric scanners (two 1.5 T and a 3 T Signa EXCITE; a 1.5 T and a 3 T HDx). On the 1.5 T scanners spin echo pulse sequence parameters were: repetition time (TR) 5.000–6.260 s, echo time (TE) 0.096–0.108 s, with a single excitation and echo train length of 24. Spin echo parallel imaging (ASSET) was performed on the 3 T scanners with TR 4.000–6.080 s, TE 0.099–0.101 s, using a single excitation with an echo train length of 32. The centre of k-space was acquired in the middle of the echo train length. The receiver bandwidth was 81–89 kHz and 122 kHz for the 1.5 T and 3 T scanners respectively. The field of view was either 220 x 220 mm or 240 x 240 mm and the slice thickness was 6 mm, interspaced with a 1 mm gap. On the 1.5 T scanners the matrix was 320 x 256 or 384 x 384 or 384 x 256 and zero-filled to 512 x 512. On the 3 T scanner the matrix size was 512 x 384 and was zero-filled to 1024 x 1024. In the prospective cohort some scans were also performed on a 1.5 T General Electric Discovery MR450 and in a single case a TR of 3.563 s was used.

Pathological T_2 -weighted hyperintense regions of interest from each slice containing tumour were segmented manually by a neuroradiologist (T.C.B.) and normalized for signal intensity using in-house MATLAB (Mathworks, Natick, US) code (available below).[14] Cyst-like structures larger than 1 cm in diameter were excluded to prevent analysis of surgical resection cavities or large necrotic cavities rather than tissue. Tumour images were converted into binary datasets by thresholding, where ten threshold steps were chosen to sample the grey scale, giving 11 thresholded images per slice (pre-clinical studies [13;14] have shown that there is no benefit in using more than 11 thresholds). Pixels were assigned as either black (below threshold) or white (above threshold) (Fig 1). The faces, edges and vertices of the designated (white) pixels were used to calculate the three 2D MFs (area, perimeter and genus),[5] which were normalized to the total number of pixels in the segmented image.[14] The summed pixel faces give the area, the summed pixel edges at the boundary between black and white pixels give the perimeter, and the number of regions of connected white pixels minus the number of completely enclosed regions of black pixels gives the genus. Size features (total area and perimeter) and signal intensity features (mean, minimum, maximum and standard deviation; all normalized to contralateral white matter) were also obtained since these are associated with treatment response in glioblastoma,[18;19] and were acquired with minimal additional computational effort. Thirty-two MF, two size and four signal intensity features were obtained for each multi-slice image (detailed in Table 1).

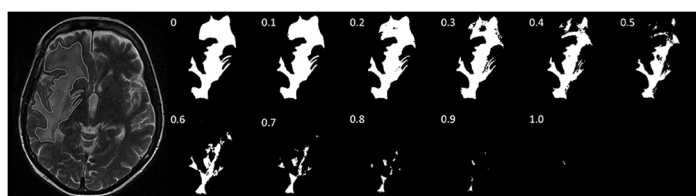

Fig 1. Grey-scale thresholding of a region of interest. A segmented region of interest (ROI) displayed as a binary combination of black and white pixels at 11 different grey-scale thresholds. Each of these black and white images can be characterized by the three 2D MFs; area, perimeter and genus.

<https://doi.org/10.1371/journal.pone.0176528.g001>

Table 1. Definitions of features.

Variable	Definition	Mathematical Formulae ^a
Minkowski functionals		
Area	Summed designated (white) pixels.	$A_i = p_i$
Perimeter	Summed pixel edges at the boundary between black and white pixels.	$U_i = -4p_i + 2e_i$
Perimeter 1^b	Perimeter at grey-scale threshold 1 (i.e. all pixels are white). <i>The edge length (or contour) of the segmented region of interest.</i>	$U_0 = -4p_0 + 2e_0$
Genus	Number of regions of connected ^c white pixels minus the number of completely enclosed regions of black pixels.	$\chi_i = p_i - e_i + v_i$
Size		
Total Area	Summed area at grey-scale threshold 1 (i.e. all pixels are white) for all slices of the tumour.	$TA_k = \sum_{j=1}^J (A_{0j})$
Total Perimeter	Summed perimeter at grey-scale threshold 1 for all slices of the tumour. <i>The summed edge length (or contour) of the segmented regions of interest from all slices of the tumour.</i>	$TP_k = \sum_{j=1}^J (U_{0j})$
Signal intensity		
Mean	The mean raw signal intensity of all pixels from the segmented regions of interest from all slices of the tumour.	$\mu_k = \frac{1}{TA_k} \sum_{p=1}^{TA_k} SI_p$
Standard Deviation	The standard deviation of the raw signal intensity of all pixels from the segmented regions of interest from all slices of the tumour.	$\sigma_k = \sqrt{\frac{1}{TA_k} \sum_{p=1}^{TA_k} (SI_p - \mu_k)^2}$
Maximum	The maximum raw signal intensity of all pixels from the segmented regions of interest from all slices of the tumour.	$\wedge_k = SI_{(TA_k)}$
Minimum	The minimum raw signal intensity of all pixels from the segmented regions of interest from all slices of the tumour.	$\vee_k = SI_{(1)}$

^a Where p_i , e_i , and v_i are the numbers of pixels, edges, and vertices at grey-scale threshold i , respectively; j is the number of image slices through the tumour; k is the individual tumour; SI_p is the raw signal intensity for pixel p .

^b A segmented region of interest was displayed as a binary combination of black and white pixels at 11 different grey-scale thresholds (Fig 1). Perimeter 1 in Table 1 is the perimeter at grey-scale threshold 1, from a total of 11. Eleven different grey-scale thresholds were also used for genus. Ten different grey-scale thresholds were used for area because the 1st value $\equiv 1$ when normalized and so was excluded.

^c Two pixels are connected if they are nearest neighbors or next-nearest neighbors to each other.

<https://doi.org/10.1371/journal.pone.0176528.t001>

Feature estimation

This involves exploration of image analysis features to determine whether they are suitable biomarkers to test a clinical hypothesis.[20] Blinded to patient outcome and treatment response status, MFs from the retrospective cohort were investigated for the presence of outliers and potential confounders by principal component analysis using SIMCA-P+ v12 (Umetrics, Kion, US). Hotelling T2 (a multivariate generalisation of Student's t -test) was set at the 0.05 significance threshold. A linear mixed model in R (version 2.11.1, <http://www.r-project.org>) was used to examine whether MFs detected an early increase in heterogeneity after chemoradiotherapy, regardless of treatment response status. Here, the MF values describing the heterogeneous distribution of hyper- and hypointense foci in T_2 -weighted images before chemoradiotherapy were compared to the MF values derived from T_2 -weighted images after chemoradiotherapy (4 weeks, 4 months and 7 months later; all time points were used for the analysis). The nlme package was used, which allows for nested random effects.[21] A hierarchical model of time, nested within threshold, nested within patient, was used to model the covariance structure of the data. Time and threshold were treated as categorical factors and fixed effects. An interaction term between time and threshold was also considered as a fixed

effect to investigate if the effect of time was different at each threshold, as this possibility was suggested by plots of the data (Fig 2a–2c). Random effects were also considered for time and threshold. Patient effects were designated as random effects, as the effects of individual patients were not of interest (the patients were considered as a random sample of the overall population of patients), along with threshold nested within patient. Modeling incorporated potential confounders as covariates, which included age, surgical status (resection (i.e. debulking) or biopsy), Karnofsky performance status, location, treatment compliance and pre-operative tumour size. These parameters are known to be the most significant survival predictors.[1;22–24] A neuro-oncologist (S.J.) assigned all clinical categories and assessed steroid use and a neuroradiologist (D.S.) calculated the pre-operative tumour size as the product of the two largest orthogonal dimensions on T_1 -weighted post-contrast images. If all 4 time-points were not available, the available time points were used rather than exclude the patient. Goodness-of-fit was assessed using a Q-Q plot and a histogram of the residuals and by using a scatterplot of the residuals plotted against the fitted values.

Response outcome designation

After unblinding, patients were designated response outcomes (S1a Fig) using the Response Assessment in Neuro-Oncology (RANO) criteria (including steroid use criteria)[8] as the basis for the reference standard. However, incorporating more recent evidence, we also included in the pseudoprogression group patients who had an increasing enhancing lesion at 4 weeks following chemoradiotherapy, which continued to increase at 4 months but improved or stabilized at 7 months,[25] and patients who had an increasing enhancing lesion at 4 months following chemoradiotherapy, which stabilized or improved at 7 months.[26] This modified approach incorporates pseudoprogression that occurs or extends beyond 3 months,[27–30] when a change of treatment is often considered.[31] In light of the importance of clinical features in the MacDonald[3] and RANO criteria, patients with stable imaging but worsening neurological features that improved subsequently without an increase in steroid use were also assigned as pseudoprogessors. The final outcome assessments were validated using a univariate log-rank test (Mantel-Cox) and plotted using the Kaplan-Meier method (S1c Fig).

Feature selection, classification and evaluation

The aim of this study was to differentiate progression and pseudoprogression as early as possible i.e. at the earliest time point when an enlarging MRI-enhancing lesion was seen, which was either at 4 weeks in some cases or at 4 months in others. This is the critical period when a clinician must decide whether to continue with the current patient management plan or to change it. The features derived from T_2 -weighted images from these two earliest time points alone were used in subsequent analyses.

Feature selection selects the most discriminant features and reduces the number of variables to optimise classification. The MF, size and signal intensity features selected by t -tests underwent support vector machine (SVM) supervised analysis using MATLAB software with LIBSVM code.[32] Parameters were optimized using leave-one-out cross-validation. The SVM model was then built using these optimized parameters and the training set tested using leave-one-out cross-validation. The accuracy, sensitivity and specificity of the model were calculated using the Wilson score method.[33] Classification performance was evaluated further by a receiver operator characteristic analysis.[34] SVM decision values were tested as predictors of survival using a multivariate Cox-proportional hazards regression model using XLSTAT 2012 (Addinsoft SARL, Paris, France). A prospective dataset (S1b Fig) was then evaluated using the classifier constructed from the training dataset. To further validate that there might be an

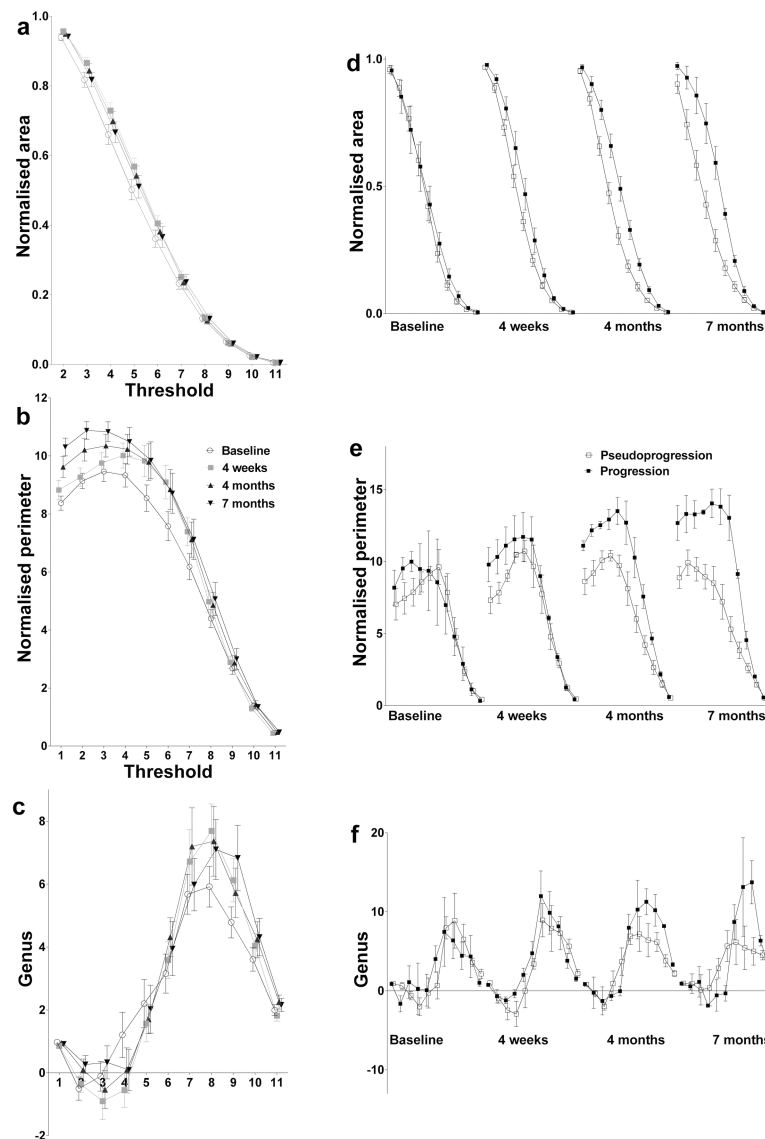

Fig 2. MFs of the retrospective patient cohort. Spectral representations of MFs (mean \pm standard error) plotted as a function of grey-scale threshold using blinded (a-c) and unblinded (d-f) data from the retrospective patient cohort. The more heterogeneous the regions of interest, the higher the normalized perimeter value; and the further the genus value is from unity.

<https://doi.org/10.1371/journal.pone.0176528.g002>

underlying T_2 -weighted hyperintensity phenotype that can distinguish progression and pseudoprogression, all the original variables from the training and test datasets were analysed using a different mathematical strategy. The training dataset underwent feature selection using Random Forest[35] and machine learning classification using Lasso (gradient ascent optimization and the Newton-Raphson algorithm[36]) and subsequently the classifier was applied to the test dataset (all analyses were performed in R).

Comparison with vasogenic oedema and radiation necrosis

To understand better what processes the selected features were reporting in those patients with progression or pseudoprogression, comparison was made with T_2 -weighted images of

vasogenic oedema and biopsy-proven radiation necrosis. The T_2 -weighted images were segmented, MFs calculated and analysed using principal component analysis and then classified using the classifier constructed from the training dataset.

Statistical overview

Unless stated otherwise, statistics were performed using Graphpad Prism 6 (La Jolla, US). Patient characteristics were compared using unpaired 2-tailed Student's t -tests, 1-way ANOVA (Šídák's multiple comparisons and Brown-Forsythe standard deviation tests), 2-tailed Fisher-Freeman-Halton (contingency tables larger than 2 x 2, and small expected frequencies within cells; Stata 11, College Station, US) or Fisher's exact tests. Significance was set at $P < 0.05$. For parametric methods, normality was assessed using the D'Agostino-Pearson omnibus test.

Freeware

MATLAB code to generate the features is freely available at <http://mathworks.com/matlabcentral/fileexchange/62674-mrmf>. R or MATLAB code to generate an SVM classifier is already freely available[32].

Results

Feature estimation

Fifty eligible patients were used for a retrospective training cohort (S1 Table). Tumour images were converted into binary datasets by thresholding (Fig 1) and the MF parameters were calculated as described previously[13] and in the methods section. The population of MFs acquired at 3 T differed to those obtained at 1.5 T, and contained outliers with high MF values (S2 Fig). Downsampling the larger data matrix obtained at 3T to the size of the 1.5T data matrix did not resolve the difference in MF parameters. Therefore, 3T data were excluded from all subsequent analyses (from 179 scans, 38 were excluded in the linear mixed model). The MF parameters from the blinded data showed that there was an increase in tumour heterogeneity in the T_2 -weighted images following chemoradiotherapy, as evidenced by an increase in the genus and perimeter values at some thresholds (Fig 2a–2c). This was confirmed using a linear mixed model, which provided a robust means to incorporate the intrinsic relatedness of each patient's entire dataset and to allow for missing data (S2 Table). We also examined potential confounders which showed that few other covariates contributed to the final models and these were much less statistically significant than MFs (S2 Table). An increase in heterogeneity was anticipated since in irradiated tissue there is MRI-detectable microscopic tissue damage,[37] peritumoural tissues show increased diffusivity in MR images as early as three weeks from treatment initiation,[38] and there is increased vascular heterogeneity (measured as changes in vessel permeability) within two months of treatment completion.[39] Also studies in a rodent tumour model showed an increase in heterogeneity, assessed using MFs, in T_2 -weighted images following treatment.[14] Neuroradiology review found that there was no apparent increase in heterogeneity that was visible by eye, consistent with the limited human appreciation of complexity in an image.[40]

The retrospective training dataset was unblinded, treatment response assigned (24% pseudoprogression, 32% progression), and the earliest time point when an enlarging MRI-enhancing lesion occurred was recorded (S3 Table). To demonstrate that the modified RANO[8] criteria used here gave appropriate categorization of progression or pseudoprogression, a

survival analysis was performed (S1c Fig), which supported the assigned treatment response status ($P = 0.0006$, $\chi^2 = 12$, 1 df; univariate log-rank test).

MFs derived from progressors diverged from pseudoprogressors consistent with an increase in image heterogeneity during progression (all 4 time points shown in Fig 2d–2f). This divergence was continuous with maximum divergence at 7 months. An increase in image heterogeneity is expected in glioblastomas undergoing progression following chemoradiotherapy because the tissue contains pseudopallisading necrosis and regions of microvascular proliferation with associated intratumoural microhaemorrhage, which are detectable by MRI. [20;41] In summary, feature estimation showed that MFs are suitable biomarkers to be used to test the hypothesis that progression and pseudoprogression can be detected at the earliest time point when an enlarging MRI-enhancing lesion was seen.

Feature selection

To optimize classification, the number of features (MFs, size and descriptive statistics for signal intensity) were reduced by selecting, using unpaired *t*-tests, those individual features where there was a significant difference between progressors and pseudoprogressors at the earliest time point when an enlarging MRI-enhancing lesion was seen (Fig 3a). Tumours showing progression were larger than those showing pseudoprogression; the mean values of total area and perimeter were greater in progressors than pseudoprogressors ($P = 0.03$, $t = 2.3$, 15 df; $P = 0.02$, $t = 2.6$, 15 df respectively) (Fig 4a and 4b). The first threshold value of the normalized MF perimeter value is a measure of edge length, with progressors having a longer contour length-per-unit-area than pseudoprogressors. The relationship between total lesion area and perimeter is shown in (Fig 4d), where data points above the curve represent tumours with more surface area than would be expected for a sphere. Tumours showing progression were generally above or on the curve, consistent with a longer contour length-per-unit-area of T_2 -hyperintensity compared to areas of pseudoprogression (second-order polynomial curves for progression and pseudoprogression both gave $R^2 > 0.9$; these two curves and the curve of a sphere were different from one another: $P = 0.03$, $F = 3.1$, 6 dfn, 21 dfd; extra sum-of-squares *F* test), and is compatible with progressors having a more irregular or frond-like shape than a spherical shape,[42–44] although this difference was rarely visible in the image (Fig 5a and 5b).

The only signal intensity metric that differed between progressors and pseudoprogressors was minimum signal intensity, which was higher in pseudoprogressors ($P = 0.006$, $t = 3.2$, 15 df) (Fig 4c).

Classification

For the training dataset, heterogeneity (MF) alone (as well as heterogeneity and size features combined) allowed progressors and pseudoprogressors to be SVM-classified with slightly more accuracy than size alone [88% vs. 82%; accuracy is defined as (true positive + true negative)/(true positive + false positive + true negative + false negative); S4 Table], but the combination of heterogeneity and size also produced a slightly more clinically meaningful model than heterogeneity alone (S5 Table). The combined MF and size SVM model was therefore chosen for subsequent analysis (accuracy of 88%; receiver operator characteristic area under the curve of 0.9 after leave-one-out cross-validation (LOOCV); S4 Table). The raw values of the selected features used in this final SVM model are shown in Fig 3b.

Reliability assessment

We examined the reliability of our processing pipeline. Manual segmentation was not a source of inter-user variability. The MF dataset produced with our feature extraction freeware after

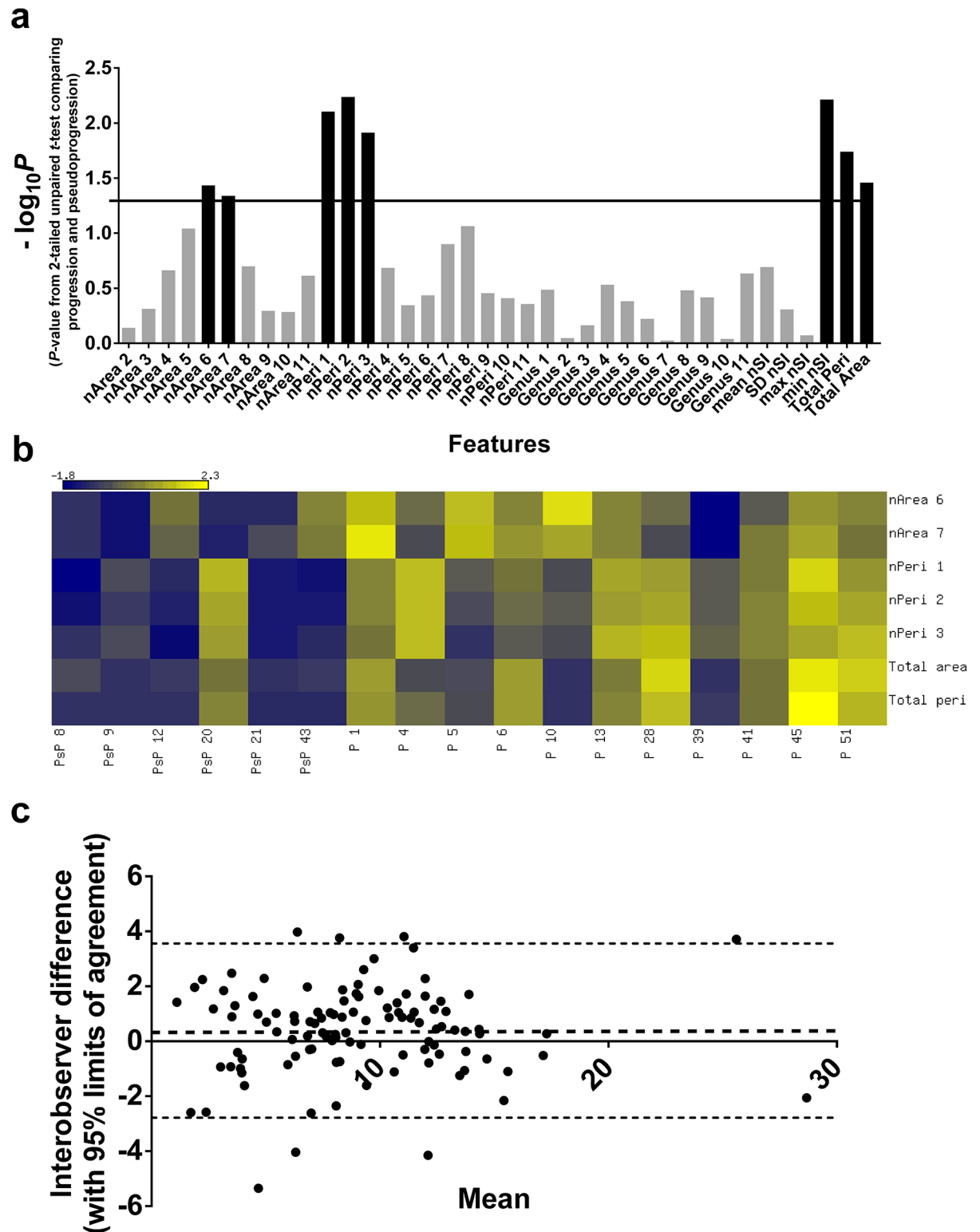

Fig 3. Training dataset feature selection. (a) Graph of $-\log_{10}P$ values for all features derived by comparing progression and pseudoprogression datasets (2-tailed unpaired t -test). The significance threshold was set arbitrarily at $P < 0.05$ (horizontal line) and the selected features are shown as solid black bars. (Abbreviations: nArea, normalized area; nPeri, normalized perimeter; nSI, normalized signal intensity). (b) Heat map showing the selected features from the univariate scaled values of the MFs and size metrics used in the optimal SVM model for the training dataset. Dark blue represents the lowest values and yellow the highest

values. Note that patient 20 was the only case of pseudoprogression assigned on clinical grounds in the study and was a false positive. (Abbreviations: PsP, pseudoprogression; P, progression). (c) Bland-Altman plot comparing the difference between two observer measurements, and the mean of the measurements. The bias was 0.4 ± 1.6 . The mean bias and the 95% limits of agreement of the interobserver difference are shown as dotted lines.

<https://doi.org/10.1371/journal.pone.0176528.g003>

neuroradiologist segmentation was compared to a dataset produced after novice segmentation (T.J.L.; 30 minutes of training) and demonstrated 100% (12/12) classification concordance when tested using the original trained SVM model. There was also good interobserver agreement, demonstrated using the Bland-Altman limits of agreement method (Fig 3c).

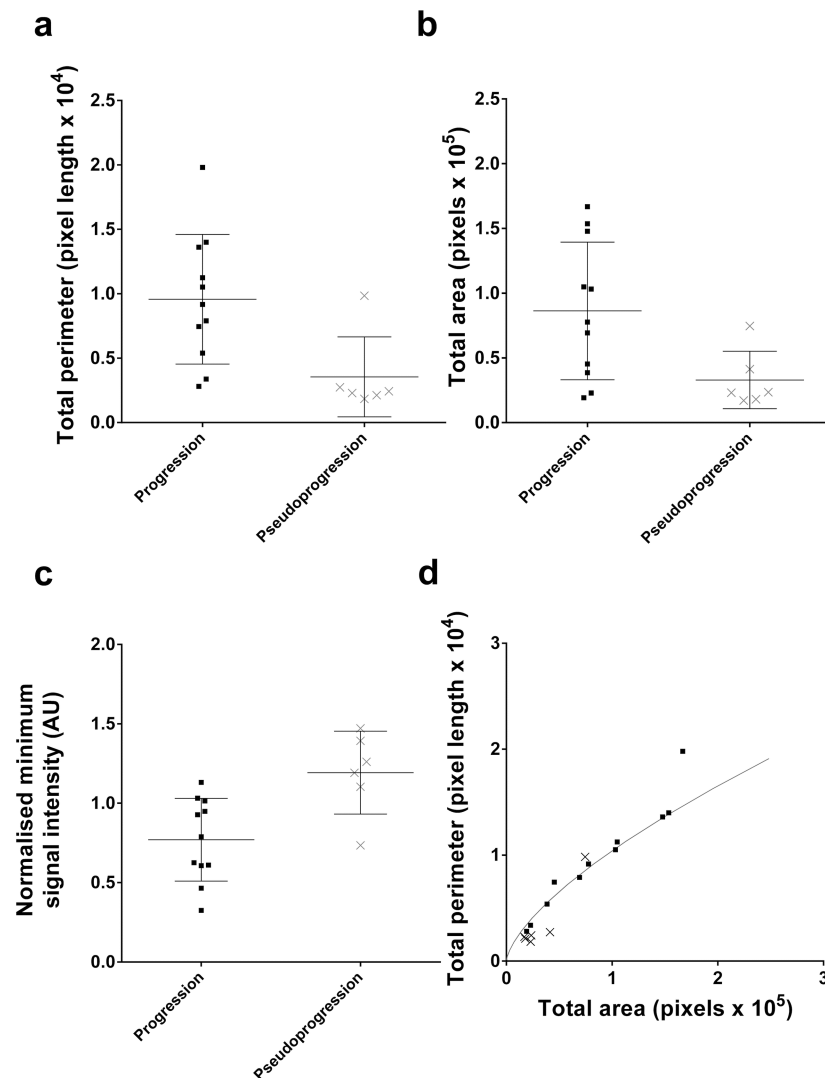

Fig 4. Training dataset size and signal intensity selected features. Plot of (a) total perimeter ($P = 0.03$, $t = 2.3$, 15 df) and (b) total area ($P = 0.02$, $t = 2.6$, 15 df) for patients with progression and pseudoprogression in the training data set. (c) Plot of the normalized minimum signal intensity ($P = 0.006$, $t = 3.2$, 15 df) for patients with progression and pseudoprogression in the training data set. (d) Relationship between total area and total perimeter for patients with progression (squares) and pseudoprogression (crosses) in the training data set. Total area is a surrogate metric of volume (a stack of slices summed together) and total perimeter is a surrogate metric of surface area (a stack of slice perimeters summed together). The solid line gives the relationship between volume and surface area for a sphere.

<https://doi.org/10.1371/journal.pone.0176528.g004>

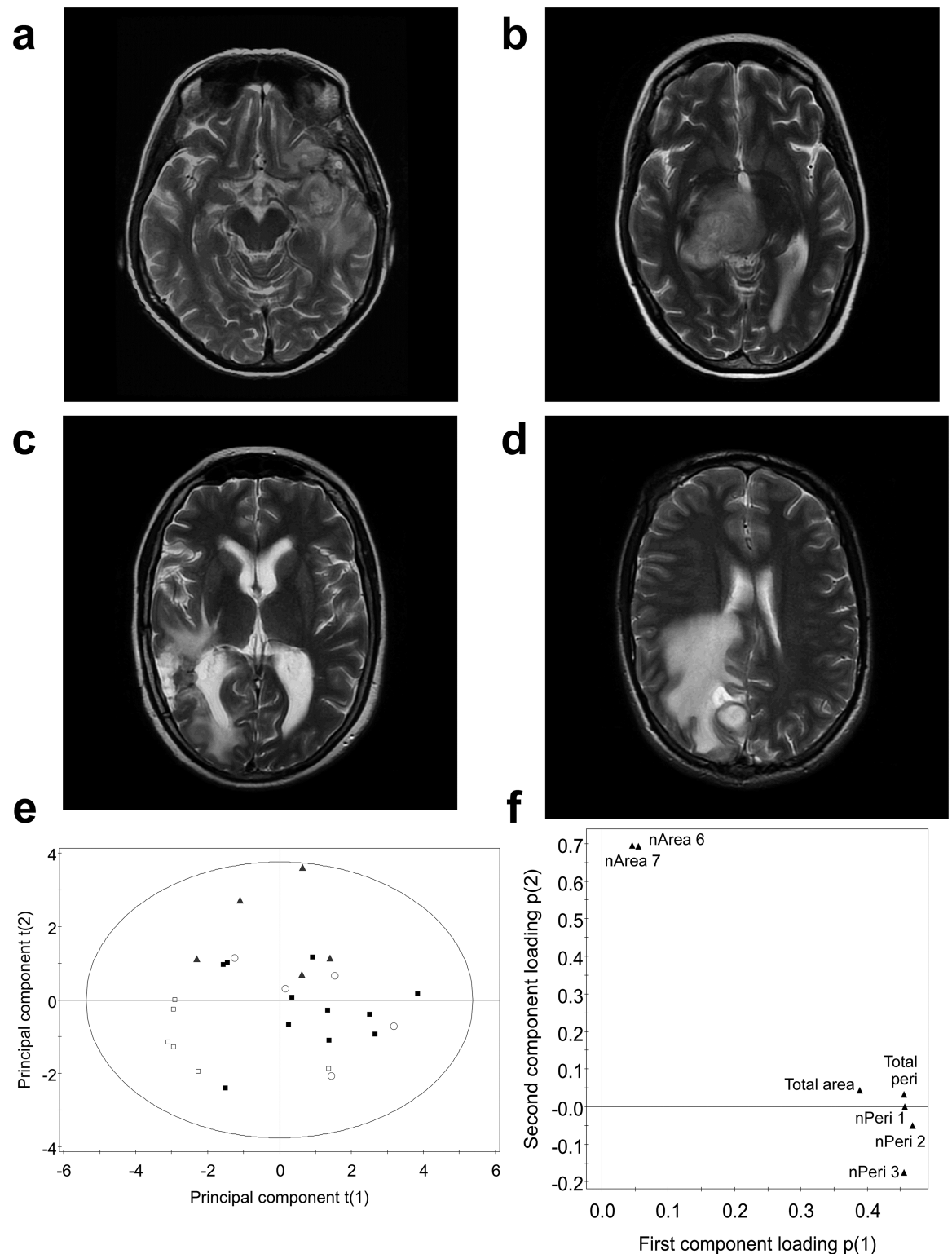

Fig 5. Model comparison with radiation necrosis and vasogenic oedema. T_2 -weighted axial images showing a patient with (a) progression, (b) pseudoprogression, (c) radiation necrosis, and (d) vasogenic oedema. Principal component score plot (e) for those patients with progression (filled black squares) and pseudoprogression (empty squares) from the training dataset, using the features selected for the original SVM model. Vasogenic oedema (triangle) and radiation necrosis (empty circle) were also plotted using the same set of selected features. All features were univariate-scaled. The displayed T_2

Hotelling's tolerance ellipse is set at the 0.05 significance level. The loading plot (f) corresponding to the principal component score plot, showed that the normalized perimeter and size features were positively correlated and separated pseudoprogression from progression and radiation necrosis.

<https://doi.org/10.1371/journal.pone.0176528.g005>

There was no computational variability in selection and classification. Using the entire training and test MF datasets, the *t*-test selection and SVM (again using a radial basis function) classifier operation was independently repeated by a second operator (Y.Y.) using different freeware (R) and identical results were obtained as expected.

Comparison with vasogenic oedema and radiation necrosis

The selected features that discriminated progression and pseudoprogression were extracted from the T_2 -weighted hyperintensity of 5 cases of biopsy-proven radiation necrosis (Fig 5c) obtained more than 1 year after radiotherapy, and surrounding 5 pre-treated brain abscesses (florid vasogenic oedema) (Fig 5d). Classification using the original trained SVM models labeled all cases as progressors (100%, 10/10). Principal component analysis showed that the hyperintensities in T_2 -weighted images of patients with radiation necrosis and progression were similar (Fig 5e), sharing a heterogeneous, large, and long contour length-per-unit-area phenotype (Fig 5f), whereas pseudoprogression had a distinct phenotype. The hyperintensity in T_2 -weighted images of patients with vasogenic oedema had a phenotype that was distinct from that seen in both progression and pseudoprogression. Therefore, the imaging phenotype of pseudoprogression was similar to neither vasogenic oedema nor radiation necrosis.

Evaluation with a prospective dataset

Fifty-seven eligible patients were identified for the prospective cohort (data acquired between 2009 and 2012). After introduction of the 2010 RANO guidelines[8] many patients no longer underwent a 4-week post chemoradiotherapy MRI at our institution. Consequently, many patients were excluded when the information required for this study, including pseudoprogression status, could not be determined. During this period some patients were enrolled in a trial where carmustine wafers were introduced into the resection cavity during surgery. Since these wafers change perilesional signal intensity,[45] these patients were also excluded. Seven patients were analyzed subsequently in the test dataset (S1b Fig), which was classified (using the classifier constructed from the training dataset) with an accuracy of 86% (accuracy is defined as (true positive + true negative)/(true positive + false positive + true negative + false negative; S6 Table). The retrospective and prospective datasets were re-analyzed using a different mathematical strategy of Random Forest for feature selection followed by Lasso classification. The features selected from the training dataset were again a combination of MF and size features (normalized perimeter thresholds 1–3, 7 and 8 as well as total perimeter) and the same results were obtained (86% test dataset classification accuracy; accuracy is defined as (true positive + true negative)/(true positive + false positive + true negative + false negative; S7 Table), demonstrating that accuracy was not dependent on the selection and classification methods used.

Discussion

MFs have been shown here to be sensitive feature descriptors that can be used to detect an early increase in heterogeneity in T_2 -weighted images of glioblastomas after chemoradiotherapy, regardless of treatment response status. When a retrospective training dataset was unblinded to treatment response, MFs from progressors showed that the images became

increasingly heterogeneous over time when compared to pseudoprogressors. A clinically meaningful training dataset was developed using modified RANO criteria and supported by a survival analysis (S1c Fig).

Differences in MFs were demonstrated between progressors and pseudoprogressors at the earliest time point when an enlarging MRI-enhancing lesion is seen. Using *t*-test feature selection the most discriminant of these MFs were chosen for classification. Size and signal intensity descriptors were obtained from the T_2 -weighted images with minimal additional computational effort and also underwent *t*-test feature selection. Total area and total perimeter were selected features as tumours with larger hyperintense lesions in T_2 -weighted images were more likely to progress. Of the signal intensity descriptors, minimum signal intensity was selected as it was higher in pseudoprogressors than progressors. This may have been due to hemosiderin present in intratumoural microhaemorrhage associated with microvascular proliferation[20] or to increased cellularity in patients with progression.

A combination of heterogeneity (MFs) and size features produced the optimal SVM model, which classified progressors and pseudoprogressors with an accuracy of 88%, with a receiver operator characteristic area under the curve of 0.9 after leave-one-out cross-validation. The segmentation method was reliable as demonstrated by 100% interobserver classification concordance and it took a novice less than 15 minutes to segment any tumour.

A prospective test dataset was classified with an accuracy of 86%. A different strategy using Random Forest feature selection and Lasso classification gave the same result. The T_2 -weighted hyperintensity phenotype of progression remained, which was heterogeneous, large, with a long contour length-per-unit-area (compatible with being more frond-like) when compared to pseudoprogression.

Although this study used images obtained at 1.5 T, the commonest clinical magnetic field strength, imaging at 3 T is becoming increasingly common. The increase in R_2^* (effective transverse relaxation rate) at 3 T leads to a greater range of tissue relaxation times[46] and may have led to an increase in signal heterogeneity and the observed increase in MF values. An implication is that, as with other quantitative imaging techniques such as those applied to dynamic susceptibility contrast-enhanced (DSC) or arterial spin labelling perfusion imaging, volumetric imaging and 1H-magnetic resonance spectroscopy,[47–54] longitudinal follow-up should be performed at the same field strength. Another implication is that because MF values were higher at 3 T it is possible that heterogeneity feature descriptors would be more discriminant than at 1.5 T, however there was insufficient data to examine this hypothesis.

The pathology of pseudoprogression is poorly understood although it is thought to involve changes to the vascular endothelium and the blood-brain barrier that are associated with vasogenic oedema.[26,55] Pseudoprogression and radiation necrosis have also been postulated to represent a continuum of post treatment changes.[55] We have shown that the imaging phenotype, and therefore the underlying tissue biology[3,4] of pseudoprogression was similar to neither vasogenic oedema nor radiation necrosis although this needs to be interpreted with caution as the number of samples was small.

Comparison to other studies

Other imaging approaches for distinguishing progression from pseudoprogression are being investigated. DSC perfusion imaging has shown considerable promise (ROC AUC 0.9, sensitivity 77–100%, specificity 75–86%; training datasets alone used) although the studies were also relatively small (14–25 patients for the training datasets).[25;27;31;56;57] Relative cerebral blood volume (rCBV) summary statistics have produced discrepant results,[25;27;57;58] which has motivated interval regional relative cerebral blood volume analyses.[27;56] Dynamic

contrast-enhanced imaging has also been used (sensitivity 90%, specificity 83%; for the training dataset), however model-free parameters such as the initial area under the curve are semi-quantitative and time-consuming to determine and there are segmentation and co-registration limitations.[59] Diffusion imaging has also shown promise in distinguishing progression from pseudoprogression (ROC AUC 0.7–1.0, sensitivity 69–93%, specificity 69–100%, for the training datasets; sensitivity 75%, specificity 100% in a test dataset of 9 patients).[60–63] However, as with dynamic susceptibility contrast-enhanced imaging,[4;27;58] acquisition and post-processing methods vary widely, and as yet there is no standardized protocol. Additionally, gradient-echo-planar imaging sequences suffer from susceptibility artifacts that exclude many patients from analysis.[57;61;64] Positron emission tomography with O-(2-[¹⁸F]Fluoroethyl)-l-tyrosine (FET) seems promising,[65] probably by reporting increased expression of amino acid transporters in glioma cells, but prospective evidence that treatment-related effects and recurrent glioblastoma can be distinguished is limited.[66] Furthermore, were O-(2-[¹⁸F]Fluoroethyl)-l-tyrosine positron emission tomography to be used routinely, a separate radionuclide investigation in addition to MRI would be required. The advantage of the approach described here is that it relies only on T_2 -weighted MR images, which are acquired routinely worldwide, are high resolution and which require no specialized pre-processing prior to image analysis (which potentially could be automated).

This study addresses several recent recommendations on imaging glioblastoma treatment response. These include that images should detect changes in tissue heterogeneity[4] and that they should cover the entire volume of pathological tissue with an acceptable slice thickness and spatial resolution[67]. Although perfusion and radionuclide imaging techniques appear promising in being able to distinguish progression from pseudoprogression, none are widely available to allow implementation in daily practice or in clinical trials. Therefore it is recommended that surrogate MRI techniques need to be developed that have the potential to be used in common clinical practice, which could make these time consuming and expensive imaging techniques obsolete.[4] It is also noteworthy that for the first time T_2 -weighted images have been included in the new RANO criteria, although there is as yet no detail as to how these images should be assessed.[9] If further validated prospectively in larger datasets, analysis of heterogeneity in T_2 -weighted images could potentially be included in future criteria for assessing treatment response.

Strengths and limitations

A strength of this study was that the treatment given to the retrospective training cohort was uniform and reflects routine management in the UK (and many other countries). This was important for allocation of treatment response status[31] as well as survival analyses.[68] In contrast, a limitation was the small size of the prospective test cohort because of patient exclusions through insufficient imaging examinations or exposure to trial drug treatments. Small sample size of uniformly managed glioblastoma is a limitation common to much glioblastoma imaging research.[4] For example, potential external test datasets were subject to similar limitations as well as multi-centre variations in many parameters [The Cancer Genome Atlas-Glioblastoma Multiforme (TCGA-GBM) (<https://wiki.cancerimaging.archive.net/display/Public/Collections>); American College of Radiology (ACRIN) (<http://www.acrin.org/HOME.aspx>)]. Sample sizes from these alternative test datasets were similarly small because many patients did not have a complete longitudinal dataset of T_1 -weighted post contrast imaging, which is required for determining the treatment response based on RANO criteria, and many had been entered into drug trials or had been treated with bevacuzimab. To demonstrate that discrimination of progressors from pseudoprogressors using the SVM classifier was meaningful we

performed leave-one-out cross validation on the training dataset and then tested the classifier on a separate test set, which is a robust way of preventing overfitting using machine learning methods.[69] Such an approach has been used previously to demonstrate that SVM can accurately classify clinical samples, even when used with small numbers of samples, for example $n = 7$ to 17 [70–75]. Moreover, we repeated the process with Random Forest feature selection and Lasso classification and produced the same results. There was also indirect evidence that we were not overfitting the data as the progression phenotype was concordant with the literature,[18;41;44;76–78] which was selected repeatedly by the SVM and Lasso models. Furthermore, whilst undergoing feature estimation, a difference in heterogeneity between progressors and pseudoprogressors was demonstrated unequivocally by the large divergence of progressor MFs from pseudoprogressor MFs by 7 months (Fig 2d–2f). Nonetheless, this technique might best be considered as a proof-of-concept study requiring prospective validation in a larger test dataset. Although the most significant published survival predictors[1;22–24] were incorporated as covariates during feature estimation, a larger test dataset would allow more extensive multivariate analysis.

Conclusion

In summary, several imaging techniques appear promising in being able to distinguish progression from pseudoprogression, however, none have been validated in multicentre prospective trials or are widely available to allow implementation in daily practice or in clinical trials, [4] nor are they included in RANO recommendations.[8] We have shown here, using T_2 -weighted MR images alone, which are acquired routinely in the clinic, that Minkowski functionals can differentiate pseudoprogression from progression. This was achieved by capturing image information on underlying tumour heterogeneity that is only rarely visually apparent to the reporting radiologist. The key conclusion is that if this technique is further validated prospectively in larger datasets, which will probably require multi-centre studies given the relative rarity of glioblastoma, then it may be used to detect treatment response at an earlier stage, allowing an early change in treatment strategy.

Supporting information

S1 Fig. Retrospective training dataset. Modified CONSORT flow diagrams of patient inclusion and exclusion criteria for the retrospective training data set (a) and prospective test data set (b). Note that no change of therapy was apparent in all included patients. (c) Kaplan-Meier survival curve for patients with progression ($n = 11$) and pseudoprogression ($n = 6$). The median survival was 234 days (range 39–370) for those with progression and 585 (329–1533) for those with pseudoprogression (with one censored patient surviving). (PDF)

S2 Fig. Principal component analysis of image heterogeneity. Principal component score plot of normalized perimeter MFs from all four time points showing scans performed at 3 T (filled squares) and 1.5 T (empty squares). The modeled data were not scaled or centred. The displayed T_2 Hotelling's tolerance ellipse was set at the 0.05 significance level. (PDF)

S1 Table. Retrospective patient cohort characteristics (2005–2009). Treatment response status was significantly associated with location of the tumour and completion of adjuvant chemotherapy. As expected, the lack of completion of adjuvant chemotherapy occurred in both the progression and pseudoprogression groups predominantly because of perceived treatment

failure.
(DOC)

S2 Table. Linear mixed model. The results of the final linear mixed model that incorporated potential confounders. These are summarized by 2-way repeated measures ANOVA.
(DOC)

S3 Table. Retrospective patient cohort characteristics (2005–2009), the training dataset.
(DOC)

S4 Table. Support vector machine classification. Classification of progression and pseudo-progression using a support vector machine with the training dataset.
(DOC)

S5 Table. Cox proportional hazard regression analysis. Cox proportional hazard regression analysis of the three training dataset SVM models that were the most accurate.
(DOC)

S6 Table. Classification applying the original SVM model to the test data set.
(DOC)

S7 Table. Lasso classification. Classification using a Lasso model, trained on the retrospective training dataset after Rando.
(DOC)

Author Contributions

Conceptualization: TCB TJL YY MIK SND DS HCC SLV HK MPH FM SJ KMB.

Data curation: TCB TJL YY SND DS SLV KMB.

Formal analysis: TCB TJL YY MIK SND DS HCC SLV HK KMB.

Funding acquisition: TCB KMB.

Investigation: TCB TJL YY MIK SND DS SLV SJ KMB.

Methodology: TCB TJL YY MIK SND DS HCC SLV HK MPH FM SJ KMB.

Project administration: TCB TJL YY MIK DS FM SJ KMB.

Resources: TCB TJL YY MIK SND DS HCC SLV HK MPH FM SJ KMB.

Software: TCB TJL YY MIK.

Supervision: TCB MIK SJ KMB.

Validation: TCB TJL YY MIK SND DS HCC SLV HK MPH FM SJ KMB.

Visualization: TCB TJL YY MIK.

Writing – original draft: TCB TJL MIK KMB.

Writing – review & editing: TCB TJL YY MIK SND DS HCC SLV HK MPH FM SJ KMB.

References

1. Filippini G, Falcone C, Boiardi A, Broggi G, Bruzzone MG, Caldiroli D, et al. Prognostic factors for survival in 676 consecutive patients with newly diagnosed primary glioblastoma. *Neuro Oncol.* 2008; 10:79–87. <https://doi.org/10.1215/15228517-2007-038> PMID: 17993634

2. Stupp R, Mason WP, van den Bent MJ, Weller M, Fisher B, Taphoorn MJ, et al. Radiotherapy plus concomitant and adjuvant temozolomide for glioblastoma. *N Engl J Med*. 2005; 352:987–996. <https://doi.org/10.1056/NEJMoa043330> PMID: 15758009
3. MacDonald D, Cascino TL, Schold SC, Cairncross JG. Response criteria for phase II studies of supratentorial malignant glioma. *J Clin Oncol*. 1990; 8:1277–1280. <https://doi.org/10.1200/JCO.1990.8.7.1277> PMID: 2358840
4. Dhermain FG, Hau P, Lanfermann H, Jacobs AH, van den Bent MJ. Advanced MRI and PET imaging for assessment of treatment response in patients with gliomas. *Lancet Neurol*. 2010; 9:906–920. [https://doi.org/10.1016/S1474-4422\(10\)70181-2](https://doi.org/10.1016/S1474-4422(10)70181-2) PMID: 20705518
5. Michelson K, De Raedt H. Integral-geometry morphological image analysis. *Phys Rep* 2001; 347:461–538.
6. Johnson PC, Hunt SJ, Drayer BP. Human cerebral gliomas: correlation of postmortem MR imaging and neuropathologic findings. *Radiology*. 1989; 170:211–217. <https://doi.org/10.1148/radiology.170.1.2535765> PMID: 2535765
7. Jain R, Poisson LM, Gutman D, Scarpace L, Hwang SN, Holder CA, et al. Outcome prediction in patients with glioblastoma using imaging, clinical, and genomic biomarkers: focus on the nonenhancing component of the tumor. *Radiology*. 2014; 272:484–493. <https://doi.org/10.1148/radiol.14131691> PMID: 24646147
8. Wen PY, Macdonald DR, Reardon DA, Cloughesy TF, Sorensen AG, Galanis E, et al. Updated response assessment criteria for high-grade gliomas: response assessment in neuro-oncology working group. *J Clin Oncol*. 2010; 28:1963–1972. <https://doi.org/10.1200/JCO.2009.26.3541> PMID: 20231676
9. Vogelbaum MA, Jost S, Aghi MK, Heimberger AB, Sampson JH, Wen PY, et al. Application of novel response/progression measures for surgically delivered therapies for gliomas: Response Assessment in Neuro-Oncology (RANO) Working Group. *Neurosurgery*. 2012; 70:234–243. <https://doi.org/10.1227/NEU.0b013e318223f5a7> PMID: 21593697
10. Ellingson BM, Wen PY, van den Bent MJ, Cloughesy TF. Pros and cons of current brain tumor imaging. *Neuro Oncol*. 2014; 16:vii2–vii11. <https://doi.org/10.1093/neuonc/nou224> PMID: 25313235
11. Ellingson BM, Bendszus M, Boxerman J, Barboriak D, Erickson BJ, Smits M, et al. Consensus recommendations for a standardized Brain Tumor Imaging Protocol in clinical trials. *Neuro Oncol*. 2015; 17:1188–1198. <https://doi.org/10.1093/neuonc/nov095> PMID: 26250565
12. Segal E, Sirlin CB, Ooi C, Adler AS, Gollub J, Chen X, et al. Decoding global gene expression programs in liver cancer by noninvasive imaging. *Nat Biotechnol*. 2007; 25:675–680. <https://doi.org/10.1038/nbt1306> PMID: 17515910
13. Canuto HC, McLachlan C, Kettunen MI, Velic M, Krishnan AS, Neves AA, et al. Characterization of image heterogeneity using 2D Minkowski functionals increases the sensitivity of detection of a targeted MRI contrast agent. *Magn Reson Med*. 2009; 61:1218–1224. <https://doi.org/10.1002/mrm.21946> PMID: 19253374
14. Larkin TJ, Canuto HC, Kettunen MI, Booth TC, Hu DE, Krishnan AS, et al. Analysis of image heterogeneity using 2D Minkowski functionals detects tumor responses to treatment. *Magn Reson Med*. 2014; 71:402–410. <https://doi.org/10.1002/mrm.24644> PMID: 23440731
15. Mecke KR, Buchert T, Wagner H. Robust morphological measures for large-scale structure in the universe. *Astron Astrophys*. 1994; 288:697–704.
16. Bleehen NM, Stenning SP. A Medical Research Council trial of two radiotherapy doses in the treatment of grades 3 and 4 astrocytoma. The Medical Research Council Brain Tumour Working Party. *Br J Cancer*. 1991; 64:769–774. PMID: 1654987
17. European Medicines Agency. Refusal of a change to the marketing authorisation for Avastin (bevacizumab). 26 Sept 2014. http://www.ema.europa.eu/docs/en_GB/document_library/Summary_of_opinion/human/000582/WC500167544.pdf. Accessed 5 November 2015.
18. Galanis E, Buckner JC, Maurer MJ, Sykora R, Castillo R, Ballman KV, et al. Validation of neuroradiologic response assessment in gliomas: measurement by RECIST, two-dimensional, computer-assisted tumor area, and computer-assisted tumor volume methods. *Neuro Oncol*. 2006; 8:156–165. <https://doi.org/10.1215/15228517-2005-005> PMID: 16533757
19. Deistung A, Schweser F, Wiestler B, Abello M, Roethke M, Sahm F, et al. Quantitative susceptibility mapping differentiates between blood depositions and calcifications in patients with glioblastoma. *PLoS One*. 2013; 8:e57924. <https://doi.org/10.1371/journal.pone.0057924> PMID: 23555565
20. Kassner A, Thornhill RE. Texture analysis: a review of neurologic MR imaging applications. *AJNR Am J Neuroradiol*. 2010; 31:809–816. <https://doi.org/10.3174/ajnr.A2061> PMID: 20395383
21. Laird NM, Ware JH. Random-effects models for longitudinal data. *Biometrics*. 1982; 38:963–974. PMID: 7168798

22. Lamborn KR, Chang SM, Prados MD. Prognostic factors for survival of patients with glioblastoma: recursive partitioning analysis. *Neuro Oncol.* 2004; 6:227–235. <https://doi.org/10.1215/S1152851703000620> PMID: 15279715
23. Bauchet L, Mathieu-Daude H, Fabbro-Peray P, Rigau V, Fabbro M, Chinot O, et al. Oncological patterns of care and outcome for 952 patients with newly diagnosed glioblastoma in 2004. *Neuro Oncol.* 2010; 12:725–735. <https://doi.org/10.1093/neuonc/noq030> PMID: 20364023
24. Swanson KR, Rostomily RC, Alvord EC Jr. A mathematical modelling tool for predicting survival of individual patients following resection of glioblastoma: a proof of principle. *Br J Cancer.* 2008; 98:113–119. <https://doi.org/10.1038/sj.bjc.6604125> PMID: 18059395
25. Gahramanov S, Muldoon LL, Varallyay CG, Li X, Kraemer DF, Fu R, et al. Pseudoprogression of glioblastoma after chemo- and radiation therapy: diagnosis by using dynamic susceptibility-weighted contrast-enhanced perfusion MR imaging with ferumoxytol versus gadoteridol and correlation with survival. *Radiology.* 2013; 266:842–852. <https://doi.org/10.1148/radiol.12111472> PMID: 23204544
26. Sanghera P, Rampling R, Haylock B, Jefferies S, McBain C, Rees JH, et al. The concepts, diagnosis and management of early imaging changes after therapy for glioblastomas. *Clin Oncol (R Coll Radiol).* 2012; 24:216–227.
27. Hu LS, Eschbacher JM, Heiserman JE, Dueck AC, Shapiro WR, Liu S, et al. Reevaluating the imaging definition of tumor progression: perfusion MRI quantifies recurrent glioblastoma tumor fraction, pseudoprogression, and radiation necrosis to predict survival. *Neuro Oncol.* 2012; 14:919–930. <https://doi.org/10.1093/neuonc/nos112> PMID: 22561797
28. Chamberlain MC, Glantz MJ, Chalmers L, Van HA, Sloan AE. Early necrosis following concurrent Temodar and radiotherapy in patients with glioblastoma. *J Neurooncol.* 2007; 82:81–83. <https://doi.org/10.1007/s11060-006-9241-y> PMID: 16944309
29. Chaskis C, Neyns B, Michotte A, De RM, Everaert H. Pseudoprogression after radiotherapy with concurrent temozolomide for high-grade glioma: clinical observations and working recommendations. *Surg Neurol.* 2009; 72:423–428. <https://doi.org/10.1016/j.surneu.2008.09.023> PMID: 19150114
30. Hygino da Cruz LC Jr, Rodriguez I, Domingues RC, Gasparetto EL, Sorensen AG. Pseudoprogression and pseudoresponse: imaging challenges in the assessment of posttreatment glioma. *AJNR Am J Neuroradiol.* 2011; 32:1978–1985. <https://doi.org/10.3174/ajnr.A2397> PMID: 21393407
31. Young RJ, Gupta A, Shah AD, Graber JJ, Chan TA, Zhang Z, et al. MRI perfusion in determining pseudoprogression in patients with glioblastoma. *Clin Imaging.* 2013; 37:41–49. <https://doi.org/10.1016/j.clinimag.2012.02.016> PMID: 23151413
32. Chang C-C, Lin C-J. LIBSVM: A library for support vector machines. *ACM Trans Intell Syst Technol.* 2011; 2:1–27.
33. Newcombe RG. Two-sided confidence intervals for the single proportion: comparison of seven methods. *Stat Med.* 1998; 17:857–872. PMID: 9595616
34. Hamel L. Knowledge discovery with support vector machines. 1st ed. Hoboken, New Jersey: John Wiley & Sons Ltd; 2009.
35. Breiman L. Random forests. *Machine Learning.* 2001; 45:5–32.
36. Goeman JJ. L1 penalized estimation in the Cox proportional hazards model. *Biom J.* 2010; 52:70–84. <https://doi.org/10.1002/bimj.200900028> PMID: 19937997
37. Wong CS, Van der Kogel AJ. Mechanisms of radiation injury to the central nervous system: implications for neuroprotection. *Mol Interv.* 2004; 4:273–284. <https://doi.org/10.1124/mi.4.5.7> PMID: 15471910
38. Nagesh V, Tsien CI, Chenevert TL, Ross BD, Lawrence TS, Junick L, et al. Radiation-induced changes in normal-appearing white matter in patients with cerebral tumors: a diffusion tensor imaging study. *Int J Radiat Oncol Biol Phys.* 2008; 70:1002–1010. <https://doi.org/10.1016/j.ijrobp.2007.08.020> PMID: 18313524
39. Lee MC, Cha S, Chang SM, Nelson SJ. Dynamic susceptibility contrast perfusion imaging of radiation effects in normal-appearing brain tissue: changes in the first-pass and recirculation phases. *J Magn Reson Imaging.* 2005; 21:683–693. <https://doi.org/10.1002/jmri.20298> PMID: 15906330
40. Julesz B. Visual pattern discrimination. *IRE Trans Info Theory.* 1962; 8:84–92.
41. Rose CJ, Mills SJ, O'Connor JP, Buonaccorsi GA, Roberts C, Watson Y, et al. Quantifying spatial heterogeneity in dynamic contrast-enhanced MRI parameter maps. *Magn Reson Med.* 2009; 62:488–499. <https://doi.org/10.1002/mrm.22003> PMID: 19466747
42. Henson JW, Ulmer S, Harris GJ. Brain tumor imaging in clinical trials. *AJNR Am J Neuroradiol.* 2008; 29:419–424. <https://doi.org/10.3174/ajnr.A0963> PMID: 18272557
43. Price SJ, Burnet NG, Donovan T, Green HA, Pena A, Antoun NM, et al. Diffusion tensor imaging of brain tumours at 3T: a potential tool for assessing white matter tract invasion? *Clin Radiol.* 2003; 58:455–462. PMID: 12788314

44. Valery CA, Marro B, Boyer O, Duyme M, Mokhtari K, Marsault C, et al. Extent of tumor-brain interface: a new tool to predict evolution of malignant gliomas. *J Neurosurg.* 2001; 94:433–436. <https://doi.org/10.3171/jns.2001.94.3.0433> PMID: 11235948
45. Ulmer S, Spalek K, Nabavi A, Schultka S, Mehdom HM, Kesari S, et al. Temporal changes in magnetic resonance imaging characteristics of Gliadel wafers and of the adjacent brain parenchyma. *Neuro Oncol.* 2012; 14:482–490. <https://doi.org/10.1093/neuonc/nos003> PMID: 22319220
46. Peters AM, Brookes MJ, Hoogenraad FG, Gowland PA, Francis ST, Morris PG, et al. T2* measurements in human brain at 1.5, 3 and 7 T. *Magn Reson Imaging.* 2007; 25:748–753. <https://doi.org/10.1016/j.mri.2007.02.014> PMID: 17459640
47. Yongbi MN, Fera F, Yang Y, Frank JA, Duyn JH. Pulsed arterial spin labeling: comparison of multisection baseline and functional MR imaging perfusion signal at 1.5 and 3.0 T: initial results in six subjects. *Radiology.* 2002; 222:569–575. <https://doi.org/10.1148/radiol.2222001697> PMID: 11818630
48. Wang J, Alsop DC, Li L, Listerud J, Gonzalez-At JB, Schnall MD, et al. Comparison of quantitative perfusion imaging using arterial spin labeling at 1.5 and 4.0 T. *Magn Reson Imaging.* 2002; 22:1–7.
49. Boss A, Martirosian P, Klose U, Nagele T, Claussen CD, Schick F. FAIR-TrueFISP imaging of cerebral perfusion in areas of high magnetic susceptibility difference at 1.5 and 3 Tesla. *J Magn Reson Imaging.* 2007; 25:924–931. <https://doi.org/10.1002/jmri.20893> PMID: 17410577
50. Lupo JM, Lee MC, Han ET, Cha S, Chang SM, Berger MS, et al. Feasibility of dynamic susceptibility contrast perfusion MR imaging at 3T using a standard quadrature head coil and eight-channel phased-array coil with and without SENSE reconstruction. *J Magn Reson Imaging.* 2006; 24:520–529. <https://doi.org/10.1002/jmri.20673> PMID: 16888776
51. Alvarez-Linera J. 3T MRI: advances in brain imaging. *Eur J Radiol* 2008; 67:415–426. <https://doi.org/10.1016/j.ejrad.2008.02.045> PMID: 18455895
52. Chu R, Tauhid S, Glanz BI, Healy BC, Kim G, Oommen VV, et al. Whole brain volume measured from 1.5T versus 3T MRI in healthy subjects and patients with multiple sclerosis. *J Neuroimaging.* 2016; 26:62–67. <https://doi.org/10.1111/jon.12271> PMID: 26118637
53. Liu HL, Wu YY, Yang WS, Chen CF, Lim KE, Hsu YY. Is Weisskoff model valid for the correction of contrast agent extravasation with combined T1 and T2* effects in dynamic susceptibility contrast MRI? *Med Phys.* 2011; 38:802–809. <https://doi.org/10.1118/1.3534197> PMID: 21452717
54. Dydak U, Schar M. MR spectroscopy and spectroscopic imaging: comparing 3.0T versus 1.5T. *Neuroimaging Clin N Am.* 2006; 16:269–283. <https://doi.org/10.1016/j.nic.2006.02.002> PMID: 16731366
55. Brandsma D, Stalpers L, Taal W, Sminia P, van den Bent MJ. Clinical features, mechanisms, and management of pseudoprogression in malignant gliomas. *Lancet Oncol.* 2008; 9:453–461. [https://doi.org/10.1016/S1470-2045\(08\)70125-6](https://doi.org/10.1016/S1470-2045(08)70125-6) PMID: 18452856
56. Tsien C, Galban CJ, Chenevert TL, Johnson TD, Hamstra DA, Sundgren PC, et al. Parametric response map as an imaging biomarker to distinguish progression from pseudoprogression in high-grade glioma. *J Clin Oncol.* 2010; 28:2293–2299. <https://doi.org/10.1200/JCO.2009.25.3971> PMID: 20368564
57. Mangla R, Singh G, Ziegelitz D, Milano MT, Korones DN, Zhong J, et al. Changes in relative cerebral blood volume 1 month after radiation-temozolomide therapy can help predict overall survival in patients with glioblastoma. *Radiology.* 2010; 256:575–584. <https://doi.org/10.1148/radiol.10091440> PMID: 20529987
58. Hu LS, Eschbacher JM, Dueck AC, Heiserman JE, Liu S, Karis JP, et al. Correlations between perfusion MR imaging cerebral blood volume, microvessel quantification, and clinical outcome using stereotactic analysis in recurrent high-grade glioma. *AJNR Am J Neuroradiol.* 2012; 33:69–76. <https://doi.org/10.3174/ajnr.A2743> PMID: 22095961
59. Suh CH, Kim HS, Choi YJ, Kim N, Kim SJ. Prediction of Pseudoprogression in Patients with Glioblastomas Using the Initial and Final Area Under the Curves Ratio Derived from Dynamic Contrast-Enhanced T1-Weighted Perfusion MR Imaging. *AJNR Am J Neuroradiol.* 2013; 34:2278–2286. <https://doi.org/10.3174/ajnr.A3634> PMID: 23828115
60. Galban CJ, Chenevert TL, Meyer CR, Tsien C, Lawrence TS, Hamstra DA, et al. Prospective analysis of parametric response map-derived MRI biomarkers: identification of early and distinct glioma response patterns not predicted by standard radiographic assessment. *Clin Cancer Res.* 2011; 17:4751–4760. <https://doi.org/10.1158/1078-0432.CCR-10-2098> PMID: 21527563
61. Ellingson BM, Cloughesy TF, Zaw T, Lai A, Nghiemphu PL, Harris R, et al. Functional diffusion maps (fDMs) evaluated before and after radiochemotherapy predict progression-free and overall survival in newly diagnosed glioblastoma. *Neuro Oncol.* 2012; 14:333–343. <https://doi.org/10.1093/neuonc/nor220> PMID: 22270220
62. Chu HH, Choi SH, Ryoo I, Kim SC, Yeom JA, Shin H, et al. Differentiation of True Progression from Pseudoprogression in Glioblastoma Treated with Radiation Therapy and Concomitant Temozolomide:

- Comparison Study of Standard and High-b-Value Diffusion-weighted Imaging. *Radiology*. 2013; 269:831–840. <https://doi.org/10.1148/radiol.13122024> PMID: 23771912
63. Moffat BA, Chenevert TL, Lawrence TS, Meyer CR, Johnson TD, Dong Q, et al. Functional diffusion map: a noninvasive MRI biomarker for early stratification of clinical brain tumor response. *Proc Natl Acad Sci U S A*. 2005; 102:5524–5529. <https://doi.org/10.1073/pnas.0501532102> PMID: 15805192
64. Hu LS, Baxter LC, Smith KA, Feuerstein BG, Karis JP, Eschbacher JM, et al. Relative cerebral blood volume values to differentiate high-grade glioma recurrence from posttreatment radiation effect: direct correlation between image-guided tissue histopathology and localized dynamic susceptibility-weighted contrast-enhanced perfusion MR imaging measurements. *AJNR Am J Neuroradiol*. 2009; 30:552–8. <https://doi.org/10.3174/ajnr.A1377> PMID: 19056837
65. Piroth MD, Pinkawa M, Holy R, Klotz J, Nussen S, Stoffels G, et al. Prognostic value of early [18F]fluoroethyltyrosine positron emission tomography after radiochemotherapy in glioblastoma multiforme. *Int J Radiat Oncol Biol Phys*. 2011; 80:176–184. <https://doi.org/10.1016/j.ijrobp.2010.01.055> PMID: 20646863
66. Mehrkens JH, Popperl G, Rachinger W, Herms J, Seelos K, Tatsch K, et al. The positive predictive value of O-(2-[18F]fluoroethyl)-L-tyrosine (FET) PET in the diagnosis of a glioma recurrence after multimodal treatment. *J Neurooncol*. 2008; 88:27–35. <https://doi.org/10.1007/s11060-008-9526-4> PMID: 18217207
67. Lutz K, Radbruch A, Wiestler B, Baumer P, Wick W, Bendszus M. Neuroradiological response criteria for high-grade gliomas. *Clin Neuroradiol*. 2011; 21:199–205. <https://doi.org/10.1007/s00062-011-0080-7> PMID: 21681688
68. Polley MY, Lamborn KR, Chang SM, Butowski N, Clarke JL, Prados M. Six-month progression-free survival as an alternative primary efficacy endpoint to overall survival in newly diagnosed glioblastoma patients receiving temozolomide. *Neuro Oncol*. 2010; 12:274–82. <https://doi.org/10.1093/neuonc/nop034> PMID: 20167815
69. Hastie T, Tibshirani R, Friedman J. The elements of statistical learning. 2nd ed. New York: Springer; 2009.
70. Noble WS. What is a support vector machine? *Nat Biotechnol*. 2006; 24:1565–1567. <https://doi.org/10.1038/nbt1206-1565> PMID: 17160063
71. Hodgdon T, McInnes MD, Schieda N, Flood TA, Lamb L, Thornhill RE. Can Quantitative CT Texture Analysis be Used to Differentiate Fat-poor Renal Angiomyolipoma from Renal Cell Carcinoma on Unenhanced CT Images? *Radiology*. 2015; 276:787–796. <https://doi.org/10.1148/radiol.2015142215> PMID: 25906183
72. Rodriguez GD, Awwad A, Meijer L, Manita M, Jaspan T, Dineen RA, et al. Metrics and textural features of MRI diffusion to improve classification of pediatric posterior fossa tumors. *AJNR Am J Neuroradiol*. 2014; 35:1009–1015. <https://doi.org/10.3174/ajnr.A3784> PMID: 24309122
73. Cerasa A, Castiglioni I, Salvatore C, Funaro A, Martino I, Alfano, et al. Biomarkers of Eating Disorders Using Support Vector Machine Analysis of Structural Neuroimaging Data: Preliminary Results. *Behav Neurol*. 2015; 2015:924814. <https://doi.org/10.1155/2015/924814> PMID: 26648660
74. Stivaros SM, Radon MR, Mileva R, Connolly DJ, Cowell PE, Hoggard N, et al. Quantification of structural changes in the corpus callosum in children with profound hypoxic-ischaemic brain injury. *Pediatr Radiol*. 2016; 46:73–81. <https://doi.org/10.1007/s00247-015-3444-3> PMID: 26403618
75. Hockstein NG, Thaler ER, Torigian D, Miller WT Jr., Deffenderfer O, Hanson CW. Diagnosis of pneumonia with an electronic nose: correlation of vapor signature with chest computed tomography scan findings. *Laryngoscope*. 2004; 114:1701–1705. <https://doi.org/10.1097/00005537-200410000-00005> PMID: 15454757
76. Lupo JM, Cha S, Chang SM, Nelson SJ. Dynamic susceptibility-weighted perfusion imaging of high-grade gliomas: characterization of spatial heterogeneity. *AJNR Am J Neuroradiol*. 2005; 26:1446–1454. PMID: 15956514
77. Martin-Landrove M, Pereira D, Caldeira ME, Itriago S, Juliac M. Fractal analysis of tumoral lesions in brain. *Conf Proc IEEE Eng Med Biol Soc*. 2007; 2007:1306–1309. <https://doi.org/10.1109/IEMBS.2007.4352537> PMID: 18002203
78. Tung GA, Julius BD, Rogg JM. MRI of intracerebral hematoma: value of vasogenic edema ratio for predicting the cause. *Neuroradiology*. 2003; 45:357–362. <https://doi.org/10.1007/s00234-003-0994-0> PMID: 12736768